



Recent success and limitations of immune checkpoint inhibitors for cancer: a lesson from melanoma

Margaret Ottaviano¹ · Sabino De Placido¹ · Paolo Antonio Ascierto²

Received: 8 August 2018 / Revised: 20 January 2019 / Accepted: 1 February 2019 / Published online: 12 February 2019
© Springer-Verlag GmbH Germany, part of Springer Nature 2019

Abstract

Several researches have been carried over the last few decades to understand of how cancer evades the immune system and thus to identify therapies that could directly act on patient's immune system in the way of restore or induce a response to cancer. As a consequence, "cancer immunotherapy" is conquering predominantly the modern scenario of the fight against cancer. The recent clinical success of immune checkpoint inhibitors (ICIs) has created an entire new class of anti-cancer drugs and restored interest in the field of immuno-oncology, leading to regulatory approvals of several agents for the treatment of a variety of malignancies. The first to be approved in 2011 was the anti-CTLA-4 antibody ipilimumab for the treatment of unresectable or metastatic melanoma. Subsequently, the anti-PD-1s, nivolumab and pembrolizumab, received regulatory approvals for the treatment of melanoma and several other cancers. More recently, three anti-PD-L1 antibodies have received approval: atezolizumab and durvalumab for locally advanced or metastatic urothelial carcinoma and metastatic non-small cell lung cancer (NSCLC) and avelumab for the treatment of locally advanced or metastatic urothelial carcinoma and metastatic Merkel cell carcinoma. This review, starting from the results of melanoma trials, highlights in turn different ICIs and data for different indications in several malignancies are included under each drug class.

Keywords Immuno-oncology · Immune checkpoint inhibitors · Immunotherapy · Combinatorial therapies

Introduction

The concept of cancer immunotherapy can be traced back to 1893 when William Coley first proposed the idea of treating cancer with live bacteria in order to stimulate the immune system. Since that time, interest in immunotherapy has, until recently, been limited because of the low efficacy that was observed with initial efforts and the difficulties in identifying the main mechanisms of immune escape by cancer cells. Nevertheless, over the last few decades, considerable research has increased understanding of how cancer evades the immune system and helped to identify therapies that could act directly on patients' immune systems so as to restore or induce a response to cancer [1]. As

a consequence, cancer immunotherapy was defined as 2013's Breakthrough of the Year by *Science* [2]. The recent clinical successes with immune checkpoint inhibitors (ICIs) directed against cytotoxic T lymphocyte antigen-4 (CTLA-4) and programmed death-1 (PD-1) are the result of deep insights in the field of cancer immunology and immunotherapy, highlighting the mechanisms of cancer immune evasion and manipulating the immune system response to eliminate cancer cells.

The clinical success of ICIs has created an entire new class of anti-cancer drugs and restored interest in the field of immuno-oncology, leading to regulatory approvals of several agents for the treatment of a variety of malignancies. The first to be approved in 2011 was the anti-CTLA-4 antibody ipilimumab for the treatment of unresectable or metastatic melanoma [3]. Subsequently, the anti-PD-1s, nivolumab and pembrolizumab, received regulatory approvals for the treatment of melanoma and several other malignancies. More recently, three anti-PD-L1 antibodies have received approval: atezolizumab and durvalumab for locally advanced or metastatic urothelial carcinoma and metastatic non-small cell lung cancer (NSCLC) and avelumab for the treatment of locally advanced or metastatic urothelial carcinoma and metastatic Merkel cell carcinoma.

✉ Margaret Ottaviano
margaretottaviano@gmail.com

¹ Department of Clinical Medicine and Surgery, Oncology Unit, Università degli Studi di Napoli Federico II, Via Sergio Pansini 5, 80131 Naples, Italy

² Unit of Melanoma, Cancer Immunotherapy and Development Therapeutics, Istituto Nazionale Tumori – IRCCS - "Fondazione G. Pascale", Via Mariano Semmola, 80131 Naples, Italy

Immune checkpoint inhibitors: from basic science to clinical approval

CTLA-4 and PD-1 are co-inhibitory receptors expressed on the cell surface of T cells which bind to their corresponding ligands (CD80/86 and PD-L1/-L2, respectively) to render T cells anergic [4]. As a consequence, the blocking of these mechanisms can restore an antitumor immune response [Fig. 1]. CTLA-4 (CD152) is a B7/CD28 family member which inhibits T cells, and it is constitutively expressed by Tregs. It can also be upregulated by CD4+ T cells, upon activation, and induces immunosuppression by indirectly reducing signaling through the co-stimulatory receptor CD28. CTLA-4 may also remove CD80 and CD86 from the cell surfaces of APC via trans-endocytosis, reducing the availability of these receptors to other CD28-expressing T cells. The pivotal role of CTLA-4 in immunological tolerance is demonstrated by experiments in mice that lack the CTLA-4 gene in the Forkhead box P3 (FoxP3) + Treg compartment, developing lymphoproliferative disorders. Whereas autoimmune diseases in humans have been associated within the CTLA-4's gene polymorphisms, CTLA-4 signaling is deeply involved in reducing immune responses against infections and cancer cells [5–13].

When autoimmune disease was observed in transgenic mice PD-1^{-/-} T cells [14] and PD-L1 and PD-L2 were discovered as dual ligands for PD-1, both with inhibitory activity on T cells [15, 16], PD-1 was investigated in new light and several studies were conducted. PD-1 signaling, like CTLA-4 signaling, can inhibit effector differentiation during the induction phase of a T cell response [17] and develop the suppressive function of inducible Tregs [18]. However, the majority of data highlight an

upregulation and maintenance of PD-1 expression on T cells following prolonged antigen exposure, as occurs during chronic viral infection, inflammatory stimuli, and cancer cell proliferation [19–22]. Considering the CTLA-4's role as co-inhibitor of T cell activation, this molecule has become an intriguing target for therapies. In the context of antitumor immunity, pre-clinical and clinical studies have shown that monoclonal antibody directed against CTLA-4 can inhibit Treg-associated immune suppression and promote CD4+ and CD8+ T cell effector function [23, 24].

Anti-CTLA-4

Ipilimumab, a fully human IgG1κ anti-CTLA-4 monoclonal antibody, was the first ICI to be evaluated and approved for the treatment of cancer patients [25, 26]. Ipilimumab promotes T cell-mediated antitumor activity in patients with advanced melanoma by blocking the interaction of CTLA-4 with CD80/CD86 and increasing T cell activation and proliferation with upregulation of antitumor immunity.

Approval of ipilimumab was based on a three-arm phase III study in which 676 pretreated patients received ipilimumab with a peptide vaccine (gp100) or placebo, or gp100 plus placebo [25]. Overall survival (OS) was significantly increased with ipilimumab alone or in combination with the vaccine compared with vaccine alone (10.1 versus 6.4 months). However, there was the risk of immune-related side effects with ipilimumab, occurring in 60% of patients. A subsequent pooled analysis of ipilimumab trials that included 1860 patients reported 3-year survival rates of 22% for all patients, 26% for treatment-naïve patients, and 20% for

Fig. 1 Mechanisms of action of Immune Checkpoint Inhibitors anti-CTLA4 and anti-PD(L)1: CTLA-4 (a B7/CD28 family member) and PD-1 are co-inhibitory receptors expressed on the cell surface of T cells which bind to their corresponding ligands (CD80/86 and PD-L1/-L2, respectively) to render T cells anergic. The blocking of these mechanisms can restore an antitumor immune response. CTLA-4, cytotoxic T lymphocyte-associated antigen 4; MHC, major histocompatibility complex; PD-1 programmed death 1; PD-L1 programmed death ligand 1; TCR T cell receptor



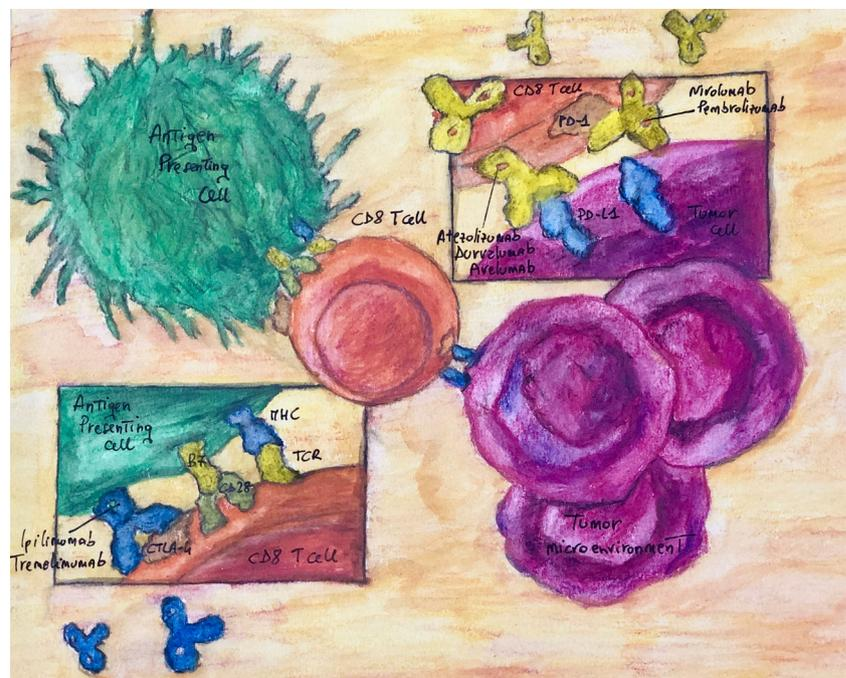

previously treated patients [27]. When patients enrolled in an expanded access program were also included ($n = 4846$), median OS was 9.5 months (95% CI, 9.0–10.0), with a plateau in the survival curve at 21% that began at approximately 3 years with most patients who were alive at 3 years still alive at 10 years.

A recent phase III study compared ipilimumab 3 mg/kg versus higher dose ipilimumab 10 mg/kg in 727 patients with advanced melanoma [28]. The higher dose treatment was associated with increased median OS (15.7 versus 11.5 months, HR 0.84; $p = 0.04$) but more frequent immune-mediated toxicity, in particular diarrhea, colitis, hepatitis, and hypophysitis.

Ipilimumab was also evaluated in combination with chemotherapy. In a phase III study in 502 patients with previously untreated metastatic melanoma, patients were randomized to receive dacarbazine plus ipilimumab 10 mg/kg every 3 weeks and then every 3 months until progression or dacarbazine plus placebo [29]. The ipilimumab arm demonstrated improved OS compared to dacarbazine alone (11.2 versus 9.1 months). A 3-year survival was 20.8% versus 12.2% (HR = 0.72; $p < 0.001$). The incidence of grade 3/4 adverse events was 56% in the ipilimumab arm and there was evidence of increased liver toxicity. Despite the higher incidence of grade 3/4 adverse events, no toxicity-related deaths occurred. In a subsequent analysis, a 5-year OS rate was 18.2% (95% CI 13.6–23.4) for patients receiving ipilimumab plus dacarbazine compared with 8.8% (95% CI 5.7–12.8) for patients treated with dacarbazine alone ($p = 0.002$) [30].

Although currently approved only for metastatic melanoma and as adjuvant therapy for patients with cutaneous melanoma who received complete resection and total regional lymphadenectomy, ipilimumab has been under evaluation as treatment for several malignancies including renal cell carcinoma, NSCLC, and prostate cancer. A review including many of the completed studies concluded there were modest improvements in survival in particular subsets of cancer patients, despite limited clinical benefit [31].

A fully human IgG2 anti-CTLA-4 monoclonal antibody, tremelimumab, has also been investigated in clinical trials but with no significant survival improvement when used as monotherapy in any of the completed studies.

Anti-PD-1/PD-L1 agents

The discovery of PD-1 in 1992, prior to CTLA-4, was met with limited enthusiasm due to an incomplete comprehension of its function as a co-inhibitory receptor that negatively regulates T cell effector function. However, the anti-PD-1 agents pembrolizumab and nivolumab have since become the standard first-line checkpoint inhibitor treatment having shown superior response rates and improved survival with reduced toxicity compared with ipilimumab.

Pembrolizumab is a humanized IgG4 κ -type anti-PD-1 monoclonal antibody. In the randomized phase II KEYNOTE 002 trial that compared pembrolizumab 2 and 10 mg/kg every 3 weeks with investigator choice chemotherapy in patients refractory to ipilimumab, both doses improved PFS and ORR compared with chemotherapy [32]. In the final analysis of this study, improvements in OS versus chemotherapy were non-statistically significant for both pembrolizumab 2 mg/kg (HR 0.86, 95% CI 0.67–1.10, $p = 0.117$) and 10 mg/kg (HR 0.74, 95% CI 0.57–0.96, $p = 0.011$) [33]. Median OS was 13.4 months with pembrolizumab 2 mg/kg (95% CI 11.0–16.4) and 14.7 months (95% CI 11.3–19.5), with pembrolizumab 10 mg/kg compared with 11.0 months (95% CI 8.9–13.8) with chemotherapy, with limited improvement after censoring for crossover. Two-year survival rates were 36% and 38%, versus 30%. PFS, ORR, and duration of response were all improved with pembrolizumab versus chemotherapy, regardless of dose. Pembrolizumab was also shown to be superior to ipilimumab in the randomized phase III KEYNOTE 006 trial [34]. A total of 834 patients with advanced melanoma received pembrolizumab 10 mg/kg every 2 weeks or 3 weeks or ipilimumab 3 mg/kg every 3 weeks. The estimated 6-month PFS rates were 47.3% for pembrolizumab every 2 weeks, 46.4% for pembrolizumab every 3 weeks, and 26.5% for ipilimumab (HR for disease progression, 0.58; $p < 0.001$ for both pembrolizumab regimens versus ipilimumab). An estimated 12-month OS rates were 74.1%, 68.4%, and 58.2%, respectively (HR for death for pembrolizumab every 2 weeks, 0.63; 95% CI, 0.47–0.83; $p = 0.0005$; HR for pembrolizumab every 3 weeks, 0.69; 95% CI, 0.52–0.90; $p = 0.0036$). Response rates were also superior with pembrolizumab every 2 weeks (33.7%) and every 3 weeks (32.9%), versus ipilimumab (11.9%) ($p < 0.001$ for both comparisons). Treatment-related grade 3–5 adverse events were less frequent with pembrolizumab (13.3% and 10.1%) than with ipilimumab (19.9%). After 4 years of follow-up, pembrolizumab continues to provide durable antitumor activity in treatment-naïve and previously treated patients with advanced melanoma, with 86% of patients who are progression-free at 20 months after completing 2 years of pembrolizumab [35].

In addition, based on improved progression-free and overall survival of metastatic NSCLC patients with PD-L1-positive tumors who received pembrolizumab versus either docetaxel- or platinum-based chemotherapy, pembrolizumab obtained accelerated approval in this setting [36, 37]. Accelerated or full approval has also been gained for classical Hodgkin lymphoma, squamous cell carcinoma of the head and neck (SCCHN), urothelial carcinoma, and gastric/gastroesophageal junction adenocarcinoma [38–41].

Nivolumab, a fully human IgG4 κ monoclonal antibody, received FDA approval in 2014, as the first anti-PD-1 therapy for cancer. In melanoma, nivolumab had an ORR of 32% and

1-, 2-, 3-, and 4-year OS rates of 63%, 48%, 42%, and 32%, respectively in the phase I CheckMate-003 trial [42]. In a phase III study of the first-line nivolumab versus dacarbazine in 418 patients with advanced melanoma, nivolumab provided superior OS, with 72.9% of patients in the nivolumab arm and 42.1% in the chemotherapy arm alive at 1 year [43]. Median PFS was 5.1 months with nivolumab versus 2.2 months with dacarbazine (HR for death or progression of disease, 0.43; 95% CI, 0.34–0.56; $p < 0.001$) and ORR was 40.0% (95% CI, 33.3–47.0) versus 13.9% (95% CI, 9.5–19.4) ($p < 0.001$). The incidence of grade 3/4 treatment-related adverse events was lower in the nivolumab arm (11.7% versus 17.6%). A study update reported a 2-year OS of 57.7% with nivolumab versus 26.7% with dacarbazine [44]. Moreover, data from a phase III study (CheckMate-037) in patients with metastatic melanoma showed an ORR of 31.7% with nivolumab compared to 10.6% with investigator choice chemotherapy [45]. Grade 3–4 drug-related serious adverse events were observed in 12 (5%) nivolumab-treated patients and nine (9%) patients in the chemotherapy group. No treatment-related deaths occurred.

Compared with ipilimumab, anti-PD-1 therapy offers a significant improvement in terms of ORR, PFS, and OS, as well as reduced toxicity, and consequently these agents have been widely accepted as a potential first-line treatment of patients with advanced melanoma.

More recently, nivolumab was also approved in the adjuvant setting for completely resected stage III/IV melanoma [46]. Going beyond the treatment of melanoma patients, nivolumab has demonstrated survival benefits over traditional therapies in several phase III trials, leading to its approval as either the first-line or second-line therapy for advanced squamous cell lung cancer (SCLC) and nonsquamous NSCLC, advanced RCC, and recurrent SCCHN [47–50]. Moreover, nivolumab was recently granted accelerated approval for the treatment of advanced urothelial carcinoma, advanced hepatocellular carcinoma (HCC), and metastatic DNA mismatch repair-deficient or microsatellite instability-high colorectal cancer, based on significant objective responses rates in patients from Phase II trials [51–53]. Nivolumab has also become the first ICI for treatment of a hematological malignancy, based on the results of two phase I/II trials demonstrating a combined objective response rate of 65% in nivolumab-treated classical Hodgkin lymphoma patients [54, 55].

The anti-PD-L1 agent durvalumab received accelerated approval as the second-line treatment for progressive metastatic urothelial carcinoma, and full approval for treatment of stage III NSCLC not progressed following concurrent chemo-radiotherapy. In the phase III PACIFIC trial, durvalumab achieved 18-month PFS rates of 44.2% versus 27.0% in the placebo arm [56]. Prior to durvalumab, in 2016, atezolizumab, a fully humanized IgG1 κ monoclonal antibody, received accelerated approval for the treatment of locally advanced or metastatic

urothelial carcinoma and full approval for similar indications of NSCLC, becoming the first anti-PD-L1 immune checkpoint inhibitor anti-PD-L1 to be approved. Indeed, in the case of previously treated NSCLC, in a phase III trial, atezolizumab reached higher OS rates than docetaxel [57], whereas no survival benefit of the second-line atezolizumab versus chemotherapy in advanced urothelial carcinoma patients was obtained in a phase III trial [58]. Another PD-L1 inhibitors, avelumab, a fully human IgG1 λ monoclonal antibody, has recently been approved in the USA, the EU, and Japan for the treatment of metastatic Merkel cell carcinoma (MCC), based on significant and durable objective response rates in phase I/II studies [59]. It is thus the first therapeutic agent specifically approved for use in this indication, and is approved for use independent of line of treatment due to the confirmed objective responses, early and durable, observed in approximately one-third of patients with chemotherapy-refractory metastatic MCC treated with avelumab. Furthermore, interim results from a separate cohort of patients show an objective response rate for avelumab of > 60% in patients who were chemotherapy-naïve.

Combined CTLA-4 and PD-1 inhibition

Anti-CTLA-4 and anti-PD-1 agents increase antitumor immunity through distinct but complementary mechanisms and pre-clinical models have shown that blocking both receptors, as compared with blockade of either alone, significantly improves antitumor responses [60]. A recent analysis reported that combined PD-1 plus CTLA-4 inhibition resulted in better survival outcomes than either as monotherapy, with the exception of OS in the first-line therapy for which single-agent PD-1 inhibition had similar results as combined PD-1 plus CTLA-4 inhibition.

In a phase I dose escalation study with 53 patients (CheckMate-004), the combination of nivolumab and ipilimumab demonstrated 40% with evidence of clinical activity (conventional, unconfirmed, or immune-related response or stable disease for ≥ 24 weeks observed in 65% of patients with advanced melanoma [61]. At the maximum doses that were associated with an acceptable level of adverse events (nivolumab 1 mg/kg and ipilimumab 3 mg/kg), the ORR was 53%. Grade 3/4 treatment-related adverse events occurred in 53% of patients but toxicity was similar to previous experience with ipilimumab monotherapy. Two-year OS of 79% and 3-year OS of 63%, with median OS not been reached, have been reported [62]. In the subsequent CheckMate-069 phase II study, 142 previously untreated patients with metastatic melanoma were randomized to nivolumab plus ipilimumab or ipilimumab alone [63]. Among patients with BRAF wild-type tumors, confirmed ORR was 61% with ipilimumab plus nivolumab versus 11% with ipilimumab alone ($p < 0.001$); complete responses were

reported in 22% of the combination group compared with no patients in the ipilimumab monotherapy. Median PFS was not reached with the combination therapy and was 4.4 months with ipilimumab alone (HR for disease progression or death, 0.40; 95% CI, 0.23–0.68; $p < 0.001$). Similar results for ORR and PFS were also observed in 33 patients with BRAF-mutant tumors. Grade 3–4 treatment-related adverse events were reported in 54% of patients receiving combination therapy compared with 24% of patients receiving ipilimumab. At a median follow-up of 24.5 months, 2-year OS was 63.8% (95% CI 53.3–7.6) with nivolumab plus ipilimumab and 53.6% (95% CI 38.1–66.8) with ipilimumab alone; median OS had not been reached in either group (hazard ratio 0.74, 95% CI 0.43–1.26; $p = 0.26$) [64].

In the CheckMate-067 phase III trial, nivolumab alone or nivolumab plus ipilimumab was compared with ipilimumab alone in 945 previously untreated patients with metastatic melanoma [65]. At a 9-month median follow-up, median PFS was higher with the combination treatment versus ipilimumab alone (11.5 versus 2.9 months, HR 0.42, 95% CI 0.31–0.57) and with nivolumab monotherapy versus ipilimumab alone (6.9 versus 2.9 months, HR 0.57, 95% CI 0.43–0.76). Although the study was not designed to compare the combination of ipilimumab plus nivolumab with nivolumab monotherapy, the median PFS in the combination arm was superior to that of nivolumab monotherapy (median PFS 11.5 versus 6.9 months, HR 0.74 95% CI 0.60–0.92). Median PFS for patients with positive expression of PD-L1 was 14 months for both the combination and nivolumab monotherapy and 4 months for ipilimumab monotherapy; however, the median PFS for patients who were PD-L1 negative was 11.5, 5.3, and 3 months respectively. ORR was 72%, 58%, and 21% for PD-L1-positive patients and 55%, 44%, and 18%, for PD-L1-negative patients receiving combination, nivolumab alone, or ipilimumab alone, respectively. Treatment-related grade 3/4 adverse events were observed in 16.3% of patients in the nivolumab group, 55.0% in the nivolumab plus ipilimumab group, and 27.3% in the ipilimumab group. After longer term follow-up (minimum of 3 years), median OS had not been reached in the combination group and was 37.6 months in the nivolumab group and 19.9 months in the ipilimumab group (HR for death with nivolumab plus ipilimumab versus ipilimumab, 0.55; $p < 0.001$; HR for death with nivolumab versus ipilimumab, 0.65; $p < 0.001$) [66]. Three-year OS rate was 58% in the combination group and 52% in the nivolumab group, as compared with 34% in the ipilimumab group.

Recently, ipilimumab and nivolumab also showed clinically meaningful intracranial efficacy, with an intracranial clinical benefit rate of 57% (95% CI 47–68) in 94 patients with melanoma who had untreated brain metastases enrolled in a phase II trial with a median follow-up of 14.0 months [67].

Nivolumab in combination with ipilimumab has also been approved for patients with intermediate- and poor-risk advanced renal cell cancer based on significantly higher overall survival and objective response rates with nivolumab plus ipilimumab than with sunitinib [68] and patients with microsatellite instability-high or mismatch repair-deficient metastatic colorectal cancer that has progressed following treatment with a fluoropyrimidine, oxaliplatin, and irinotecan. Promising results are coming from phase II/III trials in patients with advanced NSCLC and recurrent SCLC [69, 70]. In patients with stage IV or recurrent NSCLC that was not previously treated with chemotherapy, PFS among patients with a high tumor mutational burden was significantly longer with the combination than with chemotherapy [71]. The 1-year progression-free survival rate was 42.6% with nivolumab plus ipilimumab versus 13.2% with chemotherapy, and the median progression-free survival was 7.2 months (95% confidence interval [CI], 5.5 to 13.2) versus 5.5 months (95% CI, 4.4 to 5.8) (hazard ratio for disease progression or death, 0.58; 97.5% CI, 0.41 to 0.81; $p < 0.001$).

In the KEYNOTE 029 study, pembrolizumab 2 mg/kg in combination with lower dose ipilimumab 1 mg/kg had a manageable toxicity profile and provided robust antitumor activity in 153 patients with advanced melanoma [72] ORR was 61% (95% CI 53–69), estimated 1-year PFS was 69% (95% CI 60–75), and estimated 1-year OS was 89% (95% CI 83–93). Grade 3–4 treatment-related adverse events occurred in 45% of patients and grade 3/4 immune-mediated adverse events occurred in 27% of patients. In a recently reported ongoing trial, 22 patients who had progressed immediately prior on an anti-PD-1-based regimen were treated with pembrolizumab 200 mg plus ipilimumab 1 mg/kg every 3 weeks for 4 doses, then pembrolizumab alone [73]. Among the 17 response-evaluable patients, antitumor activity was shown in 8 patients (45%) with 2 complete responses, 6 partial responses. An additional 5 patients had stable disease for a DCR of 76%. Combination strategy therapy with ICIs is under investigation in several malignancies due to the findings that these checkpoint pathways regulate T cell function by distinct mechanisms and at different stages of T cell differentiation.

Combination therapies involving other ICIs, such as durvalumab plus tremelimumab, are also being investigated in several malignancies with manageable toxicity profiles and antitumor activity, in phase I trial for melanoma [74] and NSCLC [81].

Going beyond anti-CTLA-4 and anti-PD(L)-1s

Many patients fail to respond to ICIs due to intrinsic resistance or have an initial response followed by disease progression due to acquired resistance. Mechanisms of treatment resistance are not well understood. However, patients refractory to anti-PD-1 treatment have been recently shown to have

cancer cells less susceptible to T cell-mediated killing via loss of IFN- γ response elements or MHC class I due to acquired mutations in genes encoding for interferon receptor-associated Janus kinase (JAK) 1, JAK2, or β 2-microglobulin [75]. Anti-PD-1 or anti-CTLA-4 treatment may also cause upregulation of other inhibitory receptors, as emerged in patients with melanoma or prostate tumor, who exhibited upregulation of the inhibitory receptor V domain Ig suppressor of T cell activation (VISTA) on various tumor-infiltrating immune cells after anti-CTLA-4 treatment [76], as well as in patients affected by lung adenocarcinoma refractory to PD-1 treatment, who showed upregulation of the inhibitory receptor TIM-3 on T cells [77]. Recent pre-clinical study in mice revealed another resistance mechanism to anti-PD-1 therapy, consisting of tumor-associated macrophages (TAM) removing the therapeutic antibody from the surface of the T cells *in vivo*, thus making them once again susceptible to inhibitory signaling through the receptor. This mechanism could be partially overcome by administration of Fc receptor-blocking agents prior to treatment [78].

Novel combinations involving other inhibitory receptors are being explored to identify treatments that can overcome primary or acquired resistance to anti-PD-1/PD-L1 and/or reduce toxicity compared to combination therapy with anti-CTLA-4 and anti-PD-1. These include the TIM-3, LAG-3, TIGIT, and B and T lymphocyte-associated protein (BTLA) receptors associated with T cell exhaustion as well as VISTA, whose inhibition promoted antitumor immune responses in murine models, and CD96, which has been shown to inhibit NK cell activity in murine cancer models [79–81].

As a potentially synergistic immune pathway to PD-1/PD-L1, anti-lymphocyte-activation gene (LAG)-3 has emerged as an immune checkpoint receptor that regulates T cell function. The anti-LAG-3 therapy BMS-986016 is being investigated in combination with nivolumab. In an ongoing expansion study of 48 heavily pretreated patients with advanced melanoma who were refractory to or relapsed on anti-PD-1/PDL-1 therapy, the ORR was 12.5% [82].

Another regimen combination under investigation is anti-PD-1 plus IDO inhibitor. IDO is an interferon-gamma (IFN- γ)-induced intracellular enzyme that catalyzes the first and rate-limiting step of tryptophan degradation in the kynurenine pathway [83]. In tumors, depletion of tryptophan and production of kynurenine and other metabolites lead the local tumor microenvironment to an immunosuppressive state that helps tumor cells evade immuno-surveillance. Epacadostat is an oral inhibitor of the IDO-1 enzyme [84] that is being evaluated in combination with both pembrolizumab and nivolumab. In an open-label phase I/II study in multiple tumor types (ECHO-202/KEYNOTE-037), epacadostat plus pembrolizumab showed promising antitumor activity in patients with advanced melanoma [85]. In 54 evaluable patients with melanoma, the ORR was 56% and the disease control

rate (DCR) was 71%. Median PFS was 12.4 months, and 18-month PFS was 49%. Among treatment-naïve patients with advanced disease, ORR was 58% and the DCR was 74%. Epacadostat plus pembrolizumab showed a favorable safety profile, with an incidence of related grade 3/4 toxicity of 20%. This combination is being further evaluated versus pembrolizumab monotherapy in a phase III study of 706 patients with advanced melanoma (ECHO-301/KEYNOTE-252). Similarly, in the open-label phase I/II ECHO-204 study of patients with advanced solid tumors, epacadostat plus nivolumab was generally well tolerated and showed promising activity [86]. In 40 patients with advanced melanoma untreated with immune-therapies, except for ipilimumab, as a first-line therapy, ORR was 63% and the DCR was 88%. Response was observed regardless of PD-L1 expression. Toxicity was manageable, although treatment-related grade 3 rash and treatment-related adverse events (TRAEs) leading to discontinuation were increased with a higher dose of twice daily epacadostat (300 vs. 100 mg). However, the pivotal phase III ECHO-301/KEYNOTE-252 trial of epacadostat in combination with pembrolizumab which enrolled over 700 patients with unresectable or metastatic melanoma did not meet the primary endpoint of improved PFS compared to pembrolizumab monotherapy and the study was prematurely stopped [87]. Other phase III trials of epacadostat in combination with pembrolizumab or nivolumab were also subsequently halted.

Another IDO-1 inhibitor, BMS-986205, has also been tested in combination with nivolumab. In a phase I/IIA trial in patients with cervical, bladder, or other advanced cancers (CA017-003), BMS-986205 plus nivolumab showed an antitumor activity and had a favorable safety profile in 289 heavily pretreated patients, with grade 3/4 TRAEs in 11% of patients and no treatment-related deaths [88]. Phase III development of BMS-986205 has also been revised in light of the failure of epacadostat, with studies in combination with nivolumab in patients with metastatic melanoma, NSCLC, and head and neck cancer having been stopped, although other studies are ongoing.

Another combination therapy to be under investigation is anti-PD1 plus NKTR-314, which is a CD122-biased immunostimulatory cytokine that selectively binds to the IL-2 receptor- β . Biased signaling preferentially activates and expands effector T cells and NK cells over regulatory T cells and increases proliferation of TILs and PD-1 expression on effector T cells in the tumor microenvironment. In the ongoing phase, I/II PIVOT-02 NKTR-214, in combination with nivolumab, showed encouraging antitumor activity with notable ORR in PD-L1-negative patients (42% melanoma, 53% RCC, 60% urothelial), with a low rate of grade 3 TRAEs including immune-mediated adverse events, supporting the evaluation of NKTR-214 plus nivolumab in registrational trials. Moreover, robust translational data confirm rationale for

activation of the immune system in the tumor microenvironment with a conversion of PD-L1-negative tumors to PD-L1 positive on treatment, and an ongoing enrollment in PIVOT-02 is continuing for additional tumor types in immune-therapy-naïve and refractory settings [89].

Macrophages may also interfere with antitumor immunity or even directly restrict therapeutic antibodies [90], thus their depletion through a colony-stimulating factor-1 receptor (CSF-1R) inhibitor is being explored in clinical trials in association with anti-PD-1s after having shown efficacy in a glioblastoma mouse model [91]. Because ICIs mostly work by removing inhibitory stimuli on the immune system rather than directly activating the immune response, combination therapies that include immuno-stimulatory substances may also be suitable for patients. The combination of anti-CTLA-4 with cytokines such as granulocyte-macrophage colony-stimulating factor (GM-CSF) in mouse melanoma models, in fact, resulted in increasing tumor rejection [78, 92]. Since the genetically modified herpes simplex virus talimogene laherparepvec is able to replicate in tumor cells and to release GM-CSF, attracting immune cells into the tumor environment been evaluated in recent clinical trials in combination with either CTLA-4 or PD-1 in advanced-stage melanoma patients, obtaining increased treatment response rates compared to the ICIs alone [93–96, 123–126].

A pivotal role in this direction of immuno-stimulation may be that of the gut microbiome, with administration of intestinal *Bifidobacteria* alone associated with reduced tumor growth in a murine B16 melanoma model by promoting dendritic cell-mediated CD8+ T cell responses. In addition, administration of *B. fragilis* to sterile mice treated with anti-CTLA-4 resulted in reduced tumor growth [97]. Moreover, clinical studies associated the presence of fecal *A. muciniphila* with a favorable outcome in anti-PD-1 treatment [98]. These findings suggest that patients may improve their response to ICIs treatment with an appropriate management of their intestinal flora, although ongoing and further studies are waited to confirm clinical efficacy.

Conclusion

Although ICIs have raised the life expectancy for cancer patients, toxicity and mortality still represent a challenge for researchers and clinicians. Further studies in the huge field of immuno-oncology are needed in order to maximize patient outcomes. We envisage that knowledge about baseline antitumor immunity could provide new insight for the selection of patients who are most likely to respond, leading to the use of ICIs with other complementary drugs to help those patients who are, instead, less likely to respond to the current regimens.

Authors' contributions Ottaviano Margaret wrote the manuscript; she acted as corresponding author;

De Placido Sabino provided to data interpretation and reference checking;

Ascierto Paolo Antonio provided to conceptualization of work and its realization; he also checked the references.

Compliance with ethical standards

All procedures performed in studies involving human participants were in accordance with the ethical standards of the institutional and/or national research committee and with the 1964 Helsinki declaration and its later amendments or comparable ethical standards. For this review formal consent is not required.

Conflict of interest Ottaviano Margaret and De Placido Sabino have not potential conflicts of interest.

Ascierto Paolo Antonio has a consultant/advisory role for Bristol-Myers Squibb, Roche-Genentech, Merck Sharp & Dohme, Novartis, Amgen, Array, Merck Serono, Pierre-Fabre, Incyte, NewLink Genetics, Genmab, Medimmune, AstraZeneca, Syndax, Sun Pharma, Sanofi, Idera, and Ultimovacs. He also received research funds from Bristol-Myers Squibb, Roche-Genentech, and Array.

Publisher's note Springer Nature remains neutral with regard to jurisdictional claims in published maps and institutional affiliations.

References

1. Drake CG, Jaffee E, Pardoll DM (2006) Mechanisms of immune evasion by tumors. *Adv Immunol* 90:51–81. [https://doi.org/10.1016/S0065-2776\(06\)90002-9](https://doi.org/10.1016/S0065-2776(06)90002-9)
2. Couzin-Frankel J (2013) Breakthrough of the year 2013. Cancer immunotherapy. *Science* 342(6165):1432–1433. <https://doi.org/10.1126/science.342.6165.1432>
3. Buchbinder EI, Desai A (2016) CTLA-4 and PD-1 pathways: similarities, differences, and implications of their inhibition. *Am J Clin Oncol* 39(1):98–106. <https://doi.org/10.1097/COC.0000000000000239>
4. Smith JL Jr, Stehlin JS Jr (1965) Spontaneous regression of primary malignant melanomas with regional metastases. *Cancer* 18(11):1399–1415
5. Chan DV, Gibson HM, Aufiero BM, Wilson AJ, Hafner MS, Mi QS, Wong HK (2014) Differential CTLA-4 expression in human CD4+ versus CD8+ T cells is associated with increased NFAT1 and inhibition of CD4+ proliferation. *Genes Immun* 15(1):25–32. <https://doi.org/10.1038/gene.2013.57>
6. Leung HT, Bradshaw J, Cleaveland JS, Linsley PS (1995) Cytotoxic T lymphocyte-associated molecule-4, a high-avidity receptor for CD80 and CD86, contains an intracellular localization motif in its cytoplasmic tail. *J Biol Chem* 270(42):25107–25114
7. Rudd CE, Taylor A, Schneider H (2009) CD28 and CTLA-4 coreceptor expression and signal transduction. *Immunol Rev* 229(1):12–26. <https://doi.org/10.1111/j.1600-065X.2009.00770.x>
8. Qureshi OS, Zheng Y, Nakamura K, Attridge K, Manzotti C, Schmidt EM, Baker J, Jeffery LE, Kaur S, Briggs Z, Hou TZ, Futter CE, Anderson G, Walker LS, Sansom DM (2011) Trans-endocytosis of CD80 and CD86: a molecular basis for the cell-extrinsic function of CTLA-4. *Science* 332(6029):600–603. <https://doi.org/10.1126/science.1202947>
9. Wing K, Onishi Y, Prieto-Martin P, Yamaguchi T, Miyara M, Fehervari Z, Nomura T, Sakaguchi S (2008) CTLA-4 control over

- Foxp3+ regulatory T cell function. *Science* 322(5899):271–275. <https://doi.org/10.1126/science.1160062>
10. Waterhouse P, Penninger JM, Timms E, Wakeham A, Shahinian A, Lee KP, Thompson CB, Griesser H, Mak TW (1995) Lymphoproliferative disorders with early lethality in mice deficient in Ctla-4. *Science* 270(5238):985–988
 11. Gough SC, Walker LS, Sansom DM (2005) CTLA4 gene polymorphism and autoimmunity. *Immunol Rev* 204:102–115. <https://doi.org/10.1111/j.0105-2896.2005.00249.x>
 12. Nakamoto N, Cho H, Shaked A, Olthoff K, Valiga ME, Kaminski M, Gostick E, Price DA, Freeman GJ, Wherry EJ, Chang KM (2009) Synergistic reversal of intrahepatic HCV-specific CD8 T cell exhaustion by combined PD-1/CTLA-4 blockade. *PLoS Pathog* 5(2):e1000313. <https://doi.org/10.1371/journal.ppat.1000313>
 13. Curran MA, Montalvo W, Yagita H, Allison JP (2010) PD-1 and CTLA-4 combination blockade expands infiltrating T cells and reduces regulatory T and myeloid cells within B16 melanoma tumors. *Proc Natl Acad Sci U S A* 107(9):4275–4280. <https://doi.org/10.1073/pnas.0915174107>
 14. Nishimura H, Nose M, Hiai H, Minato N, Honjo T (1999) Development of lupus-like autoimmune diseases by disruption of the PD-1 gene encoding an ITIM motif-carrying immunoreceptor. *Immunity* 11(2):141–151
 15. Freeman GJ, Long AJ, Iwai Y, Bourque K, Chernova T, Nishimura H, Fitz LJ, Malenkovich N, Okazaki T, Byrne MC, Horton HF, Fouser L, Carter L, Ling V, Bowman MR, Carreno BM, Collins M, Wood CR, Honjo T (2000) Engagement of the PD-1 immunoinhibitory receptor by a novel B7 family member leads to negative regulation of lymphocyte activation. *J Exp Med* 192(7):1027–1034
 16. Latchman Y, Wood CR, Chernova T, Chaudhary D, Borde M, Chernova I, Iwai Y, Long AJ, Brown JA, Nunes R, Greenfield EA, Bourque K, Bousiotis VA, Carter LL, Carreno BM, Malenkovich N, Nishimura H, Okazaki T, Honjo T, Sharpe AH, Freeman GJ (2001) PD-L2 is a second ligand for PD-1 and inhibits T cell activation. *Nat Immunol* 2(3):261–268. <https://doi.org/10.1038/85330>
 17. Goldberg MV, Maris CH, Hipkiss EL, Flies AS, Zhen L, Tuder RM, Grosso JF, Harris TJ, Getnet D, Whartenby KA, Brockstedt DG, Dubensky TW Jr, Chen L, Pardoll DM, Drake CG (2007) Role of PD-1 and its ligand, B7-H1, in early fate decisions of CD8 T cells. *Blood* 110(1):186–192. <https://doi.org/10.1182/blood-2006-12-062422>
 18. Francisco LM, Salinas VH, Brown KE, Vanguri VK, Freeman GJ, Kuchroo VK, Sharpe AH (2009) PD-L1 regulates the development, maintenance, and function of induced regulatory T cells. *J Exp Med* 206(13):3015–3029. <https://doi.org/10.1084/jem.20090847>
 19. Blank C, Brown I, Peterson AC, Spiotto M, Iwai Y, Honjo T, Gajewski TF (2004) PD-L1/B7H-1 inhibits the effector phase of tumor rejection by T cell receptor (TCR) transgenic CD8+ T cells. *Cancer Res* 64(3):1140–1145
 20. Iwai Y, Terawaki S, Ikegawa M, Okazaki T, Honjo T (2003) PD-1 inhibits antiviral immunity at the effector phase in the liver. *J Exp Med* 198(1):39–50. <https://doi.org/10.1084/jem.20022235>
 21. Barber DL, Wherry EJ, Masopust D, Zhu B, Allison JP, Sharpe AH, Freeman GJ, Ahmed R (2006) Restoring function in exhausted CD8 T cells during chronic viral infection. *Nature* 439(7077):682–687. <https://doi.org/10.1038/nature04444>
 22. Ahmadzadeh M, Johnson LA, Heemskerk B, Wunderlich JR, Dudley ME, White DE, Rosenberg SA (2009) Tumor antigen-specific CD8 T cells infiltrating the tumor express high levels of PD-1 and are functionally impaired. *Blood* 114(8):1537–1544. <https://doi.org/10.1182/blood-2008-12-195792>
 23. Peggs KS, Quezada SA, Chambers CA, Korman AJ, Allison JP (2009) Blockade of CTLA-4 on both effector and regulatory T cell compartments contributes to the antitumor activity of anti-CTLA-4 antibodies. *J Exp Med* 206(8):1717–1725. <https://doi.org/10.1084/jem.20082492>
 24. Wei SC, Levine JH, Cogdill AP, Zhao Y, Anang NAS, Andrews MC, Sharma P, Wang J, Wargo JA, Pe'er D, Allison JP (2017) Distinct cellular mechanisms underlie anti-CTLA-4 and anti-PD-1 checkpoint blockade. *Cell* 170(6):1120–1133 e1117. <https://doi.org/10.1016/j.cell.2017.07.024>
 25. Hodi FS, O'Day SJ, McDermott DF, Weber RW, Sosman JA, Haanen JB, Gonzalez R, Robert C, Schadendorf D, Hassel JC, Akerley W, van den Eertwegh AJ, Lutzky J, Lorigan P, Vaubel JM, Linette GP, Hogg D, Ottensmeier CH, Lebbe C, Peschel C, Quirt I, Clark JI, Wolchok JD, Weber JS, Tian J, Yellin MJ, Nichol GM, Hoos A, Urbaniak WJ (2010) Improved survival with ipilimumab in patients with metastatic melanoma. *N Engl J Med* 363(8):711–723. <https://doi.org/10.1056/NEJMoa1003466>
 26. Phan GQ, Yang JC, Sherry RM, Hwu P, Topalian SL, Schwartzentruber DJ, Restifo NP, Haworth LR, Seipp CA, Freezer LJ, Morton KE, Mavroukakis SA, Duray PH, Steinberg SM, Allison JP, Davis TA, Rosenberg SA (2003) Cancer regression and autoimmunity induced by cytotoxic T lymphocyte-associated antigen 4 blockade in patients with metastatic melanoma. *Proc Natl Acad Sci U S A* 100(14):8372–8377. <https://doi.org/10.1073/pnas.1533209100>
 27. Schadendorf D, Hodi FS, Robert C, Weber JS, Margolin K, Hamid O, Patt D, Chen TT, Berman DM, Wolchok JD (2015) Pooled analysis of long-term survival data from phase II and phase III trials of ipilimumab in unresectable or metastatic melanoma. *J Clin Oncol* 33(17):1889–1894. <https://doi.org/10.1200/JCO.2014.56.2736>
 28. Ascierto PA, Del Vecchio M, Robert C, Mackiewicz A, Chiarion-Sileni V, Arance A, Lebbe C, Bastholt L, Hamid O, Rutkowski P, McNeil C, Garbe C, Loquai C, Dreno B, Thomas L, Grob JJ, Litzky G, Nyakas M, Gutzmer R, Pikiel J, Grange F, Hoeller C, Ferraresi V, Smylie M, Schadendorf D, Mortier L, Svane IM, Hennicken D, Qureshi A, Maio M (2017) Ipilimumab 10 mg/kg versus ipilimumab 3 mg/kg in patients with unresectable or metastatic melanoma: a randomised, double-blind, multicentre, phase 3 trial. *Lancet Oncol* 18(5):611–622. [https://doi.org/10.1016/S1470-2045\(17\)30231-0](https://doi.org/10.1016/S1470-2045(17)30231-0)
 29. Robert C, Thomas L, Bondarenko I, O'Day S, Weber J, Garbe C, Lebbe C, Baurain JF, Testori A, Grob JJ, Davidson N, Richards J, Maio M, Hauschild A, Miller WH Jr, Gascon P, Lotem M, Harmankaya K, Ibrahim R, Francis S, Chen TT, Humphrey R, Hoos A, Wolchok JD (2011) Ipilimumab plus dacarbazine for previously untreated metastatic melanoma. *N Engl J Med* 364(26):2517–2526. <https://doi.org/10.1056/NEJMoa1104621>
 30. Maio M, Grob JJ, Aamdal S, Bondarenko I, Robert C, Thomas L, Garbe C, Chiarion-Sileni V, Testori A, Chen TT, Tschanka M, Wolchok JD (2015) Five-year survival rates for treatment-naïve patients with advanced melanoma who received ipilimumab plus dacarbazine in a phase III trial. *J Clin Oncol* 33(10):1191–1196. <https://doi.org/10.1200/JCO.2014.56.6018>
 31. Topalian SL, Drake CG, Pardoll DM (2015) Immune checkpoint blockade: a common denominator approach to cancer therapy. *Cancer Cell* 27(4):450–461. <https://doi.org/10.1016/j.ccell.2015.03.001>
 32. Ribas A, Puzanov I, Dummer R, Schadendorf D, Hamid O, Robert C, Hodi FS, Schachter J, Pavlick AC, Lewis KD, Cranmer LD, Blank CU, O'Day SJ, Ascierto PA, Salama AK, Margolin KA, Loquai C, Eigentler TK, Gangadhar TC, Carlino MS, Agarwala SS, Moschos SJ, Sosman JA, Goldinger SM, Shapira-Frommer R, Gonzalez R, Kirkwood JM, Wolchok JD, Eggermont A, Li XN, Zhou W, Zernhelt AM, Lis J, Ebbinghaus S, Kang SP, Daud A (2015) Pembrolizumab versus investigator-choice chemotherapy for ipilimumab-refractory melanoma (KEYNOTE-002): a randomised, controlled, phase 2 trial. *Lancet Oncol* 16(8):908–918. [https://doi.org/10.1016/S1470-2045\(15\)00083-2](https://doi.org/10.1016/S1470-2045(15)00083-2)

33. Hamid O, Puzanov I, Dummer R, Schachter J, Daud A, Schadendorf D, Blank C, Cranmer LD, Robert C, Pavlick AC, Gonzalez R, Hodi FS, Ascierto PA, Salama A, Margolin KA, Gangadhar TC, Wei Z, Ebbinghaus SW, Ibrahim N, Ribas A (2016) Final overall survival for KEYNOTE-002: pembrolizumab (pembro) versus investigator-choice chemotherapy (chemo) for ipilimumab (ipi)-refractory melanoma. *Ann Oncol* 27(suppl_6):11070-11070. <https://doi.org/10.1093/annonc/mdw379.02>
34. Robert C, Schachter J, Long GV, Arance A, Grob JJ, Mortier L, Daud A, Carlino MS, McNeil C, Lotem M, Larkin J, Lorigan P, Neyns B, Blank CU, Hamid O, Mateus C, Shapira-Frommer R, Kosh M, Zhou H, Ibrahim N, Ebbinghaus S, Ribas A, investigators K (2015) Pembrolizumab versus ipilimumab in advanced melanoma. *N Engl J Med* 372(26):2521–2532. <https://doi.org/10.1056/NEJMoa1503093>
35. Long GV, Schachter J, Ribas A, Arance AM, Grob J-J, Mortier L, Daud A, Carlino MS, McNeil CM, Lotem M, Larkin JMG, Lorigan P, Neyns B, Blank CU, Petrella TM, Hamid O, Anderson J, Krepler C, Ibrahim N, Robert C (2018) 4-year survival and outcomes after cessation of pembrolizumab (pembro) after 2-years in patients (pts) with ipilimumab (ipi)-naive advanced melanoma in KEYNOTE-006. 36(15_suppl):9503–9503. https://doi.org/10.1200/JCO.2018.36.15_suppl.9503
36. Herbst RS, Baas P, Kim DW, Felip E, Perez-Gracia JL, Han JY, Molina J, Kim JH, Arvis CD, Ahn MJ, Majem M, Fidler MJ, de Castro G Jr, Garrido M, Lubiniecki GM, Shentu Y, Im E, Dolled-Filhart M, Garon EB (2016) Pembrolizumab versus docetaxel for previously treated, PD-L1-positive, advanced non-small-cell lung cancer (KEYNOTE-010): a randomised controlled trial. *Lancet* 387(10027):1540–1550. [https://doi.org/10.1016/S0140-6736\(15\)01281-7](https://doi.org/10.1016/S0140-6736(15)01281-7)
37. Reck M, Rodriguez-Abreu D, Robinson AG, Hui R, Csozsi T, Fulop A, Gottfried M, Peled N, Taffeshi A, Cuffe S, O'Brien M, Rao S, Hotta K, Leiby MA, Lubiniecki GM, Shentu Y, Rangwala R, Brahmer JR, Investigators K (2016) Pembrolizumab versus chemotherapy for PD-L1-positive non-small-cell lung cancer. *N Engl J Med* 375(19):1823–1833. <https://doi.org/10.1056/NEJMoa1606774>
38. Chen R, Zinzani PL, Fanale MA, Armand P, Johnson NA, Brice P, Radford J, Ribrag V, Molin D, Vassilakopoulos TP, Tomita A, von Tresckow B, Shipp MA, Zhang Y, Ricart AD, Balakumaran A, Moskowitz CH, Keynote (2017) Phase II study of the efficacy and safety of pembrolizumab for relapsed/refractory classic Hodgkin lymphoma. *J Clin Oncol* 35(19):2125–2132. <https://doi.org/10.1200/JCO.2016.72.1316>
39. Chow LQM, Haddad R, Gupta S, Mahipal A, Mehra R, Tahara M, Berger R, Eder JP, Burtneis B, Lee SH, Keam B, Kang H, Muro K, Weiss J, Geva R, Lin CC, Chung HC, Meister A, Dolled-Filhart M, Pathiraja K, Cheng JD, Seiwert TY (2016) Antitumor activity of pembrolizumab in biomarker-unselected patients with recurrent and/or metastatic head and neck squamous cell carcinoma: results from the phase Ib KEYNOTE-012 expansion cohort. *J Clin Oncol* 34(32):3838–3845. <https://doi.org/10.1200/JCO.2016.68.1478>
40. Bellmunt J, de Wit R, Vaughn DJ, Fradet Y, Lee JL, Fong L, Vogelzang NJ, Climent MA, Petrylak DP, Choueiri TK, Necchi A, Gerritsen W, Gurney H, Quinn DI, Culine S, Sternberg CN, Mai Y, Poehlein CH, Perini RF, Bajorin DF, Investigators K (2017) Pembrolizumab as second-line therapy for advanced urothelial carcinoma. *N Engl J Med* 376(11):1015–1026. <https://doi.org/10.1056/NEJMoa1613683>
41. Fuchs CS, Doi T, Jang RW, Muro K, Satoh T, Machado M, Sun W, Jalal SI, Shah MA, Metges JP, Garrido M, Golan T, Mandala M, Wainberg ZA, Catenacci DV, Ohtsu A, Shitara K, Geva R, Bleeker J, Ko AH, Ku G, Philip P, Enzinger PC, Bang YJ, Levitan D, Wang J, Rosales M, Dalal RP, Yoon HH (2018) Safety and efficacy of pembrolizumab monotherapy in patients with previously treated advanced gastric and gastroesophageal junction cancer: phase 2 clinical KEYNOTE-059 trial. *JAMA Oncol* 4(5):e180013. <https://doi.org/10.1001/jamaoncol.2018.0013>
42. Topalian SL, Hodi FS, Brahmer JR, Gettinger SN, Smith DC, McDermott DF, Powderly JD, Carvajal RD, Sosman JA, Atkins MB, Leming PD, Spigel DR, Antonia SJ, Horn L, Drake CG, Pardoll DM, Chen L, Sharfman WH, Anders RA, Taube JM, McMiller TL, Xu H, Korman AJ, Jure-Kunkel M, Agrawal S, McDonald D, Kollia GD, Gupta A, Wigginton JM, Sznol M (2012) Safety, activity, and immune correlates of anti-PD-1 antibody in cancer. *N Engl J Med* 366(26):2443–2454. <https://doi.org/10.1056/NEJMoa1200690>
43. Robert C, Ascierto PA, Maio M, Hernberg M, Schmidt H, Waxman I, Garbe C, Lebbé C, Hauschild A (2013) A phase III, randomized, double-blind study of nivolumab (anti-PD-1; BMS-936558; ONO-4538) versus dacarbazine in patients (pts) with previously untreated, unresectable, or metastatic melanoma (MEL). 31(15_suppl):TPS9106-TPS9106. https://doi.org/10.1200/jco.2013.31.15_suppl.tps9106
44. Long GV, Atkinson V, Ascierto PA, Robert C, Hassel JC, Rutkowski P, Savage KJ, Taylor F, Coon C, Gilloteau I, Dastani HB, Waxman IM, Abernethy AP (2016) Effect of nivolumab on health-related quality of life in patients with treatment-naive advanced melanoma: results from the phase III CheckMate 066 study. *Ann Oncol* 27(10):1940–1946. <https://doi.org/10.1093/annonc/mdw265>
45. Weber JS, D'Angelo SP, Minor D, Hodi FS, Gutzmer R, Neyns B, Hoeller C, Khushalani NI, Miller WH Jr, Lao CD, Linette GP, Thomas L, Lorigan P, Grossmann KF, Hassel JC, Maio M, Sznol M, Ascierto PA, Mohr P, Chmielowski B, Bryce A, Svane IM, Grob JJ, Krackhardt AM, Horak C, Lambert A, Yang AS, Larkin J (2015) Nivolumab versus chemotherapy in patients with advanced melanoma who progressed after anti-CTLA-4 treatment (CheckMate 037): a randomised, controlled, open-label, phase 3 trial. *Lancet Oncol* 16(4):375–384. [https://doi.org/10.1016/S1470-2045\(15\)70076-8](https://doi.org/10.1016/S1470-2045(15)70076-8)
46. Weber JS, Mandala M, Del Vecchio M, Gogas HJ, Arance AM, Cowey CL, Dalle S, Schenker M, Chiarion-Sileni V, Marquez-Rodas I, Grob JJ, Butler MO, Middleton MR, Maio M, Atkinson V, Queirolo P, Gonzalez R, Kudchadkar RR, Smylie M, Meyer N, Mortier L, Atkins MB, Long GV, Bhatia S, Lebbe C, Rutkowski P, Yokota K, Yamazaki N, Kim TM, de Pril V, Sabater J, Qureshi A, Larkin J, Ascierto PA, CheckMate C (2017) Adjuvant Nivolumab versus Ipilimumab in resected stage III or IV melanoma. *N Engl J Med* 377(19):1824–1835. <https://doi.org/10.1056/NEJMoa1709030>
47. Brahmer J, Reckamp KL, Baas P, Crino L, Eberhardt WE, Poddubskaya E, Antonia S, Pluzanski A, Vokes EE, Holgado E, Waterhouse D, Ready N, Gainor J, Aren Frontera O, Havel L, Steins M, Garassino MC, Aerts JG, Domine M, Paz-Ares L, Reck M, Baudelet C, Harbison CT, Lestini B, Spigel DR (2015) Nivolumab versus docetaxel in advanced squamous-cell non-small-cell lung cancer. *N Engl J Med* 373(2):123–135. <https://doi.org/10.1056/NEJMoa1504627>
48. Borghaei H, Paz-Ares L, Horn L, Spigel DR, Steins M, Ready NE, Chow LQ, Vokes EE, Felip E, Holgado E, Barlesi F, Kohlhauf M, Arieta O, Burgio MA, Fayette J, Lena H, Poddubskaya E, Gerber DE, Gettinger SN, Rudin CM, Rizvi N, Crino L, Blumenschein GR Jr, Antonia SJ, Dorange C, Harbison CT, Graf Finckenstein F, Brahmer JR (2015) Nivolumab versus docetaxel in advanced nonsquamous non-small-cell lung cancer. *N Engl J Med* 373(17):1627–1639. <https://doi.org/10.1056/NEJMoa1507643>
49. Motzer RJ, Escudier B, McDermott DF, George S, Hammers HJ, Srinivas S, Tsykodi SS, Sosman JA, Procopio G, Plimack ER, Castellano D, Choueiri TK, Gurney H, Donskov F, Bono P, Wagstaff J, Gaurer TC, Ueda T, Tomita Y, Schutz FA,

- Kollmannsberger C, Larkin J, Ravaud A, Simon JS, Xu LA, Waxman IM, Sharma P, CheckMate I (2015) Nivolumab versus everolimus in advanced renal-cell carcinoma. *N Engl J Med* 373(19):1803–1813. <https://doi.org/10.1056/NEJMoa1510665>
50. Ferris R, Gillison ML (2017) Nivolumab for squamous-cell cancer of head and neck. *N Engl J Med* 376(6):596–596. <https://doi.org/10.1056/NEJMc1615565>
 51. Sharma P, Retz M, Siefker-Radtke A, Baron A, Necchi A, Bedke J, Plimack ER, Vaena D, Grimm MO, Bracarda S, Arranz JA, Pal S, Ohyama C, Saci A, Qu X, Lambert A, Krishnan S, Azrilevich A, Galsky MD (2017) Nivolumab in metastatic urothelial carcinoma after platinum therapy (CheckMate 275): a multicentre, single-arm, phase 2 trial. *Lancet Oncol* 18(3):312–322. [https://doi.org/10.1016/S1470-2045\(17\)30065-7](https://doi.org/10.1016/S1470-2045(17)30065-7)
 52. El-Khoueiry AB, Sangro B, Yau T, Crocenzi TS, Kudo M, Hsu C, Kim TY, Choo SP, Trojan J, Welling THR, Meyer T, Kang YK, Yeo W, Chopra A, Anderson J, Dela Cruz C, Lang L, Neely J, Tang H, Dastani HB, Melero I (2017) Nivolumab in patients with advanced hepatocellular carcinoma (CheckMate 040): an open-label, non-comparative, phase 1/2 dose escalation and expansion trial. *Lancet* 389(10088):2492–2502. [https://doi.org/10.1016/S0140-6736\(17\)31046-2](https://doi.org/10.1016/S0140-6736(17)31046-2)
 53. Overman MJ, McDermott R, Leach JL, Lonardi S, Lenz HJ, Morse MA, Desai J, Hill A, Axelson M, Moss RA, Goldberg MV, Cao ZA, Ledezne JM, Maglinte GA, Kopetz S, Andre T (2017) Nivolumab in patients with metastatic DNA mismatch repair-deficient or microsatellite instability-high colorectal cancer (CheckMate 142): an open-label, multicentre, phase 2 study. *Lancet Oncol* 18(9):1182–1191. [https://doi.org/10.1016/S1470-2045\(17\)30422-9](https://doi.org/10.1016/S1470-2045(17)30422-9)
 54. Ansell SM, Lesokhin AM, Borrello I, Halwani A, Scott EC, Gutierrez M, Schuster SJ, Millenson MM, Cattray D, Freeman GJ, Rodig SJ, Chapuy B, Ligon AH, Zhu L, Grosso JF, Kim SY, Timmerman JM, Shipp MA, Armand P (2015) PD-1 blockade with nivolumab in relapsed or refractory Hodgkin's lymphoma. *N Engl J Med* 372(4):311–319. <https://doi.org/10.1056/NEJMoa1411087>
 55. Younes A, Santoro A, Shipp M, Zinzani PL, Timmerman JM, Ansell S, Armand P, Fanale M, Ratanatharathorn V, Kuruvilla J, Cohen JB, Collins G, Savage KJ, Trneny M, Kato K, Farsaci B, Parker SM, Rodig S, Roemer MG, Ligon AH, Engert A (2016) Nivolumab for classical Hodgkin's lymphoma after failure of both autologous stem-cell transplantation and brentuximab vedotin: a multicentre, multicohort, single-arm phase 2 trial. *Lancet Oncol* 17(9):1283–1294. [https://doi.org/10.1016/S1470-2045\(16\)30167-X](https://doi.org/10.1016/S1470-2045(16)30167-X)
 56. Antonia SJ, Villegas A, Daniel D, Vicente D, Murakami S, Hui R, Yokoi T, Chiappori A, Lee KH, de Wit M, Cho BC, Bourhaha M, Quantin X, Tokito T, Mekhail T, Planchard D, Kim YC, Karapetis CS, Hires S, Ostoros G, Kubota K, Gray JE, Paz-Ares L, de Castro Carpeno J, Wadsworth C, Melillo G, Jiang H, Huang Y, Dennis PA, Ozguroglu M, Investigators P (2017) Durvalumab after chemoradiotherapy in stage III non-small-cell lung cancer. *N Engl J Med* 377(20):1919–1929. <https://doi.org/10.1056/NEJMoa1709937>
 57. Rittmeyer A, Barlesi F, Waterkamp D, Park K, Ciardiello F, von Pawel J, Gadgeel SM, Hida T, Kowalski DM, Dols MC, Cortinovis DL, Leach J, Polikoff J, Barrios C, Kabbinnar F, Frontera OA, De Marinis F, Turna H, Lee JS, Ballinger M, Kowanetz M, He P, Chen DS, Sandler A, Gandara DR, Group OAKS (2017) Atezolizumab versus docetaxel in patients with previously treated non-small-cell lung cancer (OAK): a phase 3, open-label, multicentre randomised controlled trial. *Lancet* 389(10066):255–265. [https://doi.org/10.1016/S0140-6736\(16\)32517-X](https://doi.org/10.1016/S0140-6736(16)32517-X)
 58. Powles T, Duran I, van der Heijden MS, Loriot Y, Vogelzang NJ, De Giorgi U, Oudard S, Retz MM, Castellano D, Bamias A, Flechon A, Gravis G, Hussain S, Takano T, Leng N, Kadel EE III, Banchereau R, Hegde PS, Mariathasan S, Cui N, Shen X, Derleth CL, Green MC, Ravaud A (2018) Atezolizumab versus chemotherapy in patients with platinum-treated locally advanced or metastatic urothelial carcinoma (IMvigor211): a multicentre, open-label, phase 3 randomised controlled trial. *Lancet* 391(10122):748–757. [https://doi.org/10.1016/S0140-6736\(17\)33297-X](https://doi.org/10.1016/S0140-6736(17)33297-X)
 59. Kaufman HL, Russell J, Hamid O, Bhatia S, Terheyden P, D'Angelo SP, Shih KC, Lebbe C, Linette GP, Milella M, Brownell I, Lewis KD, Lorch JH, Chin K, Mahnke L, von Heydebreck A, Cuillerot JM, Nghiem P (2016) Avelumab in patients with chemotherapy-refractory metastatic Merkel cell carcinoma: a multicentre, single-group, open-label, phase 2 trial. *Lancet Oncol* 17(10):1374–1385. [https://doi.org/10.1016/S1470-2045\(16\)30364-3](https://doi.org/10.1016/S1470-2045(16)30364-3)
 60. Selby MJ, Engelhardt JJ, Johnston RJ, Lu LS, Han M, Thudium K, Yao D, Quigley M, Valle J, Wang C, Chen B, Cardarelli PM, Blanset D, Korman AJ (2016) Preclinical development of ipilimumab and nivolumab combination immunotherapy: mouse tumor models, in vitro functional studies, and cynomolgus macaque toxicology. *PLoS One* 11(9):e0161779. <https://doi.org/10.1371/journal.pone.0161779>
 61. Wolchok JD, Kluger H, Callahan MK, Postow MA, Rizvi NA, Lesokhin AM, Segal NH, Ariyan CE, Gordon RA, Reed K, Burke MM, Caldwell A, Kronenberg SA, Agunwamba BU, Zhang X, Lowy I, Inzunza HD, Feely W, Horak CE, Hong Q, Korman AJ, Wigginton JM, Gupta A, Sznol M (2013) Nivolumab plus ipilimumab in advanced melanoma. *N Engl J Med* 369(2):122–133. <https://doi.org/10.1056/NEJMoa1302369>
 62. Callahan MK, Kluger H, Postow MA, Segal NH, Lesokhin A, Atkins MB, Kirkwood JM, Krishnan S, Bhorre R, Horak C, Wolchok JD, Sznol M (2018) Nivolumab plus ipilimumab in patients with advanced melanoma: updated survival, response, and safety data in a phase I dose-escalation study. *36 (4):391–398*. [doi:https://doi.org/10.1200/jco.2017.72.2850](https://doi.org/10.1200/jco.2017.72.2850)
 63. Postow MA, Chesney J, Pavlick AC, Robert C, Grossmann K, McDermott D, Linette GP, Meyer N, Giguere JK, Agarwala SS, Shaheen M, Ernstoff MS, Minor D, Salama AK, Taylor M, Ott PA, Rollin LM, Horak C, Gagnier P, Wolchok JD, Hodi FS (2015) Nivolumab and ipilimumab versus ipilimumab in untreated melanoma. *N Engl J Med* 372(21):2006–2017. <https://doi.org/10.1056/NEJMoa1414428>
 64. Hodi FS, Chesney J, Pavlick AC, Robert C, Grossmann KF, McDermott DF, Linette GP, Meyer N, Giguere JK, Agarwala SS, Shaheen M, Ernstoff MS, Minor DR, Salama AK, Taylor MH, Ott PA, Horak C, Gagnier P, Jiang J, Wolchok JD, Postow MA (2016) Combined nivolumab and ipilimumab versus ipilimumab alone in patients with advanced melanoma: 2-year overall survival outcomes in a multicentre, randomised, controlled, phase 2 trial. *Lancet Oncol* 17(11):1558–1568. [https://doi.org/10.1016/S1470-2045\(16\)30366-7](https://doi.org/10.1016/S1470-2045(16)30366-7)
 65. Larkin J, Chiarion-Sileni V, Gonzalez R, Grob JJ, Cowey CL, Lao CD, Schadendorf D, Dummer R, Smylie M, Rutkowski P, Ferrucci PF, Hill A, Wagstaff J, Carlino MS, Haanen JB, Maio M, Marquez-Rodas I, McArthur GA, Ascierto PA, Long GV, Callahan MK, Postow MA, Grossmann K, Sznol M, Dreno B, Bastholt L, Yang A, Rollin LM, Horak C, Hodi FS, Wolchok JD (2015) Combined nivolumab and ipilimumab or monotherapy in untreated melanoma. *N Engl J Med* 373(1):23–34. <https://doi.org/10.1056/NEJMoa1504030>
 66. Wolchok JD, Chiarion-Sileni V, Gonzalez R, Rutkowski P, Grob JJ, Cowey CL, Lao CD, Wagstaff J, Schadendorf D, Ferrucci PF, Smylie M, Dummer R, Hill A, Hogg D, Haanen J, Carlino MS, Bechter O, Maio M, Marquez-Rodas I, Guidoboni M, McArthur G, Lebbe C, Ascierto PA, Long GV, Cebon J, Sosman J, Postow MA, Callahan MK, Walker D, Rollin L, Bhorre R, Hodi FS, Larkin J (2017) Overall survival with combined nivolumab and ipilimumab in advanced melanoma. *N Engl J Med* 377(14):1345–1356. <https://doi.org/10.1056/NEJMoa1709684>

67. Tawbi HA, Forsyth PA, Algazi A, Hamid O, Hodi FS, Moschos SJ, Khushalani NI, Lewis K, Lao CD, Postow MA, Atkins MB, Ernstoff MS, Reardon DA, Puzanov I, Kudchadkar RR, Thomas RP, Tarhini A, Pavlick AC, Jiang J, Avila A, Demelo S, Margolin K (2018) Combined nivolumab and ipilimumab in melanoma metastatic to the brain. *N Engl J Med* 379(8):722–730. <https://doi.org/10.1056/NEJMoa1805453>
68. Motzer RJ, Tannir NM, McDermott DF, Aren Frontera O, Melichar B, Choueiri TK, Plimack ER, Barthelemy P, Porta C, George S, Powles T, Donskov F, Neiman V, Kollmannsberger CK, Salnan P, Gurney H, Hawkins R, Ravaud A, Grimm MO, Bracarda S, Barrios CH, Tomita Y, Castellano D, Rini BI, Chen AC, Mekan S, McHenry MB, Wind-Rotolo M, Doan J, Sharma P, Hammers HJ, Escudier B, CheckMate I (2018) Nivolumab plus ipilimumab versus sunitinib in advanced renal-cell carcinoma. *N Engl J Med* 378(14):1277–1290. <https://doi.org/10.1056/NEJMoa1712126>
69. Hellmann MD, Rizvi NA, Goldman JW, Gettinger SN, Borghaei H, Brahmer JR, Ready NE, Gerber DE, Chow LQ, Juergens RA, Shepherd FA, Laurie SA, Geese WJ, Agrawal S, Young TC, Li X, Antonia SJ (2017) Nivolumab plus ipilimumab as first-line treatment for advanced non-small-cell lung cancer (CheckMate 012): results of an open-label, phase 1, multicohort study. *Lancet Oncol* 18(1):31–41. [https://doi.org/10.1016/S1470-2045\(16\)30624-6](https://doi.org/10.1016/S1470-2045(16)30624-6)
70. Antonia SJ, Lopez-Martin JA, Bendell J, Ott PA, Taylor M, Eder JP, Jager D, Pietanza MC, Le DT, de Braud F, Morse MA, Ascierto PA, Horn L, Amin A, Pillai RN, Evans J, Chau I, Bono P, Atmaca A, Sharma P, Harbison CT, Lin CS, Christensen O, Calvo E (2016) Nivolumab alone and nivolumab plus ipilimumab in recurrent small-cell lung cancer (CheckMate 032): a multicentre, open-label, phase 1/2 trial. *Lancet Oncol* 17(7):883–895. [https://doi.org/10.1016/S1470-2045\(16\)30098-5](https://doi.org/10.1016/S1470-2045(16)30098-5)
71. Hellmann MD, Ciuleanu TE, Pluzanski A, Lee JS, Otterson GA, Audigier-Valette C, Minenza E, Linardou H, Burgers S, Salnan P, Borghaei H, Ramalingam SS, Brahmer J, Reck M, O'Byrne KJ, Geese WJ, Green G, Chang H, Szustakowski J, Bhagavatheswaran P, Healey D, Fu Y, Nathan F, Paz-Ares L (2018) Nivolumab plus ipilimumab in lung cancer with a high tumor mutational burden. *N Engl J Med* 378(22):2093–2104. <https://doi.org/10.1056/NEJMoa1801946>
72. Long GV, Atkinson V, Cebon JS, Jameson MB, Fitzharris BM, McNeil CM, Hill AG, Ribas A, Atkins MB, Thompson JA, Hwu WJ, Hodi FS, Menzies AM, Guminski AD, Kefford R, Kong BY, Tamjid B, Srivastava A, Lomax AJ, Islam M, Shu X, Ebbinghaus S, Ibrahim N, Carlino MS (2017) Standard-dose pembrolizumab in combination with reduced-dose ipilimumab for patients with advanced melanoma (KEYNOTE-029): an open-label, phase 1b trial. *Lancet Oncol* 18(9):1202–1210. [https://doi.org/10.1016/S1470-2045\(17\)30428-X](https://doi.org/10.1016/S1470-2045(17)30428-X)
73. Olson D, Luke JJ, Hallmeyer S, Bajaj M, Carll T, Krausz T, Zha Y, Karrison T, Brockstein B, Sondak VK, Eroglu Z, Gajewski T, Khushalani NI (2018) Phase II trial of pembrolizumab (pembro) plus 1 mg/kg ipilimumab (ipi) immediately following progression on anti-PD-1 Ab in melanoma (mel). 36(15_suppl):9514–9514. https://doi.org/10.1200/JCO.2018.36.15_suppl.9514
74. Antonia S, Goldberg SB, Balmanoukian A, Chaft JE, Sanborn RE, Gupta A, Narwal R, Steele K, Gu Y, Karakunnel JJ, Rizvi NA (2016) Safety and antitumour activity of durvalumab plus tremelimumab in non-small cell lung cancer: a multicentre, phase 1b study. *Lancet Oncol* 17(3):299–308. [https://doi.org/10.1016/S1470-2045\(15\)00544-6](https://doi.org/10.1016/S1470-2045(15)00544-6)
75. Zaretsky JM, Garcia-Diaz A, Shin DS, Escuin-Ordinas H, Hugo W, Hu-Lieskovan S, Torrejon DY, Abril-Rodriguez G, Sandoval S, Barthly L, Saco J, Homet Moreno B, Mezzadra R, Chmielowski B, Ruchalski K, Shintaku IP, Sanchez PJ, Puig-Saus C, Cherry G, Seja E, Kong X, Pang J, Berent-Maoz B, Comin-Anduix B, Graeber TG, Tumeh PC, Schumacher TN, Lo RS, Ribas A (2016) Mutations associated with acquired resistance to PD-1 blockade in melanoma. *N Engl J Med* 375(9):819–829. <https://doi.org/10.1056/NEJMoa1604958>
76. Gao J, Ward JF, Pettaway CA, Shi LZ, Subudhi SK, Vence LM, Zhao H, Chen J, Chen H, Efstathiou E, Troncso P, Allison JP, Logothetis CJ, Wistuba II, Sepulveda MA, Sun J, Wargo J, Blando J, Sharma P (2017) VISTA is an inhibitory immune checkpoint that is increased after ipilimumab therapy in patients with prostate cancer. *Nat Med* 23(5):551–555. <https://doi.org/10.1038/nm.4308>
77. Koyama S, Akbay EA, Li YY, Herter-Sprie GS, Buczkowski KA, Richards WG, Gandhi L, Redig AJ, Rodig SJ, Asahina H, Jones RE, Kulkarni MM, Kuraguchi M, Palakurthi S, Fecci PE, Johnson BE, Janne PA, Engelman JA, Gangadharan SP, Costa DB, Freeman GJ, Bueno R, Hodi FS, Dranoff G, Wong KK, Hammerman PS (2016) Adaptive resistance to therapeutic PD-1 blockade is associated with upregulation of alternative immune checkpoints. *Nat Commun* 7:10501. <https://doi.org/10.1038/ncomms10501>
78. Arlauckas SP, Garris CS, Kohler RH, Kitaoka M, Cuccarese MF, Yang KS, Miller MA, Carlson JC, Freeman GJ, Anthony RM, Weissleder R, Pittet MJ (2017) In vivo imaging reveals a tumor-associated macrophage-mediated resistance pathway in anti-PD-1 therapy. *Sci Transl Med* 9(389):eaa13604. <https://doi.org/10.1126/scitranslmed.aal3604>
79. Lines JL, Sempere LF, Broughton T, Wang L, Noelle R (2014) VISTA is a novel broad-spectrum negative checkpoint regulator for cancer immunotherapy. *Cancer Immunol Res* 2(6):510–517. <https://doi.org/10.1158/2326-6066.CIR-14-0072>
80. Blake SJ, Dougall WC, Miles JJ, Teng MW, Smyth MJ (2016) Molecular pathways: targeting CD96 and TIGIT for cancer immunotherapy. *Clin Cancer Res* 22(21):5183–5188. <https://doi.org/10.1158/1078-0432.CCR-16-0933>
81. Chew GM, Fujita T, Webb GM, Burwitz BJ, Wu HL, Reed JS, Hammond KB, Clayton KL, Ishii N, Abdel-Mohsen M, Liegler T, Mitchell BI, Hecht FM, Ostrowski M, Shikuma CM, Hansen SG, Maurer M, Korman AJ, Deeks SG, Sacha JB, Ndhlovu LC (2016) TIGIT marks exhausted T cells, correlates with disease progression, and serves as a target for immune restoration in HIV and SIV infection. *PLoS Pathog* 12(1):e1005349. <https://doi.org/10.1371/journal.ppat.1005349>
82. Ascierto PA, Melero I, Bhatia S, Bono P, Sanborn RE, Lipson EJ, Callahan MK, Gajewski T, Gomez-Roca CA, Hodi FS, Curigliano G, Nyakas M, Preusser M, Koguchi Y, Maurer M, Clynes R, Mitra P, Suryawanshi S, Muñoz-Couselo E (2017) Initial efficacy of anti-lymphocyte activation gene-3 (anti-LAG-3; BMS-986016) in combination with nivolumab (nivo) in pts with melanoma (MEL) previously treated with anti-PD-1/PD-L1 therapy. 35 (15_suppl):9520–9520. doi:https://doi.org/10.1200/JCO.2017.35.15_suppl.9520
83. Moon YW, Hajjar J, Hwu P, Naing A (2015) Targeting the indoleamine 2,3-dioxygenase pathway in cancer. *J Immunother Cancer* 3:51. <https://doi.org/10.1186/s40425-015-0094-9>
84. Liu X, Shin N, Koblisch HK, Yang G, Wang Q, Wang K, Leffet L, Hansbury MJ, Thomas B, Rupar M, Waeltz P, Bowman KJ, Polam P, Sparks RB, Yue EW, Li Y, Wynn R, Fridman JS, Burn TC, Combs AP, Newton RC, Scherle PA (2010) Selective inhibition of IDO1 effectively regulates mediators of antitumor immunity. *Blood* 115(17):3520–3530. <https://doi.org/10.1182/blood-2009-09-246124>
85. Hamid O, Gajewski TF, Frankel AE, Bauer TM, Olszanski AJ, Luke JJ, Balmanoukian AS, Schmidt EV, Sharkey B, Maleski J, Jones MJ, Gangadhar TC (2017) 1214OEpacodostat plus pembrolizumab in patients with advanced melanoma: phase 1 and 2 efficacy and safety results from ECHO-202/KEYNOTE-037. *Ann Oncol* 28(suppl_5):mdx377.001–mdx377.001. <https://doi.org/10.1093/annonc/mdx377.001>

86. Mitchell TC, Hamid O, Smith DC, Bauer TM, Wasser JS, Olszanski AJ, Luke JJ, Balmanoukian AS, Schmidt EV, Zhao Y, Gong X, Maleski J, Leopold L, Gajewski TF (2018) Epcadostat plus Pembrolizumab in patients with advanced solid tumors: phase I results from a multicenter, open-label phase I/II trial (ECHO-202/KEYNOTE-037). *J Clin Oncol*:JCO2018789602. <https://doi.org/10.1200/JCO.2018.78.9602>
87. Long GV, Dummer R, Hamid O, Gajewski T, Caglevic C, Dalle S, Arance A, Carlino MS, Grob J-J, Kim TM, Demidov LV, Robert C, Larkin JMG, Anderson J, Maleski JE, Jones MM, Diede SJ, Mitchell TC (2018) Epcadostat (E) plus pembrolizumab (P) versus pembrolizumab alone in patients (pts) with unresectable or metastatic melanoma: results of the phase 3 ECHO-301/KEYNOTE-252 study. 36 (15_suppl):108–108. doi:https://doi.org/10.1200/JCO.2018.36.15_suppl.108
88. (2017) 32nd Annual Meeting and Pre-Conference Programs of the Society for Immunotherapy of Cancer (SITC 2017): Late-Breaking Abstracts %. *J Immunol Ther Cancer* 5(3):89. <https://doi.org/10.1186/s40425-017-0297-3>
89. Diab A, Tannir NM, Bernatchez C, Haymaker CL, Bentebibel SE, Curti BD, Wong MKK, Gergel I, Tagliaferri MA, Zalevsky J, Hoch U, Aung S, Imperiale M, Cho DC, Tykodi SS, Puzanov I, Kluger HM, Hurwitz ME, Hwu P, Sznol M (2017) A phase 1/2 study of a novel IL-2 cytokine, NKTR-214, and nivolumab in patients with select locally advanced or metastatic solid tumors. 35(15_suppl):e14040-e14040. https://doi.org/10.1200/JCO.2017.35.15_suppl.e14040
90. Sharma P, Hu-Lieskovan S, Wargo JA, Ribas A (2017) Primary, adaptive, and acquired resistance to cancer immunotherapy. *Cell* 168(4):707–723. <https://doi.org/10.1016/j.cell.2017.01.017>
91. Spranger S, Koblish HK, Horton B, Scherle PA, Newton R, Gajewski TF (2014) Mechanism of tumor rejection with doublets of CTLA-4, PD-1/PD-L1, or IDO blockade involves restored IL-2 production and proliferation of CD8(+) T cells directly within the tumor microenvironment. *J Immunother Cancer* 2:3. <https://doi.org/10.1186/2051-1426-2-3>
92. Antonios JP, Soto H, Everson RG, Moughon D, Orpilla JR, Shin NP, Sedighim S, Treger J, Odesa S, Tucker A, Yong WH, Li G, Cloughesy TF, Liao LM, Prins RM (2017) Immunosuppressive tumor-infiltrating myeloid cells mediate adaptive immune resistance via a PD-1/PD-L1 mechanism in glioblastoma. *Neuro-Oncology* 19(6):796–807. <https://doi.org/10.1093/neuonc/now287>
93. Quezada SA, Peggs KS, Curran MA, Allison JP (2006) CTLA4 blockade and GM-CSF combination immunotherapy alters the intratumor balance of effector and regulatory T cells. *J Clin Invest* 116(7):1935–1945. <https://doi.org/10.1172/JCI27745>
94. Sorensen MR, Holst PJ, Steffensen MA, Christensen JP, Thomsen AR (2010) Adenoviral vaccination combined with CD40 stimulation and CTLA-4 blockage can lead to complete tumor regression in a murine melanoma model. *Vaccine* 28(41):6757–6764. <https://doi.org/10.1016/j.vaccine.2010.07.066>
95. Chesney J, Puzanov I, Collichio F, Singh P, Milhem MM, Glaspy J, Hamid O, Ross M, Friedlander P, Garbe C, Logan TF, Hauschild A, Lebbe C, Chen L, Kim JJ, Gansert J, Andtbacka RHI, Kaufman HL (2018) Randomized, open-label phase II study evaluating the efficacy and safety of talimogene laherparepvec in combination with ipilimumab versus ipilimumab alone in patients with advanced, unresectable melanoma. *J Clin Oncol* 36(17):1658–1667. <https://doi.org/10.1200/JCO.2017.73.7379>
96. Ribas A, Dummer R, Puzanov I, VanderWalde A, Andtbacka RHI, Michielin O, Olszanski AJ, Malvey J, Cebon J, Fernandez E, Kirkwood JM, Gajewski TF, Chen L, Gorski KS, Anderson AA, Diede SJ, Lassman ME, Gansert J, Hodi FS, Long GV (2017) Oncolytic virotherapy promotes intratumoral T cell infiltration and improves anti-PD-1 immunotherapy. *Cell* 170(6):1109–1119 e1110. <https://doi.org/10.1016/j.cell.2017.08.027>
97. Vetizou M, Pitt JM, Daillere R, Lepage P, Waldschmitt N, Flament C, Rusakiewicz S, Routy B, Roberti MP, Duong CP, Poirier-Colame V, Roux A, Becharef S, Formenti S, Golden E, Cording S, Eberl G, Schlitzer A, Ginhoux F, Mani S, Yamazaki T, Jacquilot N, Enot DP, Berard M, Nigou J, Opolon P, Eggermont A, Woerther PL, Chachaty E, Chaput N, Robert C, Mateus C, Kroemer G, Raoult D, Boneca IG, Carbonnel F, Chamaillard M, Zitvogel L (2015) Anticancer immunotherapy by CTLA-4 blockade relies on the gut microbiota. *Science* 350(6264):1079–1084. <https://doi.org/10.1126/science.aad1329>
98. Routy B, Le Chatelier E, Derosa L, Duong CPM, Alou MT, Daillere R, Fluckiger A, Messaoudene M, Rauber C, Roberti MP, Fidelle M, Flament C, Poirier-Colame V, Opolon P, Klein C, Iribarren K, Mondragon L, Jacquilot N, Qu B, Ferrere G, Clemenson C, Mezquita L, Masip JR, Naltet C, Brosseau S, Kaderbhai C, Richard C, Rizvi H, Levenez F, Galleron N, Quinquis B, Pons N, Ryffel B, Minard-Colin V, Gonin P, Soria JC, Deutsch E, Loriot Y, Ghiringhelli F, Zalcman G, Goldwasser F, Escudier B, Hellmann MD, Eggermont A, Raoult D, Albiges L, Kroemer G, Zitvogel L (2018) Gut microbiome influences efficacy of PD-1-based immunotherapy against epithelial tumors. *Science* 359(6371):91–97. <https://doi.org/10.1126/science.aan3706>