

Correspondence

Ultra slow thrombolysis in dysfunctional prosthetic heart valves, a controversial technique in critically ill patients not candidates for surgery☆

Noel Alberto Flórez^{a,b,1}, German Camilo Giraldo^{b,1}, Julian David Yara^{c,1}, Stephania Galindo-Coral^{a,d,1}, Juan David López^{a,b,1}, Juan Esteban Gomez-Mesa^{a,b,*,1}

^a Cardiology Department, Fundación Valle del Lili, Cali, Colombia

^b Universidad Icesi, Cali, Colombia

^c Internal Medicine Department, Fundación Valle del Lili, Cali, Colombia

^d Clinical Research Center, Fundación Valle del Lili, Cali, Colombia

ARTICLE INFO

Article history:

Received 28 June 2019

Received in revised form 29 August 2019

Accepted 2 September 2019

Available online 11 September 2019

Keywords:

Thrombolytic therapy

Valvular heart disease

Thrombosis

Implantation of heart valve

Prosthetic heart valve

Heart failure

Prosthetic heart valve thrombosis (PVT) is a serious complication with high morbidity and mortality [1], the incidence vary depending on the type of valve (0.03% in biological and up to 20% in mechanical valves) [2,3,5,6]. Surgery is the first therapeutic option in patients with PVT [4], but some patients have a high risk for complications and cannot be taken into this procedure.

Thrombolysis has emerged as a treatment strategy for PTV in patients who are not candidates for surgery. Despite limited evidence surrounding this treatment, some centers use an ultra-slow infusion protocol. In our center, a low-dose tissue plasminogen activating factor (rTPA) protocol is used (1 mg/h for 25 h, repeating the same protocol until achieving a positive result in valve function or up to three infusions). Currently, there are no comparative studies demonstrating the safety and efficacy of this intervention (especially in thrombus larger than 0.8 cm²), but our results suggest that this protocol is safe and effective,

there were not major adverse events. Previous descriptive reports have similar efficacy but with a higher rate of complications (up to 10%) [4].

This brief report describes the characteristics and outcomes of four patients with diagnosis of acute heart failure due to mechanical or biological PVT, a thrombus size higher than 1 cm and not considered as candidates for surgery because of a high Society of Thoracic Surgeons (STS) score. The patients were admitted from January to June 2018 into the Intensive Care Unit (ICU) of a high complexity institution in Cali, Colombia. The institutional ethics committee of the institution approved the present report.

STATA was used for data analysis, including data management and statistical analysis. The continuous variables were tested for the normality of the distribution, presented as mean $\pm$ SD and the categorical variables as percentages.

Initially, the patients were admitted to ICU for administration of the ultra-slow rTPA thrombolysis protocol; a transthoracic echocardiogram was taken at the beginning of the protocol and every 24 h. The infusion was initiated at 1 mg/h for 25 h; if the transvalvular gradient of the affected valve normalized, the infusion was stopped; if the valve dysfunction persisted, the infusion was administered for another 25 h and an echocardiogram was repeated. This protocol was repeated up to 2 times.

Three patients had a mitral biologic prosthetic valve and one had aortic mechanical prosthetic valve (Fig. 1). The main contraindication for cardiac surgery was a high burden of comorbid conditions (e.g. previous interventions, current clinical status) and high surgical risk according to STS score. Three patients had thrombus greater than 1 cm in length (Table 1).

Successful results were considered when the mean transvalvular gradients were normalized (3 patients) or when the shock status resolved and the echocardiogram reported recovery of valve mobility and function (1 patient) (Table 1). One patient had a bleeding episode (thoracic wall hematoma) requiring transfusion of blood cell components. At discharge all patients were alive, three receiving warfarin and one receiving low molecular weight heparin.

PVT has a mortality rate between 6% and 69%, even with surgical management [4]. Patients not candidates for surgery can be considered for thrombolytic treatment [7]. The evidence for this management is weak [4,10], but in our institution and in other centers it has been

☆ Acknowledgements of fundings: "Fundación Valle del Lili".

* Corresponding author at: Cardiology Department, Cra. 98 N. 18-49, Fundación Valle del Lili, Cali, Colombia.

E-mail address: Juan.gomez.me@fvl.org.co (J.E. Gomez-Mesa).

¹ This author takes responsibility for all aspects of the reliability and freedom from bias of the data presented and their discussed interpretation.

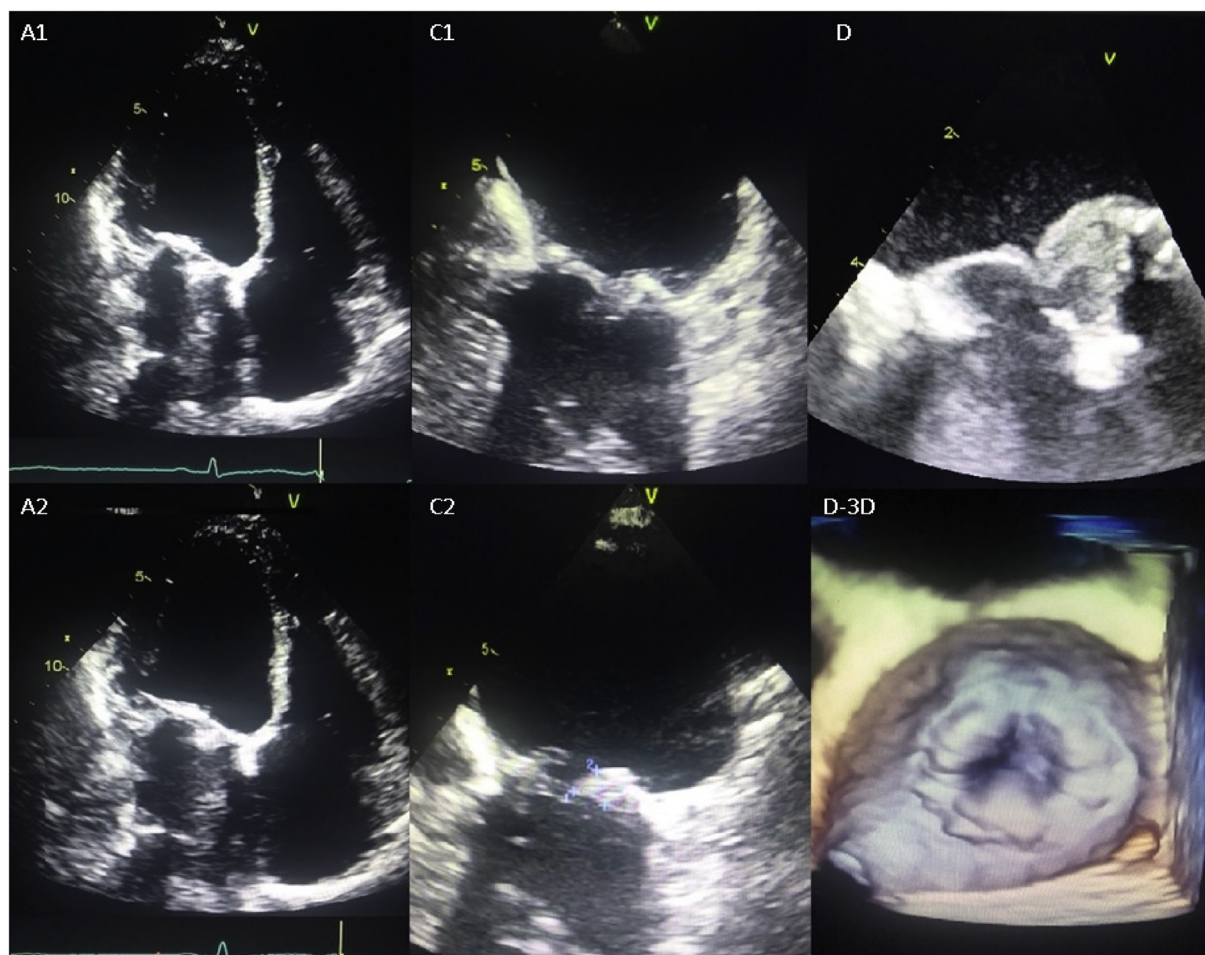

Fig. 1. Biological prosthetic heart valves. Patients with biological prosthetic heart valve on mitral position. Images corresponds to patients A,C and D; A2 during systole, A2 during diastole, C1 during systole, C2 during diastole, D in diastole and D-3D corresponds to tridimensional reconstruction.

used safely. Özcan et al., reported the use of this intervention in 114 patients, with a mortality rate of 0.83% and 6.7% of adverse events, including stroke, embolism and gastrointestinal bleeding. This protocol was related to a gradual thrombus lysis, lower incidence of secondary embolisms and mortality [4,8,9]. In our case series, one patient presented an adverse event (thoracic wall hematoma) with no evidence of secondary embolisms.

Altay et al. reported a patient with a large mobile thrombus (8 × 10 mm) attached to the atrial side of a mechanical mitral valve who received an infusion of 25 mg of rTPA within 25 min and 6 h of intravenous infusion of unfractionated heparin in-between two rTPA doses. After four sets of rTPA infusion (100 mg), successful valve motion and decreased valve gradient were achieved [11]. This case is similar to one of the patients described above, which required a higher dose (50 mg) to recover valvular function.

Rapid thrombolysis protocols are associated with increased embolic risk, especially with larger thrombus (area greater than

0.8 cm²) [10]. Ozkan et al. described a 3-hour infusion protocol of streptokinase 1.5 million units, with no difference in recovery of valve function compared with ultra-slow protocols (15–24 h), but the rapid infusion group developing major complications [12]. Pape et al. reported a case of early massive embolism and death after thrombolysis of a mechanical mitral valve with a bolus of 20 mg of rTPA followed by an infusion of 10 mg/h for 3 h. Those cases may have discouraged the use of rapid protocols [13]. Contraindications for thrombolysis infusions are related to the risk of bleeding, but not related to the clinical condition (we included all patient with cardiogenic shock) [3,4,12].

The ultra-slow protocol can be implemented in other clinical scenarios as in pulmonary thromboembolism (PTE). Yilmaztepe et al. reported a case of a 72-year-old woman with PTE after knee surgery and a right atrial mobile mass within the tricuspid valve with high bleeding risk who received a slow infusion of rTPA (25 mg in 24 h), presenting minor bleeding from surgical site after 18 h of thrombolytic therapy.

Table 1
Patients and thrombus characteristics.

Patient	Age (years)	Gender	Clinical onset at admission	INR at admission/time since prosthetic heart valve surgery	Thrombus size (cm)	ICU stay (days)
A	78	Female	Sudden dyspnea, pulmonary edema, cardiogenic shock	NA/15 months	1.3 × 0.8	12
B	59	Male	Progressive dyspnea and cardiogenic shock	1.3/12 months	1.2 × 0.8	10
C	51	Female	Progressive dyspnea and cardiogenic shock	NA/6 months	0.7 × 0.9	14
D	22	Male	Progressive dyspnea, respiratory failure and cardiogenic shock	NA/120 months	1.4 × 0.9	21

Echocardiographic control revealed a normal right ventricular function and the mass disappeared. [14]

One hypothesis considered for developing PVT is subtherapeutic anticoagulation control (low INR level). The evaluation of INR at the time of hospital admission may not represent the previous anticoagulation status related to the onset of thrombus formation [7].

Our study has inherent limitations and the results should be interpreted with caution. First, we reported a small series of patients and second, there were no for surgical management to make possible comparisons. Several centers have reported their own experience, which represent more visibility to this technique. [4]

In our study, there was no adverse cerebrovascular or embolic systemic events even though the thrombus was classified as large (greater than 1 cm). There were no cases of mortality even though the patients included were critically ill.

Although controversial, ultra-slow thrombolysis is presented as an available, feasible, safety and effective treatment option for patients with PVT with large thrombus who are not considered for cardiac surgery. This intervention helps to recover the valve function and compensate the heart failure. It must be performed under intensive monitoring and with echocardiographic surveillance. More evidence is required to have an adequate level of recommendation.

Declaration of competing interest

The authors report no relationships that could be construed as a conflict of interest.

References

- [1] M. Özkan, S. Gündüz, M. Biteker, M.A. Astarcioglu, C. Çevik, E. Kaynak, et al., Comparison of different TEE-guided thrombolytic regimens for prosthetic valve thrombosis: the TROIA trial, *JACC Cardiovasc. Imaging* 6 (2) (2013) 206–216.
- [2] G.L. Grunkemeier, S.H. Rahimtoola, Artificial heart valves, *Annu. Rev. Med.* 41 (1990) 251–263.
- [3] S.C. Cannegieter, F.R. Rosendaal, E. Briët, Thromboembolic and bleeding complications in patients with mechanical heart valve prostheses, *Circulation* 89 (2) (1994) 635–641.
- [4] M. Özkan, S. Gündüz, O.M. Gürsoy, S. Karakoyun, M.A. Astarcioglu, M. Kalçık, et al., Ultraslow thrombolytic therapy: a novel strategy in the management of PROsthetic MEchanical valve thrombosis and the prEdictors of outcomE: the ultra-slow PROMETEE trial, *Am. Heart J.* 170 (2) (2015) 409–418 (e1).
- [5] M.A. Chamsi-Pasha, T. Alyousef, S. Sayyed, Bioprosthetic mitral valve thrombosis complicating antiphospholipid antibody syndrome, successfully treated with thrombolysis, *Echocardiography* 31 (9) (2014) E278–E281.
- [6] H.Z. Alshehri, M. Ismail, M.F. Ibrahim, Obstructive bioprosthetic mitral valve thrombus: management options? *Asian Cardiovasc Thorac Ann* 22 (8) (2014) 975–978.
- [7] G. Huang, H.V. Schaff, T.M. Sundt, S.H. Rahimtoola, Treatment of obstructive thrombosed prosthetic heart valve, *Am. J. Cardiol.* 62 (19) (2013) 1731–1736.
- [8] M. Yesin, M. Kalçık, S. Gunduz, M.A. Astarcioglu, M.O. Gursoy, S. Karakoyun, et al., Bioprosthetic mitral valve thrombosis due to oral contraceptive drug use and management with ultra-slow thrombolytic therapy, *Blood Coagul. Fibrinolysis* 27 (2) (2016) 220–222.
- [9] M. Ozkan, B. Cakal, S. Karakoyun, O.M. Gursoy, C. Cevik, M. Kalçık, et al., Thrombolytic therapy for the treatment of prosthetic heart valve thrombosis in pregnancy with low-dose, slow infusion of tissue-type plasminogen activator, *Circulation* 128 (5) (2013) 532–540.
- [10] Krishnan S. Prosthetic heart valve thrombosis: diagnosis and newer thrombolytic regimes. *J Pract Cardiovasc Sci* 2016;2:7–12.
- [11] H. Altay, U. Kocabaş, Ö. Yıldırım, F. Özkalaycı, B. Santaş, S. Pehlivanoglu, Successful thrombolysis of a subacute prosthetic valve thrombosis with modified ultra-slow thrombolytic therapy, *Echocardiography* 35 (8) (2018) 1243–1244 Aug.
- [12] M. Ozkan, C. Kaymaz, K. Kirma, K. Sönmez, N. Ozdemir, M. Balkanay, et al., Intravenous thrombolytic treatment of mechanical prosthetic valve thrombosis: a study using serial transesophageal echocardiography, *J. Am. Coll. Cardiol.* 35 (7) (2000) 1881–1889 Jun.
- [13] L.A. Pape, D.G. Love, J.M. Gore, Massive thromboembolic stroke and death after fibrinolytic therapy of St. Jude prosthetic mitral valve thrombosis: documentation by transthoracic Doppler echocardiography, *Am. Heart J.* 128 (2) (1994) 406–409 Aug.
- [14] M. Yilmaztepe, PP-232 - slow infusion thrombolytic therapy for massive pulmonary embolism with intracardiac thrombus, *Am. J. Cardiol.* 121 (2018) e127–e128.