

## Professional soccer player with an in-game ankle injury

A. Iqbal<sup>1</sup>   · E. McLoughlin<sup>1</sup> · R. Botchu<sup>1</sup> · S. L. James<sup>1</sup>

Published online: 16 June 2019  
© ISS 2019

A professional soccer player sustains an ankle inversion injury and is unable to continue playing (Fig. 1).



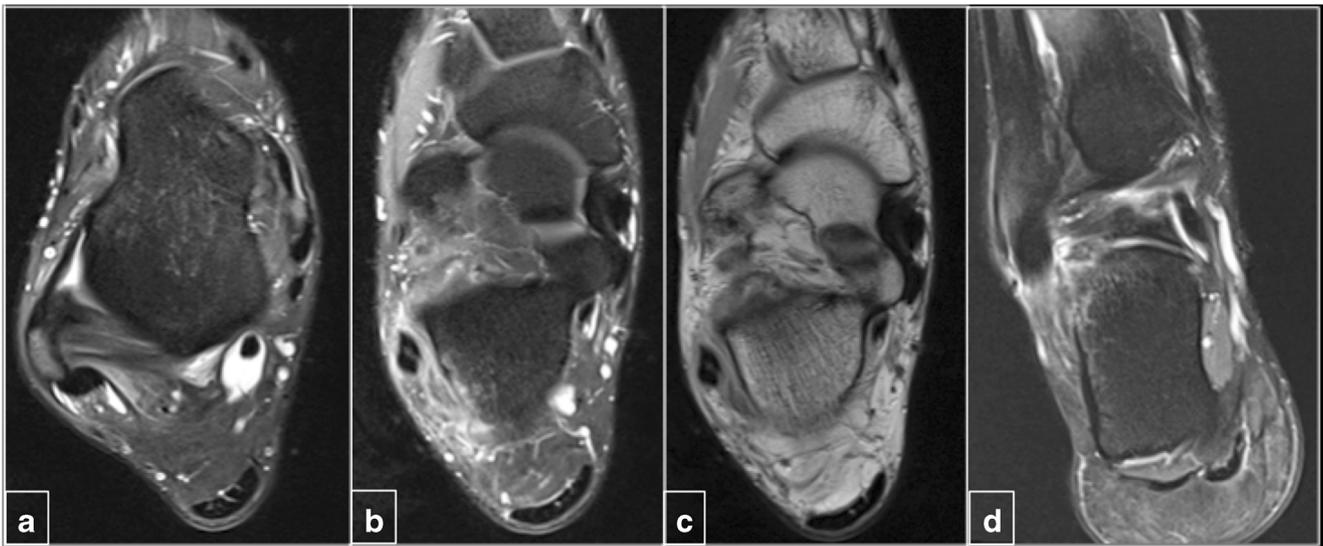

**Fig. 1** PDFS Axial (a, b), PD axial (c), PDFS coronal (d) of the ankle

### Compliance with ethical standards

**Conflict of interest** No conflicts of interest.

**Publisher's note** Springer Nature remains neutral with regard to jurisdictional claims in published maps and institutional affiliations.

The diagnosis can be found at <https://doi.org/10.1007/s00256-019-03254-5>

✉ A. Iqbal  
ai5720@doctors.net.uk

<sup>1</sup> Department of Musculoskeletal Radiology, Royal Orthopaedic Hospital NHS Foundation Trust, Bristol Road South Northfield, Birmingham, UK