



Available online at www.sciencedirect.com

ScienceDirect

journal homepage: www.e-jmii.com



Correspondence

Severe community-acquired pneumonia due to *Pseudomonas aeruginosa* coinfection in an influenza A(H1N1)pdm09 patient



KEYWORDS

Coinfection;
Influenza A(H1N1)
pdm09;
*Pseudomonas
aeruginosa*;
Pneumonia

Abstract Coinfection with *Pseudomonas aeruginosa* in patients with influenza is rare. Herein, we report a 39-year-old female patient who presented with severe community-acquired pneumonia due to coinfection with influenza A(H1N1)pdm09 and *P. aeruginosa*, which progressed to multifocal pneumonia with a fatal outcome.

Copyright © 2018, Taiwan Society of Microbiology. Published by Elsevier Taiwan LLC. This is an open access article under the CC BY-NC-ND license (<http://creativecommons.org/licenses/by-nc-nd/4.0/>).

Dear Editor,

Bacterial coinfection is a major cause of morbidity and mortality in patients with influenza.¹ The two most predominant coinfecting organisms are *Streptococcus pneumoniae* followed by *Staphylococcus aureus*, regardless of whether the infection is seasonal or caused by a novel virus.² However, no case report concerning clinical manifestation of influenza and *Pseudomonas aeruginosa* coinfection could be found in the literature. We report a healthy 39-year-old woman who visited the emergency department with dyspnea and a one-week history of fever, cough, and malaise. Initially, her temperature was 36.5 °C, heart rate 111 beats per minute, blood pressure 80/54 mmHg, and respiratory rate 20 breaths per minute, with oxygen saturation of 93% while breathing oxygen at 4 L/min. Laboratory studies revealed a white-cell count of 810/mm³, with 63.8% neutrophils, 23.1% lymphocytes, and 11.8% monocytes. Rapid influenza antigen test was negative. A chest radiograph revealed patchy infiltrates in both lungs. Intravenous empirical piperacillin/tazobactam at 4500 mg every 8 h and oral oseltamivir at 150 mg twice daily were administered. Chest computed tomography showed patch densities and ground-glass opacity (Fig. 1A).

Emergent endotracheal intubation with mechanical ventilation and extracorporeal membrane oxygenation installation were performed due to rapid deterioration of respiratory condition and refractory shock. A gram stain smear of bronchial alveolar lavage showed gram-negative bacilli with a paucity of phagocytes (Fig. 1B). The patient expired 23 h after arrival despite highly intensive care. Polymerase chain reaction analysis of a nasopharyngeal swab sent to the Taiwan Center for Disease Control reported positive for influenza A (H1N1) pdm09. Blood and sputum cultures yielded *P. aeruginosa* 2 days after the patient expired. The Phoenix Automated Microbiology System (Becton Dickinson, Sparks, MD, USA) was used to determine the antimicrobial susceptibility of *P. aeruginosa* isolates, based on Clinical and Laboratory Standards Institute guidelines. The *P. aeruginosa* isolated from the bloodstream was susceptible to imipenem (minimum inhibitory concentration = 2 µg/mL), meropenem (≤1 µg/mL), aztreonam (8 µg/mL), amikacin (≤8 µg/mL), ceftazidime (2 µg/mL), cefepime (≤2 µg/mL), ciprofloxacin (≤0.5 µg/mL), gentamicin (≤2 µg/mL), levofloxacin (≤1 µg/mL), and piperacillin/tazobactam (≤4/4 µg/mL).

A severe and prolonged influenza epidemic in Taiwan was observed in 2015–2016. As of June 30, 2016, there

<https://doi.org/10.1016/j.jmii.2018.05.007>

1684-1182/Copyright © 2018, Taiwan Society of Microbiology. Published by Elsevier Taiwan LLC. This is an open access article under the CC BY-NC-ND license (<http://creativecommons.org/licenses/by-nc-nd/4.0/>).

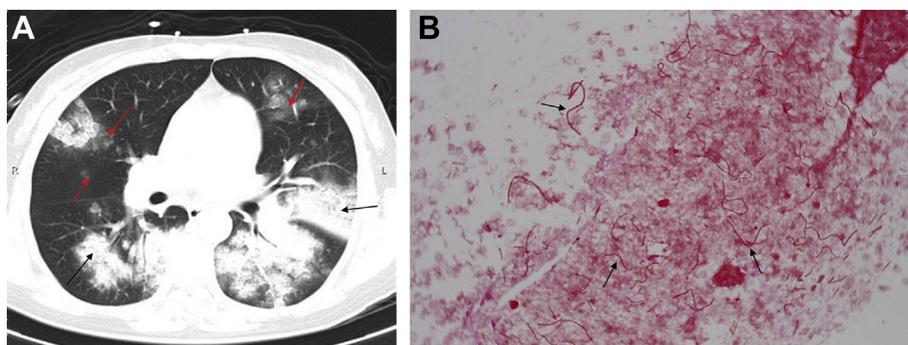

Figure 1. A Chest computed tomography (red arrows-> ground-glass opacity; black arrows: consolidation). B Gram staining of sputum specimen (1000X with oil immersion). A large numbers of varied-size-gram -negative bacilli with a paucity of phagocytes in a gram stain smear of bronchial alveolar lavage.

were 2018 confirmed severe complicated influenza cases, including 163 deaths, the majority of them in individuals infected with influenza A(H1N1)pdm09.³

Influenza and *P. aeruginosa* coinfection is rare, and its pathogenesis remains unclear. A mouse model study of influenza and bacterial coinfection determined that type I interferon associated suppression of type 17 immunity and antimicrobial peptide production during influenza increased host susceptibility to coinfection with *P. aeruginosa*.⁴ However, a definite relationship has yet to be established.

Our patient expired even though oseltamivir and empirical antibiotics were administered early. For complicated influenza patients, one study suggested a 62% survival rate after peramivir use.⁵ Peramivir could be an alternative treatment in acute influenza infection.

Because *P. aeruginosa* is a coinfecting pathogen with influenza A(H1N1)pdm09, clinicians should consider this possibility when patients have influenza-associated pneumonia with severe leukopenia. A timely antiviral agent and appropriate antibiotic use could be lifesaving.

Conflicts of interest

The contributing authors all declare no conflicts of interest.

References

1. Leung CH, Tseng HK, Wang WS, Chiang HT, Wu AY, Liu CP. Clinical characteristics of children and adults hospitalized for influenza virus infection. *J Microbiol Immunol Infect* 2014 Dec; 47(6):518–25.
2. Klein EY, Monteforte B, Gupta A, Jiang W, May L, Hsieh YH, et al. The frequency of influenza and bacterial coinfection: a systematic review and meta-analysis. *Influ Other Respi Viruses* 2016;10:394–403.
3. Centers for Disease Control. *R.O.C (Taiwan): Taiwan influenza express*. 2016. week 20 (2016/05/15–2016/05/21), <http://www.cdc.gov.tw/english/list.aspx?treeid=00ED75D6C887BB27&nowtreeid=9DA60C21712D45C4>. [Accessed 13 December 2017].
4. Lee B, Robinson KM, McHugh KJ, Scheller EV, Mandalapu S, Chen C, et al. Influenza-induced type I interferon enhances susceptibility to gram-negative and gram-positive bacterial pneumonia in mice. *Am J Physiol Lung Cell Mol Physiol* 2015 Jul 15;309(2):L158–67.
5. Yeh CY, Wang FD, Chuang YC, Yang CJ, Huang SF, Weng WS, et al. Clinical outcomes and prognostic factors of patients with severe influenza receiving intravenous peramivir salvage therapy in intensive care units. *J Microbiol Immunol Infect* 2018;51:697–704.

I-Chia Su

Department of Internal Medicine, Taipei Medical University Hospital, Taipei, Taiwan

Kai-Ling Lee

Division of Pulmonary Medicine, Department of Internal Medicine, Taipei Medical University Hospital, Taipei, Taiwan

Hsin-Yi Liu

Han-Chuan Chuang

Li-Yuan Chen

Division of Infectious Diseases, Department of Internal Medicine, Taipei Medical University Hospital, Taipei, Taiwan

Yuarn-Jang Lee*

Division of Infectious Diseases, Department of Internal Medicine, Taipei Medical University Hospital, Taipei, Taiwan

Department of Infection Control, Taipei Medical University Hospital, Taipei, Taiwan

*Corresponding author. Division of Infectious Diseases, Department of Internal Medicine, Taipei Medical University Hospital, No 252, Wuxing St., Xinyi Dist., Taipei City 110, Taiwan. Fax: +886227203602.

E-mail address: yuarn438@yahoo.com.tw (Y.-J. Lee)

13 March 2018

Available online 8 June 2018