

Case Report

Preserved evoked conscious perception of phosphenes with direct stimulation of deafferented primary visual cortex☆☆☆



Kelly L. Collins^{a,*}, Devapratim Sarma^b, Shahin Hakimian^{c,e}, Jeff J. Tsai^{c,e}, Jeffrey G. Ojemann^{a,d,e,f}

^a Department of Neurological Surgery, University of Washington, Seattle, WA 98195, USA

^b Department of Physical Medicine and Rehabilitation, University of Pittsburgh, Pittsburgh, PA 15260, USA

^c Department of Neurology, University of Washington, Seattle, WA 98195, USA

^d Department of Radiology, University of Washington, Seattle, WA 98195, USA

^e Harborview Regional Epilepsy Center, University of Washington, Seattle, WA 98195, USA

^f Center for Sensorimotor Neural Engineering, University of Washington, Seattle, WA 98195, USA

ARTICLE INFO

Article history:

Received 8 October 2018

Received in revised form 3 December 2018

Accepted 18 December 2018

Available online 14 January 2019

Keywords:

Neuroprosthesis

Brain computer interface (BCI)

Neural engineering

Plasticity

Consciousness

Perception

ABSTRACT

The premise of neuro-rehabilitation after injury is to access the residual capacity of the nervous system to improve function. We describe a patient who developed a quadrantanopsia and drug-resistant focal epilepsy after an arteriovenous malformation hemorrhage. Thirty years later, he underwent placement of subdural electrodes for seizure mapping. Phosphenes were elicited in the blind right visual field with stimulation of occipital cortex. This case demonstrates that visual cortex may retain functional organization after a partial subcortical visual pathway injury. This persistent conscious mapping suggests that disconnected visual cortex could serve as a region for interfacing with neural prosthetic devices for acquired blindness.

© 2019 The Authors. Published by Elsevier Inc. This is an open access article under the CC BY-NC-ND license (<http://creativecommons.org/licenses/by-nc-nd/4.0/>).

1. Introduction

Neuroprosthetic restoration of lost neurologic function has become a reality, including for vision. One class of visual prostheses creates percepts in blind individuals by direct stimulation of visual cortex [1–3]. Other neuro-restorative strategies have been contemplated through direct cortical stimulation, as in the sensorimotor system [4].

An important question is whether deafferented cerebral cortex retains enough of its original mapping and connectivity, and ability to generate relevant conscious perceptions, to be a viable candidate for use that can successfully interface with a prosthetic device. Cortex that has lost its immediate afferent projections may reorganize, and widespread alterations in cortical maps have been described after injury [5]. In sensorimotor cortex, deafferented cortex changes its field, yet

preserved conscious perception of an amputated limb can be created through stimulation of sensory cortex, despite years of absent input from this body part [6]. This suggests that the organization of the somatosensory cortex remains stable and viable though time and would be amenable to interface with a chronically implanted prosthesis.

In the visual system, primary visual cortex organization remains stable long-term in completely blind individuals [2,3]. Partial injury to the primary visual cortex or proximal visual pathways leads to a conscious defect in the contralateral visual field and is followed by a period of variable recovery of the field. Some studies have supported reorganization of the primary visual cortex following retinal or optic radiation lesioning, [5–9,11], while others have not supported reorganization [13,14]. We report a patient with a long-term visual field deficit from subcortical injury who, nevertheless, generated conscious perception of a visual sensation within the affected field from contralateral occipital cortex stimulation.

2. Case Report

2.1. Presentation

The patient was a 45-year-old right-handed man with epilepsy and a dense upper right quadrantanopsia after the hemorrhage of a left occipital arteriovenous malformation (AVM) at age 15. Focal aware seizures

☆ Funding: This work was supported by the National Institutes of Health [NIH/NINDS R25 NS079200, NIH/NINDS R01 NS065186–01] and the National Science Foundation [NSF EEC 1028725]. The views expressed in this work are those of the authors and do not represent the view of either the National Science Foundation or the National Institutes of Health.

☆☆ Conflicts of Interest: Declarations of interest: none.

* Corresponding author at: UW Department of Neurosurgery, Box 359924, 325 Ninth Avenue, Seattle, WA 98104-2499, USA.

E-mail addresses: kellyco@uw.edu (K.L. Collins), shahink@uw.edu (S. Hakimian), jjtsai@uw.edu (J.J. Tsai), jojemann@uw.edu (J.G. Ojemann).

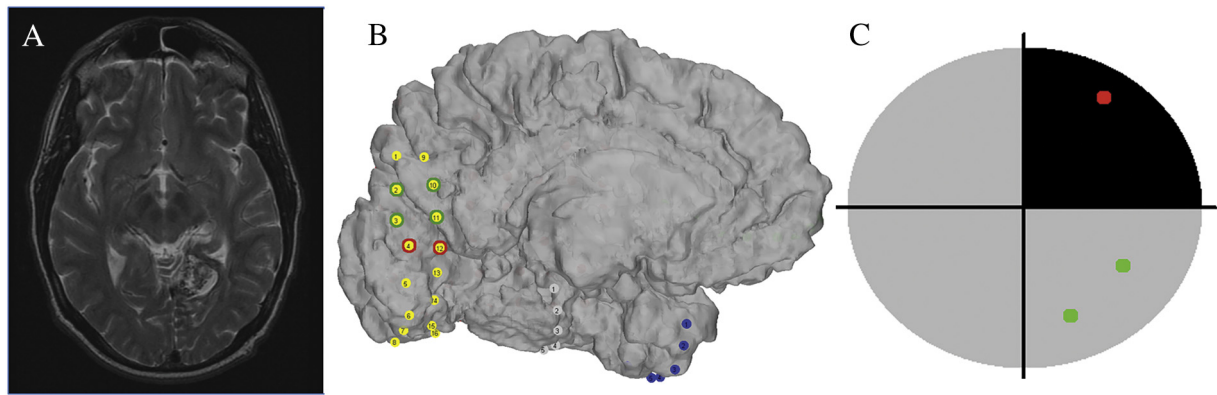

Fig. 1. A: Preoperative MRI demonstrating the left occipital subcortical infarct and associated AVM. B: Reconstructed three-dimensional cortical montage with overlay of electrocorticography grids. Stimulation contact pairs are highlighted on the left occipital grid. C: Representative illustration of the patient's visual fields with dots in the lower right quadrant representing phosphenes from stimulation across contacts 2–10 and 3–11. The dot in the blind upper right quadrant represents phosphenes generated from stimulation across contacts 4 and 12.

originally began with a blinking white light in the right visual field, but later became focal impaired awareness seizures without visual aura. Video-EEG monitoring demonstrated left basal-temporal origin and MRI demonstrated the AVM and surrounding changes in the posterior temporal lobe and temporal-occipital regions including the optic radiations, but sparing primary visual cortex (Fig. 1).

2.2. Cortical Mapping and Surgical Treatment

A left craniotomy for placement of subdural electrodes was performed with stereotactic navigation to assess occipital and medial temporal involvement. Informed consent was obtained for the surgery and subsequent seizure focus mapping. Electrodes placed included a 16 contact array (Ad-Tech, Racine, Wisconsin, USA) of 4 mm diameter platinum contacts with 1 cm center-to-center spacing over the surface of the medial occipital lobe (Fig. 1). More than 100 spontaneous subclinical seizures and focal aware seizures (over 1 week) arose from around the arteriovenous malformation, the left inferior temporooccipital region, and the medial temporal lobe.

Extra-operative cortical mapping (biphasic square wave pulses of 1 ms in 60 Hz trains) of the left occipital array with bipolar stimulation of visual cortex (OCS-2, Integra LifeSciences Corporation, Plainsboro, New Jersey, USA) evoked visions of flashing light in the right lower quadrant from contacts 2–10 at 10 mA (peak-to-peak amplitude) and also from contacts 3–11 at 6 mA. Stimulation across contacts 4–12 at 11 mA resulted in flashes in the blind right superior quadrant. Other than a brief period following the initial injury in which he had seizures with visual hallucinations, the patient had not noted any visual percepts in that region since the rupture of his AVM.

Resection of the medial temporal lobe and cortex adjacent to the AVM resulted in long-term seizure freedom and demonstrated histopathology of an embolized occipital AVM with gliosis around the lesion and in the hippocampus.

3. Discussion

Phosphenes generated by direct electrical stimulation of the visual cortex were first reported by Foerster in 1929 and later by Krause and Schum in 1931 [17,18]. The first cortical visual prosthesis (Brindley and Lewin in 1968) involved a wireless array which created phosphenes which were distinguishable between different electrode pairs [7]. Later, stimulation of blind adult patients [3,21] allowed detection of simple horizontal and vertical lines and a chronically implanted system allowed for recognition of letters and numbers [2]. Today both retinal and central visual implants are under development to restore vision in the visually impaired [16,23].

Visual pathway reorganization occurs, but is variable. After a proximal visual pathway lesion, monkey and cat studies find persistent silent areas in the lateral geniculate nucleus and reorganization is provided by synaptic connections in primary visual cortex rather than more proximal fibers [8,11]. Neurons in the region of primary visual cortex which map to an area of lesioned retina undergo an immediate expansion of their receptive field and begin to respond to stimuli in the visual field adjacent to the scotoma, possibly from an unmasking of pre-existing synaptic connections [5,6,8,11,25]. Studies in humans show variable increase of receptive fields from only border effects, [22] to more extensive fill-in, possibly from long-range horizontal connections from adjacent functional visual cortex [23,24]. Cortical reorganization may occur from the development of feedback connections from higher level visual areas to primary visual cortex and the larger receptive field sizes in these areas may help to guide long-term topographical reorganization [28–30]. This plasticity, while desirable from a rehabilitation standpoint, could theoretically alter the underlying organization of the visual cortex to prevent neuroprosthetic restoration of the original cortical function.

In this patient, we do not know what specific factors may have allowed preserved cortical perception. Possible contributing factors include the subcortical nature of the lesion, any incomplete preservation of visual field, impact of seizures, reorganization related to early damage from the AVM, or even an altered visual map from birth given the presumed presence of the AVM. Though bipolar cortical stimulation appears to be limited to the region stimulated [28], downstream spread of stimulation cannot be excluded.

In contrast to visual input to the brain, little is known about the output from cortex that is impacted by subcortical injury. The idea that perception as a conscious phenomenon can occur from sensory cortex, even cortex with no normal input, has served as a theoretical basis to explain phantom pain [5]. Direct neuroprosthetic stimulation of cortex would not be effective if such cortex lost the ability to induce conscious phenomenon in response to upstream injury. The finding in this patient adds to the small evidence present in humans that such conscious phenomenon, long since absent, can be evoked long after initial injury.

References

- [1] Dobbelle WH, Mladejovsky MG, Girvin JP. Artificial vision for the blind: electrical stimulation of visual cortex offers hope for a functional prosthesis. *Science* 1974; 183:440–4.
- [2] Dobbelle WH. Artificial vision for the blind by connecting a television to the visual cortex. *ASAIO J* 2000;46:3–9.
- [3] Brindley GS. Sensations produced by electrical stimulation of the occipital poles of the cerebral hemispheres and their use in constructing visual prostheses. *Ann R Coll Surg Engl* 1970;47:106–8.

- [4] Johnson LA, Wander JD, Sarma D, Fetz EE, Ojemann JG. Direct electrical stimulation of somatosensory cortex in humans using electrocorticography electrodes: a qualitative and quantitative report. *J Neural Eng* 2013;10:1–16.
- [5] Ramachandran VS, Hirstein W. The perception of phantom limbs. *Brain* 1998;121:1603–30.
- [6] Ojemann JG, Silbergeld DL. Cortical stimulation mapping of phantom limb rolandic cortex. *J Neurosurg* 1995;82:641–4.
- [7] Brindley GS, Lewin WS. The sensations produced by electrical stimulation of the visual cortex. *J Physiol* 1968;196:479–93.
- [8] Calford MB, Schmid LM, Rosa MG. Monocular focal retinal lesions induce short-term topographic plasticity in adult cat visual cortex. *Proc Biol Sci* 1999;266:499–507.
- [9] Calford MB, Wang C, Taglianetti V, Waleszczyk WJ, Burke W, Dreher B. Plasticity in adult cat visual cortex (area 17) following circumscribed monocular lesions of all retinal layers. *J Physiol* 2000;524(Pt 2):587–602.
- [11] Darian-Smith C, Gilbert CD. Topographic reorganization in the striate cortex of the adult cat and monkey is cortically mediated. *J Neurosci* 1995;15:1631–47.
- [13] Gilbert CD, Wiesel TN. Receptive field dynamics in adult primary visual cortex. *Nature* 1992;356:150–2.
- [14] Murakami I, Komatsu H, Kinoshita M. Perceptual filling-in at the scotoma following a monocular retinal lesion in the monkey. *Vis Neurosci* 1997;14:89–101.
- [16] Foerster OJ. Beiträge zur Pathophysiologie der Sehbahn und der Sepsphäre. *Psychol Neurol* 1929;39:463–85.
- [17] Krause F, Schum H. *Neue deutsch Chirurgie.* , vol. 49Stuttgart: Enke; 1931.
- [18] Dobelle WH, Quest DO, Antunes JL, Roberts TS, Girvin JP. Artificial vision for the blind by electrical stimulation of the visual cortex. *Neurosurgery* 1979;5:521–7.
- [21] Calford MB, Wright LL, Metha AB, Taglianetti V. Topographic plasticity in primary visual cortex is mediated by local corticocortical connections. *J Neurosci* 2003;23:6434–42.
- [22] Papanikolaou A, Keliris G a, Papageorgiou TD, Shao Y, Krapp E, Papageorgiou E, et al. Population receptive field analysis of the primary visual cortex complements perimetry in patients with homonymous visual field defects. *Proc Natl Acad Sci U S A* 2014;111:E1656–65.
- [23] Marik S a, Yamahachi H, Meyer zum Alten Borgloh S, Gilbert CD. Large-scale axonal reorganization of inhibitory neurons following retinal lesions. *J Neurosci* 2014;34:1625–32.
- [24] Keck T, Mrsic-Flogel TD, Vaz Afonso M, Eysel UT, Bonhoeffer T, Hübener M. Massive restructuring of neuronal circuits during functional reorganization of adult visual cortex. *Nat Neurosci* 2008;11:1162–7.
- [25] Baker CI, Peli E, Knouf N, Kanwisher NG. Reorganization of visual processing in macular degeneration. *J Neurosci* 2005;25:614–8.
- [28] Haglund MM, Ojemann GA, Blasdel GG. Optical imaging of bipolar cortical stimulation. *J Neurosurg* 1993;78:785–93.