



Correction to: Rathke's cleft cysts: a 6-year experience of surgery vs. observation with comparative volumetric analysis

Garni Barkhoudarian¹ · Sheri K. Palejwala¹ · Shaheryar Ansari¹ · Amalia A. Eisenberg¹ · Xiang Huang¹ · Chester F. Griffiths¹ · Pejman Cohan¹ · Sarah Rettinger¹ · Norman Lavin¹ · Daniel F. Kelly¹

Published online: 10 July 2019
© Springer Science+Business Media, LLC, part of Springer Nature 2019

Correction to: Pituitary
<https://doi.org/10.1007/s11102-019-00962-y>

The original version of this article unfortunately contained errors in legend numbers of Fig. 2 caption. Figure 2 with corrected caption is given below.

Publisher's Note Springer Nature remains neutral with regard to jurisdictional claims in published maps and institutional affiliations.

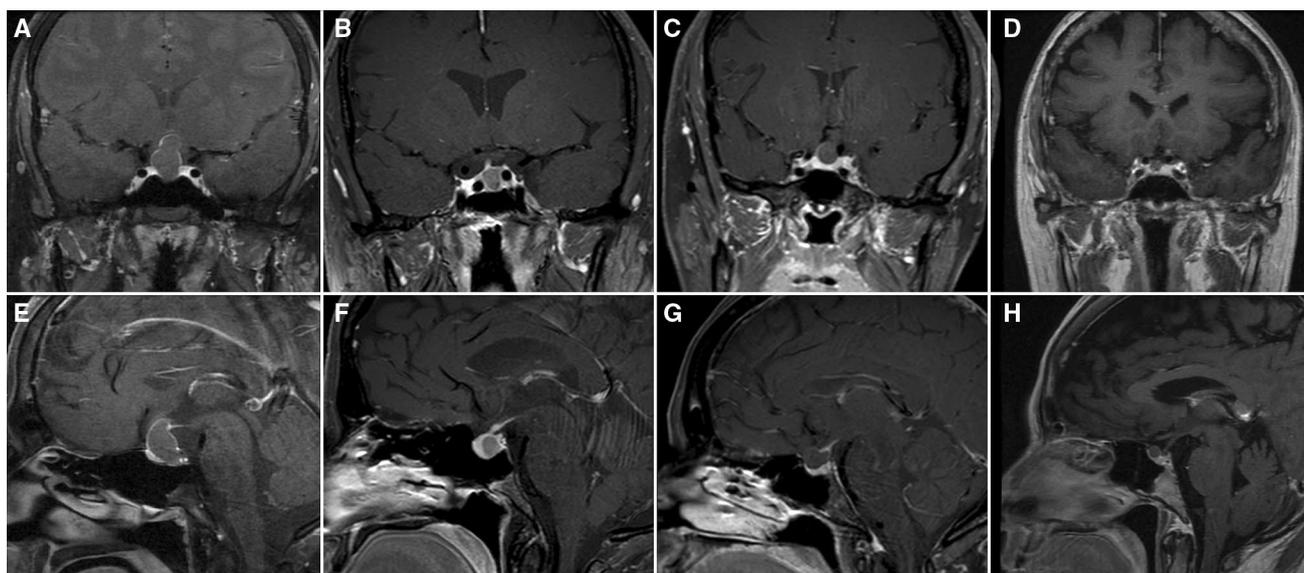

Fig. 2 Coronal and sagittal pituitary protocol MRI images of: **a, e** intraglandular RCC treated surgically; **b, f** intraglandular RCC managed with observation; **c, g** supraglandular RCC treated surgically; **d, h** supraglandular RCC managed with observation

The original article can be found online at <https://doi.org/10.1007/s11102-019-00962-y>.

✉ Garni Barkhoudarian
barkhoudariang@jwci.org

¹ Pacific Neuroscience Institute, John Wayne Cancer Institute at Providence's Saint John's Health Center, 2125 Arizona Ave., Santa Monica, CA 90404, USA