



Usefulness of platelet-rich fibrin as a hemostatic agent after dental extractions in patients receiving anticoagulant therapy with factor Xa inhibitors: a case series

Carlos Fernando de Almeida Barros Mourão^{1,2} · Richard J Miron³ · Rafael Coutinho de Mello Machado² · Shahram Ghanaati⁴ · Gutemberg Gomes Alves¹ · Mônica Diuana Calasans-Maia²

Received: 4 December 2018 / Accepted: 30 April 2019 / Published online: 17 May 2019
© Springer-Verlag GmbH Germany, part of Springer Nature 2019

Abstract

Purpose To evaluate the clinical outcomes of platelet-rich fibrin (PRF) application for hemostasis after dental extraction in patients receiving anticoagulant therapy with factor Xa inhibitors.

Methods In total, 25 patients receiving anticoagulant therapy with rivaroxaban or apixaban who required routine dental extraction were evaluated. In all patients, PRF was used for hemostasis in addition to adapting sutures. Bleeding was subjectively assessed using a sterilize gauze pad at 24, 48, and 72 h after the procedure.

Results All invited participants (n = 25) consented to participate. The PRF clots successfully arrested bleeding after extraction in all patients, with no complications at any time point after the procedure. Favorable soft tissue healing was observed during suture removal at 10 days after the procedure in all patients, with no signs of infection or late healing.

Conclusions The results of this case series indicate that PRF is a promising natural hemostatic agent for the management of bleeding after dental extraction in patients receiving factor Xa inhibitor therapy. Further controlled clinical studies with larger patient samples are necessary to clarify the findings of this case series.

Keywords Platelet-rich fibrin · Anticoagulant therapy · Clot stability · Hemostasis · Dental extraction

Introduction

Several patients routinely require anticoagulant drugs for the prevention and treatment of thromboembolic complications associated with various medical conditions such as pulmonary

embolism, venous thrombosis, atrial fibrillation (AF), prosthetic heart valves, and acute myocardial infarction. These drugs may even be administered before orthopedic surgeries [1, 2]. Drugs such as coumarin and its derivatives (warfarin), which belong to the class of vitamin K antagonists, have been extensively used via the oral route over the past few decades [1, 2]. These drugs act by inhibiting various factors of the coagulation cascade and are sensitive to the influence of food and other drugs, particularly non-steroidal anti-inflammatory drugs and certain antibiotics, which consequently require dose adjustments [1, 3]. Patients receiving these drugs also require constant laboratory monitoring of the prothrombin time (PT) and the international normalized ratio (INR), with an INR value of 2.0–3.0 considered appropriate for effective anticoagulation in most conditions [1–3].

Recently, a new class of anticoagulants, also known as new oral anticoagulants (NOAs), was introduced. The drugs are direct inhibitors of coagulation factors II (thrombin) and Xa and include dabigatran etexilate (factor II inhibitor) and rivaroxaban and apixaban (inhibitors of factor Xa). These

✉ Carlos Fernando de Almeida Barros Mourão

¹ Department of Molecular and Cell Biology, Institute of Biology, Fluminense Federal University, Niterói, Rio de Janeiro, Brazil

² Department of Oral Surgery, Dentistry School, Fluminense Federal University, Niterói, Rio de Janeiro, Brazil

³ Department of Periodontology, University of Bern, Bern, Switzerland

⁴ Department of Maxillofacial, Clinic for Maxillofacial and Plastic Surgery, Johann Wolfgang Goethe University, Frankfurt Am Main, Germany

NOAs provide adequate anticoagulation and exhibit minimal interference with food and interactions with other drugs [1, 4–6].

Surgical procedures in patients receiving anticoagulant therapy remain a challenge because of the increased risk of perioperative hemorrhage. While the continued use of anticoagulants increases the risk of bleeding, their withdrawal increases the risk of thromboembolic complications. In such cases, clinical management should be based on the risk of bleeding due to the proposed procedure and the risk of thromboembolic complications due to an underlying medical condition [1, 4, 7]. In patients receiving treatment with vitamin K antagonists, oral procedures with a low risk of bleeding, such as simple tooth extraction, small biopsies, and simple periodontal procedures, can be performed without withdrawal of the anticoagulant drug, provided the INR values are at therapeutic levels [8, 9]. Previous studies have suggested that minor procedures can be safely performed without a risk of major hemorrhagic complications in patients with INR values of up to 4.0, although local bleeding control measures such as the use of hemostatic sponges, fibrin glue, oxidized cellulose, and topical antifibrinolytics, are necessary [7, 10, 11]. However, there is insufficient evidence on the safety of invasive oral surgical procedures in patients receiving NOAs [2, 4].

In a recent study, platelet-rich fibrin (PRF) was proposed as a hemostatic agent for use during oral surgical procedures [12]. It was found that hemostasis was successfully induced by an autologous fibrin mesh, with favorable clot stability. Moreover, Sammartino et al. [13] provided evidence of the potential effectiveness of PRF in the prevention of hemorrhagic events after dental extractions in patients receiving anticoagulant therapy with warfarin. However, to our knowledge, no study has evaluated the usefulness of PRF for bleeding management in patients receiving factor Xa inhibitor treatment.

Therefore, the aim of the present study was to evaluate the clinical outcomes of PRF application for hemostasis after dental extractions in patients receiving anticoagulant therapy with factor Xa inhibitors.

Materials and methods

Study design

This case series is in accordance with the CARE case report guidelines [14] for ensuring the accuracy and transparency of the evidence.

Patient selection

This case series included 25 patients who required routine dental extraction under anticoagulant therapy with rivaroxaban or apixaban. A total of 44 dental extractions were

performed after each patient signed a free informed consent form at a private clinic in Brazil. The inclusion of participants was based on their screening at the surgery clinic between 2017 and 2018.

PRF preparation

From each patient, a blood sample was collected using a 21G needle (BD®, Brazil) in a 10-mL glass collection tube (BD®, Brazil) without additional chemicals. After collection, the blood was immediately centrifuged in a vertical rotor centrifuge (FibrinFuge25®, Montserrat, São Paulo, Brazil) at 708g for 12 min [15]. At the end of the procedure, the samples were removed from the collection tubes and directly placed in the extraction sockets.

Extraction procedures

All extraction procedures were performed by a single experienced oral surgeon in the presence of a second professional in charge of data collection. The following information was gathered: age, sex, systemic condition, extraction site, and the amount of postoperative bleeding at 24, 48, and 72 h after extraction and PRF placement. All patients were placed under the same preoperative treatment protocol based on the characteristics inherent to each procedure. Local anesthesia was induced with 2% lidocaine with 1:100,000 epinephrine (3.6 mL for each patient; DFL®, Brazil), and tooth extraction was performed using the appropriate technique. Sutures were placed using catgut threads in a 4–0 needle (*Johnson & Johnson*®, Brazil). The number of PRF clots was selected as per the surgeon's judgment and the size of the defect. The clots were adequately packed into the extraction sockets, followed by the placement of a final cross suture overlaying the clots.

Bleeding evaluation

After the procedure, the patients remained under the care of the oral surgeon for 2 h, following which bleeding was subjectively assessed by placing a sterile dry gauze pad at the extraction site and evaluating the presence of the blood on the pad. All patients returned to the dental office at 24, 48, and 72 h after the procedure for subjective bleeding assessments, and they reported slight bleeding for a few hours during the first 24 h.

Results

Ten men and 14 women with a mean age of 72.44 ± 14.90 years (range, 34–91 years) were included in this study. Most of the extraction procedures involved the mandibular teeth (24 mandibular tooth extractions and 20 maxillary tooth

extractions). The data collected for all patients are presented in Tables 1 and 2, in chronological order of treatment. The mean duration of anticoagulant therapy was 9.6 ± 3.18 months (range, 5–15 months).

The PRF clots successfully arrested bleeding after extraction in all patients, with no complications at any time point after the procedure. Table 1 shows that no bleeding was observed at 24 and 48 h after the procedure in all patients. Moreover, there was no postoperative infection at 7 days after the procedure, and favorable soft tissue healing was observed during suture removal at 10 days. Figures 1, 2, 3, and 4 illustrate a representative case (patient no. 2) involving a mandibular second molar with a combined periodontal–endodontic lesion identified on a radiograph (Fig. 1). The surgeon proceeded with tooth extraction, following which there was severe bleeding (Fig. 2). Two PRF clots were inserted into the extraction socket, followed by suture placement (Fig. 3). Postoperative adaptation of the PRF clots within the extraction socket resulted in arrested bleeding (Fig. 3). Favorable healing was observed at 10 days after the procedure (Fig. 4).

Discussion

The treatment of patients receiving anticoagulant therapy is perceived as a challenge by oral surgeons, because such patients present an increased risk of bleeding during and after surgical procedures [16–18]. For many years, even minor surgical procedures were contraindicated in such patients unless their medication regimens were modified for a certain period before/after surgery in order to avoid excessive bleeding [16, 18, 19]. To our knowledge, no study has assessed the actual risk of bleeding in patients receiving treatment with NOAs such as rivaroxaban and apixaban who require surgical dental procedures. Furthermore, no established treatment protocol is available for such patients, although evidence suggests that good maintenance of anticoagulant therapy (proper INR values) and the implementation of local hemostatic measures in patients with normal renal function are adequate for performing routine dental extractions [4]. Thus, the present study is the first to investigate the usefulness of PRF as a natural fibrin mesh favoring clot formation/stability after dental extractions in patients receiving factor Xa inhibitor therapy.

Table 1 Data collected from the participants

Patients	Age	Sex	Systemic condition	Extraction site	Membranes per site	Bleeding 2 h	Bleeding 24 h	Bleeding 48 h
No. 1	84	M	Non-valvular atrial fibrillation	26	2	+	–	–
No. 2	34	M	Venous thromboembolism prophylaxis	47	2	+	–	–
No. 3	67	F	Deep vein thrombosis	28	2	+	–	–
No. 4	78	M	Venous thromboembolism prophylaxis	41/42	3	+	–	–
No. 5	68	F	Deep vein thrombosis	23	2	+	–	–
No. 6	55	F	Deep vein thrombosis	26/27	2	+	–	–
No. 7	84	M	Venous thromboembolism prophylaxis	17	2	+	–	–
No. 8	87	M	Non-valvular atrial fibrillation	33/34	3	+	–	–
No. 9	79	M	Venous thromboembolism prophylaxis	14/16	2	+	–	–
No. 10	76	F	Venous thromboembolism prophylaxis	38	2	+	–	–
No. 11	49	F	Deep vein thrombosis	46	2	+	–	–
No. 12	64	F	Venous thromboembolism prophylaxis	16	2	+	–	–
No. 13	75	F	Venous thromboembolism prophylaxis	22/23	3	+	–	–
No. 14	66	M	Venous thromboembolism prophylaxis	27	2	+	–	–
No. 15	84	F	Venous thromboembolism prophylaxis	41	1	+	–	–
No. 16	67	F	Venous thromboembolism prophylaxis	32/31/42/42	3	+	–	–
No. 17	76	F	Venous thromboembolism prophylaxis	46/47	3	+	–	–
No. 18	75	M	Venous thromboembolism prophylaxis	27/28	3	+	–	–
No. 19	78	F	Venous thromboembolism prophylaxis	33/34	2	+	–	–
No. 20	91	M	Venous thromboembolism prophylaxis	44/45	2	+	–	–
No. 21	67	F	Deep vein thrombosis	23/24	2	+	–	–
No. 22	84	F	Venous thromboembolism prophylaxis	26/27	3	+	–	–
No. 23	86	M	Venous thromboembolism prophylaxis	31/32/41/42	3	+	–	–
No. 24	64	F	Venous thromboembolism prophylaxis	44/45	3	+	–	–
No. 25	73	F	Venous thromboembolism prophylaxis	27/28	3	+	–	–

Table 2 The reason for dental extractions and the type and time of use of the medicine per patients

Patient	Dental extraction reason	Medicine	Anticoagulant therapy (months)
No. 1	Root fracture	Rivoroxaban	8
No. 2	Endo-perio lesion	Apixaban	6
No. 3	Extension of caries lesion	Rivoroxaban	12
No. 4	Extension of caries lesion	Rivoroxaban	11
No. 5	Endo-perio lesion	Rivoroxaban	5
No. 6	Extension of caries lesion	Apixaban	11
No. 7	Root Fracture	Rivoroxaban	12
No. 8	Extension of caries lesion	Rivoroxaban	14
No. 9	Endo-perio lesion	Rivoroxaban	8
No. 10	Extension of caries lesion	Rivoroxaban	7
No. 11	Extension of caries lesion	Apixaban	6
No. 12	Root fracture	Rivoroxaban	15
No. 13	Extension of caries lesion	Rivoroxaban	13
No. 14	Extension of caries lesion	Rivoroxaban	7
No. 15	Endo-perio lesion	Rivoroxaban	9
No. 16	Endo-perio lesion	Apixaban	6
No. 17	Extension of caries lesion	Rivoroxaban	11
No. 18	Endo-perio lesion	Rivoroxaban	9
No. 19	Extension of caries lesion	Rivoroxaban	8
No. 20	Extension of caries lesion	Rivoroxaban	13
No. 21	Endo-perio lesion	Rivoroxaban	8
No. 22	Endo-perio lesion	Rivoroxaban	14
No. 23	Extension of caries lesion	Rivoroxaban	12
No. 24	Extension of caries lesion	Rivoroxaban	6
No. 25	Endo-perio lesion	Rivoroxaban	9

We found that PRF was a promising natural hemostatic agent for patients receiving anticoagulant therapy with factor Xa inhibitors, consistent with the initial findings of Sammartino et al. (2011) [13]. All extraction sockets in our study showed no signs of bleeding at 24 h after the procedure, which is normally observed in individuals who are not receiving anticoagulant therapy [20]. Moreover, clinical evaluation immediately after tooth extraction (Figs. 2 and 3) showed reduced bleeding that was maintained throughout the healing process.



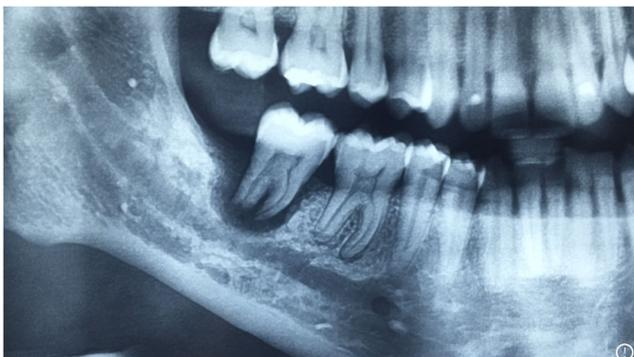

Fig. 1 A radiograph showing a combined periodontal–endodontic lesion involving the second mandibular molar in a patient receiving anticoagulant therapy with a factor Xa inhibitor

Because clot formation is essential for wound healing, PRF application initiates the process and favors the further clotting of whole-blood oozing from the extraction site. Various other studies found that PRF could be similarly utilized for the management of bleeding after extraction of the mandibular third



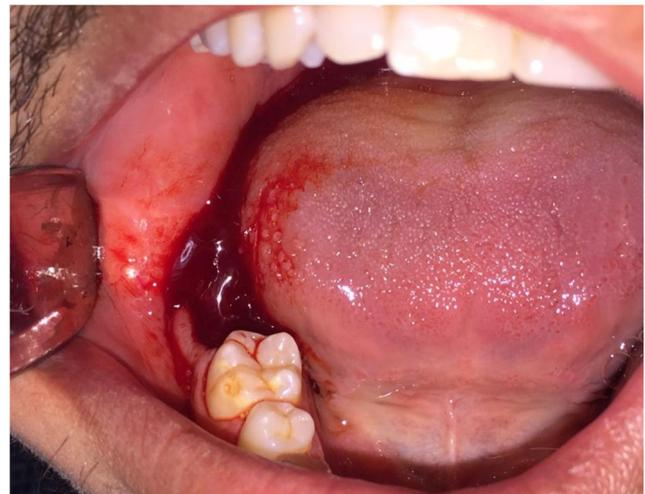

Fig. 2 Severe bleeding after extraction of the second mandibular molar in a patient receiving anticoagulant therapy with a factor Xa inhibitor



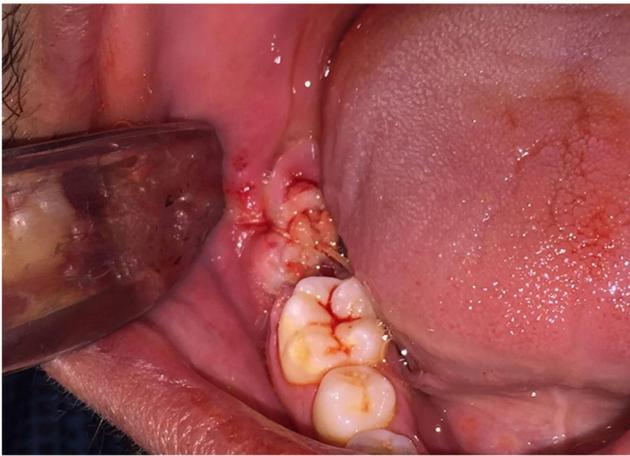

Fig. 3 Placement and suturing of platelet-rich fibrin (PRF) clots in the socket for the management of severe bleeding after extraction of the second mandibular molar in a patient receiving anticoagulant therapy with a factor Xa inhibitor

molar [21–24], which is situated in an area often prone to several complications. A considerable decrease in the rate of complications was also observed after the use of PRF [22, 23]. Previous systematic reviews evaluated the effects of PRF in third molars socket post-extraction on promoting bone and soft tissue healing [25], pain relief [26–28], swelling, trismus, and reducing the incidence of alveolar osteitis [27, 29] after tooth extraction when compared with dental socket without filling, but none of them had evaluated the use of PRF as a potential hemostatic agent.

The primary mechanism of action of PRF is possibly related to its ability to act as a functional physical barrier [12, 13]. The use of autologous fibrin material facilitates the activation of the coagulation cascade [12, 13], leading to the establishment of a stable clot at the surgical site. However, there is a possibility that the quality of the final fibrin mesh produced using the standard



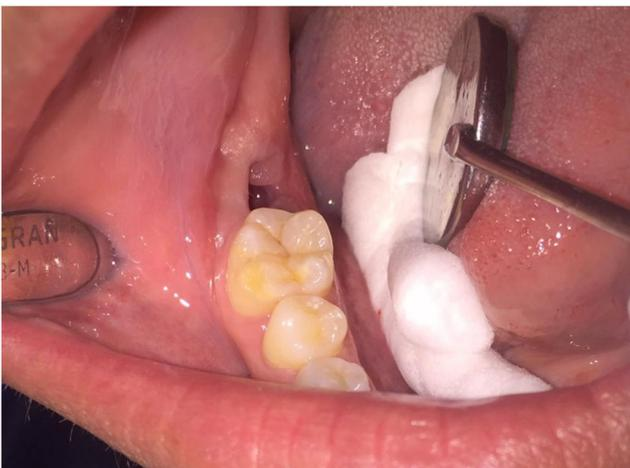

Fig. 4 Image showing the healing process 10 days after platelet-rich fibrin (PRF) application for the management of severe bleeding after extraction of the second mandibular molar in a patient receiving anticoagulant therapy with a factor Xa inhibitor

protocol could be altered by the anticoagulant drug being taken by the patient. Nevertheless, a recent study comparing the quality of concentrated blood-derived growth factors between healthy patients and those taking anticoagulant therapy showed no qualitative differences between the two groups [30]. This indicates that the action of basal prothrombin, along with the silica in the collection tubes and the mechanical action of the centrifuge, may be sufficient for the formation of a good-quality clot in patients receiving anticoagulants. Oxygen is involved in the coagulation cascade of prothrombin and fibrinogen [31]; therefore, in cases where a full-thickness fibrin clot is not formed, removal of the centrifugation tube caps is recommended for adequate oxygenation within the centrifugation tubes, which leads to appropriate fibrin clot formation.

Although further studies are necessary to compare the efficacy of PRF with that of other clinically available hemostatic agents, this case series introduces a promising alternative approach for patients receiving factor Xa inhibitor therapy, with the findings creating a foundation for further controlled clinical studies with larger patient samples are necessary to clarify the findings of this case series, involving not only patients receiving anticoagulants but also healthy patients. Even though the risk of bleeding after dental extractions is consistently lower in patients receiving factor Xa inhibitors than in those receiving warfarin [32], PRF may serve as an alternative low-cost autologous hemostatic agent with regenerative properties for these patients.

Conclusions

Within the study limitations, the findings suggest that PRF is a promising natural hemostatic agent for the management of bleeding after dental extraction in patients receiving factor Xa inhibitor therapy.

Compliance with ethical standards

Conflict of interest The authors declare that they have no conflict of interest.

Ethical approval All procedures performed in studies involving human participants were in accordance with the ethical standards of the institutional and/or national research committee and with the 1964 Helsinki declaration and its later amendments or comparable ethical standards.

Informed consent Informed consent was obtained from all individual participants included in the study.

References

1. Blinder D, Manor Y, Martinowitz U, Taicher S (2001) Dental extractions in patients maintained on oral anticoagulant therapy: comparison of INR value with occurrence of postoperative bleeding. *Int J Oral Maxillofac Surg* 30:518–521

2. Firriolo FJ, Hupp WS (2012) Beyond warfarin: the new generation of oral anticoagulants and their implications for the management of dental patients. *Oral Surg Oral Med Oral Pathol Oral Radiol* 113:431–441
3. Malden N (2005) Dental procedures can and undertaken without alteration of oral anticoagulant regimen. *Evid Based Dent* 6:11
4. Costantinides F, Rizzo R, Pascazio L, Maglione M (2016) Managing patients taking oral anticoagulants (NOAs) in dentistry: a discussion paper on clinical implications. *BMC Oral Health* 16:5–9
5. O'Dell KM, Igawa D, Hsin J (2012) New oral anticoagulants for atrial fibrillation : a review of clinical trials. *Clin Ther* 3(4):894–901
6. O'Connell JE, Stassen LF (2014) New oral anticoagulants and their implications for dental patients. *J Go Dent Assoc* 60:137–143
7. Carter G, Goss A (2003) Tranexamic acid mouthwash : a prospective randomized study of a 2-day regimen vs 5-day regimen to prevent postoperative bleeding in anticoagulated patients requiring dental extractions. *Int J Oral Maxillofac Surg* 32:504–507
8. Aframian DJ, Lalla RV, Peterson DE (2007) Management of dental patients taking common hemostasis-altering medications. *Oral Surg Oral Med Oral Pathol Oral Radiol Endod* 103:S45.e1–S45.11
9. Bacci C, Maglione M, Favero L, Perini A, Di Lenarda R, Berengo M et al (2010) Management of dental extraction in patients undergoing anticoagulant treatment. Results from a large, multicentre, prospective, case- control study. *Thromb Haemost* 104:972–975
10. Perry DJ, Noakes TJ, Helliwell THE (2007) British Dental Society. Guidelines for the management of patients on oral anticoagulants requiring dental surgery. *Br Dent J* 203:389–393
11. Bajkin BV, Selaković SD, Mirković SN, Šarčev IN, Tadić AJ, Milekić BR (2014) Comparison of efficacy of local hemostatic modalities in anticoagulated patients undergoing tooth extractions. *Vojnosanit Pregl* 71:1097–1101
12. de Almeida Barros Mourão CF, Calasans-Maia MD, de Mello Machado RC, de Brito Resende RF, Alves GG (2018) The use of platelet-rich fibrin as a hemostatic material in oral soft tissues. *Oral Maxillofac Surg* 22:329–333
13. Sammartino G, Dohan Ehrenfest DM, Carile F, Tia M, Bucci P (2011) Prevention of hemorrhagic complications after dental extractions into open heart surgery patients under anticoagulant therapy: the use of leukocyte- and platelet-rich fibrin. *J Oral Implantol* 37:681–690
14. Riley DS, Barber MS, Kienle GS, Aronson JK, von Schoen-Angerer T, Tugwell P, Kiene H, Helfand M, Altman DG, Sox H, Werthmann PG, Moher D, Rison RA, Shamseer L, Koch CA, Sun GH, Hanaway P, Sudak NL, Kaszkin-Bettag M, Carpenter JE, Gagnier JJ (2017) CARE guidelines for case reports: explanation and elaboration document. *Br Clin Epidemiol* 89:218–235
15. Miron R, Choukroun J, Ghanaati S (2018) Controversies related to scientific report describing g-forces from studies on platelet-rich fibrin: necessity for standardization of relative centrifugal force values. *Int J Growth Factors Stem Cells Dent* 1:80–89
16. Blinder D, Manor Y, Martinowitz U, Taicher S, Hashomer T (1999) Dental extractions in patients maintained on continued oral anticoagulant: comparison of local hemostatic modalities. *Oral Surg Oral Med Oral Pathol Oral Radiol Endod* 88:137–140
17. Karsli ED, Erdogan O, Esen E, Acarturk E (2011) Comparison of the effects of warfarin and heparin on bleeding caused by dental extraction: a clinical study. *J Oral Maxillofac Surg* 69:2500–2507
18. Scully C, Wolff A (2002) Oral surgery in patients on anticoagulant therapy. *Oral Surg Oral Med Oral Pathol Oral Radiol Endod* 94:57–64
19. Queiroz SIML, Alves HS, de Assis GM, Conceicao TS, Germano AR, da Silva JS (2016) An evaluation of the efficacy of local hemostatic measures in dental patients taking oral anticoagulants: a critical review of the literature over the past two decades. *Curr Clin Pharmacol* 11:230–240
20. Moran IJ, Richardson L, Heliotis M, Bewick A (2017) A bleeding socket after tooth extraction. *BMJ*. 3(357):j1217
21. Hoaglin DR, Lines GK (2013) Prevention of localized osteitis in mandibular third- molar sites using platelet-rich fibrin. *Int J Dent* 2013:875380
22. Eshghpour M, Danaeifar N, Kermani H, Nejat AH (2018) Does intra-alveolar application of chlorhexidine gel in combination with platelet-rich fibrin have an advantage over application of platelet-rich fibrin in decreasing alveolar osteitis after mandibular third molar surgery? A double-blinded randomized clinical trial. *J Oral Maxillofac Surg* 76:939.e1–939.e7
23. Daugela P, Grimuta V, Sakavicius D, Jonaitis J, Juodzbaly G (2018) Influence of leukocyte- and platelet-rich fibrin (L-PRF) on the outcomes of impacted mandibular third molar removal surgery: a split-mouth randomized clinical trial. *Quintessence Int* 49:377–388
24. Jeyaraj PE, Chakranarayan A (2018) Soft tissue healing and bony regeneration of impacted mandibular third molar extraction sockets, following postoperative incorporation of platelet-rich fibrin. *Ann Maxillofac Surg* 8:10–18
25. Del Fabbro M, Bucchi C, Lolato A, Corbella S, Testori T, Taschieri S (2017) Healing of postextraction sockets preserved with autologous platelet concentrates. A systematic review and meta-analysis. *J Oral Maxillofac Surg* 75:1601–1615
26. Al-Hamed FS, Tawfik MAM, Abdelfadil E, Al-Saleh MAQ (2017) Efficacy of platelet-rich fibrin after mandibular third molar extraction: a systematic review and meta-analysis. *Oral Maxillofac Surg* 75:1124–1135
27. He Y, Chen J, Huang Y, Pan Q, Nie M (2017) Local application of platelet rich fibrin during lower third molar extraction improves treatment outcomes. *J Oral Maxillofac Surg* 75:2497–2506
28. Castro AB, Meschi N, Temmerman A, Pinto N, Lambrechts P, Teughels W, Quirynen M (2017) Regenerative potential of leukocyte- and platelet-rich fibrin. Part B: sinus floor elevation, alveolar ridge preservation, and implant therapy. A systematic review. *J Clin Periodontol* 44:225–234
29. Canellas JVS, Ritto FG, Medeiros PJD (2017) Evaluation of post-operative complications after mandibular third molar surgery with the use of platelet-rich fibrin: a systematic review and meta-analysis. *Int J Oral Maxillofac Surg* 46:1138–1146
30. Velier M, Magalon J, Daumas A, Cassar M, Francois P, Ghazouane A, Philandrianos C, Bertrand B, Frere C, Bernot D, Villani P, George FD, Sabatier F (2018) Production of platelet-rich plasma gel from elderly patients under antithrombotic drugs: perspectives in chronic wounds care. *Platelets* 29:496–503
31. Weisel JW, Rustem-Litvinov I (2017) Fibrin formation, structure and properties subcell. *Biochem* 82:405–456
32. Caliskan M, Tükel HC, Benlidayi ME, Deniz A (2017) Is it necessary to alter anticoagulation therapy for tooth extraction in patients taking direct oral anticoagulants? *Med Oral Patol Oral Cir Bucal* 22:e767–e773

Publisher's note Springer Nature remains neutral with regard to jurisdictional claims in published maps and institutional affiliations.