

Clinical Paper
Orthognathic Surgery

Oral health-related quality of life following orthognathic surgery for class III correction its relationship with cephalometric changes

A. Geramy¹, A. Mazaheri Nazarifar²,
A. Saffar Shahroudi³,
S. Sheikhzadeh⁴

¹Dental Research Center, Dentistry Research Institute, Tehran University of Medical Sciences, Tehran, Iran; ²Department of Prosthodontics, School of Dentistry, Isfahan University of Medical Sciences, Isfahan, Iran; ³Department of Orthodontics, School of Dentistry, Tehran University of Medical Sciences, Tehran, Iran; ⁴Dental Materials Research Center, Institute of Health, Babol University of Medical Sciences, Babol, Iran

A. Geramy, A. Mazaheri Nazarifar, A. Saffar Shahroudi, S. Sheikhzadeh: Oral health-related quality of life following orthognathic surgery for class III correction its relationship with cephalometric changes. *Int. J. Oral Maxillofac. Surg.* 2019; 48: 1434–1439. © 2019 Published by Elsevier Ltd on behalf of International Association of Oral and Maxillofacial Surgeons.

Abstract. The aim of this study was to investigate the cephalometric changes following orthognathic surgery for class III correction and to compare these with the changes in patient perceptions of their oral health-related quality of life (OHRQoL). Twenty-nine severe skeletal class III patients, who were candidates for bilateral sagittal split osteotomy and Le Fort I osteotomy, completed the Persian version of the Oral Health Impact Profile OHIP-14 questionnaire before any orthodontic treatment (T0) and at 6 months after the surgery (T1). Cephalometric analyses were performed at T0 and T1 and the changes in 13 hard and soft tissue profile indices were assessed by means of the paired t-test. The correlation between facial changes following treatment and the OHIP-14 item scores were tested by Pearson correlation analysis. The increase in upper lip protrusion following surgery was correlated with an increase in OHRQoL, especially in the domains of pronouncing words, taste, and diet, as well as the total OHIP-14 score. However, the increase in upper lip length and the decrease in lower lip protrusion correlated positively with worsening of some of the OHIP items. Although orthognathic surgery led to ideal cephalometric results, the patients' OHRQoL was improved in some aspects and impaired in others.

Key words: orthognathic surgery; oral health-related quality of life; class III.

Accepted for publication 19 March 2019
Available online 20 May 2019

One of the most important factors motivating patients to seek orthodontic-surgical treatment is facial aesthetics^{1,2}. Different studies have demonstrated that patients

with severe malocclusion, especially those requiring orthognathic surgery, have lower oral health-related quality of life (OHR-QoL), mostly due to the great impact of

facial aesthetics on patient self-confidence and social acceptance^{3,4}.

Orthognathic surgery may impair the patient's psychological state⁵. Besides

the functional and aesthetic outcomes, different factors such as interpersonal interactions, social acceptance, and post-surgical morbidity may affect OHRQoL⁶⁻⁸. Oland et al. stated that the pre-treatment motivation could significantly influence post-surgical satisfaction, and patients with oral function as the motivation showed the lowest satisfaction after orthognathic surgery⁹.

Cephalometric norms and surgeon preference regarding the facial soft tissue are commonly the initial guidance to define the necessary movement of the jaw bases during orthognathic surgery. Unfortunately, the resultant facial changes after surgery may differ from the patient's expectations of aesthetics^{10,11}.

Different questionnaires have been developed to measure patient OHRQoL. These tools are used widely in different countries to evaluate the patient's point of view about the influence of medical and dental treatment on their daily life. Slade and Spencer introduced the oral health impact profile (OHIP) questionnaire to assess the levels of dysfunction, discomfort, and disability due to oral disorders¹². Slade derived a subset of items from the OHIP-49 questionnaire to produce the OHIP-14 to measure functional limitations, social aspects of disability, and handicaps¹³. The OHIP-14 was translated into Persian and validated by Ravaghi et al. in 2010, and the Persian version of the OHIP-14 has been applied as a reliable questionnaire to measure OHRQoL of native Persian speakers since then¹⁴.

Although different studies had been conducted to evaluate OHRQoL^{2,5,7,11} or facial changes^{6,15-17} after orthognathic surgery, the correlation of these aspects has not received much attention in the literature. Thus, the aim of the present study was to evaluate the cephalometric changes in the hard and soft tissues of patients undergoing orthodontic and surgical treatment for class III correction and to investigate their relationships with the changes in patient OHRQoL.

Methods

In this prospective cohort study, data from 29 severe skeletal class III patients (17 female and 12 male) seeking orthodontic treatment were gathered. After obtaining ethical approval from the ethics committee of the university, patients meeting the following criteria were included in the study: Persian patients who were skeletal class III (A-point–nasion–B-point (ANB) angle cephalometric measurement of 0° or less) and who were candidates for fixed

orthodontic treatment along with orthognathic surgery. The patients were treated using a 0.022-inch MBT bracket system, and surgery consisted of a one-piece Le Fort I osteotomy for maxillary advancement along with mandibular setback by bilateral sagittal split osteotomy (BSSO) with rigid fixation. Patients with cleft lip and palate or any other craniofacial syndromes, an asymmetric face, or a temporomandibular disorder were excluded from the study.

The participants' OHRQoL was assessed using the Persian version of the OHIP-14 questionnaire, which includes seven conceptual dimensions of OHRQoL: functional limitation, physical pain, psychological discomfort, physical disability, psychological disability, social disability, and social handicap. There are two items in the questionnaire to measure each dimension and consequently the questionnaire consists of 14 items. Respondents choose one response code from 0 to 4 for each item, corresponding to 'never', 'hardly ever', 'occasionally', 'fairly often', and 'very often', respectively. The values of the 14 items are summed to calculate the final OHIP-14 severity score, which can range from 0 to 56.

The patients were instructed to complete the OHIP-14 questionnaire before any orthodontic treatment (T0) and at 6 months after the surgery (T1), and the OHIP-14 severity score was calculated.

To assess the impact of surgery on the patient's profile, a cephalometric analysis

was performed. Patients were referred to the same radiology centre, and lateral cephalograms at the same magnification were obtained at T0 and T1. These lateral cephalograms were obtained in natural head position, with lips at rest and teeth in centric occlusion with light contact. Thirteen cephalometric indices were measured in the pre- and post-surgical phases by one examiner (Fig. 1; listed in Table 2). To assess the intra-examiner reliability, the measurements were repeated 1 month after the initial evaluation. The intra-examiner reliability was approximately 0.91, which shows a high reproducibility.

The statistical analysis was conducted using IBM SPSS Statistics for Windows, version 21.0 (IBM Corp., Armonk, NY, USA). The Kolmogorov–Smirnov normality test was performed. The paired t-test was used to compare the changes in cephalometric indices. The correlation between facial changes due to treatment and OHIP-14 item scores was tested by Pearson correlation analysis.

Results

Over a 3-year period, data were collected from 29 severe skeletal class III patients with a mean age of 24.23 ± 4.2 years. The mean OHIP-14 item scores are shown in Table 1. Among the 14 items, there were significant changes in items OH-4, OH-8, OH-9, and OH-10 after orthognathic surgery.

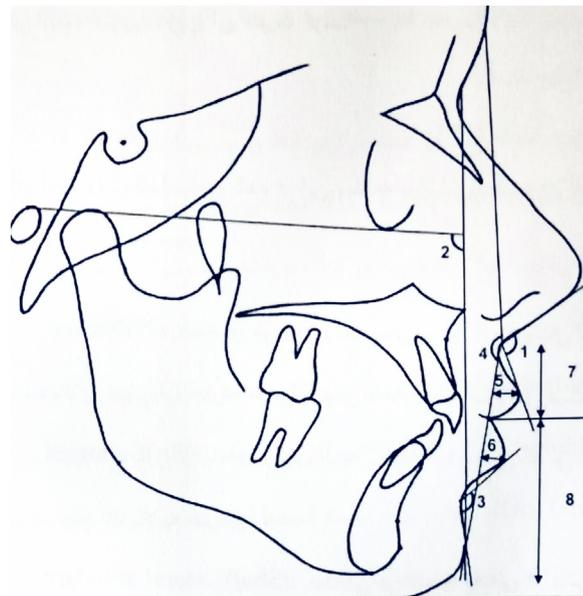

Fig. 1. Soft tissue cephalometric indices applied in this study: 1: nasolabial angle; 2: facial angle; 3: mentolabial angle; 4: convexity angle; 5: upper lip protrusion; 6: lower lip protrusion; 7: upper lip length; 8: lower lip length.

Table 1. Changes in OHIP-14 item scores before and after the surgery.

Parameters ^a	Score, mean (SD)		P-value ^b
	Pre-surgical	Post-surgical	
OH-1	1.86 (0.95)	1.93 (1.19)	0.811
OH-2	1.55 (0.87)	1.76 (1.05)	0.410
OH-3	2.28 (1.38)	2.21 (1.20)	0.768
OH-4	2.66 (1.1.7)	1.93 (1.13)	0.004*
OH-5	2.97 (1.29)	2.41 (1.26)	0.76
OH-6	1.83 (1.00)	1.45 (0.78)	0.051
OH-7	2.14 (0.99)	1.83 (1.13)	0.286
OH-8	2.31 (1.13)	1.83 (1.03)	0.022*
OH-9	2.76 (0.98)	1.63 (0.92)	<0.001*
OH-10	2.07 (1.13)	1.38 (0.73)	0.003*
OH-11	2.00 (0.96)	1.72 (1.10)	0.270
OH-12	1.52 (0.78)	1.66 (1.01)	0.23
OH-13	1.76 (0.91)	1.41 (0.98)	0.80
OH-14	1.31 (0.60)	1.21 (0.49)	0.45
OHIP-14 (female)	30.17 (8.79)	22.23 (4.82)	0.014*
OHIP-14 (male)	27.66 (13.35)	27.33 (8.17)	0.031*
OHIP-14 (total)	29.00 (8.50)	24.48 (9.52)	0.005*

SD, standard deviation.

^a OH-1 to OH-14 represent each of the 14 items of the OHIP-14 questionnaire.

^b The level of significance was set at.

* $P < 0.05$.

Table 2. Pre-surgical to post-surgical changes in cephalometric indices.

Parameters	Mean (SD) values		P-value ^a
	Pre-surgical	Post-surgical	
SNA angle (°)	78.91 (4.99)	82.41 (5.70)	<0.001*
SNB angle (°)	81.4 (5.81)	79.65 (5.03)	0.002*
ANB angle (°)	-2.59 (3.67)	3.09 (1.46)	<0.001*
Nasolabial angle (°)	105.77 (11.22)	105.93 (9.89)	0.902
Mentolabial angle (°)	146.39 (17.97)	134.74 (19.23)	0.001*
Facial angle (°)	90.66 (5.91)	89.93 (7.22)	0.530
Convexity angle (°)	163.05 (32.54)	156.94 (31.53)	<0.001*
Upper lip length (mm)	20.30 (0.31)	22.41 (0.36)	0.001*
Lower lip length (mm)	50.21 (0.89)	48.40 (0.62)	<0.001*
Upper lip protrusion (mm)	1.65 (2.06)	3.22 (3.34)	0.002*
Lower lip protrusion (mm)	4.24 (4.08)	1.67 (6.65)	0.06
Wits appraisal (mm)	-8.47 (4.61)	-1.51 (3.11)	<0.001*
Jarabak index (%)	62.47 (4.71)	64.20 (4.64)	0.013*

ANB, A-point-nasion-B-point angle; SNA, sella-nasion-A-point angle; SNB, sella-nasion-B-point angle.

^a The level of significance was set at.

* $P < 0.05$.

Changes in cephalometric parameters from pre- to post-surgical phase

Descriptive and analytical data for the pre- and post-surgical cephalometric indices are shown in Table 2. There were significant increases in sella-nasion-A-point (SNA) angle, ANB angle, Wits appraisal, upper lip protrusion, upper lip length, and Jarabak index after the surgery ($P < 0.05$), while there were significant decreases in sella-nasion-B-point (SNB) angle, mentolabial angle, convexity angle, lower lip length, and lower lip protrusion ($P < 0.05$).

Correlation between cephalometric parameters and OHIP-14 questions

Table 3 shows the correlations between cephalometric changes and OHIP-14 items. Increased upper lip protrusion was found to be negatively correlated with difficulty in pronouncing words (OH-1), worsening of taste (OH-2), dissatisfaction with diet (OH-7), and total OHIP-14 score (OH sum).

Increased upper lip length correlated positively with experiencing difficulty in doing usual work (OH-12). Decreased lower lip protrusion correlated positively

with worsening of taste (OH-2), feeling self-conscious (OH-5), feeling a bit embarrassed (OH-10), feeling a bit irritable with other people (OH-11), experiencing difficulty in doing usual work (OH-12), finding life less satisfying (OH-13), totally unable to function (OH-14), and total OHIP-14 score (OH sum) (Table 3).

Discussion

In recent years, many studies have been designed to assess the facial changes after orthognathic surgeries^{6,15-17}. However, any changes in oral conditions can have a strong impact on the patient's psychological, social, and functional health, which is referred to as oral health-related quality of life². OHRQoL should be considered in the evaluation of treatment outcomes alongside objective findings, since obtaining only ideal objective norms may not be satisfactory from the patient's viewpoint^{10,11,18}.

The results of this study showed that orthognathic surgery may improve OHRQoL in both male and female patients, which is in agreement with the results of some previous studies^{3,19-21}. Regarding the sex of the participants, some studies have reported that there were improvements in self-esteem among female patients following surgery, whereas this effect was not observed in male patients^{22,23}. In the current study, female patients had higher total OHIP-14 scores before surgery than male patients, which means lower OHRQoL. Esperão et al. reported that women are also more affected by the negative effects of malocclusions on OHRQoL than men⁷. Furthermore, it has been reported that women pay more attention to the details of facial aesthetics than men and that their self-perceived surgical treatment needs are higher than those of men, which means that females seek cosmetic surgeries more than males^{24,25}. There is probably a relationship between the lower OHRQoL in female candidates for orthognathic surgery and the higher social sensitivity regarding their profiles than those of men. Moreover, the subjects included in this study were class III patients and it has been shown that a protrusive mandible is more accepted in males than in females²⁵.

In this study, the SNA angle, SNB angle, Wits appraisal, mentolabial angle, upper and lower lip length, upper and lower lip protrusion, Jarabak index, and convexity angle showed significant changes in the post-surgical phase. Rustemeyer et al. also reported significant changes in the ANB and SNB angle, facial

Table 3. Correlations between cephalometric changes and OHIP-14 items.

Parameter	OH-1	OH-2	OH-3	OH-4	OH-5	OH-6	OH-7	OH-8	OH-9	OH-10	OH-11	OH-12	OH-13	OH-14	OH sum
SNA	NS	NS	NS	NS	NS	NS	NS	NS	NS	NS	NS	NS	NS	NS	NS
SNB	NS	NS	NS	NS	NS	NS	NS	NS	NS	NS	NS	NS	NS	NS	NS
ANB	NS	NS	NS	NS	NS	NS	NS	NS	NS	NS	NS	NS	NS	NS	NS
Nasolabial angle	NS	NS	NS	NS	NS	NS	NS	NS	NS	NS	NS	NS	NS	NS	NS
Facial angle	NS	NS	NS	NS	NS	NS	NS	NS	NS	NS	NS	NS	NS	NS	NS
Convexity angle	NS	NS	NS	NS	NS	NS	NS	NS	NS	NS	NS	NS	NS	NS	NS
Mentolabial angle	NS	NS	NS	NS	NS	NS	NS	NS	NS	NS	NS	NS	NS	NS	NS
Upper lip length	NS	NS	NS	NS	NS	NS	NS	NS	NS	NS	NS	0.601 ^a	NS	NS	NS
												0.001 ^b			
Lower lip length	NS	NS	NS	NS	NS	NS	NS	NS	NS	NS	NS	NS	NS	NS	NS
Upper lip protrusion	-0.455 ^a	-0.4 ^a	NS	NS	NS	NS	-0.384 ^a	NS	NS	NS	NS	NS	NS	NS	-0.407 ^a
	0.013 ^b	0.013 ^b					0.04 ^b								0.029 ^b
Lower lip protrusion	NS	-0.509 ^a	NS	NS	-0.396 ^a	NS	NS	NS	NS	-0.516 ^a	-0.396 ^a	-0.436 ^a	-0.504 ^a	-0.525 ^a	-0.568 ^a
		0.005 ^b			0.034 ^b					0.004 ^b	0.034 ^b	0.018 ^b	0.005 ^b	0.003 ^b	0.001 ^b
Wits appraisal	NS	NS	NS	NS	NS	NS	NS	NS	NS	NS	NS	NS	NS	NS	NS
Jarabak index	NS	NS	NS	NS	NS	NS	NS	NS	NS	NS	NS	NS	NS	NS	NS

NS, statistically non-significant.

^a Pearson correlation.

^b *P*-value.

convexity, lower lip protrusion, and mentolabial angle following orthognathic surgery³. On the other hand, Rustemeyer and Martin reported no significant changes in the mentolabial angle in class III patients in another photogrammetry study²⁶. This discrepancy in results may be due to wide individual variations in the nasolabial and mentolabial angles, which has been reported in a photogrammetric analysis²⁷.

The data in the present study revealed that some of the cephalometric changes could be correlated with OHRQoL. Increased upper lip protrusion, for example, was found to be correlated with improvements in pronouncing words. Baherimoghaddam et al. also showed that upper lip prominence had a positive correlation with OHRQoL¹⁹. Proffit et al. claimed that skeletal class III malocclusion might cause some distortion in pronunciation of labiodental fricatives²⁸. Accordingly, any increase in positive overjet could have a positive impact on speech, which in turn could lead to improved quality of life in severe class III patients.

The correlation of lower lip prominence and increased self-consciousness was mentioned by Rustemeyer et al.³, and is in accordance with the findings of the present study. Maxillary advancement and mandibular setback usually cause considerable facial changes. Although most patients come to terms with these changes, Türker et al. claimed that about 30% of patients had trouble accepting their post-surgical face even 2 years after surgery²⁹. In contrast, Baherimoghaddam et al. reported a positive correlation between decreased lower lip protrusion and OHRQoL¹⁹. This difference in results may be due to the longer follow-up period in their

study than in the present study and the study performed by Rustemeyer et al.³.

In the studies mentioned above, the position and length of the upper lip were not addressed, while in the current study, the relationships between any changes in the upper lip position and length and OHRQoL were assessed. Increased upper lip length correlated positively with experiencing difficulty in doing usual work, while on the other hand, decreased lower lip protrusion correlated with worsened taste, increased self-consciousness, increased embarrassment, being more irritable with people, increased difficulty doing their usual job, less satisfaction with life, increased inability to function, and the total sum of the OHIP-14.

Some of these observations could be attributed to a delay in the patients' adaptation to their new jaw position. Since orthognathic surgery is a major facial surgery with many potential complications, there could be many confounding parameters that can affect the patient's post-surgical quality of life. For instance, there may be some temporary disturbance in taste, hearing, and masticatory function, as well as limitations in maximum mouth opening and lip sensitivity³⁰⁻³⁵. Besides, patients may suffer from the discomforts due to scarring in the vestibulum. Taste worsening may be due to neurosensory alterations of the inferior alveolar nerve following mandibular sagittal osteotomy, which is reported to remain in 15% to 75% of cases at about 1 year after the surgery^{30,31}. A study by Ellis et al. showed that the bite force of patients who needed surgical correction of mandibular prognathism was lower than the normal range, but that this showed a steady increase after

surgery, approaching normal values within 2 to 3 years³³. In other studies, neurosensory alterations of the inferior alveolar nerve associated with sagittal osteotomy of the mandibular ramus were not considered as disabling by the patients subjectively, and the sensitivity of the lower lip started to return to normal following recovery of inferior alveolar nerve neurosensory function even within 2 months^{34,35}.

With regard to the findings of this study, any alterations made to manage a skeletal deformity should not be considered as a definite factor in the improvement of the patient's OHRQoL. This issue should be considered in patient management, especially for those who believe that facial changes after the surgery will alleviate all of the complications in their social and interpersonal life. Recent research has addressed the difference between the patient's and the clinician's perceptions of the ideal profile and any need for orthognathic surgery treatment. However, these studies mostly emphasized the differences in aesthetic preferences. According to the current study, another reason for this difference could be attributed to the concept of OHRQoL, which is a comprehensive concept and can represent different aspects of a patient's health and function. Thus, orthodontists and surgeons should not just focus on the post-surgical occlusal relationship and consider the occlusion as a centre to orthognathic surgery.

According to the findings of this study, the position of the lips had a prominent role in the post-surgical OHRQoL of patients. Hence it is recommended that surgeons pay more attention to the prediction of the anteroposterior position and

length of the lips while performing model surgery, rather than just relying on parameters of an ideal occlusion and hard tissue cephalometric analysis. Choosing and applying precise computer-assisted three-dimensional soft tissue treatment planning and prediction software could be advantageous and should become a part of any orthognathic surgery process³⁶. It is also recommended that clinicians discuss various aspects of OHRQoL with the patients before planning the surgery in order to clarify the possible improvement and impairment in any domain of quality of life for the patients.

This study was limited to class III patients and did not consider those with any other skeletal problems. Accordingly, it is recommended that further studies be performed to evaluate the effects of orthognathic surgery for the correction of different types of dentofacial deformity on patient OHRQoL. Moreover, the authors propose conducting a condition-specific study for various domains of the OHIP-14 to more precisely determine the relationships between surgical alterations and OHRQoL.

In conclusion, orthognathic surgery improved the patients' OHRQoL when the total score was considered. Corrective surgery for class III patients that led to upper lip protrusion could enhance the pronunciation of words, improve taste, and increase satisfaction with diet. Decreased lower lip protrusion following orthognathic surgery correlated positively with feeling self-conscious, feeling a bit embarrassed, feeling a bit irritable with other people, and some other aspects of OHRQoL.

Funding

This study was a part of an MS thesis (number 6319) funded by Faculty of Dentistry, Tehran University of Medical Sciences.

Competing interests

The authors declare no competing interests.

Ethical approval

The project was reviewed by the Research Ethics Committee of Tehran University of Medical Sciences and was accepted according to the letter of ethical approval with reference number IR.TUMS.VCR.REC.1395.1592.

Patient consent

Not required.

References

- Raschke GF, Rieger UM, Peisker A, Djedovic G, Gomez-Dammeier M, Guentsch A, Schaefer O, Schultze-Mosgau S. Morphologic outcome of bimaxillary surgery—an anthropometric appraisal. *Med Oral Patol Oral Cir Bucal* 2015;**20**:e103–10.
- Silvola AS, Varimo M, Tolvanen M, Rusanen J, Lahti S, Pirttiniemi P. Dental esthetics and quality of life in adults with severe malocclusion before and after treatment. *Angle Orthod* 2014;**84**:594–9.
- Rustemeyer J, Martin A, Gregersen J. Changes in quality of life and their relation to cephalometric changes in orthognathic surgery patients. *Angle Orthod* 2012;**82**:235–41.
- Steinhäuser EW. Historical development of orthognathic surgery. *J Craniomaxillofac Surg* 1996;**24**:195–204.
- Alves e Silva AC, Carvalho RA, Santos Tde S, Rocha NS, Gomes AC, de Oliveira e Silva ED. Evaluation of life quality of patients submitted to orthognathic surgery. *Dental Press J Orthod* 2013;**18**:107–14.
- Choi JW, Lee JY, Oh TS, Kwon SM, Yang SJ, Koh KS. Frontal soft tissue analysis using a 3 dimensional camera following two-jaw rotational orthognathic surgery in skeletal class III patients. *J Craniomaxillofac Surg* 2014;**42**:220–6.
- Esperão PT, de Oliveira BH, de Oliveira Almeida MA, Kiyak HA, Miguel JA. Oral health-related quality of life in orthognathic surgery patients. *Am J Orthod Dentofacial Orthop* 2010;**137**:790–5.
- Hunt OT, Johnston CD, Hepper PG, Burden DJ. The psychosocial impact of orthognathic surgery: a systematic review. *Am J Orthod Dentofacial Orthop* 2001;**120**:490–7.
- Oland J, Jensen J, Elklit A, Melsen B. Motives for surgical-orthodontic treatment and effect of treatment on psychosocial well-being and satisfaction: a prospective study of 118 patients. *J Oral Maxillofac Surg* 2011;**69**:104–13.
- Allen PF. Assessment of oral health related quality of life. *Health Qual Life Outcomes* 2003;**1**(40). Review.
- Kavin T, Jagadesan AG, Venkataraman SS. Changes in quality of life and impact on patients' perception of esthetics after orthognathic surgery. *J Pharm Bioallied Sci* 2012;**4** (Suppl 2):S290–3.
- Slade GD, Spencer AJ. Development and evaluation of the Oral Health Impact Profile. *Community Dent Health* 1994;**11**:3–11.
- Slade GD. Derivation and validation of a short-form oral health impact profile. *Community Dent Oral Epidemiol* 1997;**25**:284–90.
- Ravaghi V, Farrahi-Avval N, Locker D, Underwood M. Validation of the Persian short version of the Oral Health Impact Profile (OHIP-14). *Oral Health Prev Dent* 2010;**8**:229–35.
- Hemmatpour S, Kadkhodaei Oliadarani F, Hasani A, Rakhshan V. Frontal-view nasolabial soft tissue alterations after bimaxillary orthognathic surgery in class III patients. *J Orofac Orthop* 2016;**77**:400–8.
- Misir AF, Manisali M, Egrioglu E, Naini FB. Retrospective analysis of nasal soft tissue profile changes with maxillary surgery. *J Oral Maxillofac Surg* 2011;**69**:190–4.
- Almeida RC, Cevidanes LH, Carvalho FA, Motta AT, Almeida MA, Styner M, Turvey T, Proffit WR, Philips C. Soft tissue response to mandibular advancement using 3D CBCT scanning. *Int J Oral Maxillofac Surg* 2011;**40**:353–9.
- Ahmed B, Giltthorpe MS, Bedi R. Agreement between normative and perceived orthodontic need amongst deprived multiethnic school children in London. *Clin Orthod Res* 2001;**4**:65–71.
- Baherimoghaddam T, Oshagh M, Naseri N, Nasrbadi NI, Torkan S. Changes in cephalometric variables after orthognathic surgery and their relationship to patients' quality of life and satisfaction. *J Oral Maxillofac Res* 2014;**5**:e6.
- Silva I, Cardemil C, Kashani H, Bazargani F, Tarnow P, Rasmusson L, Suska F. Quality of life in patients undergoing orthognathic surgery—a two-centered Swedish study. *J Craniomaxillofac Surg* 2016;**44**:973–8.
- Kurabe K, Kojima T, Kato Y, Saito I, Kobayashi T. Impact of orthognathic surgery on oral health-related quality of life in patients with jaw deformities. *Int J Oral Maxillofac Surg* 2016;**45**:1513–9.
- Nicodemo D, Pereira MD, Ferreira LM. Self-esteem and depression in patients presenting angle class III malocclusion submitted for orthognathic surgery. *Med Oral Patol Oral Cir Bucal* 2008;**13**:48–51.
- Siow KK, Ong ST, Lian CB, Ngeow WC. Satisfaction of orthognathic surgical patients in a Malaysian population. *J Oral Sci* 2002;**44**:165–71.
- Bailey L, Haltiwanger L, Blakey GH, Proffit WR. Who seeks surgical-orthodontic treatment: a current review. *Int J Adult Orthodon Orthognath Surg* 2000;**16**:280–92.
- Imani MM, Sanei E, Niaki EA, Shahrudi AS. Esthetic preferences of orthodontists, oral surgeons, and laypersons for Persian facial profiles. *Am J Orthod Dentofacial Orthop* 2018;**154**:412–20.
- Rustemeyer J, Martin A. Soft tissue response in orthognathic surgery patients treated by bimaxillary osteotomy: cephalometry compared with 2-D photogrammetry. *Oral Maxillofac Surg* 2013;**17**:33–41.
- Fernández-Riveiro P, Smyth-Chamosa E, Suárez-Quintanilla D, Suárez-Cunqueiro M. Angular photogrammetric analysis of the soft tissue facial profile. *Eur J Orthod* 2003;**25**:393–9.
- Proffit WR, Fields HW, Sarver DM. *Contemporary orthodontics*. Fifth edition. Netherlands: Elsevier; 2013.

29. Türker N, Varol A, Ogel K, Basa S. Perceptions of preoperative expectations and postoperative outcomes from orthognathic surgery: part I: Turkish female patients. *Int J Oral Maxillofac Surg* 2008;**37**:710–5.
30. D'Agostino A, Trevisiol L, Gugole F, Bondi V, Nocini PF. Complications of orthognathic surgery: the inferior alveolar nerve. *J Craniofac Surg* 2010;**21**:1189–95.
31. Gianni AB, D'Orto O, Biglioli F, Bozzetti A, Brusati R. Neurosensory alterations of the inferior alveolar and mental nerve after genioplasty alone or associated with sagittal osteotomy of the mandibular ramus. *J Craniomaxillofac Surg* 2002;**30**:295–303.
32. Yaghmaei M, Ghoujehgi A, Sadeghinejad A, Aberoumand D, Seifi M, Saffarshahroudi A. Auditory changes in patients undergoing orthognathic surgery. *Int J Oral Maxillofac Surg* 2009;**38**:1148–53.
33. Ellis E, Throckmorton GS, Sinn DP. Bite forces before and after surgical correction of mandibular prognathism. *J Oral Maxillofac Surg* 1996;**54**:176–81.
34. Kobayashi A, Yoshimasu H, Kobayashi J, Amagasa T. Neurosensory alteration in the lower lip and chin area after orthognathic surgery: bilateral sagittal split osteotomy versus inverted L ramus osteotomy. *J Oral Maxillofac Surg* 2006;**64**:778–84.
35. Geha HJ, Gleizal AM, Nimeskern NJ, Beziat JL. Sensitivity of the inferior lip and chin following mandibular bilateral sagittal split osteotomy using Piezosurgery. *Plast Reconstr Surg* 2006;**118**:1598–607.
36. Centenero SA, Hernández-Alfaro F. 3D planning in orthognathic surgery: CAD/CAM surgical splints and prediction of the soft and hard tissues results—our experience in 16 cases. *J Craniomaxillofac Surg* 2012;**40**:162–8.

Address:

Sedigheh Sheikhzadeh
 Dental Materials Research Centre
 Institute of Health
 Babol University of Medical Sciences
 Babol
 Iran
 Tel: +98 9120295490
 E-mail: s.sheikhzadeh@mubabol.ac.ir