

Case report

Paraneoplastic opsoclonus-myoclonus syndrome as a presentation of high grade serous ovarian cancer

Kimberly T. Stewart*, Joohyun Shaina Lee, Gavin Stuart

University of British Columbia, Division of Gynecologic Oncology, Canada

ARTICLE INFO

Keywords:

Opsoclonus-myoclonus syndrome
Paraneoplastic syndrome
High grade serous ovarian cancer
BRCA2
Recurrence

ABSTRACT

Opsoclonus-myoclonus syndrome (OMS) is a rare paraneoplastic disorder that is most often seen in association with pediatric neuroblastoma, breast cancer, small cell lung cancer, and prostate cancer. There are only three previously documented cases relating paraneoplastic OMS to ovarian cancer. We present a unique case of OMS related to a stage IIIC high grade serous ovarian carcinoma in a patient with germline BRCA2 mutation, with ten years of clinical follow up. This case report is presented to document the rare association of OMS with epithelial ovarian cancer. Additionally, in this case, OMS and epithelial cancer were successfully treated with medical therapy alone. This is the first report to our knowledge to document ten years of clinical follow up in this context, and to report that the association may not be evident at the time of ovarian cancer recurrence.

1. Background

Opsoclonus-myoclonus syndrome (OMS) is rare paraneoplastic syndrome typically related to pediatric neuroblastoma, breast cancer, small cell lung cancer, and prostate cancer. OMS is characterized by opsoclonus, truncal ataxia, encephalopathy, myoclonus, and pleocytosis, specifically, plasma B cells, in the spinal fluid cytology (Anderson et al., 1988). Similar to other paraneoplastic syndromes, it is thought to be immune mediated. Previous cases have shown associations with anti-ri, anti-yo, and anti-hu antibodies (Jongen et al., 1998). OMS has rarely been documented in relation to gynecologic neoplasms. Few case reports relate OMS to mature and immature ovarian teratomas (Fitzpatrick et al., 2008; Lou et al., 2010; Na et al., 2016), and only two prior case reports in the English literature and one in Spanish relate OMS to an epithelial ovarian carcinoma, only one of which was a case of serous cystadenocarcinoma (Rubio Nazabal et al., 2003). OMS occurs prior to the diagnosis of malignancy in the majority of cases, with occasional presentation post malignancy diagnosis (Anderson et al., 1988; Lou et al., 2010; Bataller et al., 2001; Rubio Nazabal et al., 2003). A relapsing and remitting course of paraneoplastic OMS has been previously documented in a population of patients primarily with small cell lung cancer (Anderson et al., 1988). In terms of symptom progression during malignancy recurrences, one patient with ovarian cancer and a patient with small cell lung cancer demonstrated initial occurrence of paraneoplastic OMS at the same time as the relapse of

their malignancies (Rubio Nazabal et al., 2003; Nadal et al., 2011). This finding is not consistent in all types of cancers. Moreover, there is paucity of reports on the long-term follow up of patients with the history of OMS and malignancies.

2. Case presentation

In November 2008, a 54-year-old woman with a history of hypertension and previous ocular transient ischemic attack presented to the hospital with progressive neurological deterioration including generalized shakiness, inability to ambulate and abnormal eye movements. On examination, she was agitated with vocalization, nystagmus with periodic saccadic intrusions and opsoclonus. Myotonic twitches were seen in face and arms, with symmetric reflexes, normal strength, and downward plantar responses. Her ECOG performance status was 4. Opsoclonus-myoclonus syndrome was diagnosed based on her exam findings. Brain MRI showed nonspecific punctate white matter signal changes consistent with chronic small-vessel ischemic changes, and no findings suspicious of metastatic disease or cerebellar degeneration.

Her other symptoms included profound fatigue, decreased appetite, 60 lbs of unintended weight loss over six months, reflux, and right sided abdominal pain. She had no history of cancer in her first-degree relatives. Abdominal-pelvic CT scan showed a complex multi-septated right adnexal cyst measuring 7.4x4cm from what was suspected to be the right ovary, as well as peritoneal thickening and extensive ascites

* Corresponding author at: University of British Columbia, Division of Gynecologic Oncology, 6th Floor Gynecology, 2775 Laurel Street, Vancouver, BC V5Z 1M9, Canada.

E-mail address: Kimberly.stewart@alumni.ubc.ca (K.T. Stewart).

<https://doi.org/10.1016/j.gore.2019.100511>

Received 6 August 2019; Received in revised form 9 October 2019; Accepted 13 October 2019

Available online 21 November 2019

2352-5789/ © 2019 The Author(s). Published by Elsevier Inc. This is an open access article under the CC BY-NC-ND license (<http://creativecommons.org/licenses/by-nc-nd/4.0/>).

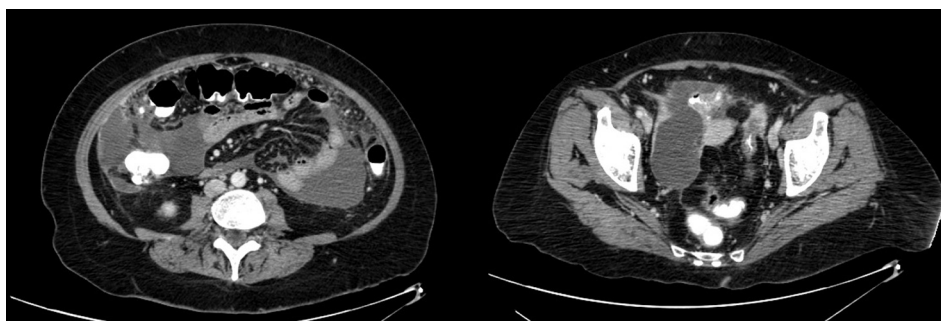

Fig. 1. CT Abdomen-Pelvis December 2008 demonstrating complex multi-septated right adnexal cyst (7.4x4cm) from what was suspected to be right ovary, as well as peritoneal thickening and extensive ascites throughout the pelvis.

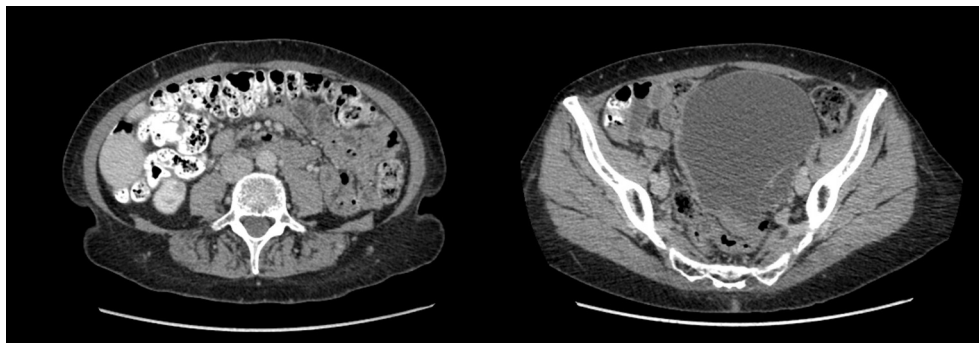

Fig. 2. CT Abdomen-Pelvis May 2018 demonstrating multi-loculated solid-cystic pelvic mass involving both adnexa measuring 12.1 × 11.6 × 11.3 cm, with a bulky right adnexal region measuring 5.8 × 4.8 cm. There was no ascites, peritoneal nodularity or lymphadenopathy.

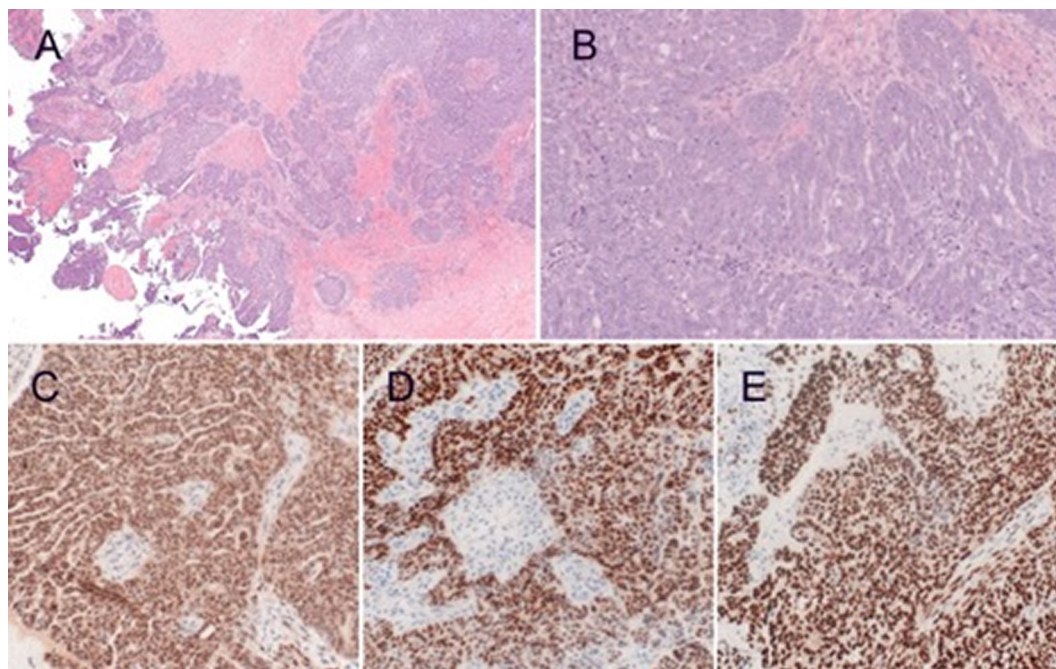

Fig. 3. Pathology from 2018 disease recurrence. Histology of high-grade serous carcinoma. Hematoxylin and eosin (H&E) stained histology images on showing papillary and solid growth (A), high-grade cytologic features, slit-like spaces and brisk mitotic activity (B). The tumour is positive for PAX8 (C), ER (D), and shows p53 overexpression (missense mutational pattern, E).

throughout the pelvis (Fig. 1). Subsequent pelvic ultrasound demonstrated a thick walled cystic structure in the right adnexal region 6.6 × 5.7 × 4.3 cm, as well as ascites. Ca125 was 675, Ca15-3 was 317 and Ca19-9 was 1149. ANA titre was > 1280 mmol/L (normal < 80), and beta- hydroxyl butyric was 4.29 mmol/L (normal < 0.40). Anti-ri antibody was positive; however anti-hu and anti-yo were negative.

Paracentesis cytology showed malignant non-small cell carcinoma cells, positive for CK7 but negative for CK20, calretinin, ER and TTF-1.

A detailed multi-disciplinary review was conducted including review of molecular pathology/cytological findings, imaging, and tumour markers, and a diagnosis was proposed of OMS secondary to an advanced stage epithelial ovarian carcinoma. Given her poor functional

status, neoadjuvant chemotherapy was recommended. Subsequently, she received primary chemotherapy with IV carboplatin and paclitaxel without primary surgical debulking. Pending her neurological status, interval debulking surgery was not scheduled. Her OMS was initially treated with prednisone 1 mg/kg and transitioned to oral dexamethasone 4 mg twice daily, thiamine supplementation, and clonazepam as needed. CT scan post 6 cycles of systemic chemotherapy showed no residual disease and the tumour markers normalized. She was discussed at multi-disciplinary rounds for consideration of delayed debulking. With no radiological or biochemically evidence of disease, in the setting of her somewhat improving OMS symptoms and recent diagnosis of bilateral pulmonary emboli, she was a high-risk surgical candidate and surgery was not recommended. Her OMS symptoms improved drastically and she was able to wean off the oral dexamethasone and clonazepam with only mild residual ataxia. Her neurological symptoms completely resolved within one year after initial diagnosis. By December 2009 she had no ongoing neurological symptoms, and no evidence of disease biochemically or radiographically. Further discussion at this point concluded that progression free survival would not be altered by a surgical procedure, and therefore was not recommended. She was placed on regular surveillance.

In May 2018, after a nine-year interval with no recurrence of neurological symptoms or disease, she developed increased urinary frequency, nocturia, and bladder pressure. The patient noted an increase in “shakiness”, similar to her initial presentation, however no eye or other neurological symptomatology. Her performance status was much higher with ECOG of 1. Investigations showed a CA125 of 27, which had increased modestly from her previous screening CA125 values (range 6–11). Abdominal-pelvic CT demonstrated a multi-loculated solid-cystic pelvic mass involving both adnexa, no ascites, peritoneal nodularity, or lymphadenopathy (Fig. 2). Given the localized disease recurrence, long disease-free interval and excellent performance status, surgical debulking was offered. She underwent a total abdominal hysterectomy, bilateral salpingo-oophorectomy, omentectomy, tumour debulking and anterior resection of sigmoid colon with primary re-anastomosis. Pathology revealed high grade serous carcinoma with direct extension to serosa of the sigmoid colon. There was lymphovascular space invasion. Immunohistochemistry was positive for WT1, ER, and PAX8, and aberrant staining for P53 (Fig. 3). She was subsequently found to be a BRCA 2 germline mutation carrier. She received 6 cycles of adjuvant systemic chemotherapy. No further neurological symptoms developed, and she did not require any use of corticosteroids for immune suppression. Given the patient's BRCA2 carrier status, ongoing management with PARP inhibitor therapy was discussed. There was uncertainty whether the 2018 disease was a new primary versus a platinum-sensitive recurrence. However, in our clinical setting, clinical access to PARP inhibitor therapy was not available at the time of diagnosis. This circumstance would be re-evaluated if the disease recurred. She is currently 6 months post completion of her treatment with no evidence of disease recurrence or neurological symptoms.

3. Discussion

This is the first case in the literature to document OMS secondary to a high grade serous ovarian carcinoma in a BRCA2 mutation carrier. Limited, but consistent data highlight that the best management of OMS is to treat the underlying malignancy combined with corticosteroids for immune suppression for the neurological symptoms (Anderson et al., 1988; Fitzpatrick et al., 2008; Bataller et al., 2001). However, this has not been the case in breast cancer and paraneoplastic OMS, where treatment of the primary disease with the addition of corticosteroids has yielded minimal improvement in neurological symptoms (Weizman and Leong, 2004). The previous reported cases of ovarian malignancy had been managed with combination of surgery, chemotherapy, and corticosteroids, with satisfactory improvement of OMS symptoms and ovarian cancer treatment (Jongen et al., 1998; Scholz et al., 1994). In

our case, given the patient's poor functional status at presentation, surgical debulking was omitted. Nonetheless, excellent treatment of both malignancy and OMS symptoms was achieved with systemic chemotherapy and corticosteroids only.

The pathophysiology of OMS is not definitively understood. It has been suggested that antibodies against cell surface or intracellular structures of the nervous system, such as anti-hu, anti-ri, and anti-yo may play a role in OMS (Lino et al., 2014). Specifically, a finding of anti-ri antibodies in a patient presenting with OMS is highly specific for an underlying neoplasm (Jongen et al., 1998; Luque et al., 1991). Cases of paraneoplastic OMS have been reported in patients who have negative antibody screens, however, our patient was anti-ri positive, in keeping with previous literature. Anti-ri antibodies were found to decrease as symptoms improved (Jongen et al., 1998).

Long term outcomes of ovarian cancer patients with paraneoplastic OMS have not been reported previously. In ten years of clinical follow up, our patient had no relapse of OMS during her disease-free interval. At the time of malignancy recurrence, she had some subjective symptoms of shakiness, however, no recurrence of OMS symptoms emerged. Given the lengthy disease-free interval, BRCA 2 carrier status, and absent OMS symptomatology in the 2018 malignancy diagnosis, we speculate that the recurrent tumour could, perhaps, have been a new primary diagnosis. The recurrent tumour may not have been associated with anti-ri antibodies and therefore did not cause recurrent OMS symptoms. Unfortunately, anti-ri titres were not evaluated during disease recurrence.

4. Conclusion

This case report is presented to document the rare association of OMS with epithelial ovarian cancer. Additionally, OMS and epithelial cancer in this case were successfully treated with medical therapy alone. This is the first report to our knowledge to document ten years of clinical follow up in this context, and to report that the association may not be evident at the time of ovarian cancer recurrence.

5. Declarations

Written informed consent was obtained from the patient for publication of this case report and accompanying images by Dr S Lee. Ethics approval was not required.

6. Disclosures

All authors have approved the final article.
No funding sources.

Declaration of Competing Interest

The authors declare no conflict of interest related to this case report.

Acknowledgements

Thank you Dr Natasha Simula for assistance in Spanish language document translation. Dr Lien Hoang for providing pathology slides.

Author contributions

Manuscript was prepared by Kimberly Stewart, Shaina Lee, and Gavin Stewart. Dr Lee obtained written consent from the patient.

References

- Anderson, N.E., Budde-Steffen, C., Rosenblum, M.K., Graus, F., Ford, D., Synek, B.J., et al., 1988. Opsoclonus, myoclonus, ataxia, and encephalopathy in adults with cancer: a distinct paraneoplastic syndrome. *Medicine (Baltimore)* 67 (2), 100–109.

- Bataller, L., Graus, F., Saiz, A., Vilchez, J.J., 2001. Spanish Opsoclonus-Myoclonus Study G. Clinical outcome in adult onset idiopathic or paraneoplastic opsoclonus-myoclonus. *Brain* 124 (Pt 2), 437–443.
- Fitzpatrick, A.S., Gray, O.M., McConville, J., McDonnell, G.V., 2008. Opsoclonus-myoclonus syndrome associated with benign ovarian teratoma. *Neurology* 70 (15), 1292–1293.
- Jongen, J.L., Moll, W.J., Sillevs Smitt, P.A., Vecht, C.J., Tijssen, C.C., 1998. Anti-Ri positive opsoclonus-myoclonus-ataxia in ovarian duct cancer. *J. Neurol.* 245 (10), 691–692.
- Lino, A.M.M., Spera, R.R., de Campos, F.P.F., Freitas, C.H.A., Garcia, M.R.T., Lopes, L.D.C., et al., 2014. Adult-onset opsoclonus-myoclonus-ataxia syndrome as a manifestation of brazilian lyme disease-like syndrome: a case report and review of literature. *Autops. Case Rep.* 4 (1), 29–37.
- Lou, E., Hensley, M.L., Lassman, A.B., Aghajanian, C., 2010. Paraneoplastic opsoclonus-myoclonus syndrome secondary to immature ovarian teratoma. *Gynecol. Oncol.* 117 (2), 382–384.
- Luque, F.A., Furneaux, H.M., Ferziger, R., Rosenblum, M.K., Wray, S.H., Schold Jr, S.C., et al., 1991. Anti-Ri: an antibody associated with paraneoplastic opsoclonus and breast cancer. *Ann. Neurol.* 29 (3), 241–251.
- Na, C.J., Jeong, Y.J., Lim, S.T., Sohn, M.H., Jeong, H.J., 2016. 18F-FDG PET/CT brain imaging on a patient with paraneoplastic opsoclonus-myoclonus syndrome arising out of a mature cystic teratoma. *Clin. Nucl. Med.* 41 (2), e104–e106.
- Nadal, E., Bruna, J., Ochoa de Olza, M., Antonio, M., Cardenal, F., 2011. Paraneoplastic opsoclonus-myoclonus syndrome as a new and single manifestation of relapsing disease in a patient with small cell lung cancer. *J. Thorac. Oncol.* 6 (5), 968–969.
- Rubio Nazabal, E., Marey Lopez, J., Avarez Perez, P., Lopez Facal, S., Alonso, Magdalena L., 2003. Opsoclonus-myoclonus syndrome in patient with ovarian cancer. *An. Med. Interna.* 20 (7), 370–372.
- Scholz, J., Vieregge, P., Ruff, C., 1994. Paraneoplastic opsoclonus-myoclonus syndrome in metastatic ovarian carcinoma. *J. Neurol. Neurosurg. Psych.* 57 (6), 763–764.
- Weizman, D.A., Leong, W.L., 2004. Anti-Ri antibody opsoclonus-myoclonus syndrome and breast cancer: a case report and a review of the literature. *J. Surg. Oncol.* 87 (3), 143–145.