



# FDG-PET for Assessment of Endometrial and Vulvar Cancer

Aoife Kilcoyne, MB BCh BAO, David Z. Chow, MD, and Susanna I. Lee, MD PhD

Fluorodeoxyglucose positron emission tomography computed tomography (FDG-PET/CT) provides a comprehensive whole body evaluation in patients with endometrial and vulvar cancer. Here, we discuss the role of FDG-PET/CT in defining the disease extent in patients presenting with these cancers. Detection of lymph node and distant metastases has implications for staging, treatment planning, and patient prognosis. Procedures for image acquisition and interpretation for optimum accuracy and essential elements that should be included in the PET-CT report are described. Common imaging pitfalls are presented and illustrated with examples.

Semin Nucl Med 49:471-483 © 2019 Elsevier Inc. All rights reserved.

## Introduction

FDG-PET/CT is unique among imaging modalities in providing a noninvasive whole body evaluation in patients with gynecologic malignancy. For treatment planning in patients at initial presentation and those with recurrent disease, FDG-PET/CT has a role to play. In this article we describe technical parameters for optimum image acquisition, criteria for image interpretation, and essential elements for treatment planning to be included in the exam report.

## Technique

### Timing of Imaging

The timing of the PET study is important in order to avoid false positive findings related to medical, radiation, and surgical therapies.<sup>1</sup> Imaging at 2 and 6-12 weeks postmedical and radiation therapy, respectively, is recommended.<sup>2</sup> Medical treatment with colony stimulating factors can lead to intense bone marrow uptake. Radiation treatment can cause inflammatory change at tumor sites and in local soft tissues. Postsurgical change can also affect PET imaging, with changes most evident 6-8 weeks postoperatively, which gradually decrease over the next several weeks to months.

Although the optimum time for imaging can vary with several individual patient factors, the treatment modalities employed should be taken into consideration when deciding on the timing of imaging.

### Patient Preparation

Patients are asked to avoid strenuous activity and exercise on the day prior to the examination in order to decrease skeletal muscle uptake.<sup>1,3</sup> Patients are also asked to fast for 4-6 hours prior to FDG administration to facilitate tracer uptake. Diabetics are asked to fast for at least 4 hours, and encouraged to eat and administer insulin before fasting.<sup>2</sup> If the patients' blood glucose level is greater than 250 mg/dL the examination is deferred.<sup>3</sup> Women of child-bearing age are screened for pregnancy.

Typically, PET imaging is performed 60-90 minutes following FDG administration. Patients are asked to void prior to imaging, to minimize tracer activity in the bladder.

### Scanning Protocol

At our institution, the standard FDG-PET/CT imaging protocol begins with a noncontrast, low dose whole-body CT for attenuation correction.<sup>1,3</sup> Following this, the FDG-PET study is performed, from the skull base, to the proximal thighs, with the patients arms raised. Subsequently, a diagnostic, quality CT with standard radiation dose and intravenous contrast is performed.

There is practice variability relating to the acquisition of a diagnostic quality CT, throughout the United States.<sup>4</sup> A diagnostic quality CT with standard radiation dose is

Department of Radiology, Massachusetts General Hospital, Harvard Medical School, Boston, MA.

Address reprint requests to Aoife Kilcoyne, MB, BCh, BAO, Department of Radiology, Massachusetts General Hospital, Harvard Medical School, Boston, MA 02114. E-mail: [akilcoyne1@mgh.harvard.edu](mailto:akilcoyne1@mgh.harvard.edu)

necessary for accurate tracer localization in the abdomen and pelvis. It enables anatomic differentiation of background physiologic tracer (eg, urine and bowel) from metastases (eg, lymphadenopathy and peritoneal carcinomatosis) and thereby improves accuracy of the test.<sup>5,6</sup> Diagnostic CT images also enable morphologic tumor measurements for standardized response assessment (eg, RECIST assessment).<sup>1</sup> In addition to diagnostic radiation doses, use of intravenous contrast aids in evaluation of solid parenchymal organs (eg, liver and kidney) and vessels but its use is less essential in gynecologic cancer patients.

Specific to FDG-PET/CT for the evaluation of gynecologic malignancy, there are a number of features of our imaging protocol designed to optimize whole body evaluation. First, we scan in the caudal-cranial direction to minimize the time between attenuation correction CT and PET scanning at the pelvic bed position. This is preferred for abdomino-pelvic evaluation as it minimizes potential attenuation correction artifact resulting from misregistration due to bowel peristalsis and bladder filling over time.<sup>1</sup> Second, our standard protocol extends from the skull base to upper thighs to include the supraclavicular and inguinal lymph node stations, both potential sites for metastatic disease.<sup>3</sup>

## Endometrial Cancer

Endometrial cancer is the most common gynecologic malignancy in the United States with 63,230 newly diagnosed cases and 11,350 deaths expected in 2018.<sup>7</sup> Approximately 90% of patients with endometrial cancer present with abnormal vaginal bleeding and an abnormally thickened endometrium on endovaginal ultrasound (Fig. 1).<sup>8</sup>

Clinically, endometrial cancer is divided into two subtypes, type 1 (low risk) and type 2 (high risk).<sup>9-12</sup> Type 1 neoplasms are of low grade, that is, grade 1 and 2, endometrioid and comprise the majority of endometrial cancer diagnosed.<sup>13</sup> These tumors are estrogen sensitive, usually preceded by endometrial hyperplasia, present at an early stage and have a favorable prognosis.<sup>14,15</sup> Type 2 neoplasms include grade 3 endometrioid endometrial carcinomas and the nonendometrioid histologies that include serous, clear cell, mixed cell, and undifferentiated carcinomas with carcinosarcomas.<sup>12</sup> These tumors are not estrogen sensitive, not associated with obesity and are associated with a poor prognosis.<sup>16</sup>

## Staging and Primary Treatment Planning

The disease is staged with surgery and pathology according to the FIGO system.<sup>17</sup> Surgical FIGO staging calls for a total



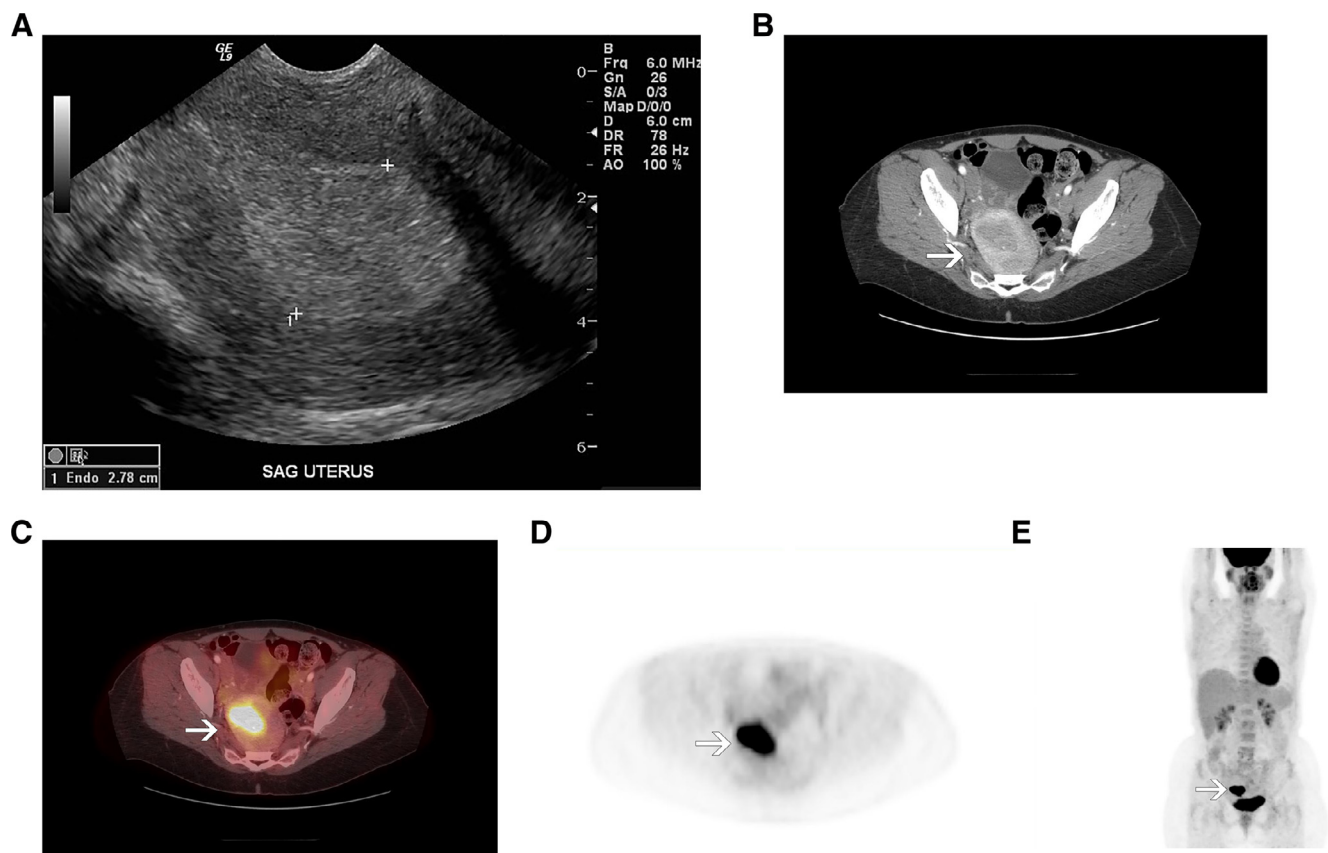

**Figure 1** Incidental detection of uterine endometrial cancer. A 53-year old peri-menopausal female who underwent a PET-CT for an incidentally detected pulmonary nodule. PET-CT demonstrated enhancing mass within the uterine cavity with associated increased FDG uptake suspicious for malignancy. Endometrial adenocarcinoma, endometrioid type, was diagnosed on biopsy. Sagittal endovaginal ultrasound image (A) demonstrates endometrial thickening (calipers). Axial contrast-enhanced CT (B), fused PET/CT (C), PET (D) images of the pelvis, and (E) whole body MIP PET images demonstrate mass FDG-avid mass (arrows).

abdominal hysterectomy, bilateral salpingo-oophorectomy, peritoneal washings, and retroperitoneal lymph node dissection.<sup>17</sup> However, to minimize the morbidity of surgical staging, lymph node dissection is performed selectively depending on the features of the primary tumor.

Lymph nodes are a common site of metastasis in endometrial cancer. First echelon nodal groups that drain the uterus are the abdominopelvic retroperitoneal regions.<sup>3</sup> The pelvic retroperitoneum (external, internal, common iliac, and obturator) nodes drain the adnexa, uterus, cervix, and upper 2/3 of the vagina. Paracaval and paraaortic nodes are first echelon drainage sites for drainage of the adnexa and uterine fundus.

The approach to lymph node evaluation in patients with endometrial cancer is a topic that has been debated and has evolved over time. Previously, a complete staging lymphadenectomy, including dissection and assessment of pelvic and paraaortic lymph nodes was recommended for all patients.<sup>18</sup> This approach was associated with long operating times, and peri- and postoperative morbidity, including lymphedema. Now, a more selective approach is recommended by the European Society for Medical Oncology, European Society of Gynecologic Oncology, and European Society of Radiotherapy and Oncology;<sup>19</sup> the Society of Gynecologic Oncologists;<sup>20</sup> and the National Comprehensive Cancer Network.<sup>8</sup>

Aside from high histologic grade, the features of endometrial cancer that predict lymph node involvement include tumor size larger than 2 cm, myometrial invasion greater than 50% thickness and cervical stromal invasion.<sup>21,22</sup> In practices where frozen section analysis and gynecologic oncologic surgical expertise is routinely available, surgeons can usually forego preoperative imaging and decide on whether to perform lymphadenectomy intraoperatively based on the hysterectomy specimen.<sup>21</sup> However, most practices rely on preoperative MRI to evaluate the primary tumor, specifically the above-mentioned features, to assess the need for lymphadenectomy.

## Image Analysis

Imaging is specific but of limited sensitivity in detecting lymphadenopathy. Sensitivity and specificity for the detection of lymph node metastases in endometrial cancer has been reported at 53% and 99%, respectively.<sup>23,24</sup> A more recent meta-analysis demonstrated an overall pooled sensitivity and specificity of 72% and 94%.<sup>25</sup> PET-CT is more sensitive than CT or MRI for the detection of lymphadenopathy<sup>26-29</sup> (Table 1) as it allows for the detection of tumor involvement in lymph nodes less than 1 cm in short axis (Fig. 2).

Studies have attempted to correlate metabolic activity of the tumor, measured by standardized uptake value (SUV), with its biologic behavior. One study of 44 patients demonstrated an association between SUV max of the primary tumor and FIGO grade.<sup>30</sup> Another study, of 42 patients with stage III or IV endometrial cancer, found that an SUV of 9.5 or less in the involved lymph nodes correlated with better overall survival.<sup>31</sup>

Resolution is a limiting factor for PET-CT sensitivity. The sensitivity for the detection of metastatic lymph nodes was 17% for nodes less than 4 mm, 67% for nodes 5-9 mm, and

**Table 1 Comparison of Sensitivities of Fusion FDG-PET/CT vs CT in Detecting Retroperitoneal Lymph Nodes in Patients With High-Risk Endometrial Cancer**

| <b>Sensitivity for Lymphadenopathy Detection</b>                    |                            |                            |                |
|---------------------------------------------------------------------|----------------------------|----------------------------|----------------|
| <b>ACRIN6671/GOG0233: 256 Endometrial Cancer Patients, 13 Sites</b> |                            |                            |                |
| <b>Sensitivity</b>                                                  | <b>PET/CT</b>              | <b>CT</b>                  | <b>p value</b> |
| <b>Abdomen</b>                                                      | <b>0.65 (CI:0.57,0.72)</b> | <b>0.42 (CI:0.36,0.48)</b> | <b>0.01</b>    |
| <b>Pelvis</b>                                                       | <b>0.65 (CI:0.57,0.72)</b> | <b>0.48 (CI:0.41,0.56)</b> | <b>0.004</b>   |

Adapted from Atri et al.<sup>29</sup>

93% for nodes greater than 10 mm.<sup>23</sup> Consequently, although preoperative PET-CT assists in surgical planning and for targeted nodal resection for histologic confirmation, staging lymphadenectomy is still performed in patients with primary tumors demonstrating high-risk features without imaging evidence of extrauterine disease. This enables pathologic detection of micrometastases to the lymph nodes that might have been missed with imaging alone.

A proportion of patients with high-grade tumor histology have distant metastases that is, disease outside the uterus and abdominopelvic nodes, such as in the peritoneal cavity, lungs, or bones.<sup>32</sup> A recent analysis of a prospective multicenter study demonstrated that 11.8% of patients with high-risk endometrial cancer harbored distant metastases detected with PET-CT<sup>33</sup> (Table 2). The presence of metastatic disease confirmed with biopsy would triage a patient to systemic therapy and away from the morbidity of a large scale staging operation and to systemic therapy<sup>34</sup> (Fig. 3).

## Exam Reporting

The FDG-PET/CT report in endometrial cancer patients (Table 3) should describe whether the primary tumor is FDG-avid. In patients with low-grade non-FDG-avid tumors, detection of extrauterine disease would rely solely on the CT without the benefits of PET. If the tumor can be accurately measured, its size should also be reported. The presence or absence of retroperitoneal lymph node metastases and their locations in the pelvic stations (internal, external, and common iliac and obturator) and abdominal stations (paraaortic) should be described. Local and distant metastases that commonly include the peritoneum, lungs, bones, and nonretroperitoneal lymph nodes should also be reported.

## Imaging in Recurrence

In following patients after primary therapy, imaging is performed only when there is clinical suspicion for disease recurrence.<sup>35</sup> PET-CT may be more sensitive than conventional imaging (eg, CT or MRI) for the detection of recurrent endometrial cancer.<sup>36</sup> Consequently, it is particularly useful in defining disease extent when loco-regional therapy is planned. Recurrence is typically seen in the vaginal vault and in pelvic and paraaortic lymph nodes<sup>35</sup> (Fig. 4). Other sites for recurrent disease include liver, lung, bone, and peritoneal



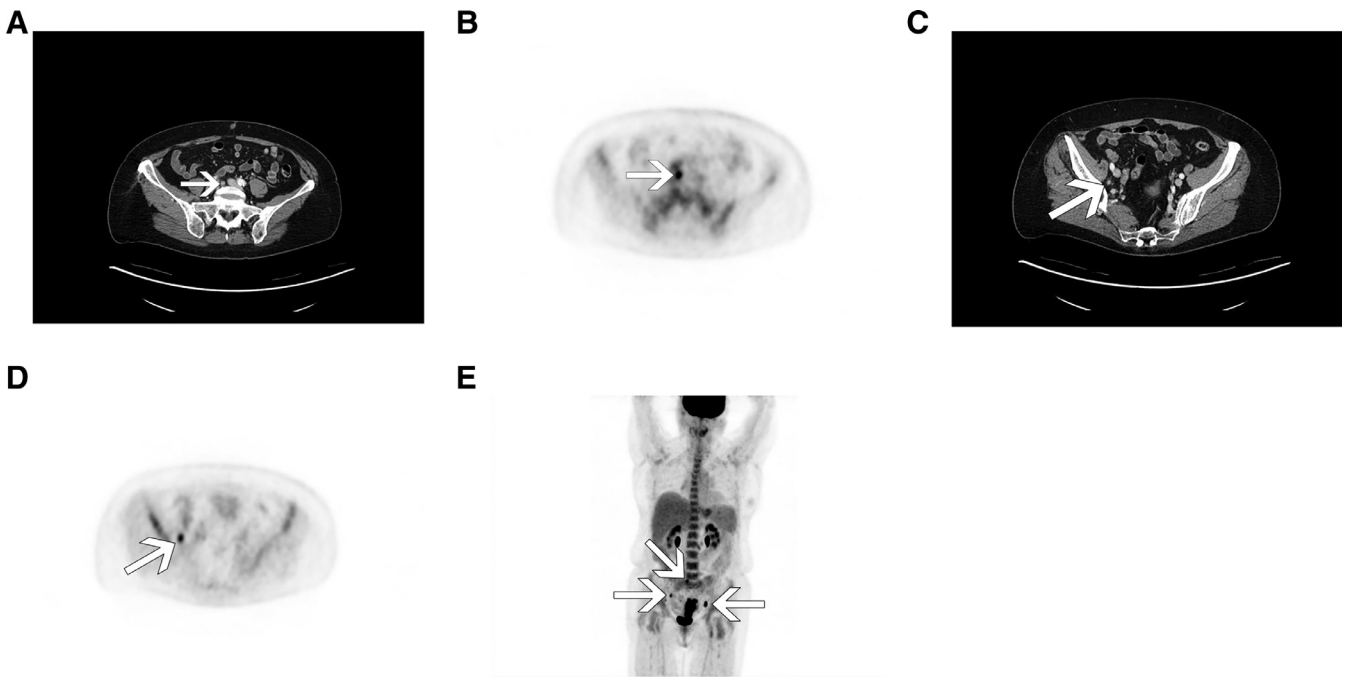

**Figure 2** PET-CT in the detection of small lymph node metastases in endometrial cancer surgical planning. A 79-year-old postmenopausal female, with histologic diagnosis of high-grade endometrial adenocarcinoma with clear cell features. Axial contrast-enhanced CT (A and C) and axial PET images (B and D) and coronal PET (E) images demonstrate nonenlarged, FDG avid right common iliac (A and B) and right obturator (C, D, and E) lymph nodes (arrows). A hysterectomy, bilateral salpingo-oophorectomy, right pelvic lymphadenectomy and right para-aortic lymph node excision were performed. Metastatic high-grade serous adenocarcinoma was present in 5 of 13 right pelvic lymph nodes including a single right common iliac lymph node.

cavity. 64% of recurrences occur within 2 years and 87% within 3 years.<sup>35</sup>

Vulvar Cancer

Vulvar cancer is a relatively rare gynecologic malignancy, estimated at 6190 new cases and 1200 deaths in 2018.<sup>7</sup> Most patients are diagnosed at an early stage when the disease is confined to the perineum without metastases.<sup>37</sup> Histologically, 90% of vulvar cancers are squamous cell.<sup>38</sup> The remaining

10% include melanomas, basal cell carcinomas, sarcomas, and adenocarcinomas.<sup>39,40</sup>

Staging and Primary Treatment Planning

Vulvar cancer is staged with surgery and pathology according to the FIGO system.<sup>41</sup> Guidelines recommend complete surgical resection of the primary vulvar tumor, with at least 1 cm margins. This may not always be achievable if resection of vital structures (eg, urinary or anal sphincter) is required. In such cases, radiation therapy alone or in combination with surgery is used to treat the primary tumor. In patients with tumors >2 cm, either a unilateral or bilateral inguinofemoral lymphadenectomy, or a sentinel lymph node biopsy is performed for staging.<sup>41-43</sup>

The typical pattern of spread in vulvar carcinoma is via lymph nodes<sup>44</sup> (Fig. 5). Lymphatic drainage from the vulva is primarily to the inguinofemoral region and secondarily to the external and internal iliac lymph node stations.<sup>41</sup> Ipsilateral lymph node involvement is typical. However, the risk of contralateral lymph node metastases increases as the lesion approaches midline.<sup>45</sup> Stage IVb disease is defined as any distant metastasis which includes the second echelon external iliac lymph nodes in the pelvis<sup>41</sup> (Fig. 6). Lymph node status is the most important determinant of survival.<sup>46</sup> Patient age >55 years, tumor thickness, lymphovascular invasion, age above 55 years, and poor histologic differentiation are risk factors for nodal involvement.<sup>47</sup>

**Table 2** Rates and Location of Distant Metastases Detected With FDG-PET/CT in Women With High-Risk Endometrial Cancer

| Detection of Distant Metastases in High-Risk Endometrial Cancer |                  |
|-----------------------------------------------------------------|------------------|
| Total patients                                                  | 203              |
| Pts with distant mets                                           | 24               |
| % pts with distant mets                                         | 11.8 (7.7-17.1)  |
| Locations:                                                      | Peritoneum (14)  |
|                                                                 | Supraclav LN (2) |
|                                                                 | Lung (2)         |
|                                                                 | Inguinal LN (2)  |
|                                                                 | Thoracic LN (2)  |
|                                                                 | Liver (2)        |
|                                                                 | Bone (2)         |
|                                                                 | Pleura (1)       |

Adapted from Gee MS, Atri M, Bandos AI et al *Radiology* 2017.





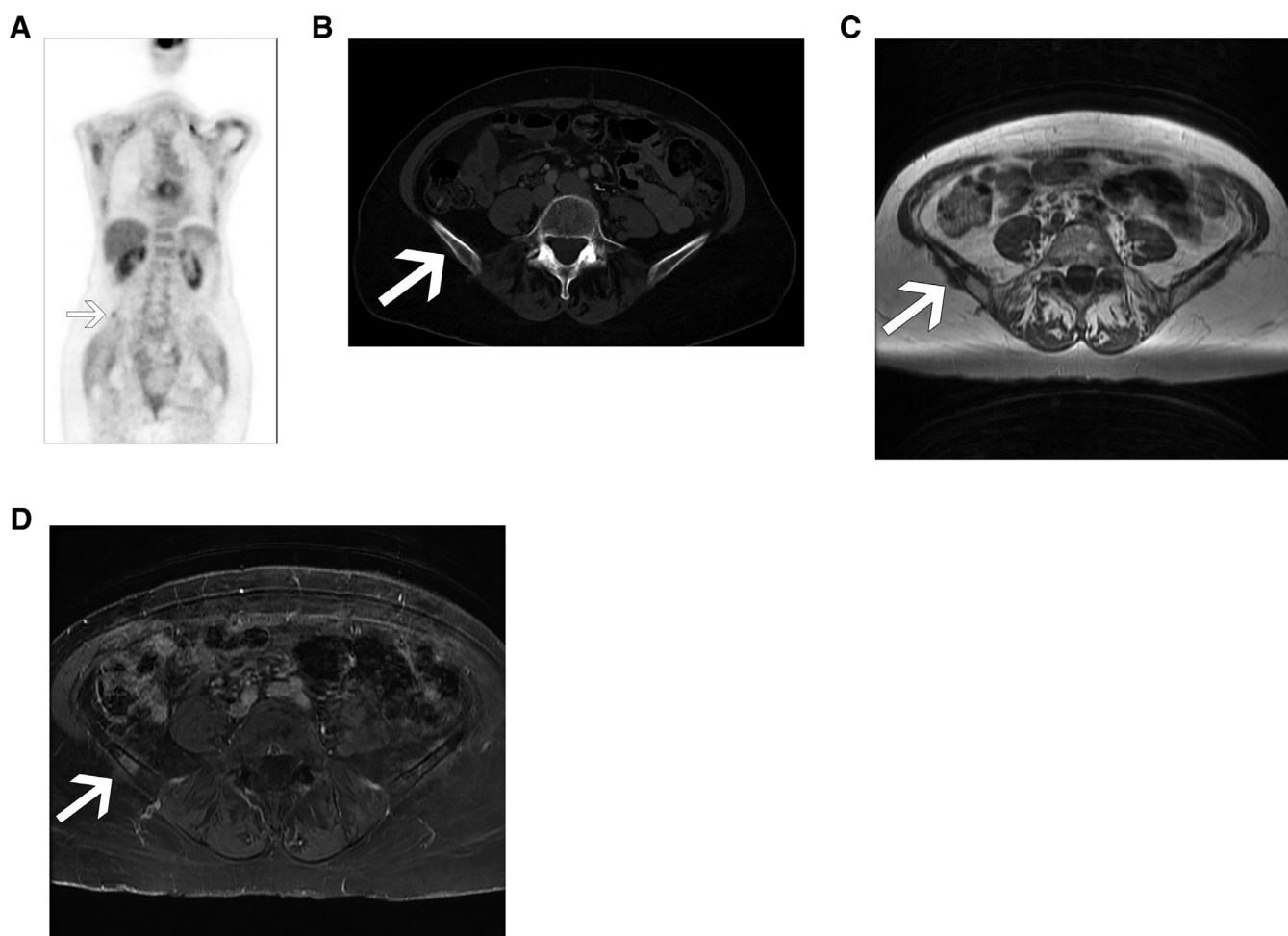

**Figure 3** FDG-PET for the identification of unsuspected distant metastatic disease in endometrial cancer at presentation. A 70-year-old postmenopausal female with a diagnosis of small cell carcinoma of the endometrium. Coronal PET image (A) identifies a focus of FDG uptake in the right iliac bone (arrow) which is associated with focal sclerosis (arrow) on the concurrent CT (B). Pelvic MR axial T1-weighted image without fat saturation (C) and postgadolinium image (D) demonstrate an enhancing marrow-based lesion (arrows) at the same site which was histologically confirmed on biopsy as metastatic adenocarcinoma consistent with an endometrial primary.

## Image Analysis

FDG-PET/CT is used to evaluate for lymph node metastases to the inguinofemoral region (stage III) or to the pelvis (stage IVb). Lymph nodes are considered positive for metastases if they are more tracer avid than normal lymph nodes elsewhere in the body. Small cohort prospective studies demonstrate that, for lymphadenopathy detection, PET-CT is moderately sensitive and specific. Reported sensitivities range between 50% and 92% and specificities of 67% and 100%.<sup>48-52</sup>

A retrospective study of 21 patients demonstrated that lymph nodes with an  $SUV_{max}$  over 4.5 were likely to be malignant and those with an  $SUV_{max}$  over 9 certain to be so.<sup>53</sup>

## Exam Reporting

The FDG-PET/CT report should include the site of the primary tumor. The presence or absence of lymph node metastases, which lymph node groups are involved and the

highest level of lymph node involvement. Local and distant metastases should also be reported (Table 4).

High recurrence rates of between 30% and 50% at two years have been reported in squamous cell carcinoma of the vulva<sup>54,55</sup> (Fig. 7). Most recurrences are local. In one multicenter study, over 50% of the recurrences were vulvar, with almost 20% inguinal and 14% multisite.<sup>56</sup> Recurrences in the groin are associated with a poor prognosis.

## Pitfalls

### False Positives

#### Infection and Inflammation

Infection and inflammation are common causes of false positives. This is a common finding in the evaluation of inguinal lymph nodes. Lymph nodes draining an infected tumor could mimic metastatic lymphadenopathy<sup>57,58</sup> (Fig. 8).

**Table 3** Reporting Elements for Endometrial Cancer Treatment Planning**Reporting Elements for Endometrial Cancer Treatment Planning**

- Primary tumor
  - Size
    - Reliably assessed on contrast-enhanced CT, not as well on the PET or noncontrast CT.
  - FDG avid: Y/N
    - If primary tumor is not FDG avid, only the CT images will be useful in evaluating for metastases
- Retroperitoneal lymph node metastases
  - Present/absent
    - Nodes considered positive for metastases if increased FDG uptake relative to normal nodes elsewhere in body
  - Anatomic location
    - Pelvis: external or internal iliac, obturator, common iliac
    - Abdomen: – right and left para-aortic
- Distant metastases
  - Present/absent
  - Anatomic location
    - Common sites include peritoneal nodules, bone, lung, and lymph nodes outside the abdominopelvic retroperitoneum (eg, intraperitoneal, inguinal, and supraclavicular)

Chronic diagnoses, such as sarcoid or HIV infection, should also be accounted for as these can lead to FDG-avid lymph nodes that mimic tumor metastases.<sup>59,60</sup> Thus, lymphadenopathy read as positive on imaging should be confirmed histologically. Following primary therapy, the timing and nature of the patient's treatment history is important to avoid false positive image interpretation. Gynecologic cancer treatment can include surgery, radiation and/or chemotherapy

which could lead to cystitis, enteritis, and pneumonitis which can also cause false positive findings. Knowledge of the timing and nature of the patients' treatment history is important for image interpretation.

### Benign Neoplasms

Benign neoplasms in the pelvis, including endometrial polyps, fibroids, and adenomyosis can display FDG uptake<sup>61</sup> (Fig. 9). The degree of tracer uptake in uterine fibroids is highly variable.<sup>3</sup> Knowledge of the patient's menstrual status is important in image interpretation, as increased FDG uptake in uterine fibroids can occur in the menstrual and ovulatory phases.<sup>58</sup> Uptake can mimic uterine sarcoma,<sup>62</sup> as well as cervical and endometrial carcinoma.<sup>61,63</sup> In general, uptake in benign lesions is less than that of malignant lesions, although there is considerable overlap. Given that leiomyomas are more common than leiomyosarcoma, increased FDG uptake alone, in the setting of otherwise reassuring morphologic features, should not raise suspicion for a malignant entity.

### Tracer Mislocalization

Defining tumor extent in the abdomen and pelvis can be challenging for the reader as normal physiologic uptake and excretion is present and its location variable with each case. Location of the bowel, bladder, and other pelvic organs alters during the duration of scanning. Physiologic excretion of FDG in the ureters can mimic retroperitoneal lymphadenopathy. Tracer in bowel loops can be mistaken for peritoneal tumor. Specific to vulvar cancers, urinary contamination of the perineal region can be problematic, particularly in the absence of a diagnostic quality CT. Thus, precise anatomic localization of the tracer using a diagnostic quality CT is essential to avoid false positive diagnoses. Minimizing the scanning delay between the PET and attenuation correction CT image acquisitions, also aids in more precise registration of the image sets. At imaging interpretation, multiplanar



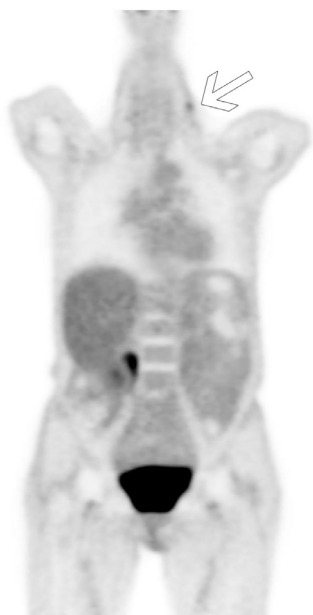

**Figure 4** FDG-PET for the identification of unsuspected multifocal metastatic disease in recurrent endometrial cancer. A 69-year-old postmenopausal female, history of poorly differentiated endometrial cancer with a known recurrence in a left paraaortic lymph node. Coronal PET image from a PET/CT obtained before chemotherapy demonstrates a focus of uptake in the lower left neck (arrow) confirmed on biopsy to be poorly differentiated carcinoma, with cytologic features compatible with the endometrial cancer recurrence.



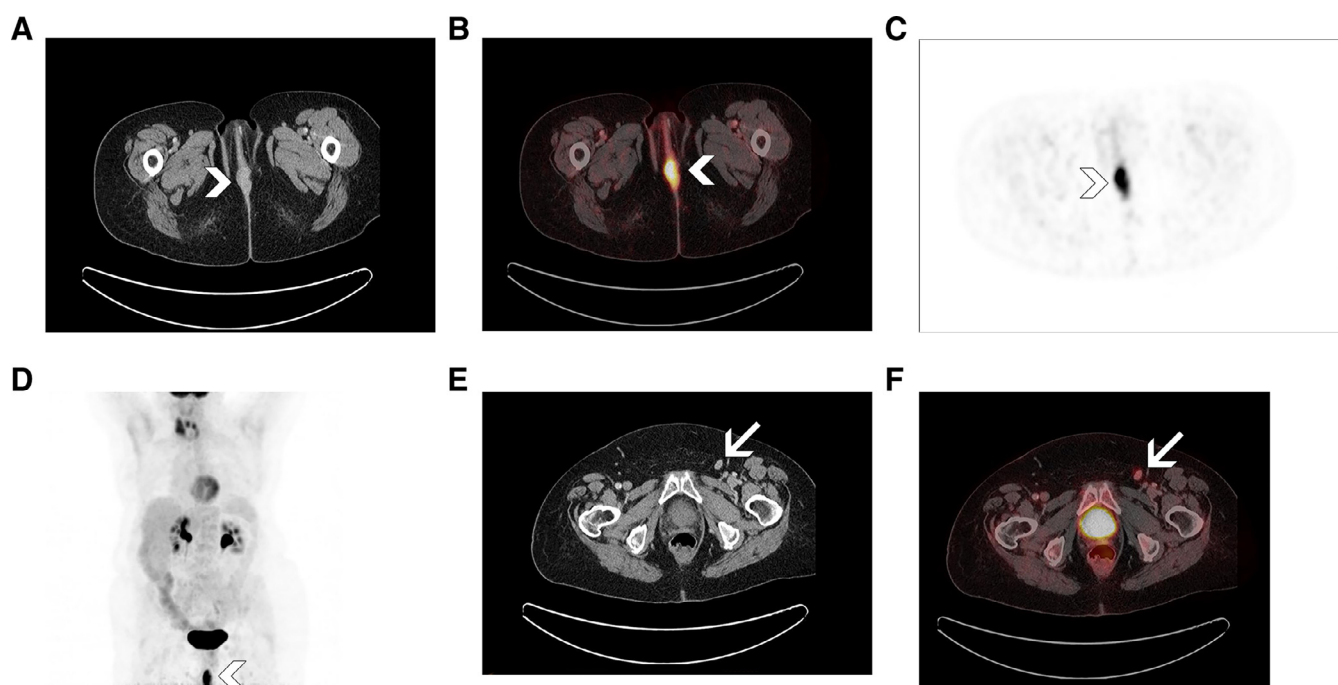

**Figure 5** PET/CT for the detection of small lymph nodes in primary treatment planning for vulvar cancer. A 85-year-old female with squamous cell carcinoma of the vulva. Axial contrast-enhanced CT (A), fused PET/CT (B) and PET (C) images through the pelvic floor and a coronal whole-body MIP (D) image demonstrate a FDG-avid vulvar mass corresponding to the primary tumor (arrowheads). Axial contrast-enhanced CT (E) and fused PET/CT (F) images through the lower pelvis demonstrate a FDG-avid left inguinal lymph node (arrow), which is not enlarged by size criteria, but histologically confirmed to be metastasis.

reformations and analysis of the fusion images also aids in minimizing these errors.<sup>1,3</sup>

## False Negatives

### Non-FDG Avid Cancers

Most endometrial cancers are abnormally hypermetabolic on PET-CT. However, low-grade cancers (eg, grade 1 endometrioid) can demonstrate little-to-no FDG avidity.<sup>30</sup> Thus, reporting of PET-CT exams on patients with endometrial cancer should include a comment on whether the primary tumor is FDG avid.

### Small Lesions Below Limit of Spatial Resolution

Small lymph nodes and peritoneal metastases may not be reliably detected by PET-CT and is better evaluated with a diagnostic quality CT (Figs. 10 and 11). The upper limit of in-plane spatial resolution for PET as recommended by the Society of Nuclear Medicine and adopted by the American College of Radiology is 6.5 mm.<sup>1,64,65</sup> This essentially means that small structures with a diameter of between 7 and 10 mm may not be reliably sampled.<sup>66</sup>

### Cancer Obscured by Background Tracer

Excreted tracer in the bladder can obscure pelvic tumor implants.<sup>1</sup> Proposed methods to account for this issue include delayed pelvic imaging following tracer excretion<sup>67</sup> or bladder

catheterization<sup>58,68,69</sup> with or without irrigation, although these are not widely employed. In our practice, scanning in a caudo-cranial direction, requesting that patients void prior to image acquisition and acquiring diagnostic quality CTs helps to mitigate against the effects of bladder excretion.

## Conclusion

FDG-PET/CT has assumed an important role in the pretreatment evaluation of patients with uterine endometrial and vulvar cancers. Aside from treatment planning, the exam is used to aid in staging and to determine prognosis. Essential reporting elements require a standardized description of the disease extent. This includes description of regional lymphadenopathy and metastases to distant organs. Familiarity with the common patterns of tumor spread and careful adherence to technical standards for image acquisition and interpretation is necessary to avoid false positive and false negative diagnoses.

## Acknowledgments

Aoife Kilcoyne would like to acknowledge the contribution of the MacErlaine Research Scholarship from the Academic Radiology Research Trust, St. Vincents Radiology Group, Dublin, Ireland and the Higher Degree Bursary, from the Faculty of Radiologists, RCSI, Ireland. The authors would like to thank Jacqueline Silva for her assistance in image preparation.

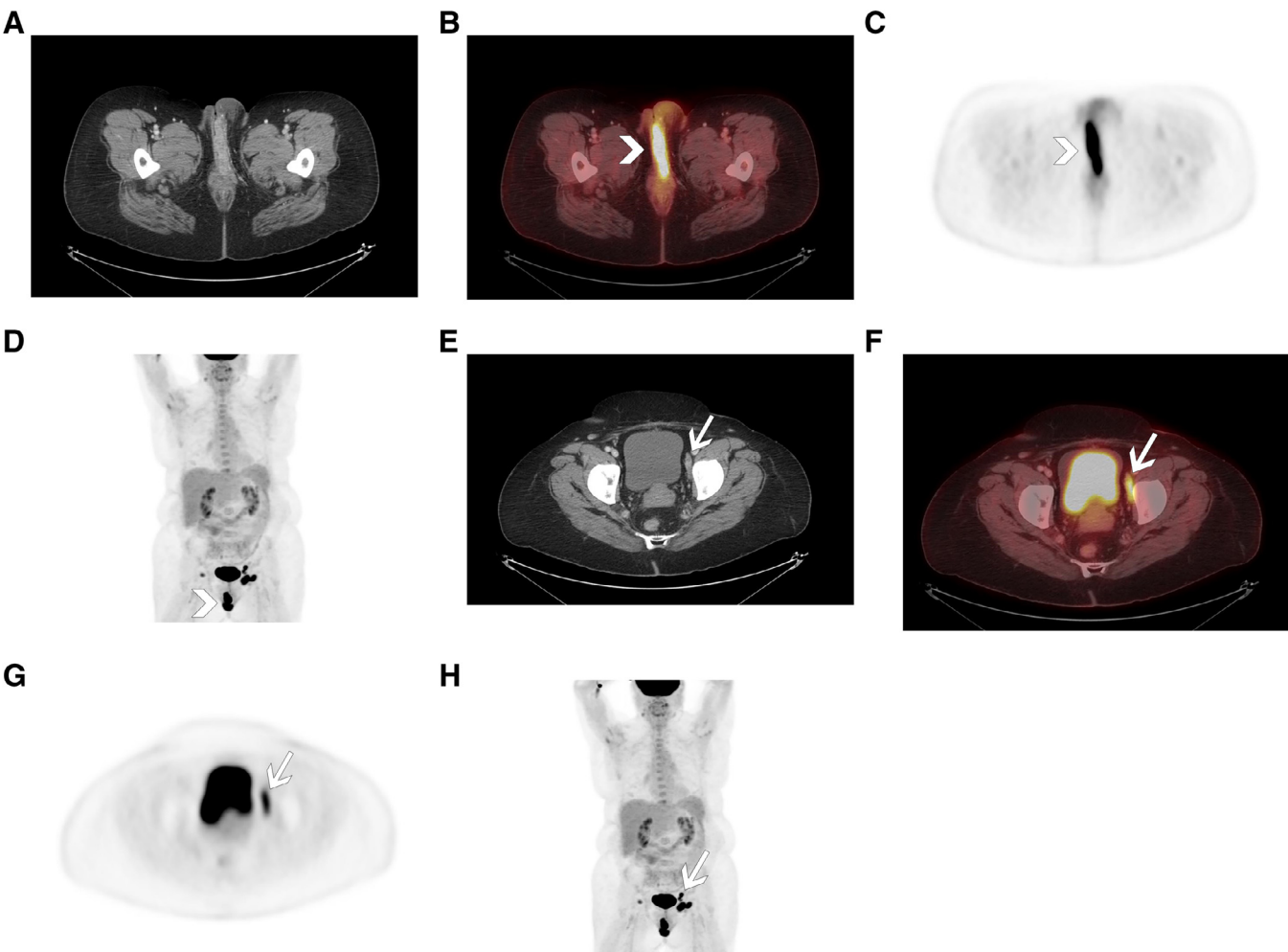

**Figure 6** PET/CT for vulvar cancer staging. A 65-year-old female with squamous cell carcinoma of the vulva. Axial contrast-enhanced (A and E), fused PET/CT (B and F), and PET (C and G) images and coronal MIP PET images (D and H) images demonstrate an enhancing FDG-avid left vulvar mass (arrowheads) corresponding to the primary tumor and an FDG-avid left external iliac lymph node (arrows) that indicates stage IVb disease.

**Table 4** Reporting Elements for Vulvar Cancer Treatment Planning

| Reporting Elements for Vulvar Cancer Treatment Planning |                                                                                                                   |
|---------------------------------------------------------|-------------------------------------------------------------------------------------------------------------------|
| • Primary tumor                                         |                                                                                                                   |
| – Size                                                  | • Usually reliably assessed on the CT images.                                                                     |
| – Laterality: right/left                                | • Not reliably assessed with imaging if the mass is near midline                                                  |
| • Inguinofemoral lymph node metastases                  |                                                                                                                   |
| – Present/absent                                        | • Nodes considered positive for metastases if increased FDG uptake relative to normal nodes elsewhere in the body |
| – Laterality: right/left                                |                                                                                                                   |
| • Distant metastases – includes pelvic lymph nodes      |                                                                                                                   |
| – Present/absent                                        |                                                                                                                   |
| – Anatomic location                                     |                                                                                                                   |

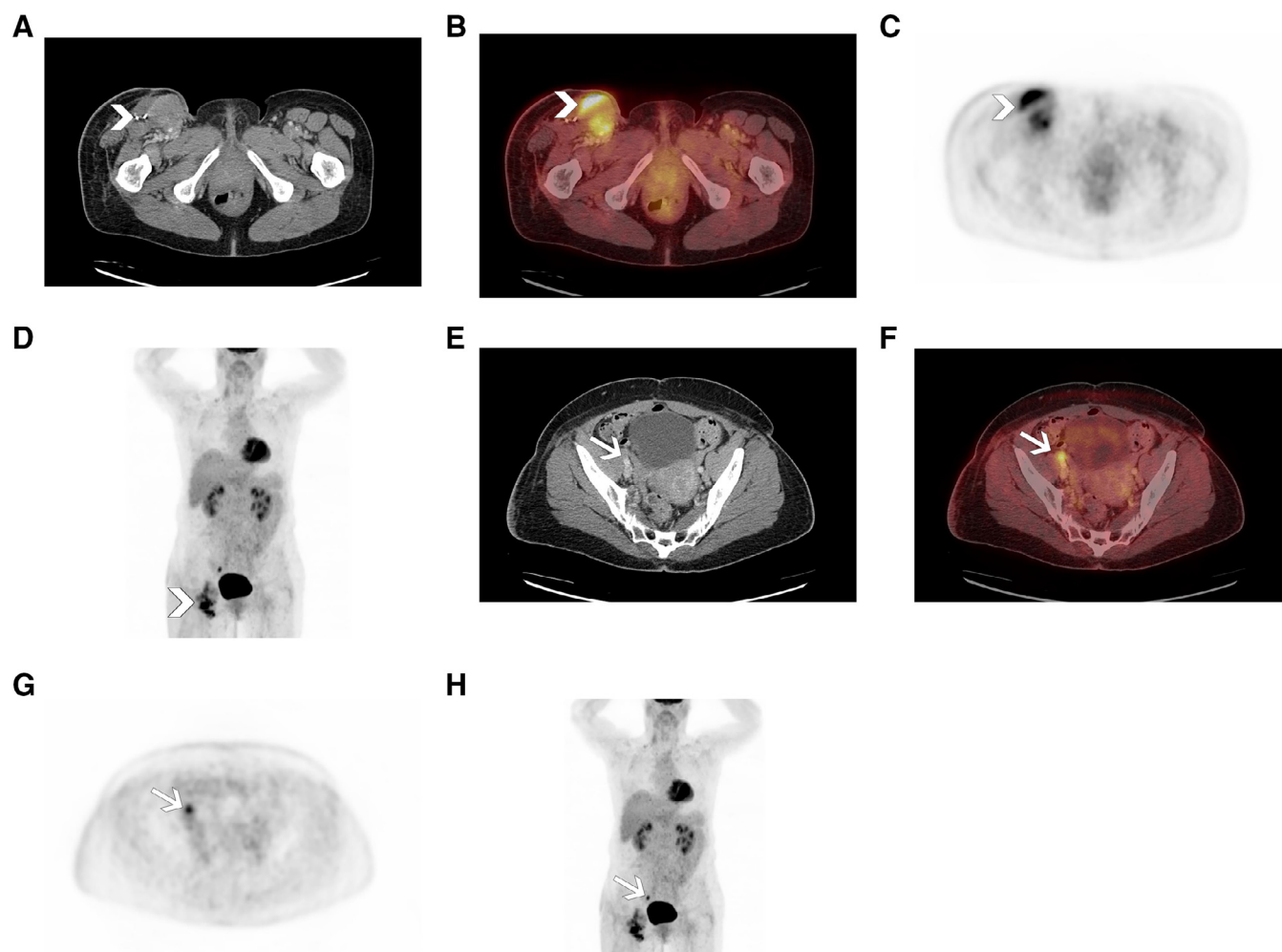

**Figure 7** PET/CT in defining anatomic extent of disease in recurrent vulvar cancer. A 58-year old female with a history of invasive squamous cell carcinoma of the vulva, with a known recurrence in the right groin. Axial contrast-enhanced (A and E), fused PET/CT (B and F), and PET (C and G) images and coronal MIP PET images (D and H) images demonstrate an FDG-avid right inguinal mass (arrowhead) corresponding to the groin mass and an enlarged FDG-avid right external iliac lymph node (arrows) which was not clinically suspected.



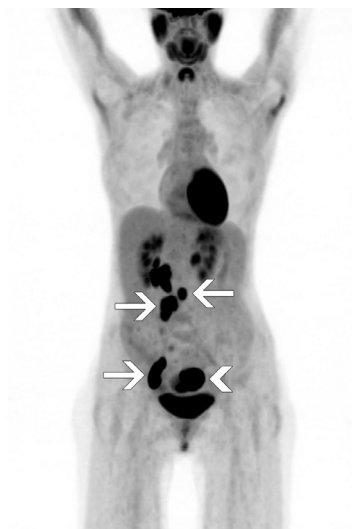

**Figure 8** Pitfall: False positive PET in the setting of infection and malignancy. A 57-year-old female with high-grade endometrial adenocarcinoma. Coronal MIP image from a PET/CT demonstrates an intensely FDG avid uterine mass (arrowhead) consistent with the patients known primary malignancy and FDG-avid lymph nodes (arrows) along the right pelvic side wall and in the right and left paraaortic regions. These lymph nodes were described as suspicious for metastases. A hysterectomy, left salpingo-oophorectomy and retroperitoneal lymph node sampling demonstrated left fallopian tube salpingitis and one right pelvic and seven left paraaortic lymph nodes that were negative for tumor.



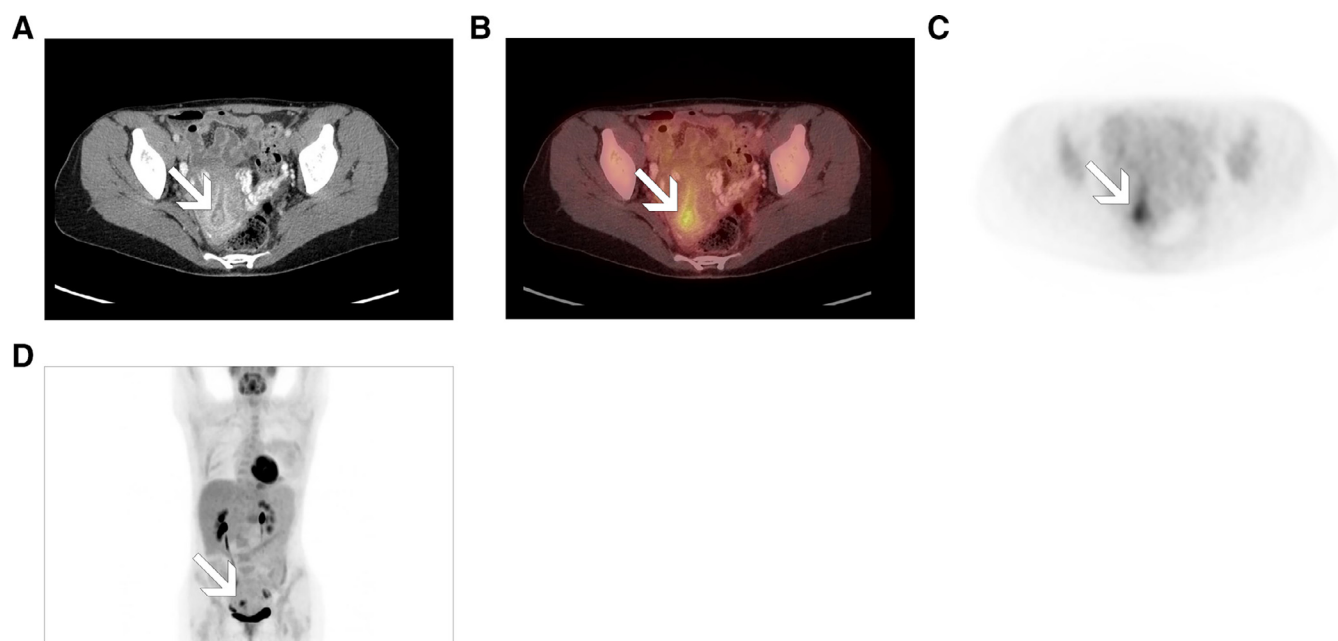

**Figure 9** Benign neoplasms can display FDG uptake. A 41-year-old female with a history of stage I triple negative breast cancer with previous internal mammary node recurrence. Axial CT (A), PET (B), fusion PET/CT (C), and coronal MIP image (D). Staging PET/CT demonstrated focal FDG uptake within the endometrial cavity, localizing to a small enhancing lesion on CT (A) (arrows). The differential included an endometrial polyp, pedunculated fibroid or endometrial malignancy. Hysteroscopy was performed with removal of an endometrial polyp. Pathology demonstrated a benign endometrial polyp.



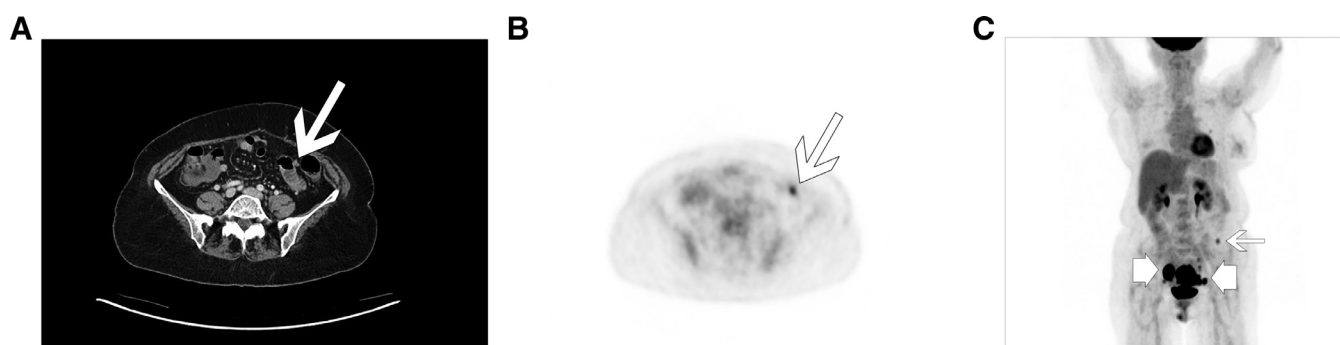

**Figure 10** Utility of PET for the detection of unsuspected peritoneal carcinomatosis in endometrial cancer treatment planning. A 68-year-old postmenopausal female with poorly differentiated carcinoma with adenosquamous differentiation arising from the lower uterine endometrium. Axial contrast-enhanced CT (A) and PET (B) images and a coronal MIP PET image (C) from a pretreatment PET-CT demonstrate a subcentimeter peritoneal nodule (arrows), detected due to its FDG avidity and bilateral adnexal masses (thick arrows).



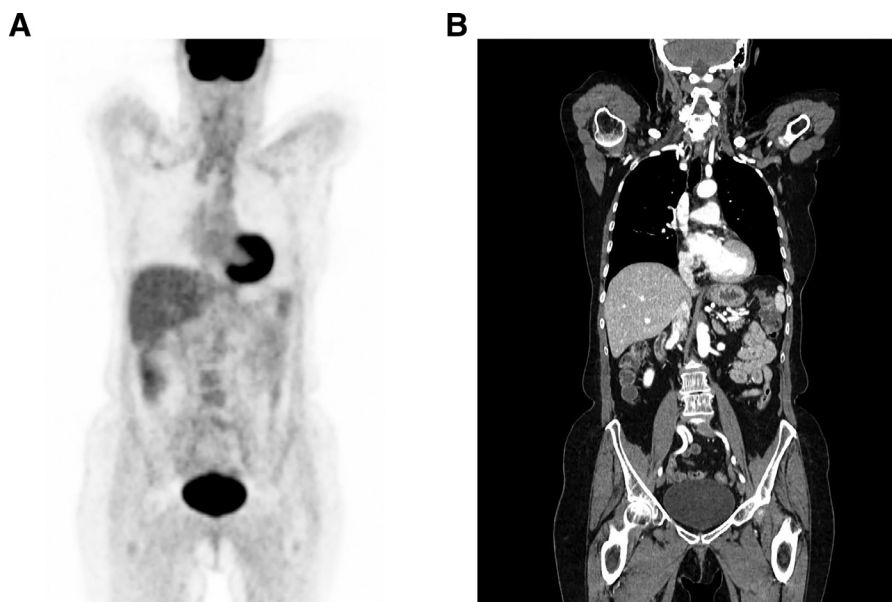

**Figure 11** Pitfall: False negative FDG-PET due to small lymph node size. A 74-year-old postmenopausal female with high-grade serous adenocarcinoma of the uterus. No abnormally enlarged or FDG-avid lymph nodes were seen on the PET/CT, coronal MIP (A) and coronal reconstructed contrast-enhanced CT (B) images. At hysterectomy, bilateral salpingo-oophorectomy, and retroperitoneal lymphadenectomy demonstrated metastatic adenocarcinoma involving one of ten left pelvic lymph nodes, one of two right paraaortic lymph nodes, and one of six left para-aortic lymph nodes.

## References

1. Lee LK, Kilcoyne A, Goldberg-Stein S, et al: FDG-PET/CT of genitourinary and gynecologic tumors: Overcoming the challenges of evaluating the abdomen and pelvis. *Semin Roentgenol* 51:2-11, 2016
2. Surasi DS, Bhambhani P, Baldwin JA, et al: (1)(8)F-FDG PET and PET/CT patient preparation: A review of the literature. *J Nucl Med Technol* 42:5-13, 2014
3. Prabhakar HB, Kraeft JJ, Schorge JO, et al: FDG-PET/CT of gynecologic cancers: Pearls and pitfalls. *Abdom Imaging* 40:2472-2485, 2015
4. Graham MM, Badawi RD, Wahl RL: Variations in PET/CT methodology for oncologic imaging at U.S. academic medical centers: An imaging response assessment team survey. *J Nucl Med* 52:311-317, 2011
5. Antoch G, Freudenberg LS, Beyer T, et al: To enhance or not to enhance? 18F-FDG and CT contrast agents in dual-modality 18F-FDG PET/CT. *J Nucl Med* 45(Suppl 1):56S-65S, 2004
6. Prabhakar HB, Sahani DV, Fischman AJ, et al: Bowel hot spots at PET-CT. *Radiographics* 27:145-159, 2007
7. Siegel RL, Miller KD, Jemal A: Cancer statistics, 2018. *CA Cancer J Clin* 68:7-30, 2018
8. Koh WJ, Abu-Rustum NR, Bean S, et al: Uterine Neoplasms, version 1.2018, NCCN Clinical Practice Guidelines in oncology. *J Natl Compr Canc Netw* 16:170-199, 2018
9. Amant F, Moerman P, Neven P, et al: Endometrial cancer. *Lancet* 366:491-505, 2005
10. Bokhman JV: Two pathogenetic types of endometrial carcinoma. *Gynecol Oncol* 15:10-17, 1983
11. Suarez AA, Felix AS, Cohn DE: Bokhman redux: Endometrial cancer "types" in the 21st century. *Gynecol Oncol* 144:243-249, 2017
12. Cohn D.E. Endometrial carcinoma: staging and surgical treatment.
13. Murali R, Soslow RA, Weigelt B: Classification of endometrial carcinoma: More than two types. *Lancet Oncol* 15:e268-e278, 2014
14. Calle EE, Rodriguez C, Walker-Thurmond K, et al: Overweight, obesity, and mortality from cancer in a prospectively studied cohort of U.S. adults. *N Engl J Med* 348:1625-1638, 2003

15. Zeleniuch-Jacquotte A, Akhmedkhanov A, Kato I, et al: Postmenopausal endogenous oestrogens and risk of endometrial cancer: Results of a prospective study. *Br J Cancer* 84:975-981, 2001
16. Boruta DM 2nd, Gehrig PA, Fader AN, et al: Management of women with uterine papillary serous cancer: A Society of Gynecologic Oncology (SGO) review. *Gynecol Oncol* 115:142-153, 2009
17. Amant F, Mirza MR, Koskas M, et al: Cancer of the corpus uteri. *Int J Gynaecol Obstet* 143(Suppl 2):37-50, 2018
18. Soliman PT, Frumovitz M, Spannuth W, et al: Lymphadenectomy during endometrial cancer staging: Practice patterns among gynecologic oncologists. *Gynecol Oncol* 119:291-294, 2010
19. Colombo N, Creutzberg C, Amant F, et al: ESMO-ESGO-ESTRO consensus conference on endometrial cancer: Diagnosis, treatment and follow-up. *Int J Gynecol Cancer* 26:2-30, 2016
20. SGO Clinical Practice Endometrial Cancer Working Group, Burke WM, Orr J, et al: Endometrial cancer: A review and current management strategies: Part I. *Gynecol Oncol* 134:385-392, 2014.
21. Mariani A, Dowdy SC, Cliby WA, et al: Prospective assessment of lymphatic dissemination in endometrial cancer: A paradigm shift in surgical staging. *Gynecol Oncol* 109:11-18, 2008
22. Frei KA, Kinkel K: Staging endometrial cancer: Role of magnetic resonance imaging. *J Magn Reson Imaging* 13:850-855, 2001
23. Kitajima K, Murakami K, Yamasaki E, et al: Accuracy of 18F-FDG PET/CT in detecting pelvic and paraaortic lymph node metastasis in patients with endometrial cancer. *AJR Am J Roentgenol* 190:1652-1658, 2008
24. Nayot D, Kwon JS, Carey MS, et al: Does preoperative positron emission tomography with computed tomography predict nodal status in endometrial cancer? A pilot study. *Curr Oncol* 15:123-125, 2008
25. Bollineni VR, Ytre-Hauge S, Bollineni-Balabay O, et al: High diagnostic value of 18F-FDG PET/CT in endometrial cancer: Systematic review and meta-analysis of the literature. *J Nucl Med* 57:879-885, 2016
26. Selman TJ, Mann CH, Zamora J, et al: A systematic review of tests for lymph node status in primary endometrial cancer. *BMC Womens Health* 8:8, 2008
27. Antonsen SL, Jensen LN, Loft A, et al: MRI, PET/CT and ultrasound in the preoperative staging of endometrial cancer – A multicenter prospective comparative study. *Gynecol Oncol* 128:300-308, 2013
28. Signorelli M, Guerra L, Buda A, et al: Role of the integrated FDG-PET/CT in the surgical management of patients with high risk clinical early stage endometrial cancer: Detection of pelvic nodal metastases. *Gynecol Oncol* 115:231-235, 2009
29. Atri M, Zhang Z, Dehdashti F, et al: Utility of PET/CT to evaluate retroperitoneal lymph node metastasis in high-risk endometrial cancer: Results of ACRIN 6671/GOG 0233 trial. *Radiology* 283:450-459, 2017
30. Nakamura K, Kodama J, Okumura Y, et al: The SUVmax of 18F-FDG PET correlates with histological grade in endometrial cancer. *Int J Gynecol Cancer* 20:110-115, 2010
31. Kim HJ, Choi J, Jeong YH, et al: Prognostic value of metabolic activity measured by (18)F-FDG PET/CT in patients with advanced endometrial cancer. *Nucl Med Mol Imaging* 47:257-262, 2013
32. Keys HM, Roberts JA, Brunetto VL, et al: A phase III trial of surgery with or without adjunctive external pelvic radiation therapy in intermediate risk endometrial adenocarcinoma: A Gynecologic Oncology Group study. *Gynecol Oncol* 92:744-751, 2004
33. Gee MS, Atri M, Bandos AI, et al: Identification of distant metastatic disease in uterine cervical and endometrial cancers with FDG-PET/CT: Analysis from the ACRIN 6671/GOG 0233 multicenter trial. *Radiology* 287:176-184, 2018
34. Picchio M, Mangili G, Samanes Gajate AM, et al: High-grade endometrial cancer: Value of [(18)F]FDG PET/CT in preoperative staging. *Nucl Med Commun* 31:506-512, 2010
35. Sohaib SA, Houghton SL, Meroni R, et al: Recurrent endometrial cancer: Patterns of recurrent disease and assessment of prognosis. *Clin Radiol* 62:28-34, 2007. discussion 35-26
36. Chung HH, Kang WJ, Kim JW, et al: The clinical impact of [(18)F]FDG PET/CT for the management of recurrent endometrial cancer: Correlation with clinical and histological findings. *Eur J Nucl Med Mol Imaging* 35:1081-1088, 2008
37. Beller U, Quinn MA, Benedet JL, et al: Carcinoma of the vulva. FIGO 26th annual report on the results of treatment in gynecological cancer. *Int J Gynaecol Obstet* 95(Suppl 1):S7-27, 2006
38. Stehman FB, Look KY: Carcinoma of the vulva. *Obstet Gynecol* 107:719-733, 2006
39. Fuh KC, Berek JS: Current management of vulvar cancer. *Hematol Oncol Clin N Am* 26:45-62, 2012
40. Viswanathan C, Kirschner K, Truong M, et al: Multimodality imaging of vulvar cancer: Staging, therapeutic response, and complications. *AJR Am J Roentgenol* 200:1387-1400, 2013
41. Rogers LJ, Cuello MA: Cancer of the vulva. *Int J Gynaecol Obstet* 143(Suppl 2):4-13, 2018
42. Koh WJ, Greer BE, Abu-Rustum NR, et al: Vulvar Cancer, version 1.2017, NCCN clinical practice guidelines in oncology. *J Natl Compr Canc Netw* 15:92-120, 2017
43. Vulvar Cancer Guidelines. Accessed 11 April 2019. Available from: <https://www.esgo.org/wp-content/uploads/2016/10/ESGO-Vulvar-cancer-Brochure.pdf>.
44. Kataoka MY, Sala E, Baldwin P, et al: The accuracy of magnetic resonance imaging in staging of vulvar cancer: A retrospective multi-centre study. *Gynecol Oncol* 117:82-87, 2010
45. Adjuvant therapy in vulvar cancer. 2015. Available from: <https://acsearch.acr.org/docs/3094109/Narrative/>. Accessed 26 March 2019.
46. Burger MP, Hollema H, Emanuels AG, et al: The importance of the groin node status for the survival of T1 and T2 vulvar carcinoma patients. *Gynecol Oncol* 57:327-334, 1995
47. Homesley HD, Bundy BN, Sedlis A, et al: Prognostic factors for groin node metastasis in squamous cell carcinoma of the vulva (a Gynecologic Oncology Group study). *Gynecol Oncol* 49:279-283, 1993
48. Crivellaro C, Guglielmo P, De Ponti E, et al: 18F-FDG PET/CT in preoperative staging of vulvar cancer patients: Is it really effective? *Medicine* 96:e7943, 2017
49. Cohn DE, Dehdashti F, Gibb RK, et al: Prospective evaluation of positron emission tomography for the detection of groin node metastases from vulvar cancer. *Gynecol Oncol* 85:179-184, 2002
50. Kamran MW, O'Toole F, Meghan K, et al: Whole-body [18F]fluoro-2-deoxyglucose positron emission tomography scan as combined PET-CT staging prior to planned radical vulvectomy and inguinofemoral lymphadenectomy for squamous vulvar cancer: A correlation with groin node metastasis. *Eur J Gynaecol Oncol* 35:230-235, 2014
51. Lin G, Chen CY, Liu FY, et al: Computed tomography, magnetic resonance imaging and FDG positron emission tomography in the management of vulvar malignancies. *Eur Radiol* 25:1267-1278, 2015
52. Dolanbay M, Ozelik B, Abdulrezzak U, et al: F-18 fluoro-D-glucose (FDG)-positron emission tomography (PET)/computed tomography (CT) in planning of surgery and sentinel lymph node screening in vulvar cancers. *Arch Gynecol Obstet* 293:1319-1324, 2016
53. Oldan JD, Sullivan SA: Positron emission tomography-computed tomography for inguinal nodes in vulvar cancer. *World J Nucl Med* 17:139-144, 2018
54. Cormio G, Loizzi V, Carriero C, et al: Groin recurrence in carcinoma of the vulva: Management and outcome. *Eur J Cancer Care* 19:302-307, 2010
55. Fonseca-Moutinho JA: Recurrent vulvar cancer. *Clin Obstet Gynecol* 48:879-883, 2005
56. Maggino T, Landoni F, Sartori E, et al: Patterns of recurrence in patients with squamous cell carcinoma of the vulva. A multicenter CTF study. *Cancer* 89:116-122, 2000
57. Love C, Tomas MB, Tronco GG, et al: FDG PET of infection and inflammation. *Radiographics* 25:1357-1368, 2005
58. Lerman H, Metser U, Grisaru D, et al: Normal and abnormal 18F-FDG endometrial and ovarian uptake in pre- and postmenopausal patients: Assessment by PET/CT. *J Nucl Med* 45:266-271, 2004
59. Mhlana JC, Durand D, Tsai HL, et al: Differentiation of HIV-associated lymphoma from HIV-associated reactive adenopathy using quantitative FDG PET and symmetry. *Eur J Nucl Med Mol Imaging* 41:596-604, 2014
60. Ganeshan D, Menias CO, Lubner MG, et al: Sarcoidosis from head to toe: What the radiologist needs to know. *Radiographics* 38:1180-1200, 2018

61. Kitajima K, Murakami K, Kaji Y, et al: Spectrum of FDG-PET/CT findings of uterine tumors. *AJR Am J Roentgenol* 195:737-743, 2010
62. Chura JC, Truskinovsky AM, Judson PL, et al: Positron emission tomography and leiomyomas: Clinicopathologic analysis of 3 cases of PET scan-positive leiomyomas and literature review. *Gynecol Oncol* 104:247-252, 2007
63. Kao CH: FDG uptake in a huge uterine myoma. *Clin Nucl Med* 28:249, 2003
64. Delbeke D, Coleman RE, Guiberteau MJ, et al: Procedure guideline for tumor imaging with 18F-FDG PET/CT 1.0. *J Nucl Med* 47:885-895, 2006
65. ACR-SPR practice parameter for performing FDG-PET/CT in oncology (Amended 2014). Accessed 22 October 2017. Available from: <https://www.acr.org/~media/71B746780F934F6D8A1BA5CCA5167EDB.pdf>.
66. Erdi YE: Limits of tumor detectability in nuclear medicine and PET. *Mol Imaging Radionucl Ther* 21:23-28, 2012
67. Grant P, Sakellis C, Jacene HA: Gynecologic oncologic imaging with PET/CT. *Semin Nucl Med* 44:461-478, 2014
68. Cook GJ, Wegner EA, Fogelman I: Pitfalls and artifacts in 18FDG PET and PET/CT oncologic imaging. *Semin Nucl Med* 34:122-133, 2004
69. Blake MA, Singh A, Setty BN, et al: Pearls and pitfalls in interpretation of abdominal and pelvic PET-CT. *Radiographics* 26:1335-1353, 2006