

that selumetinib shows great activity in both NF1-related paediatric low-grade glioma and paediatric low-grade glioma associated with *BRAF* alterations. However, and particularly in the latter group, most patients experience progression during treatment or after discontinuation, suggesting that either the duration of treatment is not long enough or that single-agent selumetinib is not sufficient to prevent further tumour progression. Since event-free survival with selumetinib seems to be comparable with that observed with chemotherapy,^{2,5} an important question is whether combination of selumetinib with chemotherapy or other agents such as mTOR inhibitors should be considered as the experimental arm in future trials.

Finally, what accrual rate do we expect in these trials, considering the many advantages of selumetinib or other MEK inhibitors over chemotherapy, such as promising activity, oral administration, limited number of clinic visits, no risk of immunosuppression, no hair loss, and potential visual benefit? How many families will try to get the medication through their insurance (eg, in the USA) after the publication of this phase 2 trial?

We should also keep in mind that 80% of children with NF1 and 40% of children without NF1 with paediatric low-grade glioma treated with one line of chemotherapy are doing well and do not require any further treatment.² Considering the major financial implications of a complete shift in the treatment of

paediatric low-grade gliomas, one might wonder whether the forthcoming COG trials are really asking the right question.

Eric Bouffet

Hospital for Sick Children, University of Toronto, Toronto, ON M5G 1X8, Canada
eric.bouffet@sickkids.ca

I declare no competing interests.

- 1 Packer RJ, Lange B, Ater J, et al. Carboplatin and vincristine for recurrent and newly diagnosed low-grade gliomas of childhood. *J Clin Oncol* 1993; **11**: 850–56.
- 2 Packer RJ, Pfister S, Bouffet E, et al. Pediatric low-grade gliomas: implications of the biologic era. *Neuro Oncol* 2017; **19**: 750–61.
- 3 Jones DTW, Kieran MW, Bouffet E, et al. Pediatric low-grade gliomas: next biologically driven steps. *Neuro Oncol* 2018; **20**: 160–73.
- 4 Raabe E, Kieran MW, Cohen KJ. New strategies in pediatric gliomas: molecular advances in pediatric low-grade gliomas as a model. *Clin Cancer Res* 2013; **19**: 4553–58.
- 5 Fangusaro J, Onar-Thomas A, Poussaint TY, et al. Selumetinib in paediatric patients with *BRAF*-aberrant or neurofibromatosis type 1-associated recurrent, refractory, or progressive low-grade glioma: a multicentre, phase 2 trial. *Lancet Oncol* 2019; published online May 28. [http://dx.doi.org/10.1016/S1470-2045\(19\)30277-3](http://dx.doi.org/10.1016/S1470-2045(19)30277-3).
- 6 Banerjee A, Jakacki RI, Onar-Thomas A, et al. A phase I trial of the MEK inhibitor selumetinib (AZD6244) in pediatric patients with recurrent or refractory low-grade glioma: a Pediatric Brain Tumor Consortium (PBTC) study. *Neuro Oncol* 2017; **19**: 1135–44.
- 7 Fisher MJ, Loguidice M, Gutmann DH, et al. Visual outcomes in children with neurofibromatosis type 1-associated optic pathway glioma following chemotherapy: a multicenter retrospective analysis. *Neuro Oncol* 2012; **14**: 790–97.
- 8 Franz DN, Belousova E, Sparagana S, et al. Efficacy and safety of everolimus for subependymal giant cell astrocytomas associated with tuberous sclerosis complex (EXIST-1): a multicentre, randomised, placebo-controlled phase 3 trial. *Lancet* 2013; **381**: 125–32.
- 9 Laetsch TW, DuBois SG, Mascarenhas L, et al. Larotrectinib for paediatric solid tumours harbouring NTRK gene fusions: phase 1 results from a multicentre, open-label, phase 1/2 study. *Lancet Oncol* 2018; **19**: 705–14.

Cediranib for alveolar soft part sarcoma: a randomised study in relation to clinical practice

In *The Lancet Oncology*, Ian Judson and colleagues, investigators of the Cediranib for Alveolar Soft Part Sarcoma (CASPS) trial, report on a randomised, placebo-controlled, phase 2 trial testing the tyrosine-kinase inhibitor cediranib in metastatic alveolar soft part sarcoma (ASPS).¹ The study was formally positive, although the clinical benefit of cediranib was small.

ASPS is a rare subtype of sarcoma that mostly affects young adults, with a high frequency of distant metastasis leading to poor long-term survival despite a typically indolent disease course. Activity of cediranib in metastatic ASPS has previously been shown in a phase 2

study in gastrointestinal stromal tumours and sarcomas, including six patients with ASPS, four of whom had a durable partial response and one had prolonged stable disease.² Additionally, in a National Cancer Institute study³ of 46 patients (43 evaluable) with ASPS, 15 (35%) achieved a Response Evaluation Criteria in Solid Tumour (RECIST)-defined overall response, 26 (60%) stable disease, and 36 (84%) controlled disease (ie, stable disease and partial responses) at 24 weeks. In the CASPS trial, 32 patients with ASPS were treated with cediranib and 16 were given placebo, and after 24 weeks (or sooner if disease progression



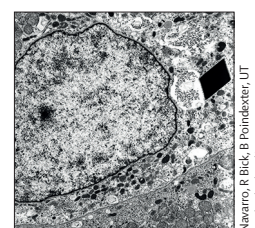

Published Online
May 31, 2019
[http://dx.doi.org/10.1016/S1470-2045\(19\)30324-9](http://dx.doi.org/10.1016/S1470-2045(19)30324-9)
See [Articles](#) page 1023

occurred) all patients on placebo were crossed over to cediranib. With a median follow-up of 34.3 months (IQR 23.7–55.6) at the time of data cutoff for these analyses (April 11, 2018), this study met its primary endpoint, which was based on tumour response, defined as percentage change in the median sum of the longest diameters of target marker lesions at 24 weeks. Judson and colleagues aimed to detect a 20% difference in favour of cediranib, and found a significant difference in the median sum of the diameters of target marker lesions of 22% at 24 weeks (–8.3% [IQR –26.5 to 5.9] in the cediranib group vs 13.4% [1.1 to 21.3] in the placebo group; one-sided $p=0.0010$), even though the number of patients enrolled was relatively low (overall $n=48$, evaluable population $n=44$). Unexpectedly, of the evaluable participants at week 24 ($n=28$), 11% ($n=3$) achieved a RECIST defined partial response and 50% ($n=14$) had stable disease, results that are inferior to previous phase 2 studies of cediranib.^{2,3}

This randomised study treated fewer patients with ASPS with cediranib than the NCI phase 2 study.³ Our question is to what extent the randomised study design, which selected response as the primary endpoint in this specific population and tested this class of drugs, increased the reliability of the CASPS trial results compared with other uncontrolled, phase 2 studies. Concerns about spontaneous disease stabilisation and slow progression of metastatic ASPS were the basis for conceiving the placebo-controlled design and for requiring evidence of progression in the previous 6 months among the entry criteria. This design required a longer study duration than other uncontrolled, phase 2 studies and made cediranib available to fewer patients, although admittedly after 24 weeks the patients in the placebo group were switched to cediranib. However, 44% ($n=7$) of patients in the placebo group had stable disease at 24 weeks, suggesting that the requirement of disease progression in the previous 6 months did not add substantially to the study design. Patients in the placebo group did not show spontaneous regression, by contrast with the placebo group in a randomised trial⁴ testing sorafenib in treatment-refractory and advanced desmoid tumours, a mesenchymal neoplasm notable for its different natural history.

Although, in our opinion, progression-free survival would have been a more appropriate primary endpoint than response for this study, more patients would have

been needed to detect a longer progression-free survival in the cediranib group, challenging the completion of the trial in such a rare disease. In this study, cediranib did not significantly improve progression-free survival compared with placebo, but the study was not powered to test this difference and therefore cannot conclude on this endpoint. However, RECIST responders had a valuable median duration of response of 16.0 months (IQR 15.7–26.0). In other words, from the clinical point of view, few patients had relatively long-lasting responses.

The CASPS trial provides evidence that anti-angiogenics are active in ASPS, although they might not have been created equally, and cross-resistance between them might be restricted. So far, the only antiangiogenic approved in sarcomas is pazopanib,^{5,6} as second-line therapy, leaving doxorubicin as the standard first-line therapy, although ASPS is refractory to anthracyclines. Ongoing studies are testing new antiangiogenics (eg, anlotinib [NCT03016819])⁷ and immunotherapy^{8,9} alone or in combination for metastatic ASPS, fostering new hopes in this patient population. We do not believe that future trials in such a rare tumour would need a placebo-controlled group like in the CASPS trial, for all the limitations mentioned here, and because antitumor activity can be studied in uncontrolled, phase 2 trials. Although the development of innovative response criteria is a good idea in theory, response duration and progression-free survival are the most clinically meaningful endpoints to assess the effect of new therapies.

*Sandro Pasquali, Silvia Stacchiotti

Department of Surgery (SP) and Department of Cancer Medicine (SS), Fondazione IRCCS Istituto Nazionale dei Tumori, 20133 Milano, Italy
sandro.pasquali@istitutotumori.mi.it

SS declares grants from Novartis, Bayer, Pfizer, and Advechen, and personal fees from Bayer outside of the submitted work. SP declares no competing interests.

Copyright © 2019 The Author(s). Published by Elsevier Ltd. This is an Open Access article under the CC BY-NC-ND 4.0 license.

- Judson I, Morden JP, Kilburn L, et al. Cediranib in patients with alveolar soft-part sarcoma (CASPS): a double-blind, placebo-controlled, randomised, phase 2 trial. *Lancet Oncol* 2019; published online May 31. [http://dx.doi.org/10.1016/S1470-2045\(19\)30215-3](http://dx.doi.org/10.1016/S1470-2045(19)30215-3).
- Judson I, Scurr M, Gardner K, et al. Phase II study of cediranib in patients with advanced gastrointestinal stromal tumors or soft-tissue sarcoma. *Clin Cancer Res* 2014; **20**: 3603–12.
- Kummar S, Allen D, Monks A, et al. Cediranib for metastatic alveolar soft part sarcoma. *J Clin Oncol* 2013; **31**: 2296–302.
- Gounder MM, Mahoney MR, Van Tine BA, et al. Sorafenib for advanced and refractory desmoid tumors. *N Engl J Med* 2018; **379**: 2417–28.

- 5 Stacchiotti S, Mir O, Le Cesne A, et al. Activity of pazopanib and trabectedin in advanced alveolar soft part sarcoma. *Oncologist* 2018; **23**: 62–70.
- 6 van der Graaf WT, Blay JY, Chawla SP, et al. Pazopanib for metastatic soft-tissue sarcoma (PALETTE): a randomised, double-blind, placebo-controlled phase 3 trial. *Lancet* 2012; **379**: 1879–86.
- 7 Chi Y, Fang Z, Hong X, et al. Safety and efficacy of anlotinib, a multikinase angiogenesis inhibitor, in patients with refractory metastatic soft-tissue sarcoma. *Clin Cancer Res* 2018; **24**: 5233–38.
- 8 D'Angelo SP, Mahoney MR, Van Tine BA, et al. Nivolumab with or without ipilimumab treatment for metastatic sarcoma (Alliance A091401): two open-label, non-comparative, randomised, phase 2 trials. *Lancet Oncol* 2018; **19**: 416–26.
- 9 Conley AP, Trinh VA, Zobniw CM, et al. Positive tumor response to combined checkpoint inhibitors in a patient with refractory alveolar soft part sarcoma: a case report. *J Glob Oncol* 2018; **4**: 1–6.