

Clinical Study

# Association between MRI findings and back pain after osteoporotic vertebral fractures: a multicenter prospective cohort study

Sayed Abdullah Ahmadi, MD<sup>a</sup>, Shinji Takahashi, MD, PhD<sup>a,\*</sup>,  
Masatoshi Hoshino, MD, PhD<sup>a</sup>, Kazushi Takayama, MD, PhD<sup>b</sup>,  
Ryuichi Sasaoka, MD, PhD<sup>c</sup>, Tadao Tsujio, MD, PhD<sup>d</sup>,  
Hiroyuki Yasuda, MD, PhD<sup>e</sup>, Fumiaki Kanematsu, MD, PhD<sup>f</sup>,  
Hiroshi Kono, MD, PhD<sup>g</sup>, Hiromitsu Toyoda, MD, PhD<sup>a</sup>,  
Hiroaki Nakamura, MD, PhD<sup>a</sup>

<sup>a</sup> Department of Orthopaedic Surgery, Osaka City University Graduate School of Medicine, Osaka, Japan

<sup>b</sup> Department of Orthopaedic Surgery, Seikeikai Hospital, Sakai, Osaka, Japan

<sup>c</sup> Department of Orthopaedic Surgery, Yodogawa Christian Hospital, Osaka, Japan

<sup>d</sup> Department of Orthopaedic Surgery, Shiraniwa Hospital, Ikoma, Nara, Japan

<sup>e</sup> Department of Orthopaedic Surgery, Osaka General Hospital of West Japan Railway Company, Osaka, Japan

<sup>f</sup> Department of Orthopaedic Surgery, Saiseikai Nakatsu Hospital, Osaka, Japan

<sup>g</sup> Department of Orthopaedic Surgery, Ishikiri Seiki Hospital, Higashi Osaka, Osaka, Japan

Received 9 November 2018; revised 9 February 2019; accepted 11 February 2019

## Abstract

**BACKGROUND CONTEXT:** Osteoporotic vertebral fractures (OVFs) are common in elderly people. The association between back pain due to OVF with magnetic resonance imaging (MRI) signal change is unclear. In this study we hypothesized that MRI findings would be a predictive factor for back pain measured by visual analogue scale (VAS) at 6 months follow-up.

**PURPOSE:** The aim was to study the MRI findings that predict back pain after OVF and the association between radiological findings and scores of back pain.

**STUDY DESIGN:** Multicenter prospective cohort study.

**PATIENT SAMPLE:** A total of 153 OVF patients.

**OUTCOME MEASURE:** The outcome measures were VAS back pain and MRI signal change.

**METHODS:** This study was performed from 2012 to 2015. Consecutive patients with less than 2-week-old OVFs at 11 institutions were enrolled prospectively. MRI was performed at enrollment and at 1, 3, and 6 months follow-up. T1- and T2-weighted images (T1WI and T2WI) were obtained at each time point and their association with VAS scores of back pain at 6 months were investigated. Anterior compression ratio, posterior compression ratio, and angular motion of vertebral bodies were also measured on X-rays at each follow-up. This research had no financial support. There are no conflicts of interest.

**RESULT:** The 6 months follow-up was completed by 153 patients. At enrollment, the average VAS score of back pain was 75 mm, and it had improved at the 6-month follow-up to an average score of 20 mm. There was a significant correlation between T1 diffuse low signal change and VAS scores at the 6-month follow-up ( $p < .01$ ). T2 high signal changes (odds ratio; 4.01,  $p < .01$ ) and old vertebral fractures (odds ratio; 2.47,  $p = .04$ ) were independent risk factors for back pain.

FDA device/drug status: Not applicable.

Author disclosures: **SAA:** Nothing to disclose. **ST:** Nothing to disclose. **MH:** Nothing to disclose. **KT:** Nothing to disclose. **RS:** Nothing to disclose. **TT:** Nothing to disclose. **HY:** Nothing to disclose. **FK:** Nothing to disclose. **HK:** Nothing to disclose. **HT:** Nothing to disclose. **HN:** Nothing to disclose.

\* Corresponding author. Department of Orthopedic surgery, Osaka City University Graduate School of Medicine, Osaka, Japan, 1-4-3, Asahimachi, Abenoku, Osaka city, Osaka 545-8585, Japan, Tel.: +81-6-6645-3851; fax: +81-6-6645-6260.

E-mail address: [shinji@med.osaka-cu.ac.jp](mailto:shinji@med.osaka-cu.ac.jp) (S. Takahashi).

The correlation between angular motion of vertebrae on X-rays and the VAS score of back pain was significant at all time points.

**CONCLUSION:** This study demonstrates the radiological factors associated with persistent back pain after an OVF and the association between the VAS score of back pain and radiological findings. In addition, T2 high signal changes in acute phase and old vertebral fractures were independent risk factors for residual back pain. © 2019 Elsevier Inc. All rights reserved.

*Keywords:*

Osteoporosis; Vertebral fracture; Magnetic resonance imaging; Back pain; Association between MRI; X-ray and VAS score of back pain; MRI signal changes; Risk factors for persistent back pain

## Introduction

Osteoporosis is a condition in which there is compromised bone strength due to deterioration in bone mass and quality. It is predominantly seen in the elderly, with 10 million individuals currently diagnosed with osteoporosis in the United States [1–4]. It is estimated that more than three times as many individuals have low bone mass and are at risk for the disease [5]. Although the occurrence is often not recognized as a distinct clinical event, fractures can result in acute or chronic pain, height loss, spinal deformity (kyphosis, scoliosis), and restriction of thoracic and abdominal contents, impaired mobility and disability. Following conservative treatment, the pain associated with osteoporotic vertebral fractures (OVFs) gradually decreases due to bony union and enhanced stability. However, some patients present with intractable back pain for extended periods of time. The causes of low back pain due to OVF are thus diverse, ranging from pain due to fractures in the acute phase and that caused by deformation of the spine from kyphosis in the chronic phase [6].

OVFs are evaluated by plain radiography and computed tomography. Management of the pain in each phase (acute and chronic) depends on the radiographic findings in the respective phases [7]. In OVF cases, insufficient union is often noted on plain radiography and/or MRI during follow-up [8]. Plain radiography and computed tomographic changes are characterized by endplate deformities, loss of endplate parallelism, and a generally altered appearance compared with neighboring vertebrae in acute and chronic phase [9,10]. In addition, radiographs taken in the sitting and standing position can be used to assess the deformity and mobility of the fractured vertebrae [11,12]. However, an obvious deformity is not always observed at the time of injury [9], and the diagnosis is also difficult in patients with spinal abnormalities. Hence, MRI is now commonly performed to diagnose and confirm the age of OVFs [7]. MRI reveals the presence of pathologic tissue conditions such as edema, hematoma, and granulation, as well as the vascularity of the tissue [7,13], and is considered to provide valuable information about the OVF and its association with visual analogue scale (VAS) score of back pain. However, there are only few reports about the correlation between VAS scores of back pain and radiological findings [14,15].

This study was designed to evaluate the correlation between radiological findings from MRI and plain X-rays after an OVF and their ability to predict persistent pain 6 months after the OVF.

## Materials and methods

A total of 153 consecutive patients with symptomatic OVFs were eligible for and willing to participate in this prospective multicenter cohort study, which was performed from January 2012 to September 2015. Eleven hospitals participated in this study. The inclusion criteria were age >65 years, diagnosis of an acute OVF, and onset of back pain within 2 weeks prior to presentation. The exclusion criteria were pathologic fractures, more than one acute fracture, malignant disease, dementia, and high-energy injuries. Fractures were considered to be acute if the interval between the onset of symptoms and the first visit was <2 weeks and the MRI showed an abnormal signal change in the vertebral body. For evaluation of back pain VAS and MRI signal change, we used a classification based on our previous study [7,16].

### Clinical assessment

The severity of pain was subjectively assessed by the patients on a VAS, which was based on the average level of back pain that the patient felt in the previous 1 week. The severity of pain on the VAS scale was reassessed at the time of enrollment and at the first, third, and sixth month follow-ups. We investigated patients' walking time per day (minutes) by a self-administered questionnaire.

### Imaging assessment

At the time of enrollment and at the first, third, and sixth month follow-ups, the patients were examined using plain X-rays and MRIs of the spine. Sagittal-view plain radiographs in both supine and weight-bearing positions were obtained. The relative height of the anterior wall (%) of the affected vertebra was calculated by the following formula:  $[2 \times \text{affected vertebral height} / (\text{lower vertebral height} + \text{upper vertebral height})] \times 100$  (Figure 1) [7]. When either the immediately cranial or caudal vertebral body was also deformed due to an old fracture, the vertical height of the

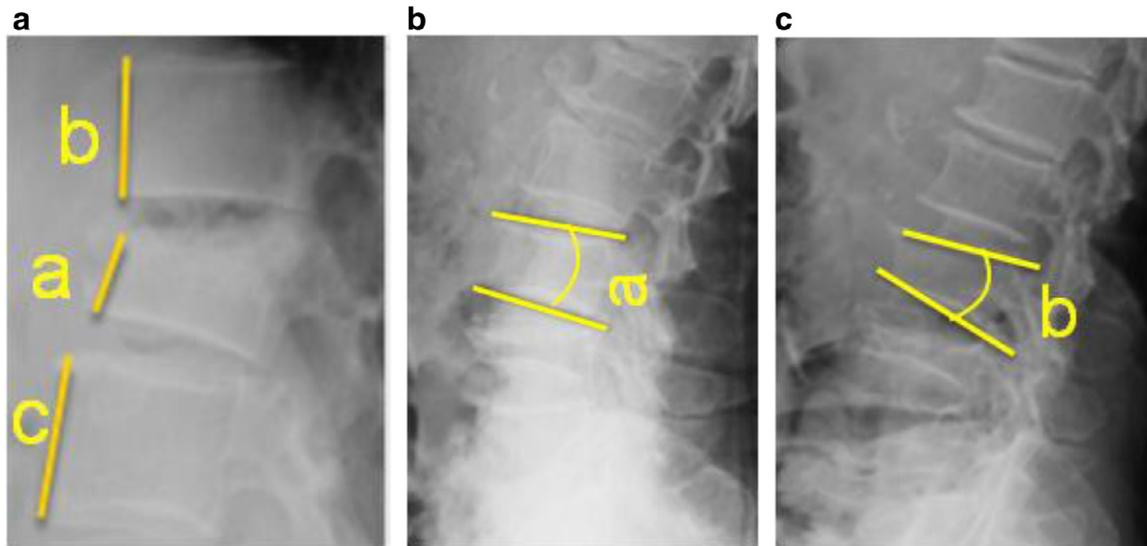

Fig. 1. X-rays of the spine showing osteoporotic vertebral fractures (OVFs). (a) The percentage height of the anterior wall was calculated by the formula:  $[2a/(b+c)] \times 100$ . (b) Vertebral segmental angle in the supine position, 'a' degrees. (c) Vertebral segmental angle in the weight bearing position, 'b' degrees.

anterior wall of the fractured vertebral body was divided by the vertical height of the anterior wall of the adjacent undeformed vertebral body.

Sagittal images of the spine, including the fractured vertebrae, were also obtained using 1.5-T MRI scanners in nine hospitals and 0.5-T scanners in two hospitals. The following sequences were obtained with 1.5-T MRI scanners: T1-weighted turbo spin echo with a slice thickness of 3 mm (repetition time (TR) 400–700 ms and time to echo (TE) minimum accessible, depending on the capability of the machine) and the same sequence of T2-weighted images (TR 3000–4500 ms and TE 80–120ms). The following sequences were obtained with 0.5-T MRI scanners: T1-weighted turbo spin echo with a slice thickness of 3 mm (TR 300–500 ms and TE 110–130 ms) and the same sequence with T2 (TR 3000–4000 ms and TE 110–130 ms). The patterns of signal changes within fractured vertebral bodies on MRI were classified based on midsagittal and bilateral parasagittal T1WI and T2WI [7,16]. The signal changes on T1WI were classified into three patterns: diffuse low, confined low, and no signal change. The signal changes on T2WI were classified into four patterns: high, confined low, diffuse low, and no signal change. The weighted kappa showed excellent inter-rater and intrarater agreement on both T1WI (0.844 and 0.907, respectively) and T2WI (0.712 and 0.731, respectively).

#### Statistical analysis

One-way analyses of variance were used to test for significant between-group differences of VAS scores for each of the MRI findings. Multivariate linear regression model adjusting for age, sex, old OVF, analgesic usage, and walking time per day was used to assess the correlation between back pain and compression ratios/angular

motion. Multivariate logistic regression analysis was used to assess the adjusted association of persistent back pain at sixth months with MRI findings. The regression models were adjusted for age, sex, old OVF, analgesic usage, and walking time per day. The odds ratio (OR) was considered significant at  $p < .05$ , ORs of factors at enrollment for back pain (VAS > 40) at 6-month follow-up. The receiver operating characteristic (ROC) curve was used to investigate the area under curve of angular motion of the vertebra for persistent back pain. Statistical test results were considered significant at  $p < .05$ . All  $p$  values were two-sided. All analyses were performed using the SAS software package, version 9.4 (SAS Institute, Inc., Cary, NC, USA).

#### Results

Of the 218 eligible patients, three died, eight were excluded because of another disease, and 54 were lost to follow-up. Finally, 153 cases (125 females and 28 males) completed the 6-month follow-up and were effectively analyzed. Their age at the time of enrollment ranged from 71 to 85 years, with a mean age of 78.5 years. Twenty-nine (18.9%) OVFs were observed in the midthoracic spine (T7–T9), 99 (64.7%) in the thoracolumbar spine (T10–L2) and 25 (16.3%) in the lower lumbar spine (L3–L5) (Table 1). Overall, 47% of the patients were hospitalized for several weeks during the acute phase. During treatment, 30% of the patients wore tailor-made hard corsets, 62% wore tailor-made elastic corsets, 4% wore ready-made elastic corsets, and 4% did not wear a corset; mean duration of corset usage was 3.7 months ( $\pm 2.7$ ). The treatment for each patient was individualized by their respective physicians.

Severe back pain was reported by all the patients at the time of study enrollment (average VAS score, 75 mm), with pain intensity gradually improving thereafter until the

Table 1  
Patients demographic data

Parameters	Levels	Mean (SD) or (%)
Age		78.5±7.1
Sex		
Male		28 (18.3%)
Female		125 (81.7%)
OVF levels		
Mid-thoracic spine	T7–T9	N=29(18.9%)
Thoracolumbar spine	T10–L2	N=99(64.7%)
Lower lumbar spine	L3–L5	N=25(16.3%)
Old fracture		N=54(35.5%)
Analgesic usage		N=37(24.3%)

6-month follow-up (average VAS score at 6-months, 20 mm (Figure 2).

On T1-weighted MRI at 6-months follow-up, 35.9% of patients showed diffuse low changes, 53.6% showed confined low changes, and 10.4% of patients showed isointensity changes. There was a significant correlation between T1WI at the sixth month follow-up and VAS scores of back pain ( $p<.01$ ) (Table 2).

On T2WI, all types of signal changes (diffuse low, confined low, isointensity, and high signal changes) were seen at both the patients' first visit and the 6-month follow-up. However, only the correlation between back pain VAS scores and T2WI changes at the third and sixth month follow-up were significant ( $p=.02/p<.01$ ) (Table 3).

Osteoporotic vertebral fractures resulted in changes on the anterior and posterior sides and angular motion of the vertebra. As seen in Table 4, there was a significant correlation between anterior compression ratio and back pain VAS scores ( $p<.01$ ) at time of enrollment. Lower anterior compression ratio was associated with higher the back pain at the time of enrollment and at the first month follow-up ( $p<.01/p=.02$ ). Greater angular motion correlated significantly with higher back pain VAS scores at all time points (Table 4).

Table 5 shows the results of multiple logistic regression analyses, which revealed that T2 high signal changes (OR; 3.96,  $p<.01$ ) and old vertebral fracture (OR; 2.43,  $p=.04$ ) were independent risk factors for back pain at the 6-month follow-up (Table 5). Area under curve of vertebral angular motion for persistent back pain at 6-month follow-up was 0.571 ( $p=.244$ ) (Figure 4).

## Discussion

This study demonstrated the association between radiological findings and VAS scores of back pain according to the age of the OVF. We also investigated predictive radiological findings in patients with back pain. Osteoporotic vertebral fractures may be accompanied by severe acute pain in some cases, and by almost no pain in some mild cases, depending on the severity of vertebral body collapse. In the present study, the severity of back pain at the time of enrollment was a VAS score of 75 mm, and it gradually improved by the 6-month follow-up. However, some amount of residual pain still remained at the 6-month follow-up (VAS=25 mm).

MRI allows imaging in several planes. Accurate delineation of a compression fracture can be confirmed by the presence or absence of signal change and the altered radiological features. Furthermore, MRI can differentiate between new and old fractures and degenerative lesions. Hence, we used MRI as the imaging modality in the current study. Several approaches have been used to classify MRI findings of OVFs [7,14,16–18]. Chou et al. showed the healing process of OVFs using temporal MRIs. They used eight categories of MRI findings and concluded that there was no association between MRI findings and back pain [17]. However, they analyzed only a small sample of 32 patients and did not evaluate the reliability of their MRI classification of OVFs. Although the Denis classification is sometimes used for OVFs, it is not sufficiently reproducible for comparison of different patient series [19]. In this study, we used a simple MRI classification [7] to consider back pain according to the age of the OVF.

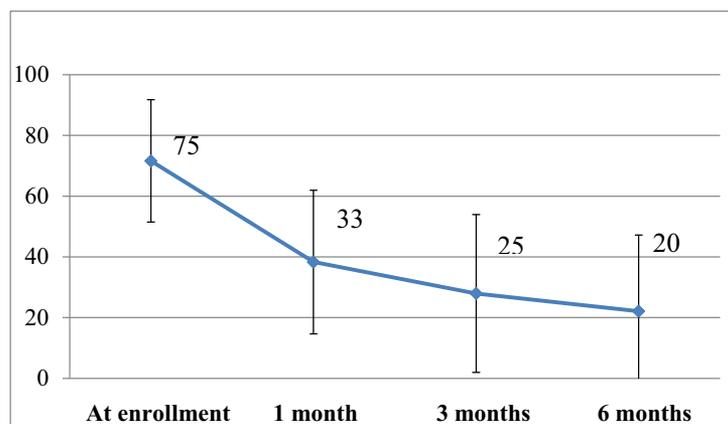

Fig. 2. VAS scores of back pain.

Table 2  
Correlation between findings on T1WI and VAS scores of back pain

Parameters	Number of patients	VAS score	Mean + SD of VAS score	p value
T1 changes at first visit				
Diffuse low signal change on MRI	66	VAS at first visit	74.6±15.9	.16
Confined low signal change on MRI	87	VAS at first visit	69.9±22.8	
Isointensity change on MRI	0			
T1 changes at first month follow up				
Diffuse low signal change on MRI	131/147	VAS at first month	38.6±23.5	.87
Confined low signal change on MRI	16/147	VAS at first month	37.6±27.2	
Isointensity change on MRI	0			
T1 changes at third month follow up				
Diffuse low signal change on MRI	83/138	VAS at third month	28.3±25.7	.66
Confined low signal change on MRI	50/138	VAS at third month	26.1±22.7	
Isointensity change on MRI	5/138	VAS at third month	18.8±27.4	
T1 changes at sixth month follow up				
Diffuse low signal change on MRI	55	VAS at sixth month	30.5±27.7	<.01
Confined low signal change on MRI	82	VAS at sixth month	17.9±22.6	
Isointensity change on MRI	16	VAS at sixth month	12.6±19.7	

There are no previous data regarding the association between MRI signal changes and VAS scores of back pain. Signal changes in the vertebral body on MRI may also represent hematoma and inflammation adjacent to the disrupted trabeculae and cortex in the acute or subacute phase of OVFs [18,20,21]. Areas of low signal changes might be related to bone damage, such as bone bruising or trabecular fracture. Meyers et al. described fractures as having intramedullary lines of very low signal intensity extending to the intercortical margin on T1WI [22]. These lines are frequently surrounded by larger irregular zones of marrow abnormalities, characterized by a slightly decreased signal intensity on T1WI and cortex in the acute or subacute phase [19–21].

According to the Takahashi classification [7] (Figure 3) used in our study, diffuse low intensity signal changes were seen at the time of enrollment and at the 1-, 3- and 6-month follow-ups. They reported that the frequency of diffuse low signal changes on T2WI were much lower than those on T1WI at enrollment and at the first month follow-up [23]. In this study as well, we found a much higher incidence of diffuse low signal changes on T1MRI than on T2MRI at enrollment and the first month follow-up. High signal changes on T2-weighted MRI reportedly have a high sensitivity and specificity for predicting delayed union at all time points [16]. Therefore, in the current study, we investigated the correlation between T2-weighted MRI signal changes after

Table 3  
Correlation between T2WI and VAS scores of back pain

Parameters	Number of patients	VAS score	Mean + SD of VAS score	p value
T2 changes at first visit				
Diffuse low signal change on MRI	10	VAS at first visit	67.9±19.7	.83
Confined low signal change on MRI	90	VAS at first visit	71.3±21.0	
Isointensity change on MRI	22	VAS at first visit	73.0±17.2	
High signal change on MRI	31	VAS at first visit	74.0±20.9	
T2 changes at first month follow up				
Diffuse low signal change on MRI	24	VAS at first month	40.1±24.9	.83
Confined low signal change on MRI	81	VAS at first month	36.9±23.0	
Isointensity change on MRI	5	VAS at first month	45.0±22.0	
High signal change on MRI	37	VAS at first month	40.0±25.8	
T2 changes at third month follow up				
Diffuse low signal change on MRI	14	VAS at third month	26.5±22.9	.02
Confined low signal change on MRI	78	VAS at third month	24.2±23.3	
Isointensity change on MRI	15	VAS at third month	19.9±19.0	
High signal change on MRI	31	VAS at third month	39.5±28.5	
T2 changes at sixth month follow up				
Diffuse low signal change on MRI	7	VAS at sixth month	26.1±25.1	<.01
Confined low signal change on MRI	80	VAS at sixth month	21.1±23.2	
Isointensity change on MRI	40	VAS at sixth month	13.8±21.4	
High signal change on MRI	26	VAS at sixth month	35.6±30.5	

Table 4  
Correlation between back pain and compression ratios/angular motion

	Anterior compression ratio		Posterior compression ratio		Angular motion	
	$\beta$	p value	$\beta$	p value	$\beta$	p value
At injury	0.77	<.01	0.82	<.01	1.12	.11
First month	0.14	.25	0.33	.03	1.13	.06
Third month	0.22	.08	0.27	.08	1.77	<.01
Sixth month	0.11	.12	0.21	.11	2.02	<.01

The multiple linear regression model was adjusted for age, sex, old OVF, analgesic usage, and walking time per day (minutes).

OVF and the VAS scores of back pain. We found diffuse low, confined low, isointensity, and high intensity signal changes on T2 MRI in all our patients at enrollment, and at the first, third, and sixth month follow-ups. However, the correlation between T2 MRI signal changes and VAS scores of back pain were significant at only the third and sixth month follow-up. Also, T2 high signal changes at the time of injury was a predictive factor for residual back pain at the sixth month follow-up. However, the incidence of diffuse low signal changes on T1 MRI was higher than that of diffuse low signal changes on T2WI at the sixth month follow-up on back pain VAS scores, which implies that T1 diffuse low signal changes may represent bone edema rather than a trabecular fracture. In the current study, we also found on T1WI that diffuse low signal changes were seen in patients with a high back pain VAS score at all time points.

In the current study, X-rays demonstrated that anterior compression ratio, posterior compression ratio, and angular motion were different between enrollment and at the first, third, and sixth month follow ups. In addition, the presence of ongoing angular motion of the fractured vertebra resulted in nonunion after the OVF [13]. These findings suggest that it is important to check for angular motion using weight

bearing (supine vs upright) X-rays in patients with persistent severe back pain after acute OVF and at the sixth month follow-up. Traditionally, radiographic imaging is the first step in the evaluation of painful spinal disorders. In the present study, anterior compression ratio, posterior compression ratio, and angular motion had a significant correlation with back pain VAS scores in the acute phase. In the acute phase, deformity of the vertebral body is not obvious on X-rays in some cases. Dull myofascial pain may persist throughout the par spinal region secondary to sustained positive balance even after the acute pain has subsided. For a few months after the occurrence of pain, deformation of the vertebral body tends to accelerate and there is a significant correlation of the posterior compression ratio and angular motion with back pain VAS scores at the first month follow-up. Anterior compression angle was changed from acute phase 11.2 mm to 14.4 mm in 6 months follow-up. Dynamic (flexion vs extension) X-rays are also particularly important in the diagnosis of intravertebral clefts [24,25]. Further, segmental angular motion is important in terms of the association between back pain and neurologic deficits [8]. In our series, angular motion correlated significantly with back pain VAS scores at all the follow-up time points (at enrollment, first, third, and sixth months).

Table 5  
Odds ratios of factors at enrollment related to back pain (VAS>40 mm) at the 6-month follow-up

Parameters	Odds ratio	95% CI	p value
Age 65–75 y	ref		
Age>75 y	1.98	0.34 11.44	.45
Age>85 y	1.44	0.26 8.05	.68
Sex (male)	0.71	0.22 2.28	.56
T1 confined low or isointensity	Ref		
T1 diffuse low signal	1.06	0.43 2.63	.90
T2 confined low or isointensity	Ref		
T2 high signal	3.96	1.50 10.48	.01
T2 diffuse low signal	2.56	0.54 12.03	.24
Thoracic spine	ref		
Thoracolumbar spine	0.68	0.20 2.30	.53
Lumbar spine	1.24	0.30 5.10	.76
Posterior wall injury (present)	2.31	0.91 5.82	.08
Old OVF (present)	2.43	1.01 5.89	.04
Walking time per day (per minute)	1.00	0.98 1.01	.45

The multiple logistic regression model was adjusted for age, sex, old OVF, analgesic usage, and walking time per day (minutes).

## Limitations

This study has several limitations. First, the current study compared MRI and X-ray findings with VAS scores of back pain in Japanese subjects, and hence, the results might not be generalizable to all populations. Second, 65 of our patients were lost to follow-up for unknown reasons. A potential reason for this could be that patients whose symptoms improved were unlikely to visit the hospital. We evaluated the VAS of back pain, levels of fractures, height and age of patients between the patients who lost follow-up and who completed 6 months follow-up and there was no significant differences between groups. Third, this study used different MRI scanners with different technicians in different institutions. In nine of the hospitals, the MRIs were of the same quality, and in two hospitals they were of different quality. Fourth, we used a simple MRI classification of OVFs in this study. However, the results showed high reliability and the weighted kappa showed excellent inter-rater

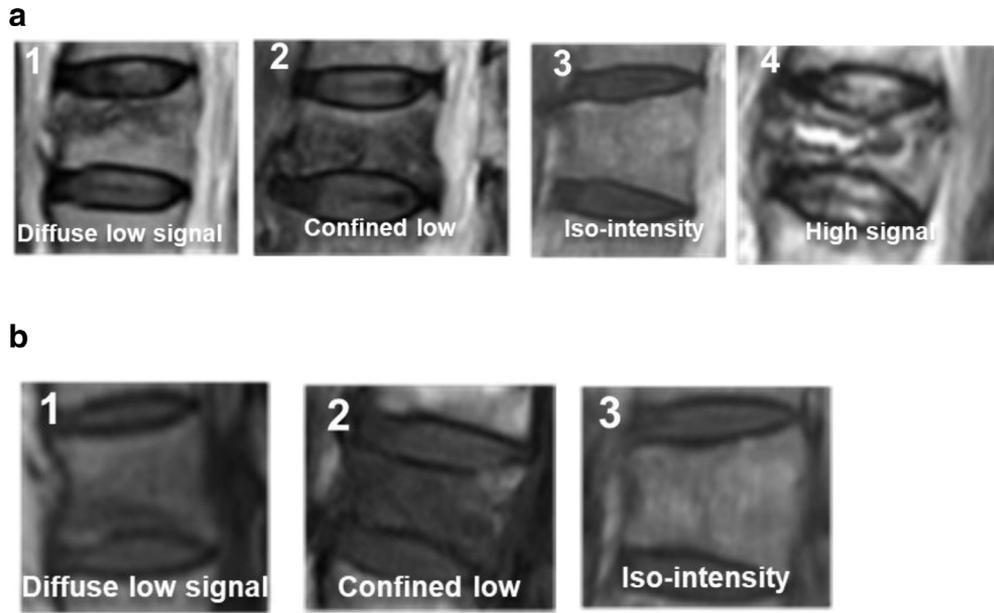

Fig. 3. MRI findings: a simple classification of OVF.

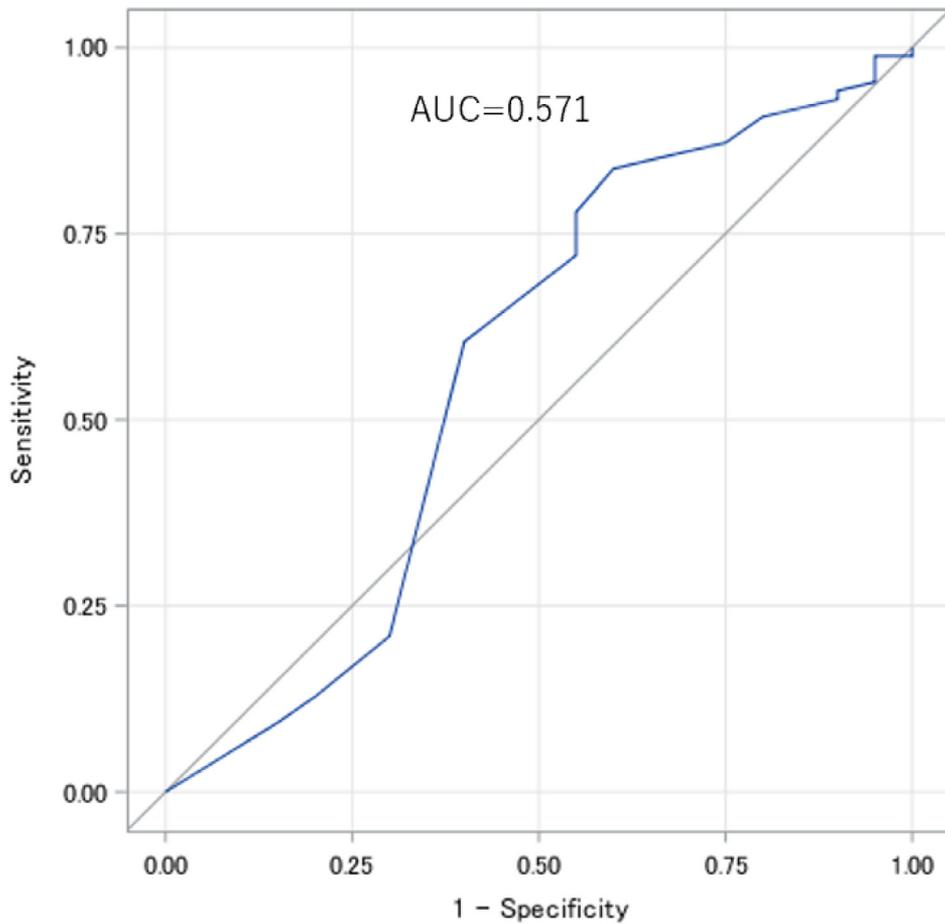

Fig. 4. Area under curve (AUC) of vertebral angular motion for persistent back pain at 6-month follow-up is 0.571.

and intra-rater agreement on both T1WI (0.844 and 0.907, respectively) and T2WI (0.712 and 0.731, respectively) [7]. Finally, we could not evaluate the degree of back pain before the fracture and its influence on the results of this study.

## Conclusion

The present study demonstrated the radiological factors associated with back pain after an OVF and investigated the association between VAS scores of back pain and the radiological findings (MRI and plain X-rays). The presence of T2 high signal changes at third and sixth months follow-up was related to current back pain. X-ray evaluation showed that angular motion was changed at all follow-up time points and there was a significant correlation between angular motion and VAS scores of back pain at all time points. In addition, T2 high signal changes in acute phase and old vertebral fractures were independent risk factors for residual back pain. Surgical intervention or other conservative treatments should be considered in these cases.

## References

- [1] Bessette L, Ste-Marie L-G, Jean S, Shawn Davison K, Beaulieu M, Baranci M, et al. Recognizing osteoporosis and its consequences in Quebec (ROCQ): Background, rationale, and methods of an anti-fracture patient health-management programme. *Contemp Clin Trials* 2008;29:194–210.
- [2] Mears SC, Kates SL. A guide to improving the care of patients with fragility fractures, edition 2. *Geriatr Orthop Surg Rehabil* 2015;6:58–120.
- [3] Varacallo MA, Fox EJ, Paul EM, Hassenbein SE, Warlow PM. Patients' response toward an automated orthopedic osteoporosis intervention program. *Geriatr Orthop Surg Rehabil* 2013;4:89–98.
- [4] Diab DL, Watts NB. Diagnosis and treatment of osteoporosis in older adults. *Endocrinol Metab Clin North Am* 2013;42:305–17.
- [5] Friedlaender GE. The role of the orthopaedic surgeon in minimizing mortality and morbidity associated with fragility fractures. *J Am Acad Orthop Surg* 2010;18:515.
- [6] Toshitaka NAKAMURA. Low back pain accompanying osteoporosis. *Japan Med Assoc* 2003;10:46.
- [7] Takahashi S, Hoshino M, Takayama K, Iseki K, Sasaoka R, Tsujio T, et al. Time course of osteoporotic vertebral fractures by magnetic resonance imaging using a simple classification: a multicenter prospective cohort study. *Osteoporos Int* 2016;28:473–82. 3737-x.
- [8] Hoshino M, Nakamura H, Terai H, Tsujio T, Nabeta M, Namikawa T, et al. Factors affecting neurological deficits and intractable back pain in patients with insufficient bone union following osteoporotic vertebral fracture. *Eur Spine J* 2009;18:1279–86.
- [9] Krege JH, Siminoski K, Adachi JD, Misurski DA, Chen P. A simple method for determining the probability a new vertebral fracture is present in postmenopausal women with osteoporosis. *Osteoporos Int* 2006;17:379–86.
- [10] Lenchik L, Rogers LF, Delmas PD, Genant HK. Diagnosis of osteoporotic vertebral fractures: importance of recognition and description by radiologists. *AJR Am J Roentgenol* 2004;183:949–58.
- [11] Toyone T, Toyone T, Tanaka T, Wada Y, Kamikawa K, Ito M, et al. Changes in vertebral wedging rate between supine and standing position and its association with back pain: a prospective study in patients with osteoporotic vertebral compression fractures. *Spine* 2006;31:2963–6.
- [12] Fang X, Yu F, Fu S, Song H. Intravertebral clefts in osteoporotic compression fractures of the spine: incidence, characteristics, and therapeutic efficacy. *Int J Clin Exp Med* 2015;8:16960–8.
- [13] Toyoda H, Takahashi S, Hoshino M, Takayama K, Iseki K, Sasaoka R, et al. Characterizing the course of back pain after osteoporotic vertebral fracture: a hierarchical cluster analysis of a prospective cohort study. *Arch Osteoporos* 2017;12:82.
- [14] Clark EM, Cummings SR, Schousboe JT. Spinal radiographs in those with back pain—when are they appropriate to diagnose vertebral fractures? *Osteoporos Int* 2017; 2293–7.
- [15] Black DM, Cummings SR, Karpf DB, Cauley JA, Thompson DE, Nevitt MC, et al. Randomised trial of effect of alendronate on risk of fracture in women with existing vertebral fractures. *Fracture Intervention Trial Research Group. Lancet* 1996;348:1535–41.
- [16] Tsujio T, Nakamura H, Terai H, Hoshino M, Namikawa T, Matsumura A, et al. Characteristic radiographic or magnetic resonance images of fresh osteoporotic vertebral fractures predicting potential risk for non-union: a prospective multicenter study. *Spine* 2011;36:1229–35.
- [17] Cho T, Matsuda M, Sakurai M. MRI findings on healing process of vertebral fracture in osteoporosis. *J Orthop Sci* 1996;1:16–33.
- [18] Kanchiku T, Taguchi T, Kawai S. Magnetic resonance imaging diagnosis and new classification of the osteoporotic vertebral fracture. *J Orthop Sci* 2003;8:463–6.
- [19] Oner FC, Ramos LM, Simmermacher RK, Kingma PT, Diekerhof CH, Dhert WJ, et al. Classification of thoracic and lumbar spine fractures: problems of reproducibility A study of 53 patients using CT and MRI. *Eur Spine J* 2002;11:235–45.
- [20] Smith SR, Williams CE, Davies JM, Edwards RH. Bone marrow disorders: characterization with quantitative MR imaging. *Radiology* 1989;172:805–10.
- [21] Vogler JB, Murphy WA. Bone marrow imaging. *Radiology* 1988;168:679–93.
- [22] Meyers SP, Wiener SN. Magnetic resonance imaging features of fractures using the short tau inversion recovery (STIR) sequence: correlation with radiographic findings. *Skeletal Radiol* 1991;20:499–507.
- [23] Takahashi S, Hoshino M, Takayama K, Iseki K, Sasaoka R, Tsujio T, et al. Predicting delayed union in osteoporotic vertebral fractures with consecutive magnetic resonance imaging in the acute phase: a multicenter cohort study. *Osteoporos Int* 2016;27:3567–75.
- [24] Hasegawa K, Homma T, Uchiyama S, Takahashi H. Vertebral pseudarthrosis in the osteoporotic spine. *Spine* 1998;23:2201–6.
- [25] McKiernan F, Jensen R, Faciszewski T. The dynamic mobility of vertebral compression fractures. *J Bone Miner Res* 2003;18:24–9.