



Arthroscopic Double-Pulley Remplissage Using a 2-Portal Technique for Hill-Sachs Lesions in Recurrent Anterior Shoulder Instability

Moyukh O. Chakrabarti, M.B.B.S., James Gwosdz, M.D., Alexander Rosinski, M.S.,
Alvarho J. Guzman, B.A., Patrick J. McGahan, M.D., and James L. Chen, M.D., M.P.H.

Abstract: Hill-Sachs lesions of the humeral head are associated with recurrent anterior shoulder instability. Arthroscopic double-pulley remplissage has emerged as the leading alternative to the open Latarjet procedure to address recurrent shoulder instability with comparable recurrence rates and favorable complication rates. This Technical Note describes our adaptation of the double-pulley remplissage technique by using 2 portals, with the anterior portal used as the viewing portal and suture passage through the posterior portal. This technique eliminates the need for a lateral percutaneous portal, consequently minimizing operative time and postoperative morbidity. Furthermore, using the anterior portal as the viewing portal allows for direct visualization of the reduction of the infraspinatus into the Hill-Sachs defect. The drawback of this technique is that there is no view of the subacromial space during knot tying.

Historically, the Hill-Sachs lesion was described by Hill and Sachs¹ in 1940. However, as early as 1861, Flower described the presence of a groove on the articular head posterior to the greater tuberosity, and multiple case reports between 1880 and 1900 described this as a “typical defect.”¹ A contemporary, Bankart,² published his article on the pathology and treatment of recurrent shoulder dislocation in 1938, in which he identified detachment of the glenoid ligament from the anterior margin of the glenoid cavity as the primary pathology and described his repair technique. At that time, neither Hill, Sachs, nor Bankart himself recognized the significance of what is now known as the Hill-Sachs lesion. It was realized later, in 2000, when

Burkhart and De Beer³ reported their now oft-quoted 67% and 4% recurrence rates in patients with and without bony defects, respectively, after arthroscopic Bankart repair. They concluded that patients with recurrent dislocations and structural bone deficiency would instead benefit from open surgery.³

Numerous surgical techniques attempting to repair the Hill-Sachs defect have been discussed in the literature. These include osteochondral grafts, humeral head osteotomy, anterior capsule plication, and humeroplasty.⁴⁻⁷ Although these techniques do achieve acceptable results, they are open procedures and are associated with complications such as implant malfunction, nonunion, and glenohumeral osteoarthritis.⁸⁻¹⁰

In 2004, Wolf and Pollack described their remplissage technique for engaging Hill-Sachs lesions, in which arthroscopic capsulotenodesis of the posterior capsule and infraspinatus tendon is performed to fill the Hill-Sachs defect.¹¹ In 2009, Koo and Burkhart¹² published their variation of the arthroscopic remplissage technique, detailing their use of a double-pulley remplissage. In 2014, Wolf and Arianjam¹³ published their case series on arthroscopic remplissage outcomes, reporting a 4.4% recurrence rate over a period of 10 years. Multiple technique articles on arthroscopic remplissage have since been published, including a previous article from the senior author (J.L.C.) describing a knotless adaptation of the remplissage

From *Advanced Orthopaedics and Sports Medicine*, San Francisco, California, U.S.A.

The authors report the following potential conflicts of interest or sources of funding: J.L.C. receives personal fees from Arthrex. Full ICMJE author disclosure forms are available for this article online, as [supplementary material](#).

Received December 20, 2018; accepted January 25, 2019.

Address correspondence to Moyukh O. Chakrabarti, M.B.B.S., *Advanced Orthopaedics and Sports Medicine*, 450 Sutter St, Ste 400, San Francisco, CA 94108, U.S.A. E-mail: moyukh.o.chakrabarti@gmail.com

© 2019 by the Arthroscopy Association of North America. Published by Elsevier. This is an open access article under the CC BY-NC-ND license (<http://creativecommons.org/licenses/by-nc-nd/4.0/>).

2212-6287/181551

<https://doi.org/10.1016/j.eats.2019.01.013>

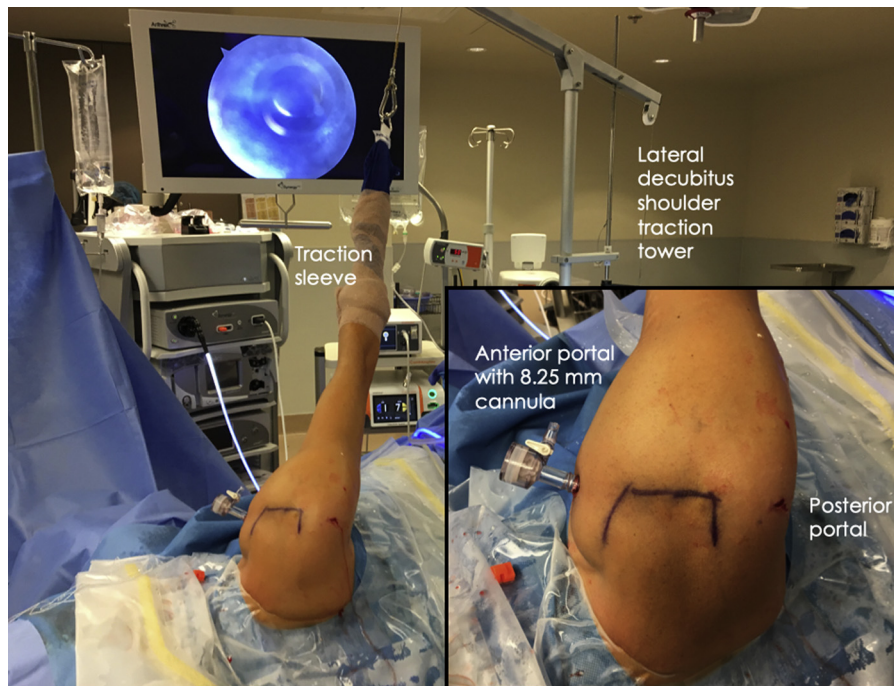

Fig 1. The patient is in the left lateral position using a lateral wedge. Ten pounds of skeletal traction is applied to the right arm through a traction sleeve and a lateral decubitus traction tower. The anterior portal contains an 8.25-mm cannula and is used as the primary working portal to repair the Bankart lesion and as the viewing portal for the remplissage.

double-pulley technique.¹⁴⁻¹⁹ The technique described here differs from other techniques in that only 2 portals are used without the need for percutaneous access and that the double-pulley remplissage is completed without direct visualization of knot tying.

Surgical Technique

Patient Positioning

The patient is placed supine on a standard operative table and anesthetized using general anesthesia. The patient is repositioned into the lateral decubitus

position, and all bony prominences are cushioned. The shoulder is positioned using a Lateral Decubitus Shoulder Traction Tower (Arthrex) (Fig 1). The operative shoulder is prepared with preoperative skin preparation solution, and the patient is then draped in the usual sterile fashion.

Arthroscopic Portal Placement

Anatomic landmarks are identified and marked. A standard posterior portal is created for initial

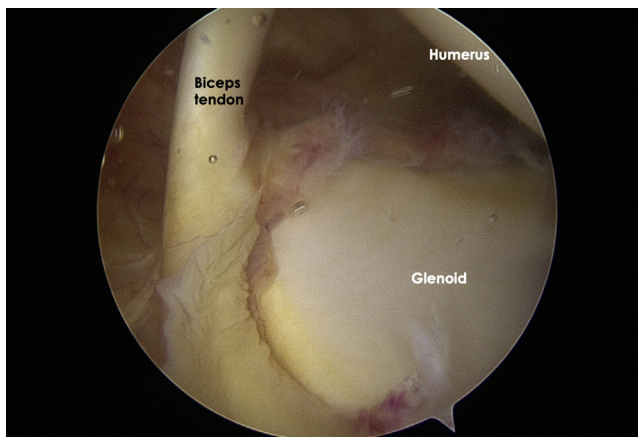

Fig 2. Arthroscopic view from the posterior portal in the right glenohumeral joint showing an intact biceps tendon, as well as healthy glenoid and humeral head articular cartilage. A SLAP tear is also evident.

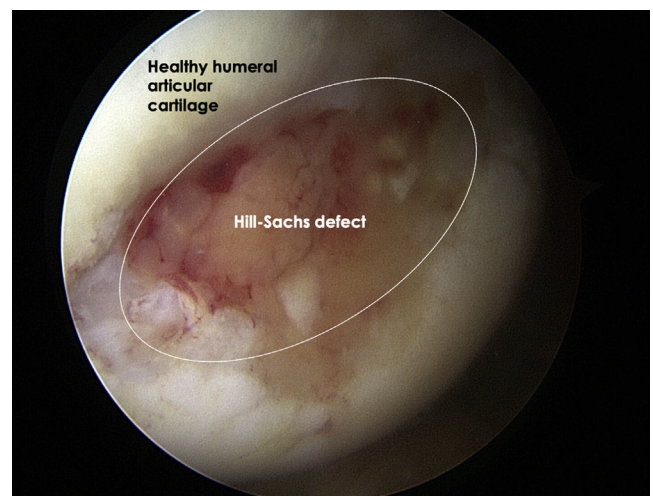

Fig 3. Arthroscopic view from the posterior portal with the right arm in external rotation showing a 3-cm Hill-Sachs defect on the posterior humeral head surrounded by healthy humeral head articular cartilage.

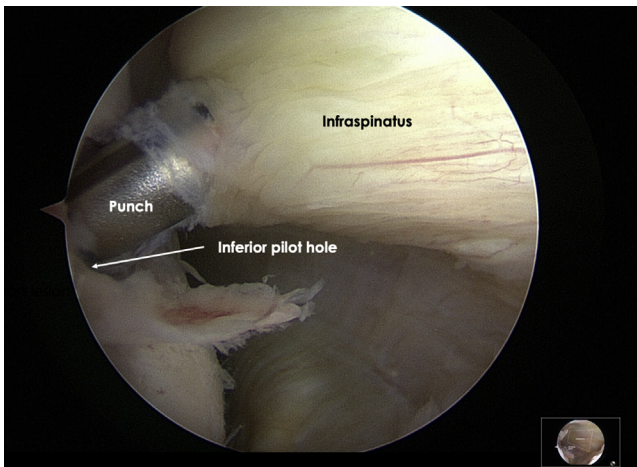

Fig 4. Arthroscopic view from the anterior portal in the right shoulder showing a bone punch inserted through the posterior portal and infraspinatus. The punch is tapped into the inferior portion of the Hill-Sachs defect to create a pilot hole for a 5.5-mm Corkscrew (Arthrex).

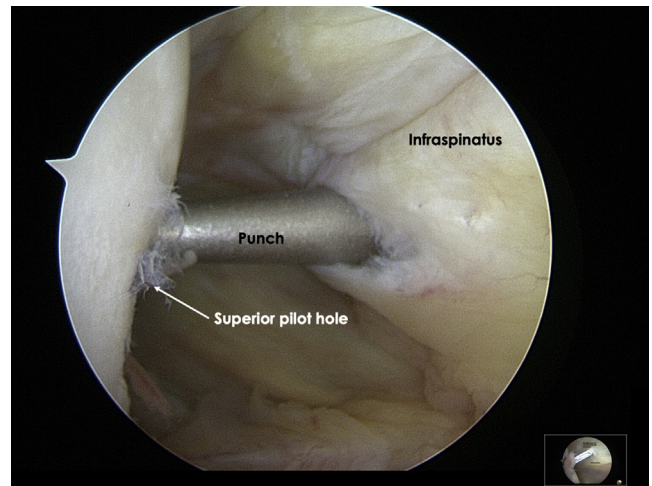

Fig 6. Arthroscopic view from the anterior portal in the right shoulder showing a bone punch inserted through the posterior portal and infraspinatus. The punch is tapped into the superior portion of the Hill-Sachs defect to create a pilot hole for a 5.5-mm Corkscrew.

intra-articular visualization using a No. 11 blade to make a vertical incision. The glenohumeral joint is entered using a blunt trocar and arthroscope sheath. Diagnostic arthroscopy is performed (Fig 2). The anterior viewing portal is localized through an outside-in technique. Another vertical incision is made, followed by placement of an 8.25-mm cannula.

Remplissage

Viewing from the posterior portal, the surgeon identifies the Hill-Sachs lesion (Fig 3, Video 1). The soft tissue

is debrided using a No. 4-0 shaver. The arthroscope is then moved to the anterior portal. A punch is passed through the posterior portal and used to create a pilot hole within the Hill-Sachs lesion (Fig 4). A double-loaded 5.5-mm BioComposite anchor (Arthrex) is screwed into the Hill-Sachs lesion, perpendicular to the surface (Fig 5). A second suture anchor is implanted in similar fashion (Figs 6 and 7), resulting in an inferior-superior configuration of the anchors, which are spaced evenly within the lesion. Both sets of sutures exit through the posterior portal. After suture anchor placement, attention is turned to the repair of any existing Bankart and/or SLAP lesions (Figs 8 and 9). The placement of remplissage

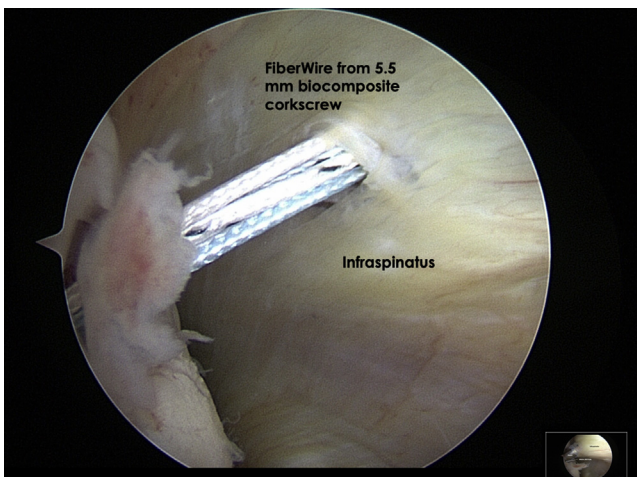

Fig 5. Arthroscopic view from the anterior portal in the right shoulder showing FiberWire (Arthrex) coming from the 5.5-mm Corkscrew, which was inserted into a pilot hole in the inferior portion of the Hill-Sachs defect. The FiberWire courses through the infraspinatus and exits through the posterior portal. This is the inferior pulley in the double-pulley system.

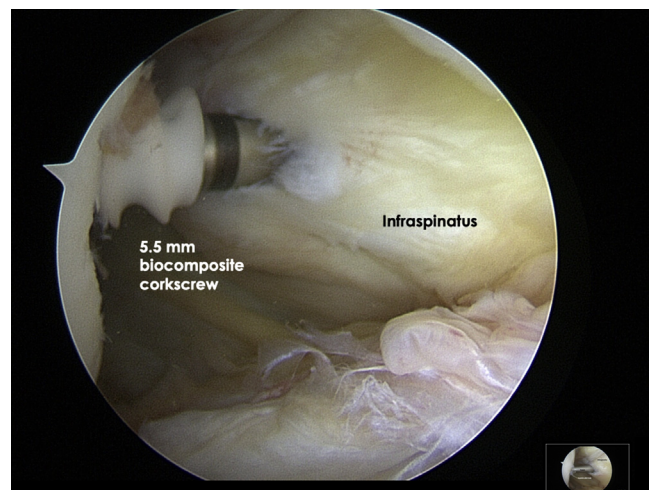

Fig 7. Arthroscopic view from the anterior portal in the right shoulder showing a 5.5-mm Corkscrew and driver inserted through the posterior portal. The screw is placed into a pilot hole in the superior portion of the Hill-Sachs defect.

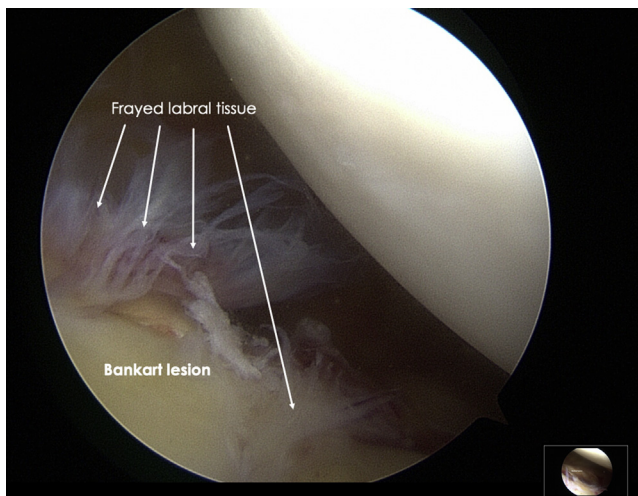

Fig 8. Arthroscopic view from the posterior portal in the right shoulder. The anterior-inferior labrum is torn and frayed, which is known as a Bankart lesion.

anchors is completed first to avoid disruption of the labral repair. After labral repair, attention is returned to completing the remplissage.

Outside of the shoulder, the double pulley is created by tying 1 suture from each anchor together to create an “air knot.” The sutures are cut above the knot, leaving 2 free suture ends untied (1 from each anchor). When these free ends are pulled simultaneously, the eyelets in the 2 anchors function as 2 pulleys (**Fig 10**), and the tied ends reduce the infraspinatus (**Fig 11**) and posterior capsule into the Hill-Sachs lesion. The reduction is tensioned and secured by a surgeon’s knot through the use of a knot pusher (**Fig 12**). Excess suture is cut, completing the double-pulley remplissage. The

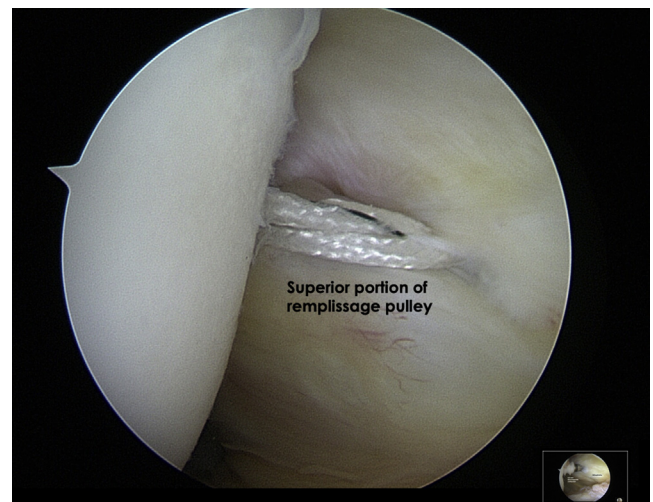

Fig 10. Arthroscopic view from the anterior portal in the right shoulder showing FiberWire coming from a 5.5-mm Corkscrew, which was inserted into the superior portion of the Hill-Sachs defect. The FiberWire courses through the infraspinatus and exits through the posterior portal. This is the superior pulley in the double-pulley system.

camera is placed in the subacromial space through the posterior portal for a final view (**Fig 13**).

This technique differs from other variations of the double-pulley technique in that the suture ends are passed and tied through the posterior portal, eliminating the need for an additional portal to view the subacromial space. In addition, this 2-portal technique allows for direct visualization of the Hill-Sachs defect being “filled” by the infraspinatus without the need to view the subacromial space during knot tying.

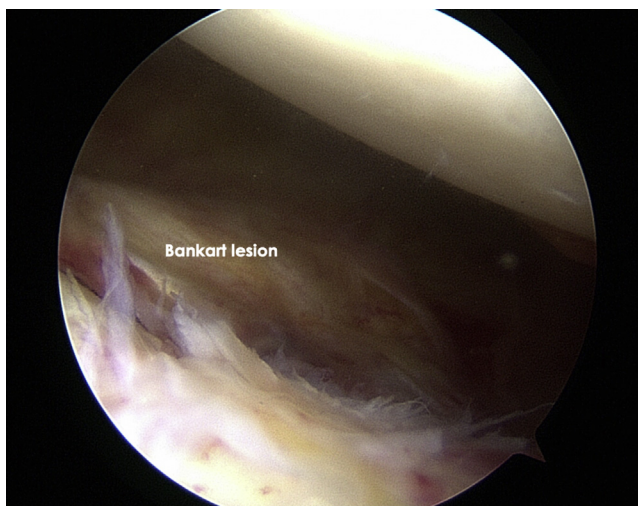

Fig 9. Arthroscopic view from the posterior portal in the right shoulder. The anterior-inferior labrum is torn, showing a Bankart lesion. The flattening of the anterior-inferior glenoid should be noted.

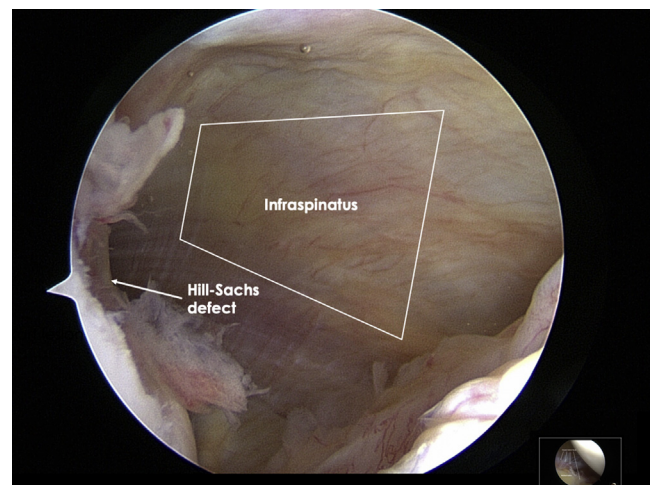

Fig 11. Arthroscopic view from the anterior portal in the right shoulder showing a portion of the Hill-Sachs defect. The articular side of the infraspinatus is also well visualized from this position.

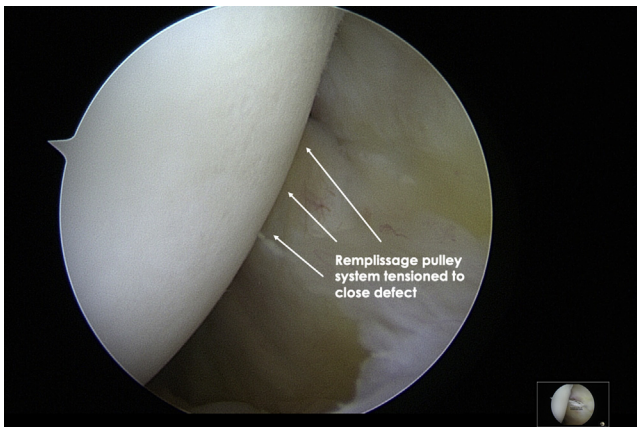

Fig 12. Arthroscopic view from the anterior portal in the right shoulder showing the result of the double-pulley system when tensioned and tied down. The superior portion of the Hill-Sachs lesion is completely covered with the capsular tissue from the articular side of the infraspinatus.

Postoperative Care

Postoperatively, the shoulder is stabilized with an immobilizer sling for 6 weeks. The goal during these 6 weeks is to avoid elevation and lifting with the operative limb. Scapular isokinetic and pendulum exercises are performed in physical therapy. From 6 weeks postoperatively onward, sling use is discontinued and the patient begins strengthening physical therapy. Advantages and disadvantages of the technique are shown in [Table 1](#), and pearls and pitfalls are presented in [Table 2](#).

Discussion

In their 2000 article, Burkhart and De Beer³ reported that arthroscopic Bankart repair patients with bony defects were at a greater risk of recurrent dislocation. This has been echoed in subsequent studies.²⁰⁻²⁴

Currently, arthroscopic Bankart repair and the open Latarjet procedure are the preferred surgical techniques when addressing recurrent shoulder dislocation. Several studies have suggested that arthroscopic Bankart repair with remplissage has a comparable recurrent dislocation rate to that of the Latarjet procedure, whereas others have reported higher recurrence rates in patients who have undergone remplissage.²⁵⁻²⁷ Several meta-analyses examining patient outcomes after Bankart repair with remplissage exist in the literature. Buza et al.²⁸ conducted a review of 6 studies and found recurrence and complication rates of 5.4% and 0.6%, respectively. In their meta-analysis of 22 studies, Liu et al.²⁰ reported a recurrence rate of 4.7%. These studies support remplissage as an alternative to the Latarjet procedure with comparable recurrence rates and a favorable complication rate. In contrast, a recent cohort study by Yang et al.²⁵ compared patient outcomes of Bankart repair with remplissage versus the Latarjet procedure and found that the remplissage group had higher postoperative pain scores and less internal rotation in abduction (40.9° vs 53.2°) whereas the Latarjet group had a higher complication rate (12.1% vs 1.0%).

There is equipoise in the literature as to whether remplissage reduces postoperative range of motion. Deutsch and Kroll²⁹ were among the first authors to publish a case report showing loss of external rotation (ER) after arthroscopic remplissage. Whereas some larger studies have reported losses in ER after remplissage, others have reported no statistically significant difference.^{20,28-33} Remplissage continues to have comparable return-to-sport rates to the open Latarjet procedure; however, some concern exists for throwing athletes.³⁴⁻³⁶ In their 2016 case series, Garcia et al.³⁶ reported that 65.5% of their patients had difficulty throwing and 58.6% felt "they could not

Fig 13. Extra-articular arthroscopic view from the posterior portal in the right shoulder showing the tied knot over the infraspinatus muscle that completes the double-pulley system. When cinched down and tied, the infraspinatus and underlying capsular tissue reduce securely into the Hill-Sachs defect, completing the remplissage repair.

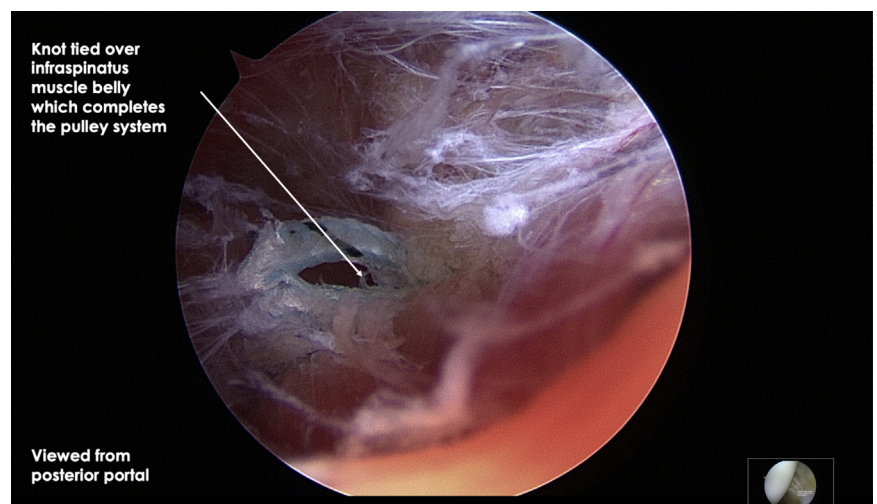

Table 1. Advantages and Disadvantages of 2-Portal Remplissage Technique

Advantages	Disadvantages
Requires fewer portals	Can be technically challenging
Reduces operative time	Cannot visualize knots as they are tied
Eliminates need for percutaneous access	
Allows visualization of infraspinatus reduction	

normally wind up throwing a ball.” However, Garcia et al. also noted a statistically insignificant reduction in ER (-5.3°). This finding highlights a potential pitfall in analyzing remplissage outcomes: Statistically insignificant reductions in range of motion may still be clinically significant to the patient, particularly the elite athlete.

Another potential concern regarding remplissage is postoperative pain. A number of studies have commented that remplissage patients have higher postoperative pain scores.^{26,32,36,37} In their cohort study, Nourissat et al.³² found that a third of patients had persistent posterosuperior pain. They provided 2 possible explanations: (1) The pain is related to partial healing of the infraspinatus tendon, and (2) impingement between the posterior labrum and the footprint of the rotator cuff could be a contributing factor. Lädermann et al.³⁸ conducted a cadaveric study of remplissage, discovering that the procedure is a capsulomyodesis of the infraspinatus and teres minor rather than a capsulotenodesis of the infraspinatus. They believe that muscular damage from the capsulomyodesis contributes to the persistent pain that some remplissage patients experience.

Compared with the Latarjet procedure, arthroscopic Bankart repair with remplissage is less technically demanding and reduces the likelihood of complications. This Technical Note describes a double-pulley remplissage using a 2-portal technique. Previously, the senior author described his knotless adaptation of the remplissage, modifying the double-pulley technique of Koo and Burkhart¹² by eliminating knot tying.¹⁹ Using

the anterior portal as the viewing portal allows for sutures to be passed through the posterior portal, eliminating the need for lateral percutaneous access. In addition, it allows for visualization of the infraspinatus being reduced to the Hill-Sachs defect. The cost of this technique is the inability to visualize the knots as they are tied. In experienced hands, reducing the number of portals and percutaneous access points minimizes operative time and confers theoretical reductions in postoperative morbidity.

References

- Hill HA, Sachs MD. The grooved defect of the humeral head. *Radiology* 1940;35:690-700.
- Bankart ASB. The pathology and treatment of recurrent dislocation of the shoulder-joint. *Br J Surg* 1938;26:23.
- Burkhart SS, De Beer JF. Traumatic glenohumeral bone defects and their relationship to failure of arthroscopic Bankart repairs: Significance of the inverted-pear glenoid and the humeral engaging Hill-Sachs lesion. *Arthroscopy* 2000;16:677-694.
- Chapovsky F, Kelly JD IV. Osteochondral allograft transplantation for treatment of glenohumeral instability. *Arthroscopy* 2005;21:1007.
- Yagishita K, Thomas BJ. Use of allograft for large Hill-Sachs lesion associated with anterior glenohumeral dislocation. A case report. *Injury* 2002;33:791-794.
- Kazel MD, Sekiya JK, Greene JA, Bruker CT. Percutaneous correction (humeroplasty) of humeral head defects (Hill-Sachs) associated with anterior shoulder instability: A cadaveric study. *Arthroscopy* 2005;21:1473-1478.
- Armitage MS, Faber KJ, Drosdowech DS, Litchfield RB, Athwal GS. Humeral head bone defects: Remplissage, allograft, and arthroplasty. *Orthop Clin North Am* 2010;41:417-425.
- Bigliani LU, Weinstein DM, Glasgow MT, Pollock RG, Flatow EL. Glenohumeral arthroplasty for arthritis after instability surgery. *J Shoulder Elbow Surg* 1995;4:87-94.
- Green A, Norris TR. Shoulder arthroplasty for advanced glenohumeral arthritis after anterior instability repair. *J Shoulder Elbow Surg* 2001;10:539-545.
- Flatow EL, Miniaci A, Evans PJ, Simonian PT, Warren RF. Instability of the shoulder: Complex problems and failed repairs: Part II. Failed repairs. *Instr Course Lect* 1998;47:113-125.
- Purchase RJ, Wolf EM, Hobgood ER, Pollock ME, Smalley CC. Hill-Sachs "remplissage": An arthroscopic solution for the engaging Hill-Sachs lesion. *Arthroscopy* 2008;24:723-726.
- Koo SS, Burkhart SS. Arthroscopic double-pulley remplissage technique for engaging Hill-Sachs lesions in anterior shoulder instability repairs. *Arthroscopy* 2009;25:1343-1348.
- Wolf EM, Arianjam A. Hill-Sachs remplissage, an arthroscopic solution for the engaging Hill-Sachs lesion: 2- to 10-year follow-up and incidence of recurrence. *J Shoulder Elbow Surg* 2014;23:814-820.
- Ratner DA, Roger JP, Tokish JM. Use of a knotless suture anchor to perform double-pulley capsulotenodesis of infraspinatus. *Arthrosc Tech* 2018;7:e485-e490.

Table 2. Pearls and Pitfalls of 2-Portal Remplissage Technique

Pearls	Pitfalls
The remplissage anchors should be spaced appropriately within the lesion to ensure proper coverage when reducing the infraspinatus.	Improper portal placement can make placing anchors challenging.
The remplissage anchors should be placed first to prevent disruption of labral repairs.	Poor suture management can lead to the suture ends from the same anchor being tied.

15. Alexander TC, Beicker C, Tokish JM. Arthroscopic remplissage for moderate-size Hill-Sachs lesion. *Arthrosc Tech* 2016;5:e975-e979.
16. Consigliere P, Morrissey N, Imam M, Narvani AA. The tripod-pulley technique for arthroscopic remplissage in engaging Hill-Sachs lesions. *Arthrosc Tech* 2017;6:e1675-e1684.
17. Camp CL, Dahm DL, Krych AJ. Arthroscopic remplissage for engaging Hill-Sachs lesions in patients with anterior shoulder instability. *Arthrosc Tech* 2015;4:e499-e502.
18. Lavender CD, Hanzlik SR, Pearson SE, Caldwell PE. Arthroscopic reverse remplissage for posterior instability. *Arthrosc Tech* 2016;5:e43-e47.
19. Woodall BM, Elena N, Paborji D, et al. Arthroscopic remplissage using a double-pulley system for Hill-Sachs lesions for recurrent shoulder instability. *Arthrosc Tech* 2018;7:e773-e777.
20. Liu JN, Gowd AK, Garcia GH, Cvetanovich GL, Cabarcas BC, Verma NN. Recurrence rate of instability after remplissage for treatment of traumatic anterior shoulder instability: A systematic review in treatment of subcritical glenoid bone loss. *Arthroscopy* 2018;34:2894-2907.
21. Miyamoto R, Yamamoto A, Shitara H, et al. Clinical outcome of arthroscopic remplissage as augmentation during arthroscopic Bankart repair for recurrent anterior shoulder instability. *Open Orthop J* 2017;10:1268-1276.
22. Gowd AK, Liu JN, Cabarcas BC, et al. Management of recurrent anterior shoulder instability with bipolar bone loss: A systematic review to assess critical bone loss amounts [published online August 27, 2018]. *Am J Sports Med*, <https://doi.org/10.1177/0363546518791555>.
23. Grimberg J, Diop A, Bou Ghosn R, Lanari D, Canonne A, Maurel N. Bankart repair versus Bankart repair plus remplissage: An in vitro biomechanical comparative study. *Knee Surg Sports Traumatol Arthrosc* 2016;24:374-380.
24. Camus D, Domos P, Berard E, Toulemonde J, Mansat P, Bonneville N. Isolated arthroscopic Bankart repair vs. Bankart repair with "remplissage" for anterior shoulder instability with engaging Hill-Sachs lesion: A meta-analysis. *Orthop Traumatol Surg Res* 2018;104:803-809.
25. Yang JS, Mehran N, Mazzocca AD, Pearl ML, Chen VW, Arciero RA. Remplissage versus modified Latarjet for off-track Hill-Sachs lesions with subcritical glenoid bone loss. *Am J Sports Med* 2018;46:1885-1891.
26. Degen RM, Giles JW, Johnson JA, Athwal GS. Remplissage versus Latarjet for engaging Hill-Sachs defects without substantial glenoid bone loss: A biomechanical comparison. *Clin Orthop Relat Res* 2014;472:2363-2371.
27. Choo NS, Yoo JH, Rhee YG. Management of an engaging Hill-Sachs lesion: Arthroscopic remplissage with Bankart repair versus Latarjet procedure. *Knee Surg Sports Traumatol Arthrosc* 2016;24:3793-3800.
28. Buza JA III, Iyengar JJ, Anakwenze OA, Ahmad CS, Levine WN. Arthroscopic Hill-Sachs remplissage: A systematic review. *J Bone Joint Surg Am* 2014;96:549-555.
29. Deutsch AA, Kroll DG. Decreased range of motion following arthroscopic remplissage. *Orthopedics* 2008;31:492.
30. Merolla G, Paladini P, Di Napoli G, Campi F, Porcellini G. Outcomes of arthroscopic Hill-Sachs remplissage and anterior Bankart repair: A retrospective controlled study including ultrasound evaluation of posterior capsulotenodesis and infraspinatus strength assessment. *Am J Sports Med* 2015;43:407-414.
31. Boileau P, O'Shea K, Vargas P, Pinedo M, Old J, Zumstein M. Anatomical and functional results after arthroscopic Hill-Sachs remplissage. *J Bone Joint Surg Am* 2012;94:618-626.
32. Nourissat G, Kilinc AS, Werther JR, Doursounian L. A prospective, comparative, radiological, and clinical study of the influence of the "remplissage" procedure on shoulder range of motion after stabilization by arthroscopic Bankart repair. *Am J Sports Med* 2011;39:2147-2152.
33. Zhu YM, Lu Y, Zhang J, Shen JW, Jiang CY. Arthroscopic Bankart repair combined with remplissage technique for the treatment of anterior shoulder instability with engaging Hill-Sachs lesion: A report of 49 cases with a minimum 2-year follow-up. *Am J Sports Med* 2011;39:1640-1647.
34. Abdul-Rassoul H, Galvin JW, Curry EJ, Simon J, Li X. Return to sport after surgical treatment for anterior shoulder instability: A systematic review [published online June 1, 2018]. *Am J Sports Med*, <https://doi.org/10.1177/0363546518780934>.
35. Ialenti MN, Mulvihill JD, Feinstein M, Zhang AL, Feeley BT. Return to play following shoulder stabilization: A systematic review and meta-analysis. *Orthop J Sports Med* 2017;5. 2325967117726055.
36. Garcia GH, Wu HH, Liu JN, Huffman GR, Kelly JDIV. Outcomes of the remplissage procedure and its effects on return to sports: Average 5-year follow-up. *Am J Sports Med* 2016;44:1124-1130.
37. Yang JS, Mazzocca AD, Arciero RA. Remplissage versus modified Latarjet for off-track Hill-Sachs lesions with subcritical glenoid bone loss. *Orthop J Sports Med* 2017;5(suppl 6). 2325967117S00274.
38. Lädermann A, Arrigoni P, Barth J, et al. Is arthroscopic remplissage a tenodesis or capsulomyodesis? An anatomic study. *Knee Surg Sports Traumatol Arthrosc* 2016;24:573-577.