



Case report

A rare case of nasal biphenotypic sino-nasal sarcoma in a young female

Sheikha M. Alkhudher^{a,*}, Hussein Al Zamel^b, Imtiyaz Nawaz Bhat^c^a Otolaryngology Department in Farwaniya Hospital, Kuwait^b Damascus University, Otolaryngology Department in Farwaniya Hospital, Kuwait^c Otolaryngology Surgeon in Farwaniya Hospital, Kuwait

ARTICLE INFO

Keywords:

Biphenotypic sino-nasal sarcoma(SNS)

Nasal cavity

PAX3

MAML3

ABSTRACT

Introduction: We report a case of sino-nasal sarcoma (SNS) which is a rare malignant tumor that forms in the nasal structure and only a few cases that were reported in the literature.

Case report: The patient was a 35 years old woman. She presented with a history of right nasal obstruction from a couple of months at the time of presentation and recent attacks of epistaxis. Diagnosis of SNS was made after careful history taking, Computed tomography (CT) scan and confirmed by a secondary biopsy histology report that was done in Harvard Medical school. The patient underwent surgery and the mass was excised endoscopically. Her symptoms have improved significantly and after two years follow up there was no recurrence of the tumor.

Discussion and conclusion: In conclusion, Biphenotypic Sino-nasal sarcoma is a very rare and newly diagnosed entity. However, it should be kept in mind while dealing with any suspicious nasal masses in patients especially in females.

1. Introduction

Sinonasal sarcoma (SNS) is a rare malignant tumor that forms in the nasal structures and it primarily affects women. This new form of cancer could pose surgical problems because it can spread throughout the facial structures if not detected early. Researchers at the Mayo Clinic discovered that when the genes PAX3 and MAML3 manage to combine, the result is a chimera that causes biphenotypic sinonasal sarcoma. The current available treatment for this tumor is a possible disfiguring facial surgery. However, new drugs are being manufactured to target this specific tumor [1,2].

The tumor begins in the nasal cavity and has the potential of spreading toward the rest of the face, typically in an outward fashion from each side of the nostrils. The research on this cancer began in 2004, when two Mayo Clinic pathologists noticed unusual tumor sample they were examining. They began collecting more data on the cancer in 2009 after they had seen more cases. By 2012 they published their discovery on biphenotypic sino-nasal sarcoma. The Mayo Clinic's most recent study in SNS, "Recurrent PAX3-MAML3 fusion in biphenotypic sino-nasal sarcoma" was published in the journal Nature Genetics. The researchers are particularly interested in this cancer's potential as a disease model. Its rare makeup could lead to a better understanding of other cancer's such as alveolar rhabdomyosarcoma which is a common cancer found in children, that has similarities to the

PAX3-MAML3 chimera [1,2].

The SNS phenotype is characterized by aberrant expression of Genes involved in neuro-ectodermal and myogenic differentiation closely simulating the development roles of PAX3.

Finally, this paper has been reported in line with the SCARE criteria [8].

2. Case report

A 35 years old female presented to our clinic with a history of right nasal obstruction of two months at the time of presentation with recent attacks of epistaxis.

On examination, the patient showed widening of the nasal dorsum and telecanthus, her vision and ocular movements were normal. On anterior rhinoscopy a large pinkish mass was seen filling the Right nasal cavity pushing the septum to opposite side. The posterior rhinoscopy showed the same mass confined within the right posterior chonae.

CT Scan of the nose and paranasal sinuses (PNS) revealed an enhancing mass arising from the right ethmoidal labyrinth and pushing the septum to the opposite side with expansion of the medial wall of maxilla. The mass was seen extending into posterior chonae and indenting the medial orbital wall with no bony disruption, there was no extension of the tumor into the anterior cranial fossa (Fig 1).

Due to the accessibility of the mass anteriorly a punch biopsy was

* Corresponding author.

E-mail addresses: salkhudher@gmail.com (S.M. Alkhudher), Hzamel2010@yahoo.com (H. Al Zamel), Drbhatimtiyaz@gmail.com (I.N. Bhat).

<https://doi.org/10.1016/j.amsu.2018.08.015>

Received 18 July 2018; Accepted 17 August 2018

2049-0801/ © 2018 Published by Elsevier Ltd on behalf of IJS Publishing Group Ltd. This is an open access article under the CC BY-NC-ND license (<http://creativecommons.org/licenses/by-nc-nd/4.0/>).



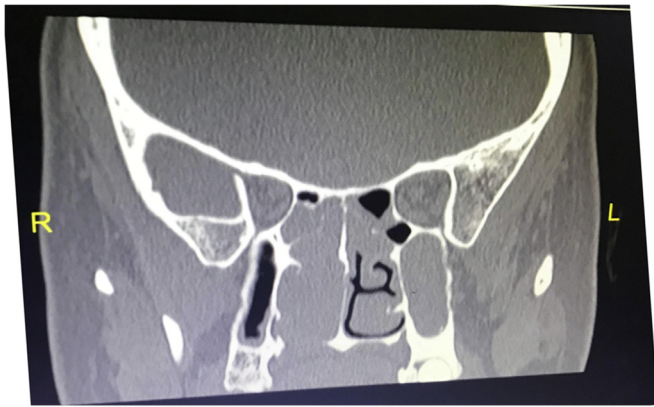

Fig. 1. Computed tomographic scan of nose and paranasal sinuses showing enhancing soft tissue density lesion along the lateral nasal wall on the right side at the region of middle meatus, indenting the medial orbital wall.

taken which caused profuse bleeding that was controlled with anterior nasal packing. The pack was removed after 24 hours.

Histopathological examination of the biopsy showed features of juvenile angiofibroma, rarity of such tumors in a female prompted us to have slides reviewed, which was reported the same.

The patient was prepared for surgery and a request for angiography and embolization was sent, the report of angiography was reported as no definitive feeding vessel was found. Endoscopic excision was done. A firm large pinkish mass was found arising from the lateral wall of the nose in the anterior ethmoidal region, which was in sharp contrast to its origin from the sphenopalatine area. Then, the tumor was mobilized and removed en-bloc by avulsing it from its attachment laterally (Fig 2). During the operation, there was bleeding that was controlled by anterior and posterior nasal packing, which was removed after 24 hours. The postoperative period of the patient was uneventful and the patient was discharged on the 5th postoperative day (see Fig 3–4).

Histopathological examination result of specimen was initially reported as Angiofibroma. The rarity of angiofibroma in females and a doubt in certain slides compelled our chief pathologist to get specimens reviewed at Harvard Medical School and they diagnosed it as one of the rare and newly discovered entity i.e. Biphenotypic Sinonasal Sarcoma (SNS).

3. Discussion and review of literature

Sinonasal sarcoma (SNS) is a rare malignant tumor that forms in the nasal structures and it primarily affects women. This new form of



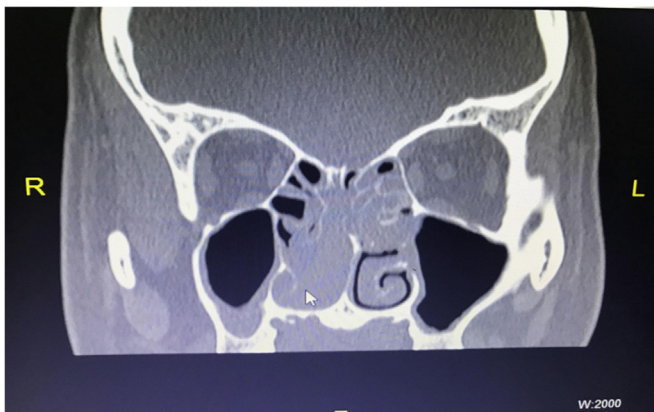

Fig. 2. Computed tomographic scan of nose and paranasal sinuses showing enhancing soft tissue density lesion along the lateral nasal wall on the right side at the region of middle meatus, indenting the medial orbital wall.

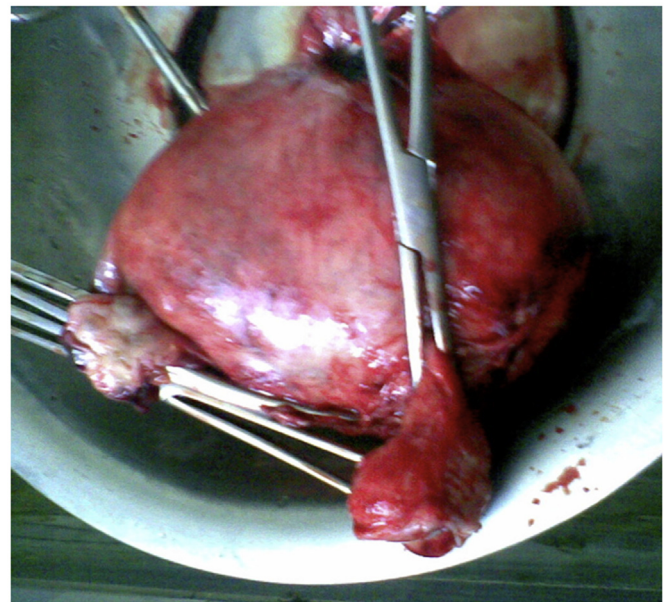

Fig. 3. En-Bloc specimen of the tumor.

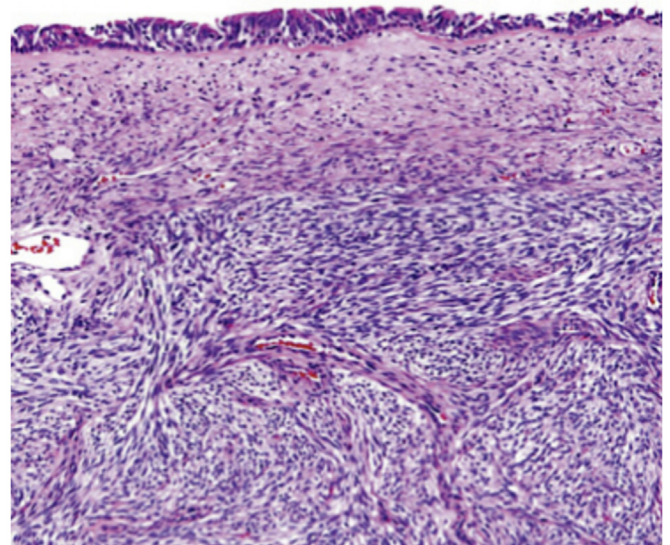

Fig. 4. Histopathological examinations of the excised specimen showed features compatible with diagnosis of SNS (Nasal Biphenotypic Sinonasal Sarcoma) showing poorly circumscribed, unencapsulated, infiltrative, fascicular growth with herringbone architecture, with mitotic figures and necrosis.

cancer could pose surgical problems because it can spread throughout the entire face if not detected early.

While angiofibromas are uncommon fibrovascular tumors almost exclusively arising from the postnasal space in young adolescent males and are also referred as juvenile nasopharyngeal Angiofibromas. The tumor though benign is locally aggressive. The first recorded description of this fibrovascular tumor like lesion was by Chelius in 1847, however review of literature revealed that their removal was practiced by Hippocrates [1].

Since both tumors share the same anatomical area, this poses a great challenge in diagnosing them as the treatment plan and prognosis are quite different. Where sino-nasal sarcoma is a malignant disease as the

tumor begins in the nasal structures and has the potential of spreading toward the rest of the face, typically in an outward fashion from each side of the nostrils. Whereas angiofibroma accounts for less than 0.5% of all the neoplasms of head and neck and occurs exclusively in adolescent males, however the disease can occur in females though very rare [1,2].

Although few cases of SNS have been reported in females. The research on this cancer began in 2004, when two Mayo Clinic pathologists noticed something peculiar about a tumor sample they were examining. They began collecting more data on the cancer in 2009 after they had seen in a few more times. By 2012 they published their discovery.

4. Conclusion

While Biphenotypic Sino-nasal sarcoma is a very rare and newly diagnosed entity it should be kept in mind while dealing with any suspicious nasal masses in patients especially in females. Early detection and Complete excision is the key in the management of this rare disease. Although being malignant, the prognosis is relatively good. In our patient, there was no recurrence at 2 years follow up. Nevertheless, she still needs more follow up in the future and more data needs to be collected in such cases to understand this rare malignant tumor better.

Ethical approval

Written informed consent was obtained from the patient for publication of this case report and accompanying images. A copy of the written consent is available and can be reproduced whenever needed.

All procedures performed in this study involving human participants were in accordance with the ethical standards of the institution and ethical approval has been exempted by the ethical committee in Farwaniya Hospital.

Sources of funding

There was no funding.

Author contribution

In this manuscript, Dr. Hussein AlZamel was the main surgeon in charge of the case and he performed the technique on the patient, while Dr. Sheikha Alkhudher was the main author of this article and Dr. Imtiaz Nawaz helped in editing the article.

Conflicts of interest

There was no conflict of interests.

Research registration number

None.

Guarantor

The principal writer Dr. Sheikha Alkhudher and Dr. Imtiaz Nawaz are prepared to take responsibility for the integrity of the content of the manuscript.

Provenance and peer review

Not commissioned, externally peer-reviewed.

Appendix A. Supplementary data

Supplementary data related to this article can be found at <https://doi.org/10.1016/j.amsu.2018.08.015>.

References

- [1] Recurrent PAX3-MAML3 fusion in biphenotypic sinonasal sarcoma. Wang X1, Bledsoe KL2, Graham RP1, Asmann YW3, Viswanatha DS4, Lewis JE4, Lewis JT.
- [2] I. Friedman, *Systemic Pathology*, third ed., (1986), pp. 96–98.
- [8] R.A. Agha, A.J. Fowler, A. Saetta, I. Barai, S. Rajmohan, D.P. Orgill for the SCARE Group, The SCARE Statement: consensus-based surgical case report guidelines, *Int. J. Surg.* (2016).