

Critical Review

Role of Radiation Therapy in the Management of Diffuse Intrinsic Pontine Glioma: A Systematic Review



Matthew Gallitto BA ^a, Stanislav Lazarev MD ^a,
Isaac Wasserman MPH ^a, James M. Stafford PhD ^b,
Suzanne L. Wolden MD ^c, Stephanie A. Terezakis MD ^d,
Ranjit S. Bindra MD, PhD ^e, Richard L. Bakst MD ^{a,*}

^aDepartment of Radiation Oncology, Icahn School of Medicine at Mount Sinai, New York, New York; ^bDepartment of Biochemistry and Molecular Pharmacology, NYU School of Medicine, New York, New York; ^cDepartment of Radiation Oncology, Memorial Sloan Kettering Cancer Center, New York, New York; ^dDepartment of Radiation Oncology and Molecular Radiation Sciences, Johns Hopkins University School of Medicine, Baltimore, Maryland; and ^eDepartment of Radiation Oncology, Yale University School of Medicine, New Haven, Connecticut

Received 17 October 2018; accepted 20 March 2019

Abstract

Purpose: Diffuse intrinsic pontine glioma (DIPG) is the most aggressive primary pediatric brain tumor, with <10% of children surviving 2 years. Radiation therapy (RT) remains the mainstay of treatment, but there is a great clinical need for improvements and advancements in treatment strategies. The aim of this systematic review was to identify all available studies in which RT was used to treat patients with DIPG.

Methods and Materials: A literature search for studies published up to March 10, 2018 was conducted using the PubMed database. We identified 384 articles using search items “diffuse intrinsic pontine glioma” and 221 articles using search items “diffuse brainstem glioma radiotherapy.” Included studies were prospective and retrospective series that reported outcomes of DIPG treatment with RT.

Results: We identified 49 studies (1286 patients) using upfront conventionally fractionated RT, 5 studies (92 patients) using hypofractionated RT, and 8 studies (348 patients) using hyperfractionated RT. The mean median overall survival (OS) was 12.0 months, 10.2 months, and 7.9 months in patients who received conventional, hyperfractionated, and hypofractionated RT regimens, respectively. Patients undergoing radiosensitizing therapy had a mean median OS of 11.5 months, and patients who did not receive concomitant systemic therapy had an OS of 9.4 months. In patients who received salvage RT, the mean median OS from initial diagnosis was 16.3 months.

Conclusions: As one of the largest systematic reviews examining RT for DIPG, this report may serve as a useful tool to help clinicians choose the most appropriate treatment approach, while also providing a platform for future investigations into the utility of RT and systemic therapy.

Sources of support: This work was supported in part by a Cancer Center Support Grant at the Memorial Sloan-Kettering Cancer Center (P30 CA008748).

Disclosures: The authors have no conflicts of interest to disclose.

* Corresponding author. Radiation Oncology Associates, 1184 Fifth Avenue, 1st Floor, Box 1236, New York, NY 10029.

E-mail address: Richard.Bakst@mountsinai.org (R.L. Bakst).

<https://doi.org/10.1016/j.adro.2019.03.009>

2452-1094/© 2019 The Authors. Published by Elsevier Inc. on behalf of American Society for Radiation Oncology. This is an open access article under the CC BY-NC-ND license (<http://creativecommons.org/licenses/by-nc-nd/4.0/>).

© 2019 The Authors. Published by Elsevier Inc. on behalf of American Society for Radiation Oncology. This is an open access article under the CC BY-NC-ND license (<http://creativecommons.org/licenses/by-nc-nd/4.0/>).

Introduction

Diffuse intrinsic pontine glioma (DIPG) is the most aggressive primary brain tumor in children.¹ Although DIPG originates in the pons, it is an extensively invasive malignancy of the brainstem that commonly infiltrates other regions of the stem with little notable mass effect.² DIPG is almost exclusively seen in children, with a median age at diagnosis of 6 to 7 years.^{3–6}

The diagnosis is typically made using a combination of clinical signs and symptoms of short latency (<3–6 months) and characteristic radiographic findings, either on magnetic resonance imaging or computed tomography. The clinical presentation of DIPG often comprises a triad of cerebellar signs, long tract signs, and cranial nerve palsies. Findings on MRI include an intrinsic, centrally located tumor involving >50% to 66% of the pons⁷ with hypointensity on T1 images,⁸ hyperintensity on T2 images⁹ with indistinct tumor margins and engulfment of the basilar artery, and absence of cystic or exophytic components.^{10–14}

Historically, biopsy has not been routinely performed as the standard of care unless a tissue analysis is required to identify a potential pharmacologic target. Although biopsy has not been shown to alter treatment outcomes,¹⁰ recent advances in stereotactic neurosurgery have enabled surgeons to obtain reliable tissue for histologic and genomic analyses with morbidity of <4%.¹ Complete surgical resection of DIPG is hindered by the location and infiltrative nature of the tumor.¹⁵

A diagnosis of DIPG carries a dismal prognosis, with a 2-year survival rate of <10%, making DIPG one of the most fatal pediatric malignancies.¹⁶ The mainstay of treatment for DIPG is conventionally fractionated radiation therapy (RT), delivered over a 6-week period.¹⁷ However, upfront radiation appears to only provide transient relief of symptoms while offering minimal survival advantage. Studies examining the role of alternative fractionation regimens and/or addition of radiosensitizers have failed to demonstrate a survival benefit.^{10,19–33} The median overall survival (OS) for this unique patient population remains approximately 10 months.³⁴

In this systematic review, we identified 70 studies of both retrospective and prospective design with a total of 2028 patients with DIPG who were treated with RT with or without systemic radiosensitization.

Methods and Materials

A literature search for studies published up to March 10, 2018, was conducted using the PubMed database. The

query identified 384 articles using search items “diffuse intrinsic pontine glioma” and 221 articles using search items “diffuse brainstem glioma radiotherapy.” All titles and abstracts retrieved in the original search were screened to identify those addressing the use of RT in patients with DIPG. The details of the electronic search results are summarized in Figure E1 (available online at <https://doi.org/10.1016/j.adro.2019.03.009>). To account for variations in RT schedules between the studies, radiation doses were converted to a total biologically effective dose with an α/β ratio of 10. Major outcomes with regard to survival, control, and toxicity were extracted from each study. All figures were created using R studio, version 1.1, with the tidyverse and ggpubr software. Given the lack of granular data from individualized studies (including numbers at risk, standard errors, and confidence intervals), a formal meta-analysis was not possible.

Results

Epidemiology, clinical presentation, and diagnosis

In our review of 70 studies with a total 2028 patients with DIPG, the overall mean age at diagnosis was 7.1 years (47% male, 53% female). Radiographic and clinical findings were sufficient to make the diagnosis in most studies. The utility of biopsy was relevant in scenarios in which the diagnosis was questionable or a tumor exhibited exophytic components.^{35,36} The morbidity data associated with stereotactic biopsy were largely not reported in the reviewed studies.

Given the tumor location and infiltrative characteristics, the role of surgical resection remains extremely limited. We identified a total of 14 studies that described outcomes after subtotal resection followed by definitive RT (Table E1; available online at <https://doi.org/10.1016/j.adro.2019.03.009>). The mean median OS was 11.2 months with and 11.5 months without subtotal resection.

Definitive radiation therapy

We reviewed a total of 61 studies with 1620 patients treated with upfront RT with or without systemic therapy. The mean median OS and progression-free survival (PFS) for all patients treated with upfront RT were 11.4 months and 7.7 months, respectively. The mean 1- and 2-year rates for OS were 45.0% and 16.9%, respectively, whereas

Table 1 Survival outcomes for selected reviewed studies with definitive RT with or without systemic therapy

Reference	No. of patients	Total RT dose (Gy)	RT dose per fraction (Gy)	Biologically effective dose (Gy ₁₀)	Median OS (mo)
Conventional RT					
²⁵	44	55.8	1.8	66	—
⁹⁵	43	54	1.8	64	9.9
⁴⁸	22	54	1.8	64	10.4
²⁷	25	59.4	1.8	70	12.1
⁹⁶	26	54	1.8	64	12
³⁹	25	54	1.8	64	13.3
⁹⁷	22	54-59.4	—	—	—
⁴⁴	43	54	1.8	64	9.5
⁶⁹	64	54	1.8	64	—
⁹⁸	22	50-70	1.5	57-81	14.2
⁴⁷	25	54	1.8	64	—
⁵⁶	50	54	1.8-2	64-65	13
⁹⁹	32	54.7	—	—	11.7
⁴⁹	21	54	1.8	64	11.7
⁴⁰	23	54	—	—	26.1
¹⁰⁰	38	54	—	—	14.8
⁵⁰	58	59.4	1.8	70	9.6
⁴⁶	35	54	1.8	64	—
⁷³	31	54	1.8	64	6.3
⁶⁴	37	54	1.8	64	13.6
⁵⁵	20	54	1.8	64	9.2
⁵⁷	30	54	1.8	64	9
²⁸	21	54	1.8-2	64-65	12
⁷¹	23	54	2	65	17
³⁷	33	55.8	—	—	12
⁴⁵	32	54	1.8	64	8.3
⁶⁵	20	54	1.8	64	8
⁵¹	38	54	1.8	64	11
¹⁰¹	36	50-55	1.6-1.8	58-66	10
Hypofractionated RT					
²²	7	25	5	38	6.6
²⁹	14	45	3	59	7.6
²³	9	39	3	51	8.6
Hyperfractionated RT					
¹⁸	34	72	1 (twice daily)	79	12
³⁰	66	78	1 (twice daily)	86	—
⁶⁸	53	72	1 (twice daily)	79	—
²¹	39	75.6	1.26 (twice daily)	85	10
²⁶	32	66	1.1 (twice daily)	73	9
²⁰	57	70	1.2 (twice daily)	78	10
¹⁹	34	66	1.1 (twice daily)	73	11

Abbreviations: OS = overall survival; RT = radiation therapy.

the mean 1-year PFS rate was 23.5%. Data on 2-year PFS were limited and only reported in 3 studies.³⁷⁻³⁹ Table 1 includes a selected set of these studies. The comprehensive list can be found in Table E2 (available online at <https://doi.org/10.1016/j.adro.2019.03.009>).

Further examination of the studies on the role of definitive RT revealed that the median OS appears unchanged between 1988 and 2017 (Fig E2; available online at <https://doi.org/10.1016/j.adro.2019.03.009>). With regard to age at diagnosis and its association with prognosis, Yamasaki et al conducted a retrospective study

of 19 patients with DIPG and observed the median OS to be 26.1 months in a cohort of patients with a median age at diagnosis of 13.5 years.⁴⁰ When stratified by age (<20 vs ≥ 20 years at diagnosis), the median OS was 11.8 versus 59.9 months ($P = .03$), suggesting that older age (≥20 years) may confer a survival benefit. In contrast, Broniscer et al reported on 10 patients with DIPG who had a median age at diagnosis of 2.2 years and found 3-year PFS and OS rates of 45% and 69%, respectively.⁴¹ The authors hypothesized that children under the age of 3 years may have a biologically distinct

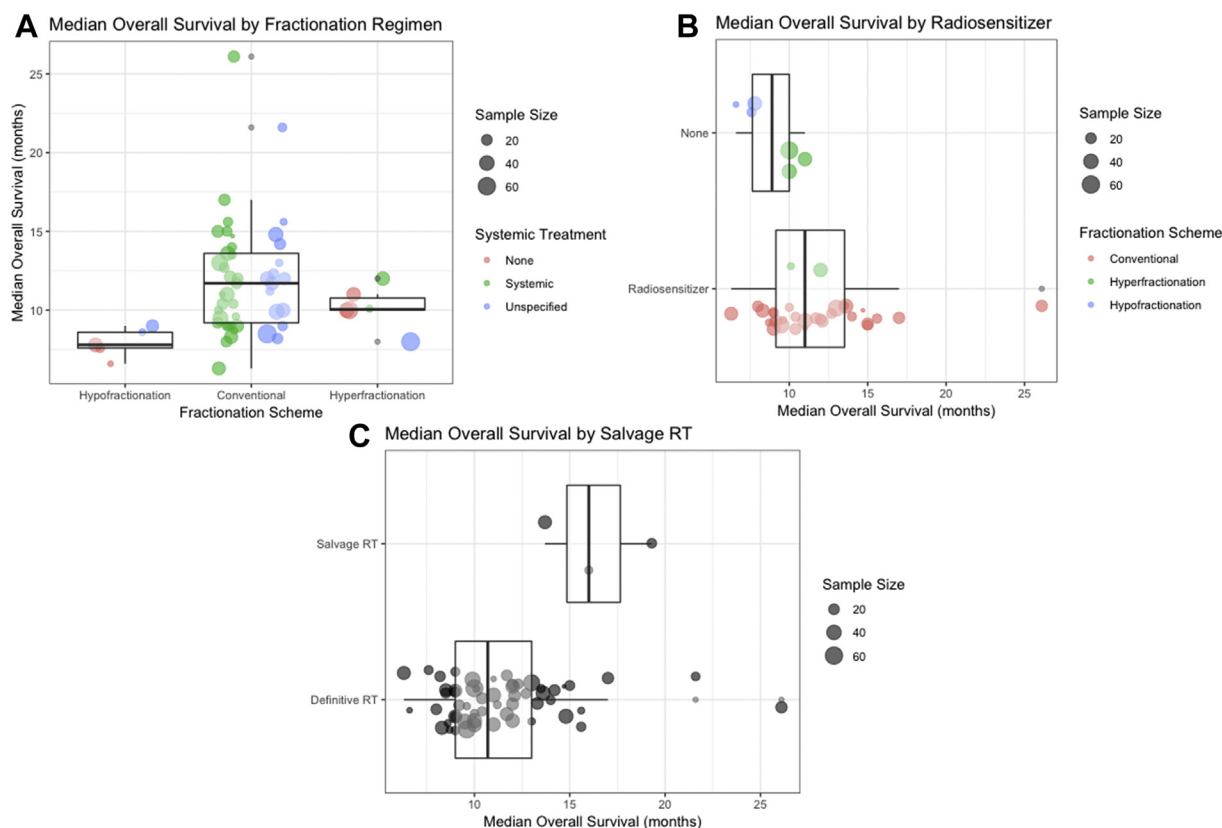

Figure 1 Box and whisker plots. (A) Median overall survival (OS; in months) plotted based on fractionation regimen. Mean median OS was 12.0 months for patients receiving conventional radiation therapy (RT), 10.2 months for hyperfractionated RT, and 7.9 months for hypofractionated RT. (B) Median OS (in months) plotted based on the use of radiosensitizing therapy. Patients who received radiosensitizing therapy had a mean median OS of 11.5 months versus 9.4 months. (C) Median OS (in months) plotted based on the use of salvage RT; patients undergoing salvage RT had a mean median OS of 16.3 months from the initial date of diagnosis.

form of DIPG with a potentially better prognosis than DIPG in older children. Thus, the association between age at diagnosis and survival outcome remains unclear and requires further investigation in large-scale prospective analyses.

Fractionation and dose

We identified 49 studies (1286 patients) in which upfront conventionally fractionated RT regimens were used to treat DIPG. The mean median OS and PFS for all patients treated with upfront conventional RT were 12.0 months and 9.3 months, respectively. The mean 1- and 2-year rates for OS were 47.1% and 16.3%, respectively, whereas the mean 1-year PFS rate was 23.5%.

Of the 61 studies that examined the role of upfront RT, there were 8 reports in which a total of 348 patients with DIPG who were treated with a hyperfractionated regimen (Table E3; available online at <https://doi.org/10.1016/j.adro.2019.03.009>). The mean median OS for these patients was 10.2 months, mean 1-year OS rate was 38.7%, and mean 2-year OS rate was 14.0% (Fig 1A). Mandell et al compared conventional and

hyperfractionated RT for diffuse intrinsic brainstem tumors using a 2-arm randomized study. A total of 66 patients received conventional fractionation with 54 Gy in 33 fractions once daily, and 64 patients received a hyperfractionated scheme with 70.2 Gy in 60 fractions twice daily. The investigators found no significant difference between standard versus hyperfractionated schedules with regard to 1-year survival rates (30.9% vs 27.0%) or median time to progression (6 vs 5 months).⁴²

Freeman et al conducted a multiyear trial designed to assess the efficacy of sequentially escalated doses of hyperfractionated RT (66 Gy in 1.1 Gy fractions, 70.2 Gy in 1.17 Gy fractions, and 75.6 Gy in 1.26 Gy fractions; all twice daily in 60 fractions over 6 weeks).¹⁹⁻²¹ The results of hyperfractionated treatment with 75.6 Gy in terms of PFS and OS were not significantly different ($P = .6$ and $P = .5$, respectively) from those obtained at the 2 previous dose levels, suggesting that higher doses of hyperfractionated RT do not improve outcomes in DIPG. Given the paucity of data in favor of hyperfractionation schemes for DIPG, the potentially higher risks of acute toxicities, and the significant treatment burden associated with this approach, it is prudent to avoid

Table 2 Survival outcomes after definitive hypofractionated RT

Author	Year	Number of patients	RT dose per fraction (Gy)	Total RT dose (Gy)	Biologically effective dose (Gy ₁₀)	Survival outcomes				Morbidity/toxicity		
						Median OS (mo)	1-year OS (%)	Median PFS (mo)	1-year PFS (%)	CTCAE 3	CTCAE 4	CTCAE 5
Hankinson ²²	2016	7	5	25	38	6.6	28	—	—	—	—	—
Zaghloul ³³	2014	35	3	39	51	7.8	36.4	6.3	22.5	None	None	None
Janssens ²⁴	2013	27	2.8-3	39-44.8	51-57	9	22	—	—	None	None	None
Negretti ²⁹	2011	14	3	45	59	7.6	—	5.7	—	Nausea (8)	None	Intracranial hypertension (1)
Janssens ²³	2009	9	3	39	51	8.6	—	—	—	None	None	None

Abbreviations: CTCAE = Common Terminology Criteria for Adverse Events; OS = overall survival; PFS = progression-free survival; RT = radiation therapy.

hyperfractionation outside of a clinical trial for these patients.

Finally, we identified 5 investigations in which a total of 92 patients with DIPG received definitive RT using a hypofractionated regimen (Table 2). The mean median OS for these patients was 7.9 months, and the mean 1-year OS rate was 28.8% (Fig 1A). In the reviewed studies, radiation-induced toxicity was minimal. A 1:1 matched cohort analysis between hypofractionated and conventional RT was performed by Janssens et al; 27 patients were treated over 3 to 4 weeks with either 39 Gy in 3 Gy fractions (n = 16) or 44.8 Gy in 2.8 Gy fractions (n = 11).²⁴ A total of 27 patients who met the same diagnostic criteria and received at least 50 Gy in 1.8 to 2.0 Gy fractions were eligible for the matched-cohort analysis. No significant difference in median OS (9.0 vs 9.4 months; $P = .8$) and time to progression (5.0 vs 7.6 months; $P = .2$) was observed between hypofractionated versus conventional RT, respectively. All children in the hypofractionated group experienced faint-to-moderate erythema of the skin, but no grade 3 or 4 toxicities from RT were recorded.

Zaghloul et al conducted a randomized controlled trial comparing hypofractionated and conventionally fractionated RT for DIPG.³³ The median and 1-year OS were 7.8 months and 36.4% for the hypofractionated arm and 9.5 months and 26.2% for the conventional arm. The OS hazard ratio (HR) was 1.1 (95% confidence interval [CI], 0.7-1.9; $P = .6$). Thus, in this study, hypofractionated RT was not proven as statistically noninferior to conventional fractionation.

Indeed, hypofractionation presents an attractive alternative to standard fractionation for these often debilitated patients, and initial results show that hypofractionation is well tolerated with the advantage of decreasing the treatment burden on children and their families. More recent prospective randomized controlled data have begun to show hypofractionated regimens to be statistically noninferior to conventional RT with regard to

OS.⁴³ Thus, further large-scale, multi-institutional explorations are needed to identify the optimal technique, total dose, and fractionation for definitive RT in DIPG.

Utility of radiosensitizers/systemic therapy

Of the 70 reviewed studies, 44 (1046 patients) had patients with DIPG who received concomitant systemic radiosensitizing therapy. The mean median OS and PFS were 11.5 months and 8.7 months, respectively. The mean 1- and 2-year rates for OS were 43.0% and 13.7%, respectively, and the mean 1-year PFS rate was 21.7%. The reviewed studies were categorized based on the agents administered concomitantly with upfront RT.^{18,25,27,28,31,32,38-40,44-66} Several investigations used multiple chemotherapeutic agents and were therefore included in calculating outcomes for each applicable agent (Table 3). The mean median OS and PFS rates for the most commonly used agent (alkylating agent) were 13.4 months and 12.1 months, respectively. Furthermore, patients who received alkylating agents had mean 1- and 2-year OS rates of 48.0% and 15.9%, respectively, and a mean 1-year PFS rate of 27.1%.

In the 12 reviewed studies, a total of 397 patients with DIPG did not receive any systemic therapy.^{19-22,29,30,33,56,58,67,68} The mean median OS and PFS in these patients were 9.4 months and 6.4 months, respectively. The mean 1- and 2-year rates for OS were 37.6% and 12.8%, respectively, and the mean 1-year PFS rate was 20.2%. Patients who received radiosensitizing therapy had a mean median OS of 11.5 months (Fig 1B). However, the heterogeneity of the reviewed studies, as well as selection and treatment bias, preclude us from making any meaningful conclusions with regard to the survival benefits of systemic therapy.

The recommendation to add a radiosensitizer should be balanced against the risks of significant medication-induced toxicities. Chemotherapeutic agents used with

Table 3 Survival outcomes and chemotherapy-related toxicities based on radiosensitizing agent

Agent	Total Number of Patients	Mean median OS (mo)	Mean 1-year OS (%)	Mean median PFS (mo)	Mean 1-year PFS (%)	Toxicities	
						CTCAE 3	CTCAE 4
Alkylating agent ^{28,31,38,40,44,49,50,55,56,59,62,64,66}	323	13.4	48.0	12.1	27.1	Nausea (5), neutropenia (2), leukopenia (2)	Leukopenia (2), thrombocytopenia (3), neutropenia (2)
Topo-isomerase inhibitor ^{28,32,45,53,57,58,61,64-66}	237	11.2	40.6	6.0	21.0	Lymphopenia (39), neutropenia (13), thrombocytopenia (16), leukopenia (11), infection (4) Neutropenia (2), constipation (1), seizures (2), hematological side effects (2)	Neutropenia (7), anemia (11), hematological side effects (3), thrombocytopenia (3)
Anti-microtubular agent ^{28,31,39,40,52,53,56,57,60}	171	12.8	40.0	13.5	23.0	Neutropenia (33), thrombocytopenia (5), anemia (9), nausea/vomiting (3), infection (7), leukopenia (8), lymphopenia (12), nausea (1) Hypokalemia (1), constipation (1), seizures (2) Anemia (9), neutropenia (14), nausea/vomiting (3), infection (7)	Neutropenia (1)
Platinum agent ^{18,28,32,42,51,52,56,64,66}	285	11.7	37.2	6.7	21.0	Neutropenia (2), leukopenia (1), thrombocytopenia (2)	Neutropenia (6), thrombocytopenia (3)
Anti-metabolic agent ^{25,28,63}	74	10.4	45.0	5.9	18.6	Thrombocytopenia (5) Lymphopenia (17), leukopenia (3), neutropenia (5), hepatotoxicity (2)	Lymphopenia (2), neutropenia (2)
EGFR inhibitor ^{27,39,48}	54	11.9	—	7.5	29.6	Anemia (2), neutropenia (6), lymphopenia (26), hepatotoxicity (5), hypokalemia (1)	
Blood vessel growth inhibitor ^{46,47,54}	75	10.4	44.8	8.2	—	Hepatotoxicity (2), lymphopenia (14), neutropenia (2)	Thrombocytopenia (2), neutropenia (2), lymphopenia (11)
Other agents ^{69-74,102}	—	—	—	—	—	Anemia (5), neutropenia (5), thrombocytopenia (1) Lymphopenia (14), hepatotoxicity (7), hypertension (5), vomiting (2), motor neuropathy (2), constipation (2), rash (2), skin desquamation (1)	Pain syndrome (1), allergy (1), leukopenia (1), neutropenia (2), DVT/PE (1)

Abbreviations: CTCAE = Common Terminology Criteria for Adverse Events; DVT = deep vein thrombosis; EGFR = epidermal growth factor receptor; OS = overall survival; PE = pulmonary embolism; PFS = progression-free survival; RT = radiation therapy.

upfront RT for DIPG have the potential to impair the quality of life of this fragile patient population without offering a substantial clinical benefit. The most notable chemotherapy sequelae in the reviewed studies were Common Terminology Criteria for Adverse Events grade 3 to 4 hematologic toxicities as well as nausea and vomiting.^{18,25,27,28,31,32,38-40,42,44-66,69-74} No Common Terminology Criteria for Adverse Events grade 5 toxicities were recorded (Table 3). Currently, because there is no established role for chemotherapy for DIPG in

children (radiation is the standard treatment),⁷⁵ decisions with regard to the addition of radiosensitizers should be based on the clinical and practical matters of the case.

Salvage radiation therapy

In recent years, interest has been growing for the consideration of re-RT for refractory or progressive DIPG. We reviewed 4 studies in which a total of 64 patients with DIPG were treated with re-RT (Table E4;

available online at <https://doi.org/10.1016/j.adro.2019.03.009>). The mean median OS from initial diagnosis and from date of completion of re-RT was 16.3 months and 6.2 months, respectively (mean median OS from initial diagnosis was 11.4 months with definitive RT alone; Fig 1C).

Some of this apparent improvement may be due to selection bias. Lassaletta et al performed a multi-institutional retrospective review of 16 patients with progressive DIPG who were treated with re-RT.⁷⁶ The re-RT dose and fractionation varied between institutions from 21.6 to 36 Gy (median, 30.6 Gy), with 14 patients receiving focal RT and 2 patients receiving whole-brain irradiation for disseminated progression. Of these patients, 88% received conventional fractionation regimens and 12% received hypofractionated RT. All but 3 patients showed neurologic improvement. The median OS from diagnosis and re-RT was 19.3 months and 6.5 months, respectively. When compared with a historic cohort of 46 non-reirradiated patients, the median time from progression to death was 92 days in non-reirradiated patients versus 218 days in reirradiated patients ($P = .0001$). Notably, 1 patient developed pontine necrosis and subsequent quadriplegia after receiving 30 Gy of re-RT in 10 fractions.

Survival benefit also appears to increase with a longer interval between the end of upfront RT and re-RT, with recent studies recommending ≥ 3 months after upfront RT before re-RT.⁷⁷ In summary, re-RT may be an appropriate approach in the management of progressive DIPG for a well-selected group of patients given the apparent symptomatic and possible survival benefit; however, studies with larger cohorts of patients receiving re-RT are needed to more definitively elucidate these survival trends.

Ongoing clinical trials

As of March 23, 2018, there are 26 ongoing trials in the United States (including 24 trials actively recruiting patients) that aim to evaluate various systemic, surgical, and RT modalities for patients with DIPG in both newly diagnosed and progressive settings. Information about these studies has been retrieved from clinicaltrials.gov and is summarized in Table 4.

Diffuse Intrinsic Pontine Glioma Molecular Pathogenesis

Clues to the vulnerability of DIPG are beginning to emerge from molecular studies, which is an important advancement given the dismal prognosis of DIPG even when considering the incremental improvements provided by various RT regimens described in this review. The most striking discovery was that $>80\%$ of DIPG contain a

lysine-to-methionine substitution at K27 on one of the histone H3 variants.⁷⁸ Dubbed K27M mutations, this subgroup of high-grade midline gliomas has a worse prognosis than its wild-type counterparts regardless of the tumor location, age, and intervention, including RT.⁷⁹ At a molecular level, K27M has a dominant-negative effect on polycomb repressive complex (PRC2) in such a way that its catalytic product, H3K27 methylation, is dramatically reduced and abnormally enriched at select loci.^{47,80-83} In turn, the aberrant activity of PRC2 in K27M DIPG and resultant dysregulated epigenome is thought to drive its cancer stem cell properties, resistance to therapy, and oncogenic phenotype.⁸²⁻⁸⁶ In fact, the discovery of large-scale alterations in the chromatin landscape and oncogenic transcriptional dependencies in K27M DIPG led to speculation that these could be viable therapeutic targets. As a result, numerous strategies have emerged (briefly reviewed in the following) with an emphasis on efforts that are now in clinical trials in combination with RT.

With regard to abnormal PRC2 activity in K27M DIPG, early studies suggested that recovering some H3K27 trimethylation (K27me3) by inhibiting the KDM6 family of demethylases could decrease proliferation in patient-derived K27M DIPG cell lines and increase survival in mouse xenografts.⁸⁷ Conversely, because K27M DIPG shows not only decreased PRC2 activity but also gains of K27me3 and transcriptional repression of select cell-cycle regulators,^{80,82,83,85} some groups have taken the stance that further inhibiting the activity of PRC2 itself may be a viable therapeutic intervention for K27M DIPG. This showed promise in preclinical models^{82,83}; however, the effects of PRC2 inhibition on K27M DIPG are not always consistent,⁸⁸ and the reactivation of these cell cycle regulators may not be a direct consequence of PRC2 inhibition itself.⁸⁹

Currently in clinical trials for K27M DIPG are therapeutics that target histone acetylation. This strategy emerged from both functional screens⁹⁰ and the observation that K27M DIPG consistently showed elevated histone acetylation levels in numerous studies,^{81,83,86,90,91} most notably H3K27 acetylation. Recent studies revealed that targeting the histone acetylation–interacting domains of bromodomain proteins has therapeutic efficacy in vitro and in xenograft models.^{83,86,92} Alternate methods to target histone acetylation focused on histone deacetylase inhibition (HDACi), further revealing another tractable preclinical vulnerability in K27M DIPG.^{86,90,93} However, this should be met with cautious optimism given the high HDACi doses required to decrease tumor burden.⁹³

Interestingly, some synergy has been observed between not only HDACi and bromodomain protein inhibition but also the CDK7 inhibitor THZ1, leading to the hypothesis that there is a transcriptional dependency in K27M DIPG that is vulnerable to epigenetic intervention.⁸⁶ Data on the preclinical efficacy of combining molecular therapy with upfront RT for DIPG

Table 4 Ongoing clinical trials evaluating various treatment modalities in the management of newly diagnosed and progressive DIPG

Identifier	Phase	Summary	Agent/intervention
New disease			
NCT02960230	1	H3.3K27M Peptide Vaccine for Children with Newly Diagnosed DIPG	H3.3K27M Peptide Vaccine
NCT03330197	1	Ad-RTS-hIL-12 + Veledimex in Pediatric Subjects with Brain Tumors or DIPG	Ad-RTS-hIL-12 + Veledimex
NCT03178032	1	Oncolytic Adenovirus, DNX-2401, for Naive DIPG	Oncolytic Adenovirus
NCT03396575	1	Brain Stem Gliomas Treated with Adoptive Cellular Therapy During Focal RT Alone or with Dose-intensified TMZ	Dendritic Cell Vaccine + TMZ
NCT03355794	1	Ribociclib and Everolimus Following RT in Children with Newly Diagnosed DIPG and RB+ Biopsied DIPG	Ribociclib + Everolimus
NCT02992015	1	Gemcitabine in Newly-Diagnosed DIPG	Gemcitabine
NCT03086616	1	Convection Enhanced Delivery with Irinotecan Liposome Injection Using Real Time Imaging in Children With DIPG	Nanoliposomal Irinotecan
NCT01922076	1	WEE1 Inhibitor AZD1775 and Local RT in Treating Children with Newly Diagnosed DIPG	WEE1 inhibitor AZD1775
NCT02758366	2	Prolonged Exposure to Doxorubicin in Patients with GBM and DIPG	TMZ + Doxorubicin
NCT03243461	3	International Cooperative Trial of the HIT-HGG Study Group	Valproic acid or Chloroquine + TMZ
Progressive disease			
NCT02717455	1	Panobinostat in Children with DIPG	Panobinostat
NCT02444546	1	Wild-Type Reovirus in Combination with Sargramostim in Treating Patients with High-Grade Refractory Brain Tumors	Sargramostim + Wild-type Reovirus
NCT02502708	1	IDO Pathway Inhibitor, Indoximod, and Temozolomide for Pediatric Patients with Progressive Primary Malignant Brain Tumors	Indoximod + TMZ
NCT02359565	1	Pembrolizumab in Treating Younger Patients with Recurrent, Progressive, or Refractory DIPG	Pembrolizumab
NCT01884740	1/2	Intraarterial Infusion of Erbitux and Bevacizumab for Relapsed/Refractory Intracranial Glioma	Mannitol + Cetuximab + Bevacizumab
NCT03387020	1	Ribociclib and Everolimus in Treating Children with Recurrent or Refractory Malignant Brain Tumors	Ribociclib + Everolimus
NCT03126266	2	Re-Irradiation of Progressive or Recurrent DIPG	30.6-36 Gy of re-RT over 17-20 days
NCT02644291	1	Mebendazole Therapy for Recurrent/Progressive Pediatric Brain Tumors	Mebendazole
All patients			
NCT02420613	1	Suberoylanilide Hydroxamic Acid with Temsirolimus in Children With DIPG	Vorinostat + Temsirolimus
NCT03389802	1	APX005M in Pediatric CNS Tumors	humanized IgG APX005M to CD40
NCT02343406	2	ABT-414 in Children with High Grade Gliomas	Depatuxizumab
NCT01837862	1/2	Mebendazole for the Treatment of Pediatric Gliomas	Bevacizumab + Irinotecan + Mebendazole
NCT02233049	2	Biological Medicine for DIPG eradication	Erlotinib, Everolimus, or Dasatinib
NCT02644460	1	Abemaciclib in Children with DIPG	Abemaciclib
NCT01502917	1	Convection-Enhanced Delivery of 124I-8H9 for Patients with Non-Progressive DIPG Previously Treated with External Beam Radiation Therapy	Monoclonal Antibody 124I-8H9
NCT03416530	1	ONC201 in Pediatric H3 K27M Gliomas	ONC201 (dopamine receptor D2 antagonist)

Abbreviations: CNS = central nervous system; DIPG = diffuse intrinsic pontine glioma; GBM = glioblastoma; RB = retinoblastoma; RT = radiation therapy; TMZ = temozolomide.

are limited,⁹² but an exciting possibility is that these approaches may have synergistic effects that can reduce dosing and therefore toxicity while providing therapeutic benefit.

Future Directions

Ongoing molecular characterizations of DIPG and the potential use of targeted therapy depends on the ability to obtain adequate tissue samples for histopathologic analysis. However, a dismal prognosis irrespective of histologic grading and typical neuroradiologic features has been the main reason to avoid tissue sampling in children with DIPG for the past 20 years. We remain hopeful that with ongoing advancements in stereotactic neurosurgical procedures, the number of DIPG biopsy samples will continue to increase to help further characterize these tumors at the molecular level.

Additionally, all of the reviewed studies used photon beam RT. Although advanced radiation delivery techniques, such as 3-dimensional conformal RT and intensity modulated RT, have improved treatment precision, there remains undesired exposure of normal tissues to low-intermediate doses of radiation, causing increased radiation-induced toxicities. With proton therapy, physicians can deliver radiation more precisely and preserve normal tissues without compromising radiation dose to the tumor, possibly reducing radiation toxicities. Traditionally, proton therapy has been reserved for patients with potentially curable brain tumors because the poor prognosis of high-grade lesions, such as DIPG, mitigates the potential reduction in long-term toxicities.⁹⁴ However, further trials investigating the role of proton RT in the treatment of DIPG may be warranted.

Conclusions

Despite advancements in radiation and systemic strategies as well as developments in oncologic research, survival outcomes for children with DIPG have not changed significantly over the past 20 years. The present review of the aggregate data from >2000 patients in 70 studies has revealed a median survival of approximately 11 months for patients treated with definitive RT. Of note, given the heterogeneity and poor quality of the reporting of some of the data from the studies used in this review, sufficient granular information on variability surrounding each measure of OS could not be obtained, limiting us from performing a rigorous meta-analysis. Although recent prospective and retrospective studies have challenged the potential survival benefit of hypofractionated RT compared with conventional RT, this is not meant to imply that standard fractionation should remain the standard of care for children with DIPG. In

fact, in clinical scenarios in which patients are unlikely to tolerate prolonged courses of RT, consideration should be given to these hypofractionated regimens.

Minimal potential survival benefit with conventional RT should be weighed against the psychosocial and treatment burden on children and their families, as well as potential risks of early radiation toxicities and often daily anesthesia. On the other hand, as several randomized controlled trials have shown, a hyperfractionated regimen does not seem to offer a survival benefit and remains significantly inconvenient for children, their families, and radiation staff. The addition of radiosensitizing therapy to upfront RT comes at the expense of chemotherapy-associated toxicities that may have a deleterious effect on the quality of life of children during their final months. Furthermore, given the promising retrospective data suggesting a survival benefit with re-RT, this approach should be a strong consideration for patients who are eligible, but the potential for radiation-induced toxicities should be considered.

With recent molecular discoveries making way for clinical trials, we remain hopeful that novel targeted therapies will one day produce a therapeutic benefit for this challenging disease. Until then, pediatric patients with newly diagnosed DIPG who are candidates for radiation should receive definitive RT and be considered for enrollment in a clinical trial with systemic therapy.

Supplementary data

Supplementary material for this article can be found at <https://doi.org/10.1016/j.adro.2019.03.009>.

References

1. Hashizume R. Epigenetic targeted therapy for diffuse intrinsic pontine glioma. *Neurol Med Chir (Tokyo)*. 2017;57:331-342.
2. Long W, Yi Y, Chen S, Cao Q, Zhao W, Liu Q. Potential new therapies for pediatric diffuse intrinsic pontine glioma. *Front Pharmacol*. 2017;8:495.
3. Berger MS, Edwards MS, LaMasters D, Davis RL, Wilson CB. Pediatric brain stem tumors: Radiographic, pathological, and clinical correlations. *Neurosurgery*. 1983;12:298-302.
4. Freeman CR, Farmer JP. Pediatric brain stem gliomas: A review. *Int J Radiat Oncol Biol Phys*. 1998;40:265-271.
5. Hargrave D, Bartels U, Bouffet E. Diffuse brainstem glioma in children: Critical review of clinical trials. *Lancet Oncol*. 2006;7:241-248.
6. Littman P, Jarrett P, Bilaniuk LT, et al. Pediatric brain stem gliomas. *Cancer*. 1980;45:2787-2792.
7. Ostrom QT, de Blank PM, Kruchko C, et al. Alex's Lemonade Stand Foundation infant and childhood primary brain and central nervous system tumors diagnosed in the United States in 2007-2011. *Neuro Oncol*. 2015;16:x1-x36.
8. Epstein F. A staging system for brain stem gliomas. *Cancer*. 1985;56:1804-1806.
9. Recinos PF, Sciubba DM, Jallo GI. Brainstem tumors: Where are we today? *Pediatr Neurosurg*. 2007;43:192-201.

10. Albright AL, Packer RJ, Zimmerman R, Rorke LB, Boyett J, Hammond GD. Magnetic resonance scans should replace biopsies for the diagnosis of diffuse brain stem gliomas: A report from the children's cancer group. *Neurosurgery*. 1993;33:1026-1029. discussion 1029-1030.
11. Barkovich AJ, Krischer J, Kun LE, et al. Brain stem gliomas: A classification system based on magnetic resonance imaging. *Pediatr Neurosurg*. 1990;16:73-83.
12. Donaldson SS, Laningham F, Fisher PG. Advances toward an understanding of brainstem gliomas. *J Clin Oncol*. 2006;24:1266-1272.
13. Fischbein NJ, Prados MD, Wara W, Russo C, Edwards MS, Barkovich AJ. Radiologic classification of brain stem tumors: Correlation of magnetic resonance imaging appearance with clinical outcome. *Pediatr Neurosurg*. 1996;24:9-23.
14. Vanan MI, Eisenstat DD. DIPG in children - What can we learn from the past? *Front Oncol*. 2015;5:237.
15. Freeman CR, Perilongo G. Chemotherapy for brain stem gliomas. *Childs Nerv Syst*. 1999;15:545-553.
16. Maria BL, Rehder K, Eskin TA, et al. Brainstem glioma: I. Pathology, clinical features, and therapy. *J Child Neurol*. 1993;8:112-128.
17. Robison NJ, Kieran MW. Diffuse intrinsic pontine glioma: A reassessment. *J Neurooncol*. 2014;119:7-15.
18. Allen J, Siffert J, Donahue B, et al. A phase I/II study of carboplatin combined with hyperfractionated radiotherapy for brainstem gliomas. *Cancer*. 1999;86:1064-1069.
19. Freeman CR, Krischer J, Sanford RA, Burger PC, Cohen M, Norris D. Hyperfractionated radiotherapy in brain stem tumors: Results of a Pediatric Oncology Group study. *Int J Radiat Oncol Biol Phys*. 1988;15:311-318.
20. Freeman CR, Krischer J, Sanford RA, et al. Hyperfractionated radiation therapy in brain stem tumors. Results of treatment at the 7020 cGy dose level of Pediatric Oncology Group study #8495. *Cancer*. 1991;68:474-481.
21. Freeman CR, Krischer JP, Sanford RA, et al. Final results of a study of escalating doses of hyperfractionated radiotherapy in brain stem tumors in children: A Pediatric Oncology Group study. *Int J Radiat Oncol Biol Phys*. 1993;27:197-206.
22. Hankinson TC, Patibandla MR, Green A, et al. Hypofractionated radiotherapy for children with diffuse intrinsic pontine gliomas. *Pediatr Blood Cancer*. 2016;63:716-718.
23. Janssens GO, Gidding CE, Van Lindert EJ, et al. The role of hypofractionation radiotherapy for diffuse intrinsic brainstem glioma in children: A pilot study. *Int J Radiat Oncol Biol Phys*. 2009;73:722-726.
24. Janssens GO, Jansen MH, Lauwers SJ, et al. Hypofractionation vs conventional radiation therapy for newly diagnosed diffuse intrinsic pontine glioma: A matched-cohort analysis. *Int J Radiat Oncol Biol Phys*. 2013;85:315-320.
25. Kilburn LB, Kocak M, Baxter P, et al. A pediatric brain tumor consortium phase II trial of capecitabine rapidly disintegrating tablets with concomitant radiation therapy in children with newly diagnosed diffuse intrinsic pontine gliomas. *Pediatr Blood Cancer*. 2018;65.
26. Kretschmar CS, Tarbell NJ, Barnes PD, Krischer JP, Burger PC, Kun L. Pre-irradiation chemotherapy and hyperfractionated radiation therapy 66 Gy for children with brain stem tumors. A phase II study of the Pediatric Oncology Group, Protocol 8833. *Cancer*. 1993;72:1404-1413.
27. Macy ME, Kieran MW, Chi SN, et al. A pediatric trial of radiation/cetuximab followed by irinotecan/cetuximab in newly diagnosed diffuse pontine gliomas and high-grade astrocytomas: A Pediatric Oncology Experimental Therapeutics Investigators' Consortium study. *Pediatr Blood Cancer*. 2017;64.
28. Massimino M, Spreafico F, Biassoni V, et al. Diffuse pontine gliomas in children: Changing strategies, changing results? A mono-institutional 20-year experience. *J Neurooncol*. 2008;87:355-361.
29. Negretti L, Bouchireb K, Levy-Piedbois C, et al. Hypofractionated radiotherapy in the treatment of diffuse intrinsic pontine glioma in children: A single institution's experience. *J Neurooncol*. 2011;104:773-777.
30. Packer RJ, Boyett JM, Zimmerman RA, et al. Outcome of children with brain stem gliomas after treatment with 7800 cGy of hyperfractionated radiotherapy. A Childrens Cancer Group phase I/II trial. *Cancer*. 1994;74:1827-1834.
31. Vallero SG, Bertin D, Basso ME, Pittana LS, Mussano A, Fagioli F. Diffuse intrinsic pontine glioma in children and adolescents: A single-center experience. *Childs Nerv Syst*. 2014;30:1061-1066.
32. Walter AW, Gajjar A, Ochs JS, et al. Carboplatin and etoposide with hyperfractionated radiotherapy in children with newly diagnosed diffuse pontine gliomas: A phase I/II study. *Med Pediatr Oncol*. 1998;30:28-33.
33. Zaghloul MS, Eldebawy E, Ahmed S, et al. Hypofractionated conformal radiotherapy for pediatric diffuse intrinsic pontine glioma (DIPG): A randomized controlled trial. *Radiother Oncol*. 2014;111:35-40.
34. Warren KE. Diffuse intrinsic pontine glioma: Poised for progress. *Front Oncol*. 2012;2:205.
35. Pincus DW, Richter EO, Yachnis AT, Bennett J, Bhatti MT, Smith A. Brainstem stereotactic biopsy sampling in children. *J Neurosurg*. 2006;104:108-114.
36. Roujeau T, Machado G, Garnett MR, et al. Stereotactic biopsy of diffuse pontine lesions in children. *J Neurosurg*. 2007;107:1-4.
37. Broniscer A, Iacono L, Chintagumpala M, et al. Role of temozolomide after radiotherapy for newly diagnosed diffuse brainstem glioma in children: Results of a multiinstitutional study (SJHG-98). *Cancer*. 2005;103:133-139.
38. Kim CY, Kim SK, Phi JH, et al. A prospective study of temozolomide plus thalidomide during and after radiation therapy for pediatric diffuse pontine gliomas: Preliminary results of the Korean Society for Pediatric Neuro-oncology study. *J Neurooncol*. 2010;100:193-198.
39. Massimino M, Biassoni V, Miceli R, et al. Results of nimotuzumab and vinorelbine, radiation and re-irradiation for diffuse pontine glioma in childhood. *J Neurooncol*. 2014;118:305-312.
40. Yamasaki F, Kurisu K, Kajiwaru Y, et al. Magnetic resonance spectroscopic detection of lactate is predictive of a poor prognosis in patients with diffuse intrinsic pontine glioma. *Neuro Oncol*. 2011;13:791-801.
41. Broniscer A, Laningham FH, Sanders RP, Kun LE, Ellison DW, Gajjar A. Young age may predict a better outcome for children with diffuse pontine glioma. *Cancer*. 2008;113:566-572.
42. Mandell LR, Kadota R, Freeman C, et al. There is no role for hyperfractionated radiotherapy in the management of children with newly diagnosed diffuse intrinsic brainstem tumors: Results of a Pediatric Oncology Group phase III trial comparing conventional vs. hyperfractionated radiotherapy. *Int J Radiat Oncol Biol Phys*. 1999;43:959-964.
43. Zaghloul MS, Akoush H, Ahmed S, et al. Hypofractionated radiation for pediatric diffuse intrinsic pontine glioma (DIPG): Younger children have better survival. *Int J Radiat Oncol Biol Phys*. 2018;101:1008-1009.
44. Bailey S, Howman A, Wheatley K, et al. Diffuse intrinsic pontine glioma treated with prolonged temozolomide and radiotherapy—Results of a United Kingdom phase II trial (CNS 2007 04). *Eur J Cancer*. 2013;49:3856-3862.
45. Bernier-Chastagner V, Grill J, Doz F, et al. Topotecan as a radiosensitizer in the treatment of children with malignant diffuse brainstem gliomas: Results of a French Society of Paediatric Oncology phase II study. *Cancer*. 2005;104:2792-2797.

46. Broniscer A, Baker JN, Tagen M, et al. Phase I study of vandetanib during and after radiotherapy in children with diffuse intrinsic pontine glioma. *J Clin Oncol*. 2010;28:4762-4768.
47. Broniscer A, Baker SD, Wetmore C, et al. Phase I trial, pharmacokinetics, and pharmacodynamics of vandetanib and dasatinib in children with newly diagnosed diffuse intrinsic pontine glioma. *Clin Cancer Res*. 2013;19:3050-3058.
48. Calmon R, Puget S, Varlet P, et al. Multimodal magnetic resonance imaging of treatment-induced changes to diffuse infiltrating pontine gliomas in children and correlation to patient progression-free survival. *Int J Radiat Oncol Biol Phys*. 2017;99:476-485.
49. Chassot A, Canale S, Varlet P, et al. Radiotherapy with concurrent and adjuvant temozolomide in children with newly diagnosed diffuse intrinsic pontine glioma. *J Neurooncol*. 2012;106:399-407.
50. Cohen KJ, Heideman RL, Zhou T, et al. Temozolomide in the treatment of children with newly diagnosed diffuse intrinsic pontine gliomas: A report from the children's oncology group. *Neuro Oncol*. 2011;13:410-416.
51. Doz F, Neuenschwander S, Bouffet E, et al. Carboplatin before and during radiation therapy for the treatment of malignant brain stem tumours: A study by the Societe Francaise d'Oncologie Pediatrique. *Eur J Cancer*. 2002;38:815-819.
52. Felix FH, de Araujo OL, da Trindade KM, Trompieri NM, Fontenele JB. Retrospective evaluation of the outcomes of children with diffuse intrinsic pontine glioma treated with radiochemotherapy and valproic acid in a single center. *J Neurooncol*. 2014;116:261-266.
53. Greenberg ML, Fisher PG, Freeman C, et al. Etoposide, vincristine, and cyclosporin a with standard-dose radiation therapy in newly diagnosed diffuse intrinsic brainstem gliomas: A Pediatric Oncology Group phase I study. *Pediatr Blood Cancer*. 2005;45:644-648.
54. Hummel TR, Salloum R, Drissi R, et al. A pilot study of bevacizumab-based therapy in patients with newly diagnosed high-grade gliomas and diffuse intrinsic pontine gliomas. *J Neurooncol*. 2016;127:53-61.
55. Jalali R, Raut N, Arora B, et al. Prospective evaluation of radiotherapy with concurrent and adjuvant temozolomide in children with newly diagnosed diffuse intrinsic pontine glioma. *Int J Radiat Oncol Biol Phys*. 2010;77:113-118.
56. Kebudi R, Cakir FB, Agaoglu FY, Gorgun O, Ayan I, Darendeliler E. Pediatric diffuse intrinsic pontine glioma patients from a single center. *Childs Nerv Syst*. 2013;29:583-588.
57. Korones DN, Fisher PG, Kretschmar C, et al. Treatment of children with diffuse intrinsic brain stem glioma with radiotherapy, vincristine and oral VP-16: A Children's Oncology Group phase II study. *Pediatr Blood Cancer*. 2008;50:227-230.
58. Porkholm M, Valanne L, Lönnqvist T, et al. Radiation therapy and concurrent topotecan followed by maintenance triple anti-angiogenic therapy with thalidomide, etoposide, and celecoxib for pediatric diffuse intrinsic pontine glioma. *Pediatr Blood Cancer*. 2014;61:1603-1609.
59. Rizzo D, Scalzone M, Ruggiero A, et al. Temozolomide in the treatment of newly diagnosed diffuse brainstem glioma in children: A broken promise? *J Chemother*. 2015;27:106-110.
60. Sandri A, Sardi N, Genitori L, et al. Diffuse and focal brain stem tumors in childhood: Prognostic factors and surgical outcome. Experience in a single institution. *Childs Nerv Syst*. 2006;22:1127-1135.
61. Sanghavi SN, Needle MN, Krailo MD, Geyer JR, Ater J, Mehta MP. A phase I study of topotecan as a radiosensitizer for brainstem glioma of childhood: First report of the Children's Cancer Group-0952. *Neuro Oncol*. 2003;5:8-13.
62. Sirachainan N, Pakakasama S, Visudithbhan A, et al. Concurrent radiotherapy with temozolomide followed by adjuvant temozolomide and cis-retinoic acid in children with diffuse intrinsic pontine glioma. *Neuro Oncol*. 2008;10:577-582.
63. Veldhuijzen van Zanten SEM, El-Khouly FE, Jansen MHA, et al. A phase I/II study of gemcitabine during radiotherapy in children with newly diagnosed diffuse intrinsic pontine glioma. *J Neurooncol*. 2017;135:307-315.
64. Wolff JE, Driever PH, Erdlenbruch B, et al. Intensive chemotherapy improves survival in pediatric high-grade glioma after gross total resection: Results of the HIT-GBM-C protocol. *Cancer*. 2010;116:705-712.
65. Wolff JE, Westphal S, Mölenkamp G, et al. Treatment of paediatric pontine glioma with oral trophosphamide and etoposide. *Br J Cancer*. 2002;87:945-949.
66. Zaky W, Wellner M, Brown RJ, Blüml S, Finlay JL, Dhall G. Treatment of children with diffuse intrinsic pontine gliomas with chemoradiotherapy followed by a combination of temozolomide, irinotecan, and bevacizumab. *Pediatr Hematol Oncol*. 2013;30:623-632.
67. Lewis J, Lucraft H, Gholkar A. UKCCSG study of accelerated radiotherapy for pediatric brain stem gliomas. United Kingdom Childhood Cancer Study Group. *Int J Radiat Oncol Biol Phys*. 1997;38:925-929.
68. Packer RJ, Boyett JM, Zimmerman RA, et al. Hyperfractionated radiation therapy (72 Gy) for children with brain stem gliomas. A Childrens Cancer Group phase I/II trial. *Cancer*. 1993;72:1414-1421.
69. Bradley KA, Zhou T, McNall-Knapp RY, et al. Motexafin-gadolinium and involved field radiation therapy for intrinsic pontine glioma of childhood: A Children's Oncology Group phase 2 study. *Int J Radiat Oncol Biol Phys*. 2013;85:e55-e60.
70. Cohen KJ, Gibbs IC, Fisher PG, Hayashi RJ, Macy ME, Gore L. A phase I trial of arsenic trioxide chemoradiotherapy for infiltrating astrocytomas of childhood. *Neuro Oncol*. 2013;15:783-787.
71. Frappaz D, Schell M, Thiesse P, et al. Preradiation chemotherapy may improve survival in pediatric diffuse intrinsic brainstem gliomas: Final results of BSG 98 prospective trial. *Neuro Oncol*. 2008;10:599-607.
72. Marcus KJ, Dutton SC, Barnes P, et al. A phase I trial of etanidazole and hyperfractionated radiotherapy in children with diffuse brainstem glioma. *Int J Radiat Oncol Biol Phys*. 2003;55:1182-1185.
73. Michalski A, Bouffet E, Taylor RE, et al. The addition of high-dose tamoxifen to standard radiotherapy does not improve the survival of patients with diffuse intrinsic pontine glioma. *J Neurooncol*. 2010;100:81-88.
74. Turner CD, Chi S, Marcus KJ, et al. Phase II study of thalidomide and radiation in children with newly diagnosed brain stem gliomas and glioblastoma multiforme. *J Neurooncol*. 2007;82:95-101.
75. MacDonald TJ, Aguilera D, Kramm CM. Treatment of high-grade glioma in children and adolescents. *Neuro Oncol*. 2011;13:1049-1058.
76. Lassaletta A, Strother D, Laperriere N, et al. Reirradiation in patients with diffuse intrinsic pontine gliomas: The Canadian experience. *Pediatr Blood Cancer*. 2018;65:e26988.
77. Janssens GO, Gandola L, Bolle S, et al. Survival benefit for patients with diffuse intrinsic pontine glioma (DIPG) undergoing re-irradiation at first progression: A matched-cohort analysis on behalf of the SIOP-E-HGG/DIPG working group. *Eur J Cancer*. 2017;73:38-47.
78. Jones C, Karajannis MA, Jones DTW, et al. Pediatric high-grade glioma: Biologically and clinically in need of new thinking. *Neuro Oncol*. 2017;19:153-161.
79. Karremann M, Gielen GH, Hoffmann M, et al. Diffuse high-grade gliomas with H3 K27M mutations carry a dismal prognosis independent of tumor location. *Neuro Oncol*. 2018;20:123-131.
80. Bender S, Tang Y, Lindroth AM, et al. Reduced H3K27me3 and DNA hypomethylation are major drivers of gene expression in K27M mutant pediatric high-grade gliomas. *Cancer Cell*. 2013;24:660-672.

81. Lewis PW, Müller MM, Koletsky MS, et al. Inhibition of PRC2 activity by a gain-of-function H3 mutation found in pediatric glioblastoma. *Science*. 2013;340:857-861.
82. Mohammad F, Weissmann S, Leblanc B, et al. EZH2 is a potential therapeutic target for H3K27M-mutant pediatric gliomas. *Nat Med*. 2017;23:483-492.
83. Piunti A, Hashizume R, Morgan MA, et al. Therapeutic targeting of polycomb and BET bromodomain proteins in diffuse intrinsic pontine gliomas. *Nat Med*. 2017;23:493-500.
84. Bayin NS, Modrek AS, Placantonakis DG. Glioblastoma stem cells: Molecular characteristics and therapeutic implications. *World J Stem Cells*. 2014;6:230-238.
85. Funato K, Major T, Lewis PW, Allis CD, Tabar V. Use of human embryonic stem cells to model pediatric gliomas with H3.3K27M histone mutation. *Science*. 2014;346:1529-1533.
86. Nagaraja S, Vitanza NA, Woo PJ, et al. Transcriptional dependencies in diffuse intrinsic pontine glioma. *Cancer Cell*. 2017;31:635-652.e6.
87. Hashizume R, Andor N, Ihara Y, et al. Pharmacologic inhibition of histone demethylation as a therapy for pediatric brainstem glioma. *Nat Med*. 2014;20:1394-1396.
88. Wiese M, Schill F, Sturm D, et al. No significant cytotoxic effect of the EZH2 inhibitor tazemetostat (EPZ-6438) on pediatric glioma cells with wildtype histone 3 or mutated histone 3.3. *Klin Padiatr*. 2016;228:113-117.
89. Cordero FJ, Huang Z, Grenier C, et al. Histone H3.3K27M represses p16 to accelerate gliomagenesis in a murine model of DIPG. *Mol Cancer Res*. 2017;15:1243-1254.
90. Grasso CS, Tang Y, Truffaux N, et al. Functionally defined therapeutic targets in diffuse intrinsic pontine glioma. *Nat Med*. 2015;21:827.
91. Chan KM, Fang D, Gan H, et al. The histone H3.3K27M mutation in pediatric glioma reprograms H3K27 methylation and gene expression. *Genes Dev*. 2013;27:985-990.
92. Taylor IC, Hütt-Cabezas M, Brandt WD, et al. Disrupting notch slows diffuse intrinsic pontine glioma growth, enhances radiation sensitivity, and shows combinatorial efficacy with bromodomain inhibition. *J Neuropathol Exp Neurol*. 2015;74:778-790.
93. Hennika T, Hu G, Olaciregui NG, et al. Pre-clinical study of panobinostat in xenograft and genetically engineered murine diffuse intrinsic pontine glioma models. *PLoS One*. 2017;12:e0169485.
94. Ladra MM, MacDonald SM, Terezakis SA. Proton therapy for central nervous system tumors in children. *Pediatr Blood Cancer*. 2018;65:e27046.
95. Calmon R, Puget S, Varlet P, et al. Cerebral blood flow changes after radiation therapy identifies pseudo-progression in diffuse intrinsic pontine gliomas. *Neuro Oncol*. 2018;20:994-1002.
96. Freese C, Takiar V, Fouladi M, DeWire M, Breneman J, Pater L. Radiation and subsequent reirradiation outcomes in the treatment of diffuse intrinsic pontine glioma and a systematic review of the reirradiation literature. *Pract Radiat Oncol*. 2017;7:86-92.
97. Bayoumi Y, Sabbagh AJ, Mohamed R, et al. Clinicopathological features and treatment outcomes of brain stem gliomas in saudi population. *World J Clin Oncol*. 2014;5:1060-1067.
98. Garzon M, García-Fructuoso G, Guillén A, Suñol M, Mora J, Cruz O. Brain stem tumors in children and adolescents: Single institutional experience. *Childs Nerv Syst*. 2013;29:1321-1331.
99. Warren K, Bent R, Wolters PL, et al. A phase 2 study of pegylated interferon alpha-2b (peg-intron(r)) in children with diffuse intrinsic pontine glioma. *Cancer*. 2012;118:3607-3613.
100. Steffen-Smith EA, Shih JH, Hipp SJ, Bent R, Warren KE. Proton magnetic resonance spectroscopy predicts survival in children with diffuse intrinsic pontine glioma. *J Neurooncol*. 2011;105:365-373.
101. Bouffet E, Raquin M, Doz F, et al. Radiotherapy followed by high dose busulfan and thiotepa: A prospective assessment of high dose chemotherapy in children with diffuse pontine gliomas. *Cancer*. 2000;88:685-692.
102. Aquino-Parsons C, Hukin J, Green A. Concurrent carbogen and radiation therapy in children with high-risk brainstem gliomas. *Pediatr Blood Cancer*. 2008;50:397-399.