

CORRECTION

Correction to: Posttraumatic acute choroidopathy

Özlem Dikmetas · Annegret Abaza · Faik Gelisken

Published online: 26 July 2018
© Springer Nature B.V. 2018

Correction to: Int Ophthalmol

<https://doi.org/10.1007/s10792-017-0810-1>

In the original publication, Figure 2 was published incorrectly. The correct version is given in this correction (Fig. 2).

A1 The original article can be found online at

A2 <https://doi.org/10.1007/s10792-017-0810-1>.

A3 Ö. Dikmetas

A4 Department of Ophthalmology, University of Kastamonu,

A5 Kastamonu, Turkey

A6 A. Abaza · F. Gelisken

A7 Department of Ophthalmology, Eberhard-Karls

A8 University, Tuebingen, Germany

A9 F. Gelisken (✉)

A10 Universitäts-Augenklinik, Elfriede-Aulhorn-Str. 7,

A11 72076 Tuebingen, Germany

A12 e-mail: faik.gelisken@med.uni-tuebingen.de

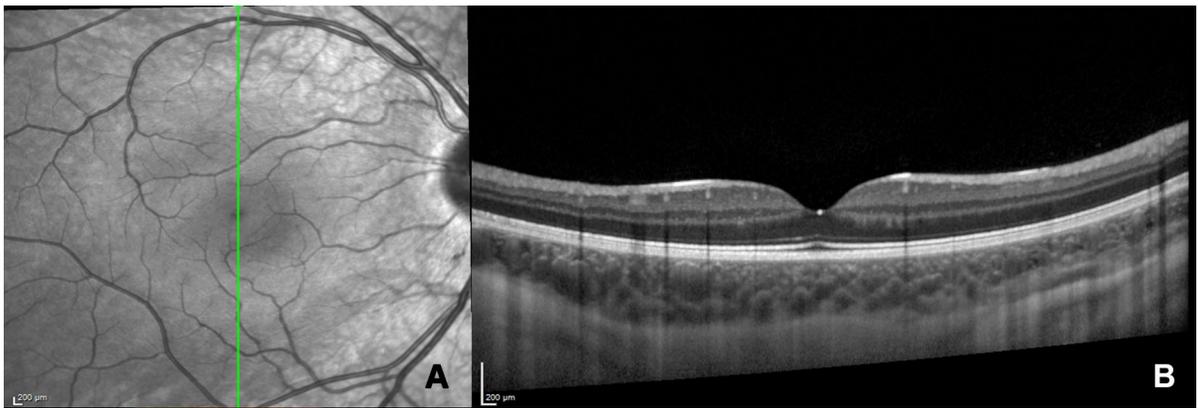

Fig. 2 **a** Infrared image of the right eye 6 months later. **b** OCT-EDI revealed a normal choroidal thickness of 277 μm. No separation of the Haller's layer was seen