

Fetal paroxysmal atrial fibrillation during transplacental therapy for supraventricular tachycardia



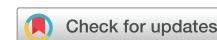

Takekazu Miyoshi, MD, PhD,^{*,†} Heima Sakaguchi, MD, PhD,[‡] Isao Shiraishi, MD, PhD,[‡] Jun Yoshimatsu, MD, PhD,^{*} Tomoaki Ikeda, MD, PhD[†]

From the ^{*}Department of Perinatology and Gynecology, National Cerebral and Cardiovascular Center, Suita, Japan, [†]Department of Obstetrics and Gynecology, Mie University, Tsu, Japan, and [‡]Department of Pediatric Cardiology, National Cerebral and Cardiovascular Center, Suita, Japan.

Introduction

Fetal arrhythmias present as an irregular cardiac rhythm and heart rate. Despite the theoretical advantage of fetoplacental circulation, rapid progression to hydrops is found in fetuses with tachyarrhythmia due to the limited heart rate reserve.¹ Accurate diagnosis is essential for appropriate management of fetal arrhythmias. Fetal cardiac rhythm and heart rate are assessed by using M-mode and pulsed wave Doppler echocardiography.² A recent scientific statement from the American Heart Association has recommended the antiarrhythmic treatment of fetal supraventricular tachyarrhythmia (SVT) when it is sustained $\geq 50\%$ of time monitored and/or is accompanied by fetal hydrops or ventricular dysfunction.³ For fetal SVT, which is the most common type of tachyarrhythmia, maternal administration of digoxin, sotalol, or flecainide is used in many centers.³ In our institution, digoxin is used as the first-choice therapy for SVT without fetal hydrops because of its relatively safe profile, its long history of use during pregnancy, and the familiarity with its use.

Atrial fibrillation is the most common arrhythmia in adults and is associated with an increased risk of mortality and morbidity.⁴ However, it has rarely been noted in fetuses.^{5–7} We describe a rare case of paroxysmal atrial fibrillation (PAF) after transplacental administration of digoxin for fetal SVT.

Case report

A 31-year-old woman, gravida 2, para 1, was referred to our institution at 30 weeks of gestation for fetal tachycardia. She had no complications and took no medications. Fetal

echocardiographic evaluation revealed a structurally normal heart, but moderate tricuspid regurgitation and ascites were observed (Voluson E8 ultrasound equipment, GE Medical Systems, Zipf, Austria). Cardiothoracic area ratio of 33%, reversed ductus venosus flow, and pulsatile flow in the umbilical vein were also found. Fetal arrhythmias were assessed using fetal echocardiography and cardiotocography. Doppler recordings of superior vena cava (SVC)–ascending aorta (aAo) flows showed incessant short ventriculoatrial (VA) SVT (Figure 1A). M-mode recordings showed 1:1 atrioventricular (AV) conduction with a ventricular rate of 215 beats per minute (bpm) (Figure 1B). The fetal baseline heart rate was not constant, fluctuating between 210 and 220 bpm on cardiotocography (Figure 1C).

After the transplacental administration of oral digoxin (0.75 mg/day), the maternal serum digoxin level increased to 0.9 ng/mL. Subsequently, the incidence of fetal tachyarrhythmia gradually decreased to less than 50% during monitoring, and there was no evidence of progression of fetal hydrops or ventricular dysfunction. Irregular bradycardia was intermittently detected by Doppler recording of SVC–aAo flow (Figure 2A). M-mode recording also showed irregular bradycardia; AV dissociation was present, with a ventricular rate of 70–90 bpm and an atrial rate of 40–50 bpm (Figure 2B). Detailed observation during M-mode recording showed the unique quivering of the atrial wall subsequent to a clear atrial contraction, suggesting PAF. Serial recordings using fetal echocardiography detected the transition between PAF and SVT (Supplemental Videos 1–3). The fetal baseline heart rate intermittently fluctuated between 70 and 215 bpm on cardiotocography (Figure 2C). On the 10th day after the transplacental administration of digoxin, complete cardioversion to sinus rhythm with a ventricular rate of 140 bpm was achieved, and fetal ascites resolved. Transplacental administration of digoxin was continued until delivery. A female infant weighing 2989 g was delivered at 38 weeks of gestation. The newborn's 1- and 5-minute Apgar scores were 9 and 9, respectively, and her umbilical artery blood pH was 7.29. Basal electrocardiography at birth

KEYWORDS Arrhythmia; Echocardiography; Fetal therapy; Paroxysmal atrial fibrillation; Prenatal diagnosis; Supraventricular tachycardia (Heart Rhythm Case Reports 2019;5:22–24)

The present study was supported by grant from the Japan Heart Foundation. **Address reprint requests and correspondence:** Dr Takekazu Miyoshi, Department of Perinatology and Gynecology, National Cerebral and Cardiovascular Center, 5-7-1 Fujishiro-dai, Suita, Osaka 565-8565, Japan. E-mail address: gomiyoshi0327@yahoo.co.jp.

KEY TEACHING POINTS

- Fetal paroxysmal atrial fibrillation (PAF) after transplacental administration of digoxin for supraventricular tachycardia is rare. Fetuses could tolerate the mild-to-moderate bradycardia caused by PAF.
- M-mode recordings are useful for detecting the unique quivering of the atrial wall specific to fetal PAF.
- Serial real-time M-mode recordings can complement pulsed wave Doppler echocardiography in assessing fetal arrhythmias in which atrial contractions are unable to generate effective cardiac output.

showed 120 bpm with sinus rhythm. No recurrence of arrhythmia was found after birth.

Discussion

Pulsed wave Doppler echocardiography has become the standard tool for the diagnosis of fetal arrhythmias.^{8,9} Simultaneous pulsed wave Doppler evaluation of SVC–aAo flow is used to examine the sequence and temporal relationship of blood flow events secondary to atrial and ventricular contractions.¹⁰ Atrial contraction (the retrograde A wave in the SVC) is the mechanical consequence of atrial depolarization, whereas the aortic ejection wave (V wave) is the mechanical consequence of the QRS complex. The diagnosis of fetal arrhythmias is made based on the relationship

between the A and V waves. Although fetal echocardiography is a mechanical rather than electrical assessment, serial Doppler echocardiography recordings are comparable to fetal magnetocardiography for the prenatal diagnosis of arrhythmias.¹¹ Furthermore, the Doppler approach provides functional assessment, which can help guide management. Chao and colleagues⁵ used pulsed wave Doppler and M-mode recordings to demonstrate atrial fibrillation manifesting as irregular atrial and ventricular contractions. Ventricular contraction occurs after maternal digitalization, allowing for the identification of rapid fibrillation waves after AV valve motion by Doppler echocardiography. Since digoxin depresses AV nodal conduction and prolongs the AV nodal refractory period, it might make the dyssynchrony between atrial and ventricular contraction more obvious. In our case, however, retrograde A and SVC waves during PAF were difficult to detect by pulsed wave Doppler echocardiography, because the atrial contractions associated with PAF did not result in effective cardiac output. In contrast, serial real-time M-mode recordings demonstrated the unique quivering of the atrial wall, which reflects the ineffective atrial contractions of PAF.

Since in adult cardiology digoxin is usually used to achieve rate control in patients with atrial fibrillation, it is unclear whether digoxin could induce fetal atrial fibrillation. To our knowledge, there are no reports of fetal atrial fibrillation occurring with other antiarrhythmic agents such as flecainide and sotalol. There are cases in which fetal SVT and atrial flutter or fibrillation coexist. Thus, we speculate that treating SVT with digoxin might have resulted in latent atrial fibrillation.

Incessant fetal tachyarrhythmias are associated with a high incidence of fetal hydrops, a preterminal manifestation of cardiovascular decompensation.¹ Pulsed wave Doppler

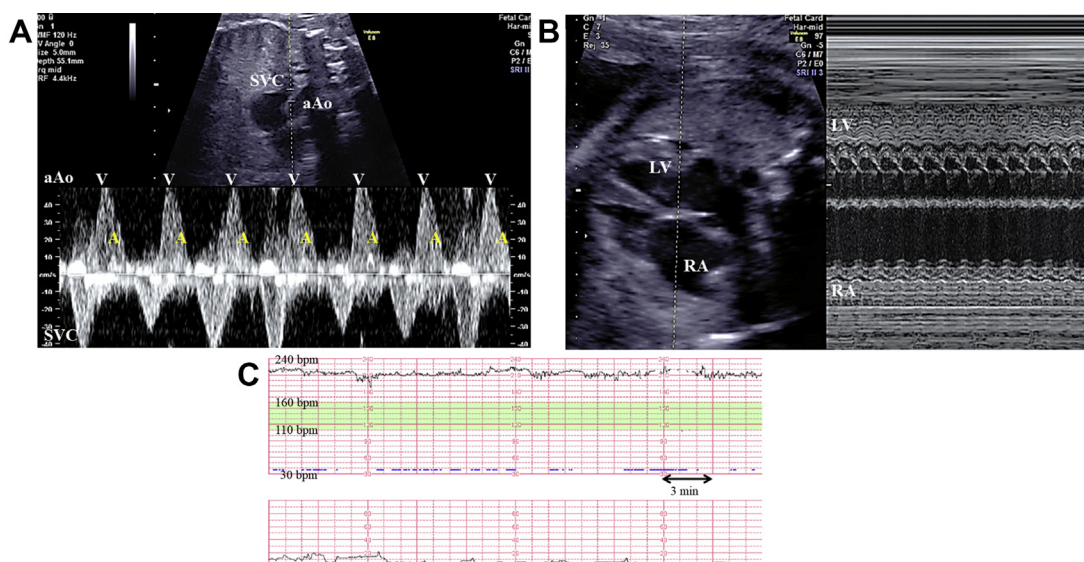

Figure 1 Supraventricular tachyarrhythmia (SVT). Sustained SVT was confirmed by Doppler and M-mode recordings at 30 weeks of gestation. **A:** Doppler recording of superior vena cava (SVC)–ascending aorta (aAo) flow showed short ventriculoatrial (VA) tachycardia (VA/atrioventricular [AV] ratio = 0.44) with a ventricular rate of 215 beats per minute (bpm). **B:** M-mode recording using a 4-chamber view showed 1:1 AV conduction with a ventricular rate of 215 bpm. **C:** Fetal baseline heart rate varied between 210 and 220 bpm on cardiotocography. A indicates the retrograde A wave in the SVC corresponding to atrial contraction. V indicates the aortic ejection wave (V wave). LV = left ventricle; RA = right atrium.

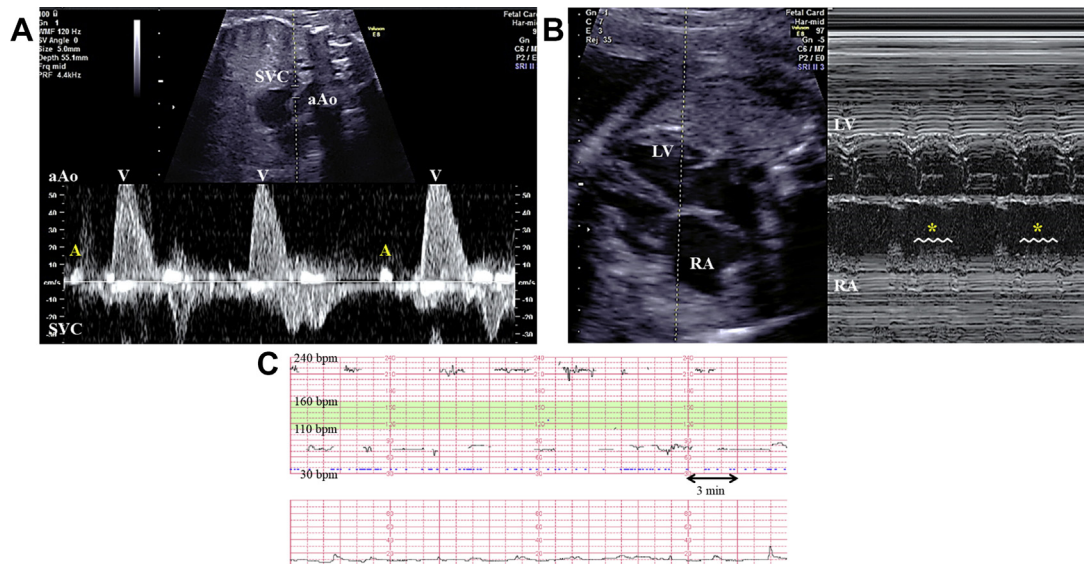

Figure 2 Paroxysmal atrial fibrillation (PAF). PAF was confirmed by M-mode recording at 30 weeks of gestation. **A:** Doppler recording of superior vena cava (SVC)–ascending aorta (aAo) flow showed irregular bradycardia with a ventricular rate of 70–90 beats per minute (bpm). The A wave frequently disappeared. **B:** M-mode recording using a 4-chamber view also showed irregular bradycardia. Atrioventricular dissociation was present, with a ventricular rate of 70–90 bpm and an atrial rate of 40–50 bpm. After a clear atrial contraction, the unique quivering of the atrial wall (*) was observed, suggesting PAF. **C:** Fetal baseline heart rate intermittently fluctuated between 70 and 215 bpm on cardiotocography. LV = left ventricle; RA = right atrium.

analysis of ventricular diastolic filling in fetuses suggests that the myocardium is stiffer than during childhood and adulthood.¹² Thus, the fetal heart behaves like an older heart with little cardiac reserve. In this case, fetal ascites developed owing to elevation of right atrial pressure during incessant SVT, whereas it gradually resolved when the ventricular rate fell to 70–90 bpm during PAF. This indicates that mild-to-moderate bradycardia was able to maintain fetal circulation. However, since hemodynamics are unstable, especially in fetuses with SVT and hydrops, serial assessments including ventricular valve regurgitation, effusion, and venous Doppler findings are required.

Conclusion

We described a rare case of PAF after transplacental administration of digoxin for fetal SVT. Fetuses could tolerate the mild-to-moderate bradycardia caused by PAF. M-mode recordings were useful for detecting the unique quivering of the atrial wall specific to PAF. Thus, serial real-time M-mode recordings can complement pulsed wave Doppler echocardiography in assessing fetal arrhythmias in which atrial contractions are unable to generate effective cardiac output.

Appendix

Supplementary data

Supplementary data associated with this article can be found in the online version at <https://doi.org/10.1016/j.hrcr.2018.10.004>.

References

1. Naheed ZJ, Strasburger JF, Deal BJ, Benson DW Jr, Gidding SS. Fetal tachycardia: mechanisms and predictors of hydrops fetalis. *J Am Coll Cardiol* 1996; 27:1736–1740.
2. Hornberger LK, Sahn DJ. Rhythm abnormalities of the fetus. *Heart* 2007; 93:1294–1300.
3. Donofrio MT, Moon-Grady AJ, Hornberger LK, et al. American Heart Association Adults With Congenital Heart Disease Joint Committee of the Council on Cardiovascular Disease in the Young and Council on Clinical Cardiology, Council on Cardiovascular Surgery and Anesthesia, and Council on Cardiovascular and Stroke Nursing. Diagnosis and treatment of fetal cardiac disease: a scientific statement from the American Heart Association. *Circulation* 2014; 129:2183–2242.
4. Rahman F, Wang N, Yin X, Ellinor PT, Lubitz SA, LeLorier PA, McManus DD, Sullivan LM, Seshadri S, Vasan RS, Benjamin EJ, Magnani JW. Atrial flutter: clinical risk factors and adverse outcomes in the Framingham Heart Study. *Heart Rhythm* 2016;13:233–240.
5. Chao RC, Ho ES, Hsieh KS. Fetal atrial flutter and fibrillation: prenatal echocardiographic detection and management. *Am Heart J* 1992;124:1095–1098.
6. Belhassen B, Pauzner D, Blieden L, Sherez J, Zinger A, David M, Muhlbauser B, Laniado S. Intrauterine and postnatal atrial fibrillation in the Wolff-Parkinson-White syndrome. *Circulation* 1982;66:1124–1128.
7. Baldi C, Capece G, Di Muro MR, Tajani E, De Cristofaro M, Ianniruberto A. Fetal atrial fibrillation: in utero detection with real-time directed M-mode echocardiography. *J Clin Ultrasound* 1990;18:185–187.
8. Fouron JC, Proulx F, Miró J, Gosselin J. Doppler and M-mode ultrasonography to time fetal atrial and ventricular contractions. *Obstet Gynecol* 2000;96:732–736.
9. Steinfeld L, Rappaport HL, Rossbach HC, Martinez E. Diagnosis of fetal arrhythmias using echocardiographic and Doppler techniques. *J Am Coll Cardiol* 1986; 8:1425–1433.
10. Matta MJ, Cuneo BF. Doppler echocardiography for managing fetal cardiac arrhythmia. *Clin Obstet Gynecol* 2010;53:899–914.
11. Miyoshi T, Sakaguchi H, Shiraishi I, Yoshimatsu Y, Ikeda T. Potential utility of pulsed Doppler for prenatal diagnosis of fetal ventricular tachycardia secondary to long QT syndrome. *Ultrasound Obstet Gynecol* 2018;51:697–699.
12. Reed KL, Sahn DJ, Scagnelli S, Anderson CF, Shenker L. Doppler echocardiographic studies of diastolic function in the human fetal heart: changes during gestation. *J Am Coll Cardiol* 1986;8:391–395.