

Correction to: Sonographic evaluation of uncommonly assessed upper extremity peripheral nerves: anatomy, technique, and clinical syndromes

Jonathan M. Youngner¹ · Kulia Matsuo¹ · Tom Grant¹ · Ankur Garg¹ · Jonathan Samet^{1,2} · Imran M. Omar¹

Published online: 30 July 2018
© ISS 2018

Correction to: Skeletal Radiology

<https://doi.org/10.1007/s00256-018-3028-z>

The original version of this article unfortunately contained a mistake. Fig. 13a (Anatomy of the Ulnar Digital nerve of the Thumb) as originally published, erroneously depicts the ulnar digital nerve of the thumb as a branch of the ulnar nerve. The below illustration correctly depicts the ulnar digital nerve of the thumb as arising from the median nerve.

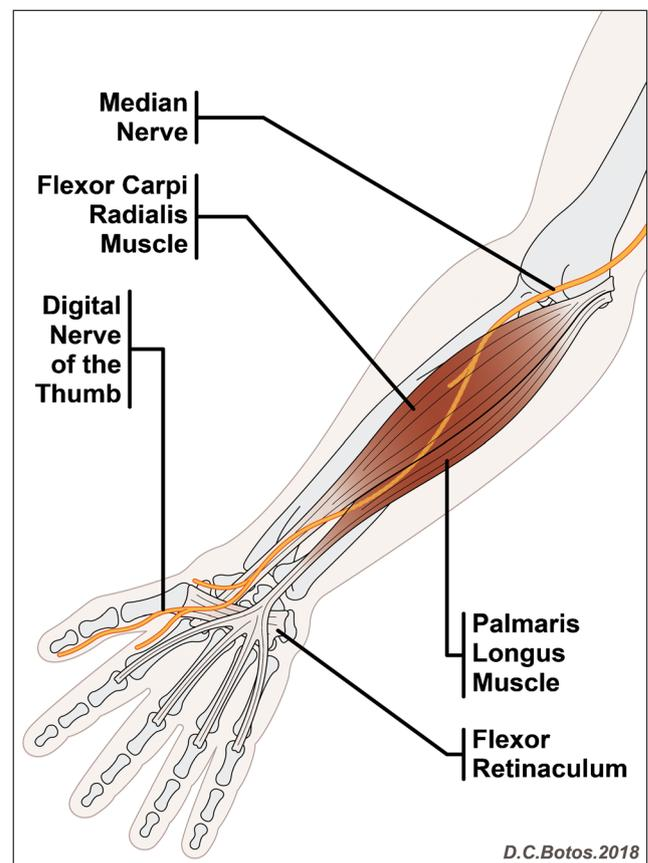

Fig. 13

The online version of the original article can be found at <https://doi.org/10.1007/s00256-018-3028-z>

✉ Jonathan M. Youngner
jonathan.youngner@northwestern.edu

¹ Department of Radiology, Feinberg School of Medicine, Northwestern University, 676 N. St. Clair St. Ste 800, Chicago, IL 60616, USA

² Department of Radiology, Lurie Children's Hospital, Chicago, IL, USA