



CT radiomics may predict the grade of pancreatic neuroendocrine tumors: a multicenter study

Dongsheng Gu^{1,2} · Yabin Hu^{3,4} · Hui Ding⁴ · Jingwei Wei^{1,2} · Ke Chen⁵ · Hao Liu⁶ · Mengsu Zeng³ · Jie Tian^{1,2,7,8} 

Received: 19 September 2018 / Revised: 6 March 2019 / Accepted: 15 March 2019 / Published online: 21 June 2019
© European Society of Radiology 2019

Abstract

Objective To develop and validate a radiomics-based nomogram for preoperatively predicting grade 1 and grade 2/3 tumors in patients with pancreatic neuroendocrine tumors (PNETs).

Methods One hundred thirty-eight patients derived from two institutions with pathologically confirmed PNETs (104 in the training cohort and 34 in the validation cohort) were included in this retrospective study. A total of 853 radiomic features were extracted from arterial and portal venous phase CT images respectively. Minimum redundancy maximum relevance and random forest methods were adopted for the significant radiomic feature selection and radiomic signature construction. A fusion radiomic signature was generated by combining both the single-phase signatures. The nomogram based on a comprehensive model incorporating the clinical risk factors and the fusion radiomic signature was established, and decision curve analysis was applied for clinical use.

Results The fusion radiomic signature has significant association with histologic grade ($p < 0.001$). The nomogram integrating independent clinical risk factor tumor margin and fusion radiomic signature showed strong discrimination with an area under the curve (AUC) of 0.974 (95% CI 0.950–0.998) in the training cohort and 0.902 (95% CI 0.798–1.000) in the validation cohort with good calibration. Decision curve analysis verified the clinical usefulness of the predictive nomogram.

Conclusion We proposed a comprehensive nomogram consisting of tumor margin and fusion radiomic signature as a powerful tool to predict grade 1 and grade 2/3 PNET preoperatively and assist the clinical decision-making for PNET patients.

Key Points

- Radiomic signature has strong discriminatory ability for the histologic grade of PNETs.
- Arterial and portal venous phase CT imaging are complementary for the prediction of PNET grading.
- The comprehensive nomogram outperformed clinical factors in assisting therapy strategy in PNET patients.

Keywords Neoplasm grading · Pancreas · Neuroendocrine tumor · Radiomics · CT

*Dongsheng Gu and Yabin Hu have contributed equally to this study.

Electronic supplementary material The online version of this article (<https://doi.org/10.1007/s00330-019-06176-x>) contains supplementary material, which is available to authorized users.

✉ Mengsu Zeng
zengmengsu@outlook.com

✉ Jie Tian
tian@ieee.org

¹ Key Laboratory of Molecular Imaging, Institute of Automation, Chinese Academy of Sciences, No. 95 East Zhongguancun Road, Beijing 100190, China

² University of Chinese Academy of Sciences, Beijing 100049, China

³ Department of Radiology, Zhongshan Hospital, Fudan University and Shanghai Institute of Medical Imaging, 180 Fenglin Rd., Shanghai 200032, China

⁴ Department of Radiology, Affiliated Hospital (Laoshan hospital) of Qingdao University, Qingdao 266061, Shandong, China

⁵ Department of Pathology, Zhongshan Hospital, Fudan University, Shanghai 200032, China

⁶ Department of Radiology, Central Hospital of ZiBo, Shandong 255036, China

⁷ Beijing Advanced Innovation Center for Big Data-Based Precision Medicine, School of Medicine, Beihang University, Beijing 100191, China

⁸ Engineering Research Center of Molecular and Neuro Imaging of Ministry of Education, School of Life Science and Technology, Xidian University, Xi'an, Shanxi 710126, China

Abbreviations

ACC	Accuracy
AFP	α -Fetoprotein
AUC	Area under the curve
CA199	Carbohydrate antigen 19-9
CEA	Carcinoembryonic antigen
CI	Confidence interval
CT	Computed tomography
DMPD	Dilatation of the main pancreatic duct
GLCM	Gray level co-occurrence matrix
GLDM	Gray level dependence matrix
GLRLM	Gray level run length matrix
GLSZM	Gray level size zone matrix
ICCs	Intra- and inter-class correlation coefficient
MR	Magnetic resonance
MRMR	Minimum redundancy maximum relevance
NGTDM	Neighboring gray tone difference matrix
NPV	Negative predictive value
PA	Pancreatic atrophy
PACS	Picture archiving and communication system
PBG	Preoperative blood glucose
PFP	Protrusion from the outline of the pancreas
PLM	Preoperative liver metastasis
PNETs	Pancreatic neuroendocrine tumors
PPV	Positive predictive value
RF	Random forest
ROC	Receiver operating characteristics
ROI	Region of interest
SENS	Sensitivity
SPEC	Specificity
WHO	World Health Organization

Introduction

Pancreatic neuroendocrine tumors (PNETs) account for 2% and 10% of all pancreatic tumors [1], which now have an increasing diagnosed incidence probably due to the improvement of medical imaging in the past few years [2]. The 2010 WHO classification categorizes PNETs into three grades on the basis of the Ki-67 proliferation index and mitotic count [3]. All PNETs have potential to be malignant tumors according to the new classification; furthermore, PNETs with different histologic grades usually indicate a varied biological aggressiveness and have a significant correlation with prognosis [4–6].

As the WHO 2010 grading has shown a strong guidance for therapeutic decision-making in previous clinical practice [7, 8], the accurate assessment of grade is critical for the PNET patient. However, the grade can only be obtained through histopathological exams after surgery. The endoscopic ultrasonography-guided fine-needle aspiration before surgery had an efficient diagnosis of PNETs, but showed poor performance for differentiating histologic grade of PNETs and

inevitable invasiveness [9, 10]. Many studies have tried to identify preoperative imaging biomarkers to predict tumor grade of PNETs using computed tomography (CT) and magnetic resonance (MR) [11–23]; however, limited accuracy or insufficient validation cannot fulfill the clinical requirements.

An emerging technique, termed as radiomics, provides a new way to solve this problem. Based on computer vision technology, radiomics automatically extracts imaging features from encrypted medical images [24–26]. The most correlated features with the clinical target would be selected using machine learning methods based on big medical data, thus generating a stable imaging marker–radiomic signature to realize the prediction. It has been successfully applied in cancer screening, diagnosis, and treatment evaluation [27–32]. In terms of grading classification, previous studies revealed the validity of radiomics on high-grade and low-grade discrimination in clear cell renal cell carcinoma, colorectal adenocarcinoma, and gliomas [33–35]. However, regarding PNET, research on histologic grade classification using the radiomics method is relatively limited. CT textural analysis was recently explored for PNET grading, but the results lacked either accuracy or essential external validation [18, 19]. These studies enlightened the work to solve the PNET grading using a quantitative imaging approach.

Thus, in this multicenter study, we build a radiomic-based predictive model to noninvasively and operatively achieve PNET grading using CT images. Meanwhile, we would also explore the predictive value of clinical and radiological variables, as comparisons with the radiomic signature. A final combined model integrating both radiomic and clinical factors is expected to accurately classify PNET grading.

Materials and methods**Workflow**

The workflow of the radiomics analysis included image segmentation, feature extraction, radiomics signature modeling, and model analysis (Fig. 1).

Patients

Both of the institutional review boards of the participating centers approved the retrospective study, and the requirement of the informed consent for patients was waived. According to the inclusion and exclusion criteria (Fig. 2), a total of 138 patients derived from two Chinese hospitals in different regions with pathologically confirmed PNET were recruited in our study. The patients from the two institutions were considered as training and validation cohorts respectively. The training cohort consisted of 104 patients (47 males and 57 females; mean age 52.4 ± 11.6 years; range 18–77 years) between April 2009 and November 2017 from Zhongshan Hospital of Fudan

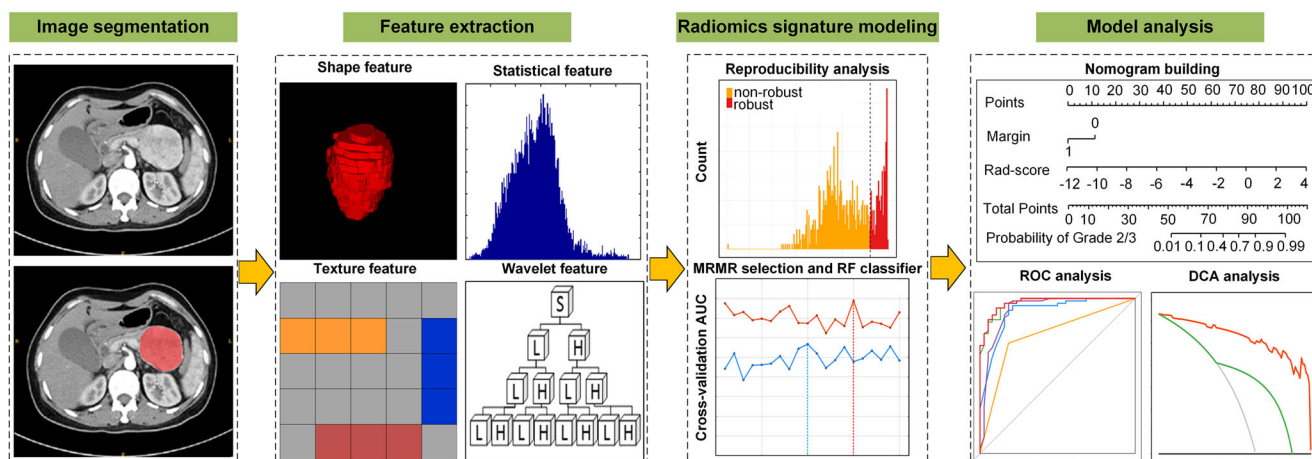

Fig. 1 Workflow of the radiomics analysis

University, while the validation cohort contained 34 patients (15 males and 19 females; mean age 55.6 ± 12.5 years; range 19–82 years) between September 2009 and December 2017 from the Affiliated Hospital of Qingdao University. Clinical and radiological characteristics used in this study and the pathology analysis of the patients are described in Supplementary Information 1.

CT image acquisition, segmentation, and feature extraction

All arterial and portal venous phase CT images were retrieved from a picture archiving and communication system (PACS) for further analysis. The procedure of CT image acquisition, segmentation, reproducibility analysis, and feature extraction are described in Supplementary Information 2.

Clinical risk factors

Univariable analysis was used to assess the association between clinicopathological/radiological factors and PNET grading in the

training and validation cohorts. The *t* test or Mann–Whitney *U* test were performed for quantitative variables, while the chi-square test or Fisher's exact test was executed for qualitative variables to assess their differences between grade 1 and grade 2/3 groups. Those significant factors with a *p* value < 0.05 from the univariable analysis in the training cohort were entered into a stepwise multivariable logistic regression analysis. Variables with a *p* value < 0.05 from the multivariate analysis were identified as potential clinical risk factors related to the histologic grade and were included for clinical model building with multivariable logistic regression.

Radiomic feature reduction and selection

All of the radiomic features were standardized into a normal distribution with *z* scores. The intra- and inter-class correlation coefficients (ICCs), which were calculated from 15 segmented lesions in the CT images, were used to determine the intra- and inter-observer reproducibility of the radiomic features. Features with the ICCs higher than 0.80 were obtained in the following

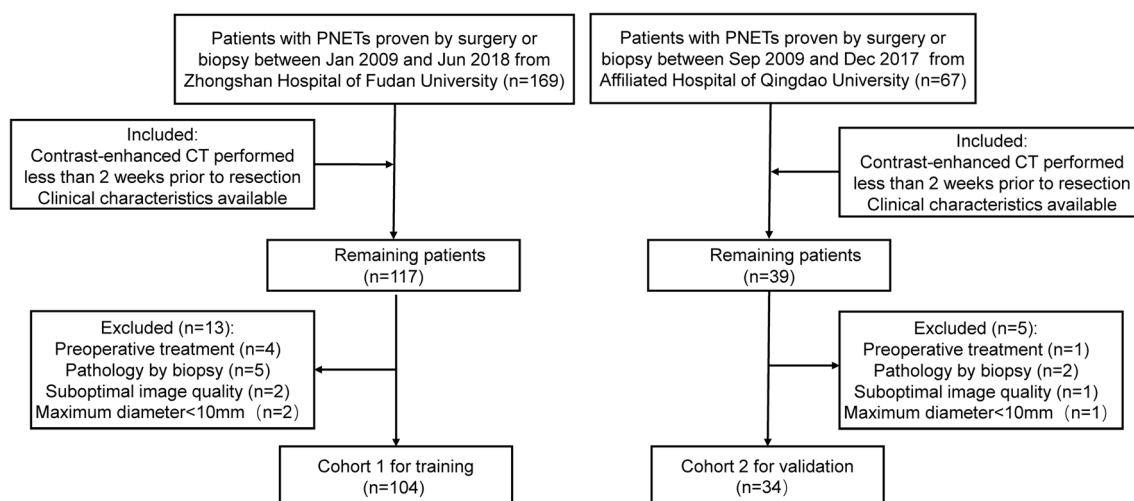

Fig. 2 Flow chart of the study of the enrolled patients

analysis. The univariable analysis was performed on the reproducible radiomic features using a *t* test. Variables with a *p* value < 0.1 were considered to be correlated to the PNET grading and were adopted for further analysis. In order to reduce the redundancy and unnecessary complexity for the computation and modeling, minimum redundancy maximum relevance (MRMR) was used for feature selection [36]. The algorithm generated an importance score for each feature, and then the top-ranked 20 features were entered into the fivefold cross-validation for the selection of the best feature number. The association between all of the selected features and grades was evaluated by a univariable analysis, and the predictive performance for a single feature was also assessed. All of the processes of the feature analysis were performed on the training cohort and validated on the validation cohort in both arterial and portal venous phase CT images.

Construction of the radiomic signature

A widely used machine learning classifier of the random forest (RF) was trained for the radiomic signature construction. Considering the potential interactions between features, we selected the best feature subset using the “wrapper” method [37] with the top-ranked 20 MRMR features. Specifically, the forward feature selection was done step by step according to the feature score with the fivefold cross-validation in the RF model. We repeated the process in the training cohort which was randomly divided into five folds 100 times; then, the optimal feature number and parameters for the RF model which had the maximum mean cross-validation area under the curve (AUC) for the classification of the grade were adopted for the single radiomic signature building. Furthermore, the fusion radiomic signature was developed by combining the two signatures of the arterial and portal venous phases in the multivariable logistic regression. The radiomic score was calculated for each patient to show the prediction risk of grade 2/3 via the radiomic signature. The association between the radiomic score and grade was explored by a *t* test.

Development of the nomogram

To test whether the radiomic signature and clinical factors were complementary for the prediction of grade, a comprehensive model incorporating significant clinical factors and the fusion radiomic signature with multivariable logistic regression analysis was also constructed on the training cohort. Next, a nomogram was developed based on the proposed comprehensive model as a graphical presentation. The calibration curves were created to identify the agreement of nomogram-predicted probability and the actual rate for grade 2/3 in both the training and validation cohorts with a Hosmer–Lemeshow test [38]. Decision curve analysis, considering the true-positive and

false-positive rates synthetically, was conducted to validate the clinical utility of the nomogram by estimating the net benefits at a range of threshold probabilities [39].

Model evaluation and comparison

We compared the clinical model, radiomic signatures, and the comprehensive nomogram with a receiver operating characteristic (ROC) analysis. The ROC curves were plotted and AUCs were used to quantify the discriminative ability of each model. The performances of different ROC curves were compared by the Delong test. According to the radiomic score of each patient, we divided all of the patients into grade 1 and grade 2/3 by the optimal cutoff value. Thus, several evaluation indices including AUC with a 95% confidence interval (95% CI), accuracy (ACC), sensitivity (SENS), specificity (SPEC), positive predictive value (PPV), and negative predictive value (NPV) were calculated. We further validated the predictive nomogram using a stratification analysis in patients grouped by age and gender.

Statistical analysis

All of the statistical analyses were performed using SPSS (version 20.0) and R software (version 3.4.1). A *p* value less than 0.05 was considered statistically significant with a two-tailed test. The detailed R packages used in the study are listed in Supplementary Information 3.

Radiomic quality score

To assess the quality of our radiomics study, we calculated the radiomic quality score at <http://www.radiomics.world/> [24].

Results

Patient characteristics

A total of 138 patients were contained in our study, among which 57 (41.3%) patients were categorized as grade 1, 69 (50%) patients were grade 2, and 12 (8.7%) patients were grade 3. No significant differences were found in age, gender, and histologic grade between the training and validation cohorts (Supplementary Table S1).

Clinical modeling

All of the basic clinicopathological and radiological characteristics were compared between grade 1 and grade 2/3 groups in both the training and validation cohorts using a univariable analysis, and the results are listed in Table 1. Univariate analysis showed that the tumor margin, carcinoembryonic antigen,

preoperative liver metastasis, dilatation of the main pancreatic duct, pancreatic atrophy, and protrusion from the outline of the pancreas were significantly related to grade ($p < 0.05$). Examples of typical radiological characteristics are illustrated in Supplementary Fig. S1. At the multivariable logistic regression analysis, only the tumor margin (OR 0.091; 95% CI 0.032–0.231; $p < 0.001$) was considered an independent predictor. The final clinical model with a single factor tumor margin yielded an AUC of 0.764 (95% CI 0.681–0.847) in the training cohort and 0.625 (95% CI 0.500–0.750) in the validation cohort.

Radiomic feature selection

After the reproducibility analysis, 283 and 173 features were included for arterial and portal venous phase CT images separately. The distributions of the radiomic feature reproducibility in both phases are presented in Supplementary Fig. S2. Next, 205 and 82 features in the two phases were found to be significantly related to grade with a univariable analysis. The results of mean AUCs with 100 times fivefold cross-validation in the RF classifier and feature numbers are shown in Fig. 3. It can be inferred from the curves that the RF classifier obtained the best

Table 1 Comparison of patient and tumor characteristics in training and validation cohorts

leftacteristics	Training dataset ($n = 104$)			Validation dataset ($n = 34$)		
	Grade 2/3	Grade 1	p	Grade 2/3	Grade 1	p
Age (years)	50.7 ± 12.2	55.3 ± 10.0	0.055	54.9 ± 13.7	56.2 ± 11.9	0.415
PBG (mmol/L)	4.81 ± 1.57	4.84 ± 1.98	0.841	3.99 ± 1.08	4.34 ± 1.61	0.517
AFP (ng/mL)	4.09 ± 7.08	2.76 ± 1.85	0.662	2.79 ± 0.87	2.31 ± 0.88	0.143
CEA (ng/mL)	1.88 ± 1.85	2.06 ± 1.27	0.028*	1.58 ± 0.42	1.79 ± 1.40	0.888
CA199 (U/mL)	14.37 ± 22.03	13.30 ± 13.27	0.738	10.98 ± 8.90	11.31 ± 7.49	0.958
Gender			0.944			0.790
Male	30 (45.5%)	17 (44.7%)		7 (46.7%)	8 (42.1%)	
Female	36 (54.5%)	21 (55.3%)		8 (53.3%)	11 (57.9%)	
PLM			0.001*			0.253
Yes	16 (24.2%)	0 (0%)		1 (6.7%)	0 (0%)	
No	50 (75.8%)	38 (100.0%)		14 (93.3%)	19 (100.0%)	
Tumor location			0.625			0.217
Head or neck	30 (45.5%)	13 (34.2%)		9 (60.0%)	9 (47.4%)	
Body	10 (15.2%)	11 (28.9%)		4 (26.7%)	5 (26.3%)	
Tail	26 (39.4%)	14 (36.8%)		2 (13.3%)	5 (26.3%)	
Tumor margin			< 0.001*			0.085
Well defined	19 (28.8%)	31 (81.6%)		1 (6.7%)	6 (31.6%)	
Ill defined	47 (71.2%)	7 (18.4%)		14 (93.3%)	13 (68.4%)	
DMPD			0.017*			0.214
Yes	12 (18.2%)	1 (2.6%)		5 (33.3%)	3 (15.8%)	
No	54 (81.8%)	37 (97.4%)		10 (66.7%)	16 (84.2%)	
PA			0.026*			0.603
Yes	11 (16.7%)	1 (2.6%)		2 (13.3%)	2 (10.5%)	
No	55 (83.3%)	37 (97.4%)		13 (86.7%)	17 (89.5%)	
PFP			0.016*			0.338
Yes	45 (68.2%)	17 (44.7%)		5 (33.3%)	4 (21.1%)	
No	21 (31.8%)	21 (55.3%)		10 (66.7%)	15 (78.9%)	
Fusion radiomics score	2.726 ± 1.183	−4.259 ± 4.096	< 0.001*	1.660 ± 1.583	1.150 ± 1.754	< 0.001*

Qualitative variables are in n (%) and analyzed using chi-square or Fisher exact tests, while quantitative variables are in mean ± SD and analyzed using t test or Mann–Whitney U test, as appropriate

PBG preoperative blood glucose, AFP α -fetoprotein, CEA carcinoembryonic antigen, CA199 carbohydrate antigen 19-9, PLM preoperative liver metastasis, DMPD dilatation of the main pancreatic duct, PA pancreatic atrophy, PFP protrusion from the outline of pancreas.

* $p < 0.05$

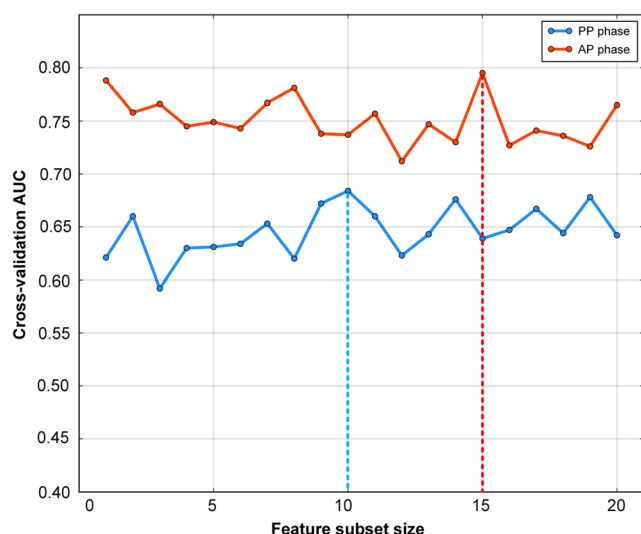

Fig. 3 The mean AUC for 100 times the fivefold cross-validation in the random forest classifier constructed with different feature subset sizes. The optimal feature subset sizes for the arterial and portal venous phases were 15 and 10 with the best cross-validation AUC of 0.795 and 0.684 in the training cohort

discrimination performance with 15 and 10 features in the arterial and portal venous phases respectively. The number of radiomic features after these feature selection methods is described in Table 2. All of the selected features of the double phases and predictive performance in the training and validation cohorts are shown in Supplementary Table S2.

Performance of the radiomic signature

Either of the radiomic signatures of the arterial and portal venous phases yielded satisfying predictive performance with AUCs of 0.929 (95% CI 0.868–0.989) and 0.913 (95% CI 0.856–0.971) in the training cohort, and with AUCs of 0.877 (95% CI 0.764–0.991) and 0.879 (95% CI 0.735–1) in the validation cohort. The fusion radiomic signature gained optimal performance in both the training (AUC 0.970; 95% CI 0.943–0.997) and validation (AUC 0.881; 95% CI 0.760–1) cohorts. The best cutoff value for the grade classification of the fusion radiomic score was -0.171 . Significant difference of the fusion radiomic score in grade 1 and grade 2/3 groups was found in both the training (2.726 ± 1.183 vs. $-$

4.259 ± 4.096) and validation (1.660 ± 1.583 vs. -1.150 ± 1.754) cohorts with a p value < 0.001 (Supplementary Fig. S3).

Development and validation of the nomogram

A comprehensive model integrating the tumor margin and fusion radiomic signature was established. Performances of the clinical model, radiomic signatures, and the comprehensive model are presented in Table 3. ROC curves of these models are shown in Fig. 4. The comprehensive model displayed the best predictive performance with AUCs of 0.974 (95% CI 0.950–0.998) and 0.902 (95% CI 0.798–1) in the training and validation cohorts respectively. The AUCs were much better than in the clinical model alone ($p < 0.001$), which indicated a powerful incremental value of the radiomic signature. Additionally, the patient characteristics and the performance of the proposed models with training and validation cohorts composed with each different period of two hospitals are presented in Supplementary Table S3 and S4. The performance of the proposed models after training and validation cohorts randomly divided is presented in Supplementary Table S5. Stratification analysis showed outstanding performance in both subgroups of age and gender (Table 4).

A nomogram based on the comprehensive model which can provide the probability of grade 2/3 for PNETs is given in Fig. 5a. The best cutoff value for the predicted probability to classify grade 1 and grade 2/3 was 0.731. Calibration curves of the nomogram are shown in Fig. 5b with good agreement in both the training ($p = 0.732$) and validation ($p = 0.119$) cohorts. Decision curve analysis was adopted for the assessment of grade diagnosis (Fig. 6). The predictive nomogram obtained more net benefits than the clinical model with “treat-all” and “treat-none” strategies when the probability threshold was greater than 1% in the training cohort and 2% in the validation cohort.

Radiomic quality score

In addition to the prominent predictive performance, our study got a satisfactory score of 57.7% according to the estimation of the radiomic quality score.

Discussion

In this multicenter study, we proposed an optimal model integrating clinical risk factors and the fusion radiomic signature from the arterial and portal venous phase CT images for the preoperative prediction of histologic grade of PNETs. Firstly, the radiomic analysis showed that both the single-phase radiomic signatures could discriminate grade 2/3 from grade

Table 2 Feature numbers after feature selection

CT sequences	Feature number		
	Intra- and inter-observer reproducibility selection	Univariable analysis selection	MRMR cross-validation selection
Arterial phase	283	205	15
Portal venous phase	173	82	10

Table 3 Predictive performance for the proposed models

Different models	Training cohort (<i>n</i> = 104)						Validation cohort (<i>n</i> = 34)					
	AUC (95% CI)	ACC	SENS	SPEC	PPV	NPV	AUC (95% CI)	ACC	SENS	SPEC	PPV	NPV
Clinical model												
Tumor margin	0.764 (0.681–0.847)	75.0%	71.2%	81.6%	87.0%	62.0%	0.625 (0.500–0.750)	58.8%	93.3%	31.6%	51.9%	85.7%
Radiomics signature												
Arterial phase	0.929 (0.868–0.989)	91.4%	97.0%	81.6%	90.1%	93.9%	0.877 (0.764–0.991)	82.4%	86.7%	79.0%	76.5%	88.2%
Portal vein phase	0.913 (0.856–0.971)	89.4%	95.5%	79.0%	88.7%	90.9%	0.879 (0.735–1.000)	85.3%	86.7%	84.2%	81.3%	88.9%
Fusion signature	0.970 (0.943–0.997)	92.3%	97.0%	84.2%	91.4%	94.1%	0.881 (0.76–1.000)	85.3%	86.7%	84.2%	81.3%	88.9%
Comprehensive model												
Fusion signature and tumor margin	0.974 (0.950–0.998)	92.3%	93.9%	89.5%	93.9%	89.5%	0.902 (0.798–1.000)	88.2%	86.7%	89.5%	86.7%	89.5%

AUC area under the curve, CI confidence interval, ACC accuracy, SENS sensitivity, SPEC specificity, PPV positive predictive value, NPV negative predictive value

1 with high accuracy. Secondly, the statistical analysis indicated that the clinical factor mostly related to the grade was tumor margin; however, the clinical model building with it had limited performance. Therefore, we developed the comprehensive model to test whether the radiomics signatures and clinical factor were complementary. The nomogram based on the comprehensive model obtained the most ideal performance with AUC 0.974 and 0.902 in the training and validation cohorts respectively; thereby, we considered it as a powerful tool for the prediction of PNET grading and clinical decision-making.

Previous studies have investigated the relationship between the tumor imaging characteristic and PNET grading [10–23]. These studies were commonly based on small sample size, utilized subjective semi-quantitative imaging descriptors, or lacked reliable external validation. Shigeru et al concluded that the CT ratio in dynamic CT could predict pathological grade 3 disease in PNET with high sensitivity, specificity, and diagnostic accuracy [10]. They did not validate the performance independently and had a poor accuracy of 47% for all grades. Belousova et al found that tumor size, arterial enhancement ratio, and contrast enhancement pattern in multi-detector CT showed an accuracy of 74.7%, 79.5%, and 74.4%, respectively, for PNET grading prediction [15]. However, their study lacked the validation for the combined model and had less predictive performance. Two recent studies investigated whether the CT findings and CT texture analysis have predictive performance of PNET grading without independent validation [18, 19]; similarly, they both obtained AUCs less than 0.8, which was much lower than our independent external validation results. To our knowledge, this is the first multicenter study to assess the association between histologic

grade and radiomic features in PNET patients in a single center and to validate the consequence in another center.

For the significant predictor in the clinical model, the ill-defined margin mostly existed in grade 2/3 in our study. Namely, the tumor in PNET patients with higher grade was more likely to have an ill-defined margin, which was consistently proven in previous studies [11, 12, 18, 20, 21]. A possible explanation is that higher-grade tumors tend to show more infiltration into the surrounding tissue than lower-grade tumors [40, 41].

For the radiomic signature development, the best features subset was selected using the MRMR feature selection algorithm and was subsequently applied to the RF classifier. MRMR was previously proven to be an effective and reliable feature selection method for radiomics [42]. The RF classifier was also given a stable and satisfying performance in a radiomic analysis [43]. Consistently with previous work, our radiomic model building with MRMR and RF showed great AUC with robust features.

For the fusion radiomic signature, we build a multivariable logistic regression model using the two single-phase radiomic signatures. The fusion radiomic signature outperformed either of the single-phase radiomic signatures. Potential reasons for this finding may be that the combination of the two phases could show the vascularity of PNETs more accurately than only one phase [44]. The fusion signature could also provide more textural information in the tumor microenvironments since the most effective features from the two phases in this study were texture features.

To explore clinical use, we established a nomogram based on the comprehensive model as an individualized tool to predict the risk of grade 2/3 for each PNET patient. Though the

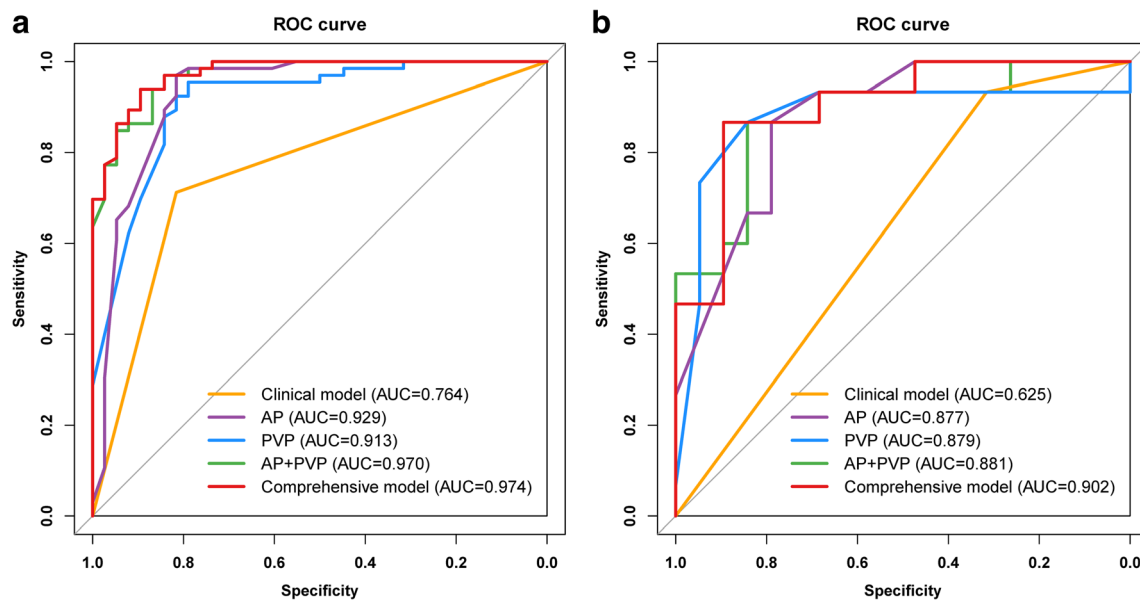

Fig. 4 Comparison of receiver operating characteristics (ROC) curves for prediction of the histologic grade. ROC curves of the clinical model, radiomic signature for the arterial phase, portal venous phase, fusion

radiomic signature, and the comprehensive model incorporating clinical risk factors and the fusion radiomic signature in the training (a) and validation (b) cohorts

variability of CT image acquisition was found between the training and validation cohorts of the two institutions, the predictive nomogram had strong results with a higher AUC, which indicated a great capacity for prediction and generalization of the model. Furthermore, more net benefits of the model for the majority of the threshold probabilities could be derived from the decision curve analysis, meaning that using our nomogram for therapy strategy would get better clinical outcome. Thus, in patients who were diagnosed with PNET preoperatively [45], our nomogram provided a promising tool to assist radiologists and oncologists in diagnosis of grade and treatment. Specifically, with the stratified result of grade 1 and grade 2/3, different treatment strategies could be applied. Patients with

grade 1 could undergo treatment of parenchyma-sparing pancreatic resection. And for patients with grade 2/3, the comprehensive treatment planning including surgical resection and systematic therapy would be recommended [46].

This study had several limitations. Firstly, as a retrospective study standing on multicenter cohorts, we used CT imaging with heterogeneous scanning parameters in various companies, which may cause potential noise in the distribution of images in the two cohorts. Though resampling and normalization were applied to all of the voxels in CT images in our study, further standardization for the preprocessing of the CT images in the radiomic analysis could be investigated. Secondly, due to limited sample size, the number of patients with grade 3 PNETs was very small.

Table 4 Stratification analysis of the comprehensive model for identifying histologic grade

Group	Training cohort						Validation cohort					
	AUC (95% CI)	ACC	SENS	SPEC	PPV	NPV	AUC (95% CI)	ACC	SENS	SPEC	PPV	NPV
Age (years)												
≤ 53 (n = 71)	0.988 (0.969–1.000)	94.6%	92.3%	100.0%	100.0%	85.0%	0.839 (0.613–1.000)	86.7%	87.5%	85.7%	87.5%	85.7%
> 53 (n = 67)	0.972 (0.936–1.000)	91.7%	92.6%	90.5%	92.6%	90.5%	0.941 (0.840–1.000)	89.5%	85.7%	91.7%	85.7%	91.7%
Gender												
Male (n = 62)	0.975 (0.941–1.000)	95.7%	100.0%	88.2%	93.8%	100.0%	0.932 (0.821–1.000)	86.7%	85.7%	87.5%	85.7%	87.5%
Female (n = 76)	0.978 (0.943–1.000)	93.0%	94.4%	90.5%	94.4%	90.5%	0.893 (0.723–1.000)	89.5%	87.5%	90.9%	87.5%	90.9%

Age is grouped by the median age

AUC area under the curve, CI confidence interval, ACC accuracy, SENS sensitivity, SPEC specificity, PPV positive predictive value, NPV negative predictive value

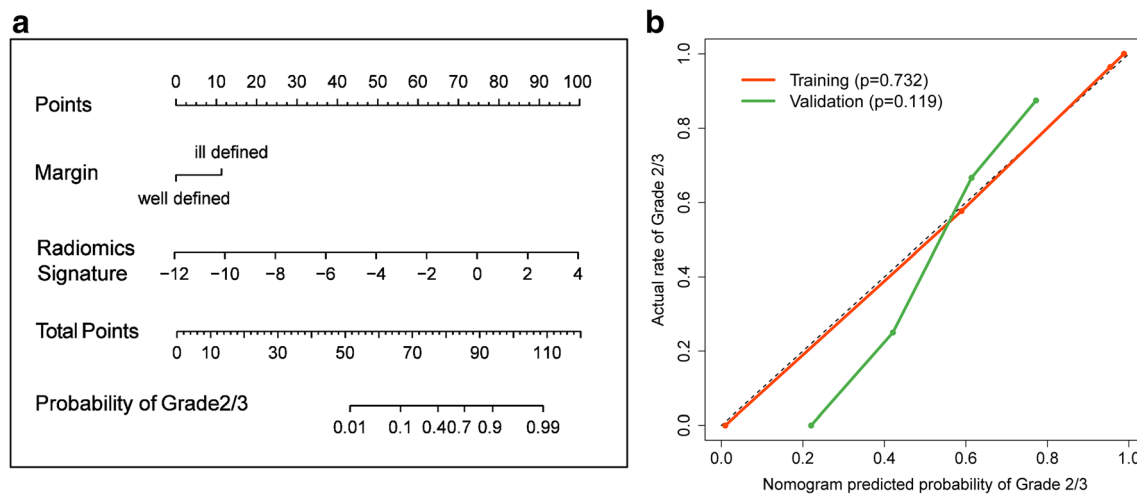

Fig. 5 (a) The nomogram based on the comprehensive model incorporating the clinical risk factor tumor margin and the fusion radiomic signature. To use the nomogram, locate the margin according to the patient information and draw a line straight up to the points axis to obtain the score associated with the margin. Repeat for the radiomics signature. By summing the scores of each point and locating it on the total points and drawing a line straight down to the bottom axis, the

estimated probability of grade 2/3 could be determined. (b) Calibration curves for the training and validation cohorts. The y-axis represents the actual rate of grade 2/3 in the patients; the x-axis represents the nomogram-predicted probability of grade 2/3. The black diagonal dashed line means an ideal agreement fitted by a perfect model. Hosmer–Lemeshow test showed good agreement of the nomogram with p values > 0.05 in both the training and validation cohorts

Therefore, we divided the patients into grade 1 and grade 2/3 PNETs. In the future, a larger sample size could be done for the prediction of three grades in PNETs. Thirdly, manual tumor segmentation was time-consuming. A more stable and efficient method such as automatic segmentation with deep learning could be applied to the radiomic analysis.

In conclusion, the proposed nomogram integrating the clinical predictor tumor margin and fusion radiomic signature had a powerful predictive capability for grade 1 and grade 2/3 in PNET patients. We presented it as a noninvasive and practical method to assist in the clinical diagnosis and decision-making of PNET patients.

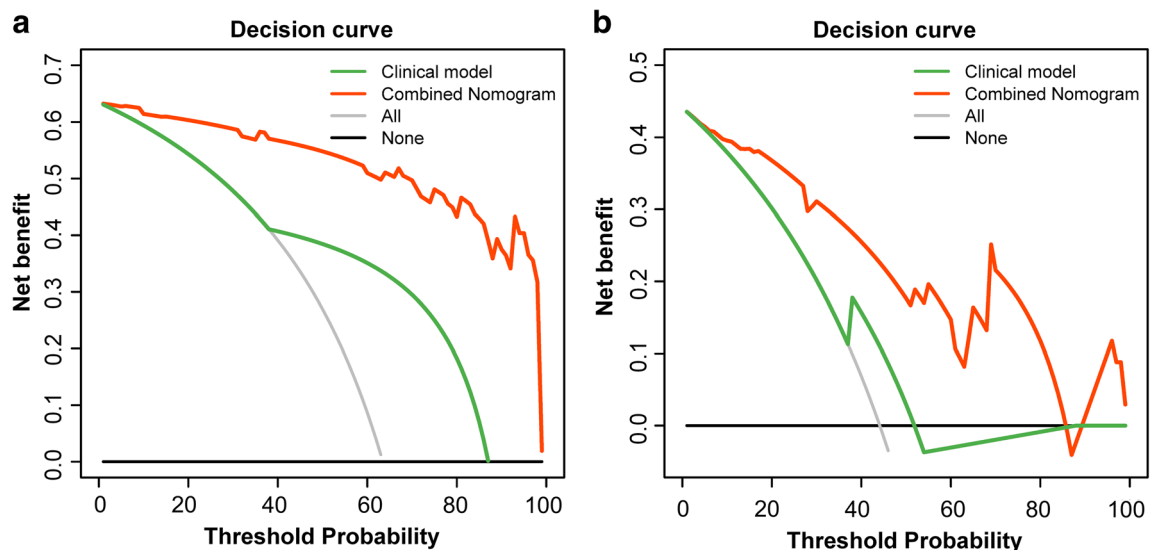

Fig. 6 Decision curves for the comprehensive model and clinical model in the training and validation cohorts. The y-axis represents the net benefit. The benefit was calculated by summing the benefits (true-positive results) and subtracting the harms (false-positive results), weighting by the relative harm of an undetected cancer compared with the harm of an unnecessary treatment. The relative harm was calculated with the “threshold probability p ” by formula “ $p/(1-p)$.” The threshold probability is where the expected benefit of treatment and the expected

benefit of avoiding treatment are equal [37]. The orange line measures the benefit obtained from the comprehensive model, and the green line measures the benefit of the clinical model. The gray line represents the assumption that all patients were grade 2/3 (“treat all”); the black line represents the assumption that no patients were grade 2/3 (“treat none”). The comprehensive model shows the optimal net benefit in both the training (a) and validation (b) cohorts in most of the ranges of the threshold probability

Funding This study has received funding by the National Natural Science Foundation of China (No. 81227901, 81527805, 61231004, 81771924, 81501616), National Key Research and Development Program of China (2017YFA0205200, 2017YFC1308700), and the Science and Technology Service Network Initiative of the Chinese Academy of Sciences (KFJ-SW-STS-160).

Compliance with ethical standards

Guarantor The scientific guarantor of this publication is Jie Tian.

Conflict of interest The authors declare that they have no competing interests.

Statistics and biometry Dr. Jingwei Wei from the University of Chinese Academy of Sciences, who is one of the authors, has significant statistical expertise.

Informed consent Written informed consent was waived by the Institutional Review Board of Zhongshan Hospital Affiliated to Shanghai Fudan University and Affiliated Hospital (Laoshan hospital) of Qingdao University.

Ethical approval Institutional Review Board approval was obtained.

Methodology

- retrospective
- diagnostic or prognostic study
- multicenter study

References

1. Yao JC, Hassan M, Phan A et al (2008) One hundred years after “carcinoid”: epidemiology of and prognostic factors for neuroendocrine tumors in 35,825 cases in the United States. *J Clin Oncol* 26:3063–3072
2. Ohmoto A, Rokutan H, Yachida S (2017) Pancreatic neuroendocrine neoplasms: basic biology, current treatment strategies and prospects for the future. *Int J Mol Sci* 18:143
3. Bosman FT, Carneiro F, Hruban RH, Theise ND (2010) WHO classification of tumours of the digestive system, 4th edn. International Agency for Research on Cancer, Lyon
4. Reid MD, Balci S, Saka B, Adsay NV (2014) Neuroendocrine tumors of the pancreas: current concepts and controversies. *Endocr Pathol* 25:65–79
5. Klimstra DS, Modlin IR, Coppola D, Lloyd RV, Suster S (2010) The pathologic classification of neuroendocrine tumors: a review of nomenclature, grading, and staging systems. *Pancreas* 39:707–712
6. Scarpa A, Mantovani W, Capelli P et al (2010) Pancreatic endocrine tumors: improved TNM staging and histopathological grading permit a clinically efficient prognostic stratification of patients. *Mod Pathol* 23:824–833
7. Zhou C, Zhang J, Zheng Y, Zhu Z (2012) Pancreatic neuroendocrine tumors: a comprehensive review. *Int J Cancer* 131:1013–1022
8. Öberg K (2012) Neuroendocrine tumors of the digestive tract: impact of new classifications and new agents on therapeutic approaches. *Curr Opin Oncol* 24:433–440
9. Larghi A, Capurso G, Carnuccio A et al (2012) Ki-67 grading of nonfunctioning pancreatic neuroendocrine tumors on histologic samples obtained by EUS-guided fine-needle tissue acquisition: a prospective study. *Gastrointest Endosc* 76:570–577
10. Horiguchi S, Kato H, Shiraha H et al (2017) Dynamic computed tomography is useful for prediction of pathological grade in pancreatic neuroendocrine neoplasm. *J Gastroenterol Hepatol* 32:925–931
11. De Robertis R, Cingarlini S, Martini PT et al (2017) Pancreatic neuroendocrine neoplasms: magnetic resonance imaging features according to grade and stage. *World J Gastroenterol* 23:275–285
12. Kim JH, Eun HW, Kim YJ, Han JK, Choi BI (2013) Staging accuracy of MR for pancreatic neuroendocrine tumor and imaging findings according to the tumor grade. *Abdom Imaging* 38:1106–1114
13. Jang KM, Kim SH, Lee SJ, Choi D (2014) The value of gadoteric acid-enhanced and diffusion-weighted MRI for prediction of grading of pancreatic neuroendocrine tumors. *Acta Radiol* 55:140–148
14. Besa C, Ward S, Cui Y, Jajamovich G, Kim M, Taouli B (2016) Neuroendocrine liver metastases: value of apparent diffusion coefficient and enhancement ratios for characterization of histopathologic grade. *J Magn Reson Imaging* 44:1432–1441
15. Belousova E, Karmazanovsky G, Kriger A et al (2017) Contrast-enhanced MDCT in patients with pancreatic neuroendocrine tumours: correlation with histological findings and diagnostic performance in differentiation between tumour grades. *Clin Radiol* 72:150–158
16. Min JH, Kang TW, Kim YK et al (2018) Hepatic neuroendocrine tumour: apparent diffusion coefficient as a potential marker of prognosis associated with tumour grade and overall survival. *Eur Radiol* 28:2561–2571
17. Hwang EJ, Lee JM, Yoon JH et al (2014) Intravoxel incoherent motion diffusion-weighted imaging of pancreatic neuroendocrine tumors: prediction of the histologic grade using pure diffusion coefficient and tumor size. *Invest Radiol* 49:396–402
18. Choi TW, Kim JH, Yu MH, Park SJ, Han JK (2018) Pancreatic neuroendocrine tumor: prediction of the tumor grade using CT findings and computerized texture analysis. *Acta Radiol* 59:383–392
19. Canellas R, Burk KS, Parakh A, Sahani DV (2018) Prediction of pancreatic neuroendocrine tumor grade based on CT features and texture analysis. *AJR Am J Roentgenol* 210:341–346
20. Guo C, Chen X, Xiao W, Wang Q, Sun K, Wang Z (2017) Pancreatic neuroendocrine neoplasms at magnetic resonance imaging: comparison between grade 3 and grade 1/2 tumors. *Oncotargets Ther* 10:1465
21. Kim DW, Kim HJ, Kim KW et al (2015) Neuroendocrine neoplasms of the pancreas at dynamic enhanced CT: comparison between grade 3 neuroendocrine carcinoma and grade 1/2 neuroendocrine tumour. *Eur Radiol* 25:1375–1383
22. Kang J, Ryu JK, Son JH et al (2018) Association between pathologic grade and multiphase computed tomography enhancement in pancreatic neuroendocrine neoplasm. *J Gastroenterol Hepatol* 33:1677–1682
23. Zhao W, Quan Z, Huang X et al (2018) Grading of pancreatic neuroendocrine neoplasms using pharmacokinetic parameters derived from dynamic contrast-enhanced MRI. *Oncol Lett* 15:8349–8356
24. Lambin P, Leijenaar R, Deist TM et al (2017) Radiomics: the bridge between medical imaging and personalized medicine. *Nat Rev Clin Oncol* 14:749
25. Aerts HJ, Velazquez ER, Leijenaar RT et al (2014) Decoding tumour phenotype by noninvasive imaging using a quantitative radiomics approach. *Nat Commun* 5:4006
26. Chen J, Tian J (2009) Real-time multi-modal rigid registration based on a novel symmetric-SIFT descriptor. *Progress in Natural Science-Materials International* 19:643–651
27. Cameron A, Khalvati F, Haider MA, Wong A (2016) MAPS: a quantitative radiomics approach for prostate cancer detection. *IEEE Trans Biomed Eng* 63:1145–1156

28. Huang YQ, Liang CH, He L et al (2016) Development and validation of a radiomics nomogram for preoperative prediction of lymph node metastasis in colorectal cancer. *J Clin Oncol* 34:2157–2164
29. Liu Z, Zhang XY, Shi YJ et al (2017) Radiomics analysis for evaluation of pathological complete response to neoadjuvant chemoradiotherapy in locally advanced rectal cancer. *Clin Cancer Res* 23:7253–7262
30. Elhalawani H, Kanwar A, Mohamed ASR et al (2018) Investigation of radiomic signatures for local recurrence using primary tumor texture analysis in oropharyngeal head and neck cancer patients. *Sci Rep* 8:13
31. Ger RB, Cardenas CE, Anderson BM, Yang J, Mackin DS, Zhang L (2018) Guidelines and experience using imaging biomarker explorer (IBEX) for Radiomics. *J Vis Exp*:e57132
32. Zhang B, Tian J, Dong D et al (2017) Radiomics Features of Multiparametric MRI as Novel Prognostic Factors in Advanced Nasopharyngeal Carcinoma. *Clin Cancer Res* 23:4259–4269
33. Ding JL, Xing ZY, Jiang ZX et al (2018) CT-based radiomic model predicts high grade of clear cell renal cell carcinoma. *Eur J Radiol* 103:51–56
34. Huang X, Cheng Z, Huang Y et al (2018) CT-based radiomics signature to discriminate high-grade from Low-grade colorectal adenocarcinoma. *Acad Radiol*. <https://doi.org/10.1016/j.acra.2018.01.020>
35. Tian Q, Yan LF, Zhang X et al (2018) Radiomics strategy for glioma grading using texture features from multiparametric MRI. *J Magn Reson Imaging*. <https://doi.org/10.1002/jmri.26010>
36. Peng H, Long F, Ding C (2005) Feature selection based on mutual information criteria of max-dependency, max-relevance, and min-redundancy. *IEEE Trans Pattern Anal Mach Intell* 27:1226–1238
37. Phuong TM, Lin Z, Altman RB (2005) Choosing SNPs using feature selection. *Computational Systems Bioinformatics Conference* 301–309
38. Kramer AA, Zimmerman JE (2007) Assessing the calibration of mortality benchmarks in critical care: the Hosmer-Lemeshow test revisited. *Crit Care Med* 35:2052–2056
39. Vickers AJ, Elkin EB (2006) Decision curve analysis: a novel method for evaluating prediction models. *Med Decis Mak* 26:565–574
40. Hu Y, Rao S, Xu X, Tang Y, Zeng M (2018) Grade 2 pancreatic neuroendocrine tumors: overbroad scope of Ki-67 index according to MRI features. *Abdom Radiol (NY)*. <https://doi.org/10.1007/s00261-018-1573-5>
41. Kasajima A, Yazdani S, Sasano H (2015) Pathology diagnosis of pancreatic neuroendocrine tumors. *J Hepatobiliary Pancreat Sci* 22:586–593
42. Parmar C, Grossmann P, Bussink J, Lambin P, Aerts HJ (2015) Machine learning methods for quantitative radiomic biomarkers. *Sci Rep* 5:13087
43. Breiman L (2001) Random forests. *Mach Learn* 45:5–32
44. Horton KM, Hruban RH, Yeo C, Fishman EK (2006) Multi-detector row CT of pancreatic islet cell tumors. *Radiographics* 26:453–464
45. Low G, Panu A, Millo N, Leen E (2011) Multimodality imaging of neoplastic and non-neoplastic solid lesions of the pancreas. *Radiographics* 31:993–1015
46. Valle JW, Eatock M, Clueit B, Gabriel Z, Ferdinand R, Mitchell S (2014) "A systematic review of non-surgical treatments for pancreatic neuroendocrine tumours" (vol 40, pg 376, 2014). *Cancer Treat Rev* 40:1037–1037

Publisher's note Springer Nature remains neutral with regard to jurisdictional claims in published maps and institutional affiliations.