
The
Journal
of **Foot &
Ankle
Surgery**[®]

VOLUME 58, NUMBER 6

NOVEMBER/DECEMBER 2019

Contents

SPECIAL SECTION: The Diabetic Foot and Lower Extremity Wounds: The MedStar Georgetown and UT Southwestern Experiences

Editorials

Editorial Commentary	1053
D. Scot Malay, DPM, MSCE, FACFAS	

Editorial Commentary	1054
Paul J. Kim, DPM, MS, FACFAS	

Original Research

Do SIRS Criteria Predict Clinical Outcomes in Diabetic Skin and Soft Tissue Infections?	1055
Easton C. Ryan, BS; Peter A. Crisolago, DPM, AACFAS; Orhan K. Oz, MD, PhD; Javier La Fontaine, DPM, MS, FACFAS; Dane K. Wukich, MD; Lawrence A. Lavery, DPM, MPH, FACFAS	

Peripheral Vascular Disease Diagnostic Related Outcomes in Diabetic Charcot Reconstruction	1058
Nicole K. Cates, DPM; Tammer Elmarsafi, DPM, MBBCh; Taylor J. Bunka, DPM; Elliot T. Walters, MD; Cameron M. Akbari, MD; Caitlin Zarick, DPM, FACFAS; Karen K. Evans, MD; John S. Steinberg, DPM, FACFAS; Christopher E. Attinger, MD; Paul J. Kim, DPM, MS, FACFAS	

Outcomes of Foot Infections Secondary to Puncture Injuries in Patients With and Without Diabetes	1064
David H. Truong, DPM, MS; Matthew J. Johnson, DPM; Peter A. Crisolago, DPM, AACFAS; Dane K. Wukich, MD; Kavitha Bhavan, MD; Javier La Fontaine, DPM, MS, FACFAS; Lawrence A. Lavery, DPM, MPH, FACFAS	

Case Reports and Series

The Vertical Contour Calcaneotomy, an Alternative Approach to Surgical Heel Ulcers: A Case Series	1067
Nicole K. Cates, DPM; Kaihua Wang, DPM; Jered M. Stowers, DPM; Christopher E. Attinger, MD; Paul J. Kim, DPM, MS, FACFAS; John S. Steinberg, DPM, FACFAS	

Proximally Based Split Abductor Hallucis Turnover Flap for Medial Hindfoot Reconstruction: A Case Report	1072
Jessica S. Wang, MD; Crystal Gunsch, DPM, AACFAS; Candice Thompson, MD; Manas Nigam, MD; Karen K. Evans, MD; Christopher E. Attinger, MD	
Erbium: Yttrium Aluminum Garnet Laser Accelerates Healing in Indolent Diabetic Foot Ulcers	1077
Matthew J. Johnson, DPM; Peter A. Crisologo, DPM, AACFAS; David H. Truong, DPM, MS; Dane K. Wukich, MD; Orhan K. Oz, MD; Javier La Fontaine, DPM, MS, FACFAS; Lawrence A. Lavery, DPM, MPH, FACFAS	
OTHER CONTENT	
Original Research	
Printed 3-Dimensional Computed Tomography Scanned Ankle Fractures as an Educational Instrument	1081
Todd Hasenstein, DPM; Kevin P. Patel, DPM; Joshua L. Moore, DPM, FACFAS; Andrew J. Meyr, DPM, FACFAS	
Interobserver Analysis of Standard Foot and Ankle Radiographic Angles	1085
Michael D. Gibboney, DPM, MSC, USN, FACFAS; Guido A. LaPorta, DPM, FACFAS; Mark A. Dreyer, DPM, MSC, USN, FACFAS	
First Metatarsophalangeal Joint Arthrodesis Using an Intraosseous Post and Lag Screw With Immediate Bearing of Weight	1091
Shelain Patel, FRCS (Tr&Orth); Parag Garg, MBBS; M. Ali Fazal, FRCS (Tr&Orth); Pinak S. Ray, FRCS (Tr&Orth)	
Relationships Between First Metatarsal and Sesamoid Positions and Other Clinically Relevant Parameters for Hallux Valgus Surgery	1095
Naohiro Shibuya, DPM, MS, FACFAS; Jacob Jasper, DPM; Blake Peterson, DPM; John Sessions, DPM, PhD; Daniel C. Jupiter, PhD	
Validation of the Western Ontario and McMaster Universities Osteoarthritis Index in Patients Having Undergone Ankle Fracture Surgery	1100
Ville T. Ponkilainen, BM; Arja H. Häkkinen, PhD; Mikko M. Uimonen, BM; Erkki Tukiainen, MD, PhD; Henrik Sandelin, MD; Jussi P. Repo, MD, PhD	
Surgical Outcomes After Minimally Invasive Release of Stroke-Related Equinovarus Contracture of the Foot and Ankle	1108
Troy J. Boffeli, DPM, FACFAS; Rachel C. Collier, DPM, FACFAS; Elizabeth F. Neubauer, DPM, MSHA; D. Scot Malay, DPM, MSCE, FACFAS	
Can We Abandon Saw Wedge Resection in Lapidus Fusion? A Comparative Study of Joint Preparation Techniques Regarding Correction of Deformity, Union Rate, and Preservation of First Ray Length	1118
Troy J. Boffeli, DPM, FACFAS; Shelby B. Hyllengren, DPM, FACFAS	
The Impact of α-Defensin Test in Diagnosing Periprosthetic Infection After Total Ankle Arthroplasty	1125
Darius M. Thiesen, MD; Alina Koniker; Thorsten Gehrke, MD; Philipp Linke; Malte Ohlmeier, MD; Jochen Salber, MD, PhD; Mustafa Citak, MD, PhD	

Lapiplasty®

3-Plane Correction at the CORA

10,000+ Procedures

10 Publications

1 Complete Solution

- ✓ Instrumented Reproducibility
- ✓ *Rapid* Weight-bearing¹
- ✓ Low Recurrence²



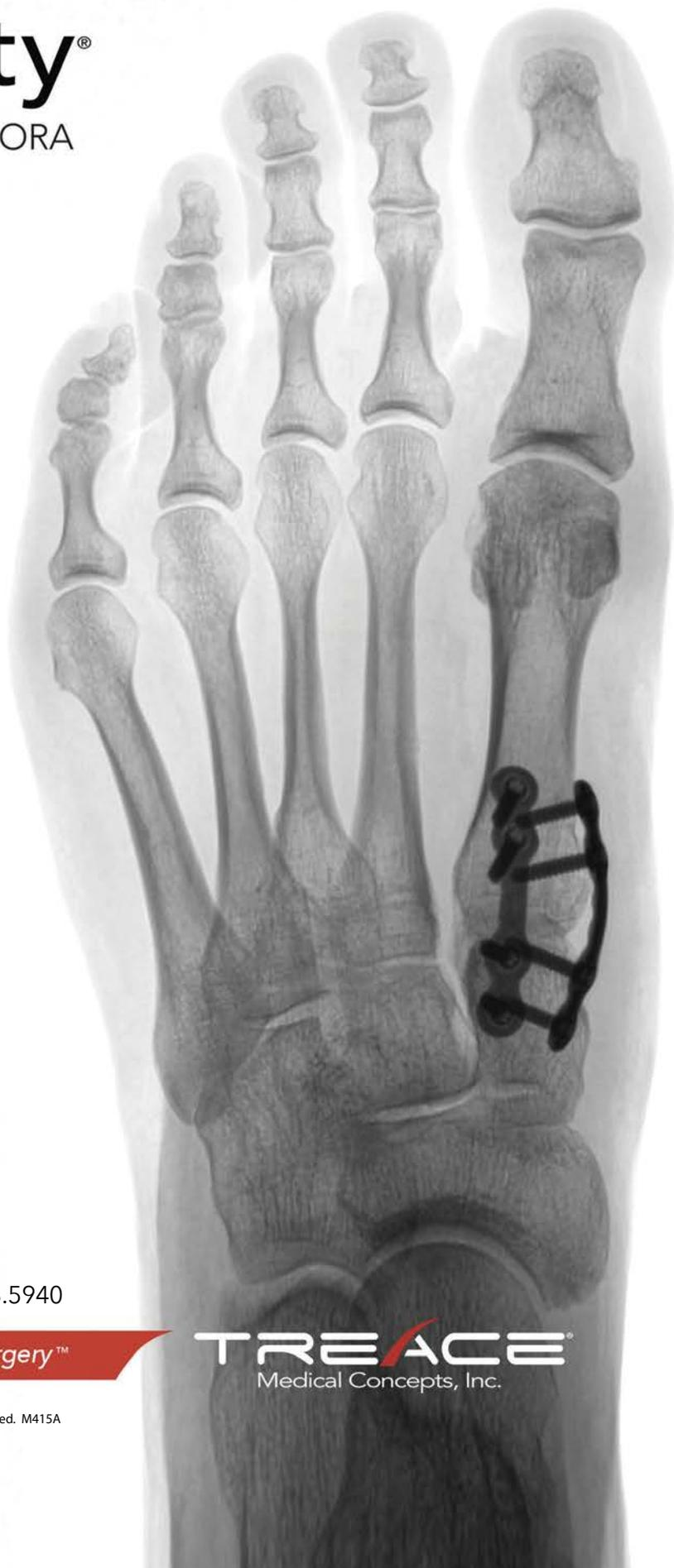

Visit Lapiplasty.com/train or call 904.373.5940

The Future of Hallux Valgus Surgery™

TREACE
Medical Concepts, Inc.

See treace.com/patents ©2019 Treace Medical Concepts, Inc. All rights reserved. M415A

¹ Smith B, et al. 2017 AOFAS Annual Meeting, Seattle, WA.

² Ray J, et al. Foot Ankle Int. 2019. [epub ahead of print]

Dimensional Changes of the Tibial Nerve and Tarsal Tunnel in Different Ankle Joint Positions in Asymptomatic Subjects	1129
Elena Bueno-Gracia, PT, PhD; Julia Salcedo-Gadea, PT; Carlos López-de-Celis, PT, PhD; Elena Salcedo-Gadea, PT; Albert Pérez-Bellmunt, PT, PhD; Elena Estébanez-de-Miguel, PT, PhD	
The Effect of Percutaneous Flexor Tenotomy on Healing and Prevention of Foot Ulcers in Patients With Claw Deformity of the Toe	1134
Peter Schmitz, MD; Ruben Scheffer, MD; Sophie De Gier, MD; Ruby M. Krol, MD; Daphne Van der Veen, MD; Luuk Smeets, MD	
Biomechanical Comparison of Locking Plate and Cancellous Screw Techniques in Medial Malleolar Fractures: A Finite Element Analysis	1138
Dajun Jiang, MD; Shi Zhan, ME; Qing Wang, MD; Ming Ling, MD; Hai Hu, MD, PhD; Weitao Jia, MD, PhD	
Delayed Healing in Metatarsal Fractures: Role of Low-Intensity Pulsed Ultrasound Treatment	1145
Robert Anderson, MD; Selene Parekh, MD; Mary Jo Braid-Forbes, MPH; R. Grant Steen, PhD	
Acute Deep Venous Thrombosis and Pulmonary Embolism in Foot and Ankle Trauma in the National Trauma Data Bank: An Update and Reanalysis	1152
Daniel C. Jupiter, PhD; Florentino Saenz, BS; William Mileski, MD; Naohiro Shibuya, MD	
Mid-Term Prospective Clinical and Radiographic Outcomes of a Modern Fixed-Bearing Total Ankle Arthroplasty	1163
Richard M. Marks, MD, FACS, FAOA	
Revision After Total Transmetatarsal Amputation	1171
Peter Kaiser, MD, PhD; Thomas Vincent Hällner, MD; Ilker Uçkay, MD; Dominik Kaiser, MD; Martin Berli, MD; Thomas Böni, MD; Felix Waibel, MD	
Reducing the Hypertensive Effects of the Prolonged Surgical Tourniquet Using a Dual-Cuff Strategy: A Prospective Randomized Controlled Trial	1177
James Stimpson, MBChB, MRCP, FRCA; Damien F. Gill, BSc MBBS, FRCS (Tr & Orth); Arman Memarzadeh, MBBS, FRCS (Tr & Orth); Mike Dunne, MBBS, MRCS; Laura Perry, MBBS, FRCA; Ahmed Magan, MBBS, FRCS (Tr & Orth); Adam Devany, MBBS, FRCS (Tr & Orth); Chandra Pasapula, BSc, MBBS, FRCS (Tr & Orth)	
Relationship Between Isokinetic Muscle Strength and Functional Tests in Chronic Ankle Instability	1187
Young Hwan Park, MD; Se Hyun Park, MS; Soo Hyun Kim, MD; Gi Won Choi, MD; Hak Jun Kim, MD, PhD	
A Modified Ponseti Method for the Treatment of Rigid Idiopathic Congenital Clubfoot	1192
Ge Zhang, MMed; Yuan Zhang, PhD; Ming Li, MMed	
A Comparison of Split Peroneus Brevis Tendon and Semitendinosus Allograft Tendon for Lateral Ankle Ligament Reconstruction	1197
Roland S. Ramdass, DPM, FACFAS; Kevin R. Grierson, DPM, AACFAS	
Intraoperative Nerve Monitoring for Tarsal Tunnel Decompression: A Surgical Technique to Improve Outcomes	1203
Gregory P. Still, DPM, FACFAS; Zeno J. Pfau, DPM; Aniela Cordoba, DPM; Daniel C. Jupiter, PhD	



Learn more at
mereteUSA.com
or call
855-MERETE1
(855-637-3831)

MECRON™ Cannulated Screw

The Proven Cannulated Screw

Merete® founder Emmanuel Anapliotis developed and launched the proven cannulated orthopaedic screw in the early 1970s. CEO Alexia Anapliotis has updated her father's historic Mecron™ headed and headless screws to exceed the expectations of 21st century foot and ankle surgeons.

**Reintroducing the proven
Mecron™ Screw System ...
redesigned for today's
foot and ankle surgeons.**



Shown:
Mecron™ Cannulated Screw for
bone reconstruction, 3.0 headless,
3.5 headless and 4.0 headless.



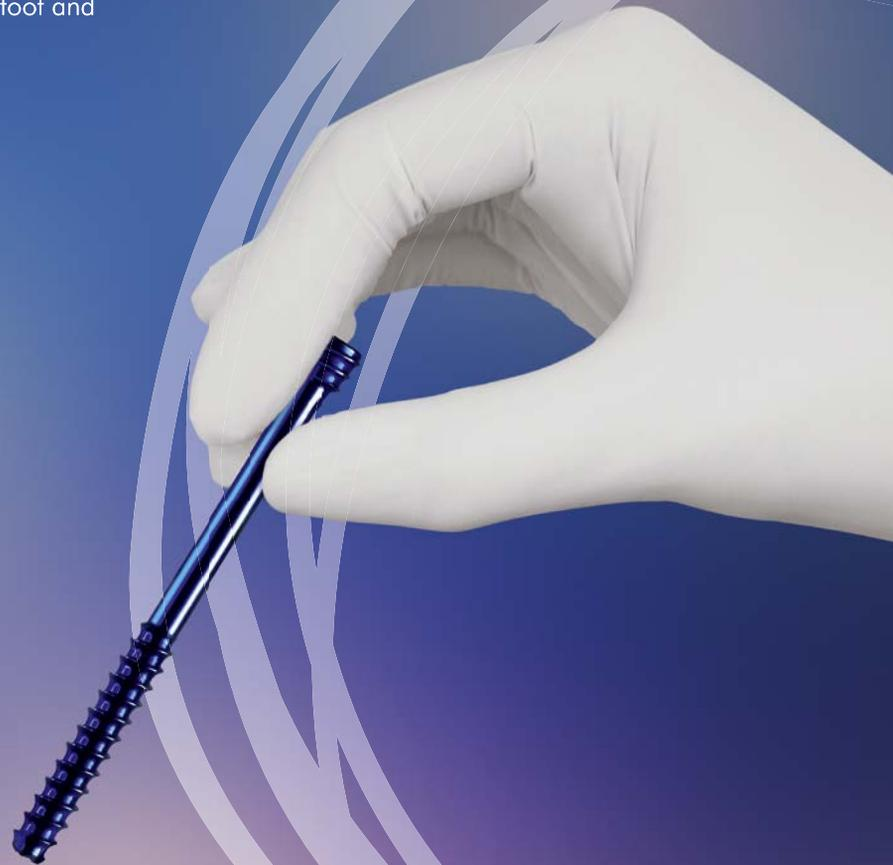

Merete Technologies, Inc.
One Lincoln Centre, 18W140 Butterfield Road, Oakbrook Terrace, IL 60181

Follow us on LinkedIn
[/company/meretetechnologies](https://www.linkedin.com/company/meretetechnologies)

All information subject to change.

Does Hallux Valgus Exhibit a Deformity Inherent to the First Metatarsal Bone?	1210
Eduardo Pedrini Cruz, MD; Felipe Victora Wagner, MD; Carlo Henning, MD; José Antônio Veiga Sanhudo, PhD; Fernando Pagnussato; Carlos Roberto Galia, PhD	
Radiographic Outcomes of a Percutaneous, Reproducible Distal Metatarsal Osteotomy for Mild and Moderate Bunions: A Multicenter Study	1215
Noman A. Siddiqui, DPM, MHA, AACFAS; Guido LaPorta, DPM, MS, FACFAS; Amanda L. Walsh, DPM, AACFAS; Jossie S. Abraham, DPM, FACFAS; Serge Beaugerard, BSc, RN, PAC; Marie Gdalevitch, MD, FRCSC	
Functional and Radiological Outcomes After Tarsal Coalition Resections: A Minimum 5-Year Follow-Up	1223
Kadir Ilker Yildiz, MD; Abdulhamit Misir, MD; Turan Bilge Kizkapan, MD; Abdi Keskin, MD; Deniz Akbulut, MD	
Acute Achilles Tendon Ruptures: Efficacy of Conservative and Surgical (Percutaneous, Open) Treatment—A Randomized, Controlled, Clinical Trial	1229
Andrea Manent, MD; Laia López, MD; Héctor Coromina, MD, PhD; Alejandro Santamaría, MD; Alejandro Domínguez, MD; Natalia Llorens, MD; Miquel Sales, MD, PhD; Sebastián Videla, MD, PhD	
Anatomical Study of the Compositions and Internal Connections of the Chiasma Plantare (Master Knot of Henry): Exploring Its Possible Clinical Impact	1235
Xin-Yue Zhao, MB; Hong-Wei Zhao, MM; Miao Yu, MB; Ze-Hua Zheng, MB; Yun Tang, MB; Miao-Miao Cui, MB; Xue-Yu Sun, MB; Xiang-Zheng Qin, MD; Yan-Qun Liu, MD	
Review Article	
Clinical Evidence for Treatment of Distal Tibiofibular Syndesmosis Injury: A Systematic Review of Clinical Studies	1245
Guoming Liu, MD; Li Chen, MD; Min Gong, MD; Fei Xing, MD; Zhou Xiang, MD	
Case Reports and Series	
Peroneal Tendon Lengthening as an Adjunct Procedure to Aid in the Reduction of the Lateral Malleolus in Diabetic Ankle Fractures: 2 Case Reports	1051
Nkechinyere Christina Nwoko; Edgardo Rodriguez-Collazo; Mitchell L. Goldflies, MD	
Endoscopic Flexor Hallucis Longus Tendon Transfer for Reconstruction of the Achilles Tendon Rupture in High-Risk Patients: A Case Series	1257
Jake I. Lee, DPM, FACFAS	
Unipolar Osteochondral Allograft Transplantation of the Ankle for Posttraumatic Tibial Necrosis: A Case Report	1262
Alexander D.B. Conti, MD; Robert D. Santrock, MD	
Cutaneous Branch of the Obturator Nerve Extending to the Medial Ankle and Foot: A Report of Two Cadaveric Cases	1267
Brittany Staples, DPM; Edward Ennedy, DO; Tae Kim, DO; Steven Nguyen, DO; Andrew Shore, DO; Thomas Vu, DO; Jonathan Labovitz, DPM, FACFAS; Mathew Wedel, PhD	
Replantation and Lengthening of a Lower Leg in a 7-Year-Old Child: A Case Report	1273
Xuchao Luo, MD; Yilizati Yilihamu, MD; Anming Liu, MD; Yu Huang, MD; Changliang Ou, MD; Yonggen Zou, MD; Xu Zhang, MD	



UNITE[®]

FOOT & ANKLE

INTELLIGENTLY DESIGNED

CHOICE COMPRESSION.



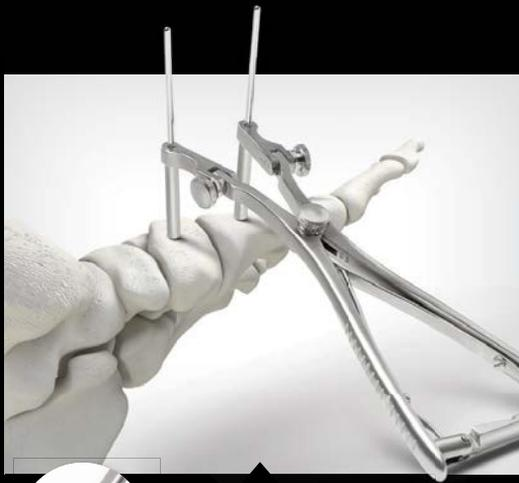

Articulating Pin Distractor provides unobstructed access to joints with the ability to converge or diverge the joint space



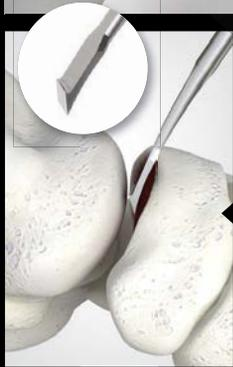

Small Joint Arthrotome short, curved design allows for enhanced joint access and dual cutting features allow for easier cartilage removal



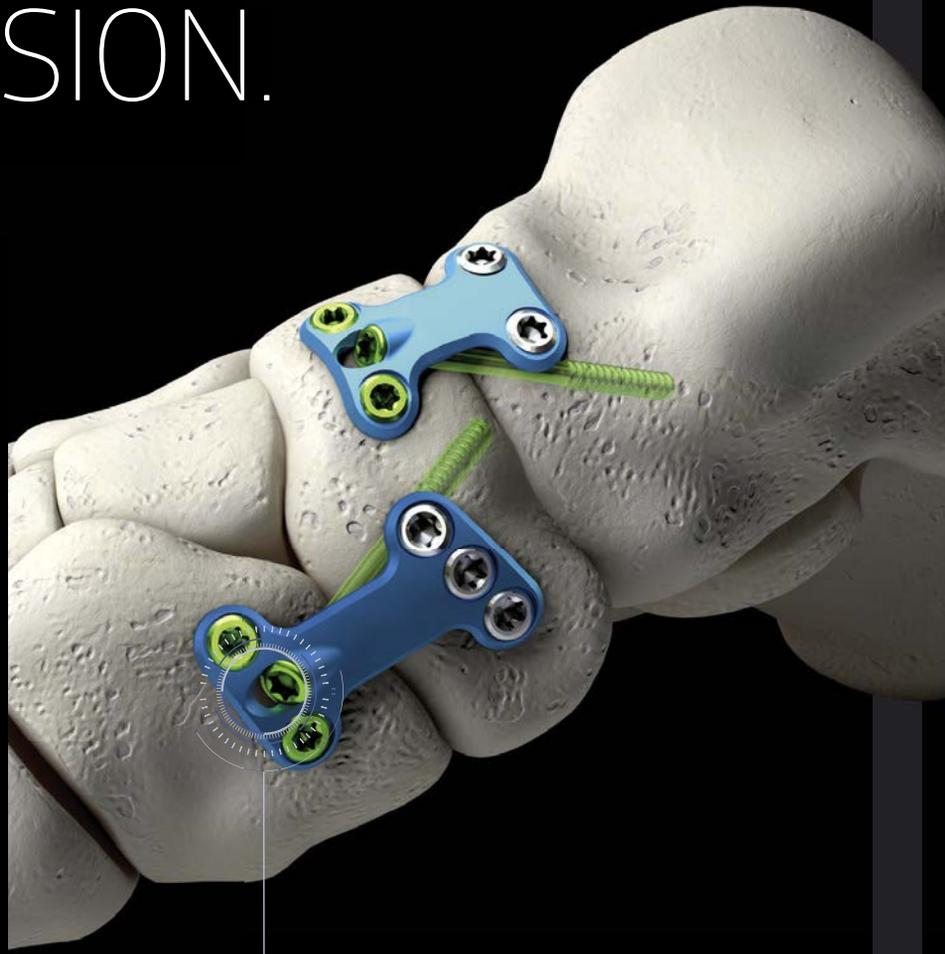

Dual mode compression allows for interfragmentary or traditional dynamic compression through the same feature

PART OF THE UNITE FOOT RECON PLATING SYSTEM.



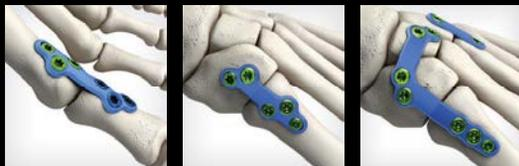

MTP FUSION

LAPIDUS

LISFRANC 1st TMT



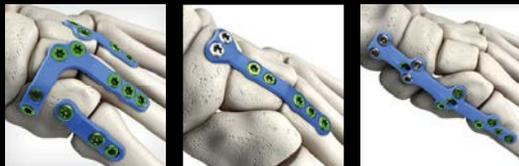

LISFRANC 2nd TMT

MIDDLE COLUMN FUSION

MEDIAL COLUMN FUSION

For more information or to schedule a case, contact your Medline UNITE representative, or visit medlineunite.com.

Local Autograft and Strong Pulvertaft Fixation Technique for Reconstruction of a Rerupture of the Extensor Hallucis Longus Tendon: A Case Report	1276
Lisa Tuennermann, MD; Martin C. Jordan, MD; Mila M. Paul, MD; Hendrik Jansen, MD; Rainer H. Meffert, MD; Stefanie Hoelscher-Doht, MD	
The Effects of Collagenase <i>Clostridium histolyticum</i> on Plantar Fibromatosis: A Case Study	1281
Jeffrey D. Lehrman, DPM, FASPS, MAPWCA, CPC; Amy L.L. Miceli, DPM, FAPWCA; Simon G. Tabchi, DPM, AACFAS; Mark A. Kaplan, MD, PhD	
Treatment of Insertional Peroneus Brevis Tendinopathy by Ultrasound-Guided Percutaneous Ultrasonic Needle Tenotomy: A Case Report	1285
Walter I. Sussman, DO; Kurt Hofmann, MD	
First Metatarsophalangeal Joint Space Area Decreases Within 1 Month After Implantation of a Polyvinyl Alcohol Hydrogel Implant: A Retrospective Radiographic Case Series	1288
Eric Shi, DPM, AACFAS; Nicholas Todd, DPM, FACFAS; Shannon Rush, DPM, FACFAS; Meagan Jennings, DPM, FACFAS; Jesse Yurgelon, DPM, AACFAS; Alan Sue, DPM, FACFAS; Christopher Bourke, DPM, AACFAS; Bob Baravarian, DPM, FACFAS; Jamey Allen, DPM, AACFAS; David Shofler, DPM, MSHS	
A Case Report of Pneumococcal Septic Arthritis Following a Respiratory and Gastrointestinal Prodrome with Accompanying Literature Review	1293
Max Solow, MD; Mohamed Sarraj, MD (Cand); Herman Johal, MD, MPH, FRCSC; Jamal Al-Asiri, MBBS, FRCSC	
Letters to the Editor	
Letter to the Editor	1298
Lawrence A. Lavery, DPM, MPH, FACFAS; Daniel C. Jupiter, PhD	
Reply to Letter to the Editor	1298
Paul J. Kim, DPM, MS, FACFAS; Tammer Elmarsafi, DPM, MBBCh	
Erratum	
Erratum	1301

JOURNAL CLUB VIDEOS

View the latest Journal Club video online at <http://www.jfas.org>. The aim of these videos is to allow readers to view a journal club session, to consider the content and to learn from the discussion, and to stimulate readers to conduct their own journal clubs at their own institutions.