

abdominal aortic aneurysm repair. *Eur J Vasc Endovasc Surg* 2011;42:489–97.

- 51 Lee JH, Park KH. Self expandable stent application to prevent limb occlusion in external iliac artery during endovascular aneurysm repair. *Ann Surg Treat Res* 2016;91:139–44.

- 52 Mangialardi N, Ronchey S, Kasemi H, Alberti V, Fazzini S, Serrao E. Percutaneous endovascular aneurysm repair with the ultra-low profile Ovation Abdominal Stent-Graft System. *J Cardiovasc Surg (torino)* 2013;54:581–7.

*Eur J Vasc Endovasc Surg* (2019) 58, 689

## COUP D'OEIL

# Retrograde Femoral Arterial Endoprosthesis Insertion for Access Site Haemorrhage After Percutaneous Endovascular Aneurysm Repair

Kersten Morgan Bates\*, Arindam Chaudhuri

Bedfordshire-Milton Keynes Vascular Centre, Bedford Hospital NHS Trust, Bedford, UK



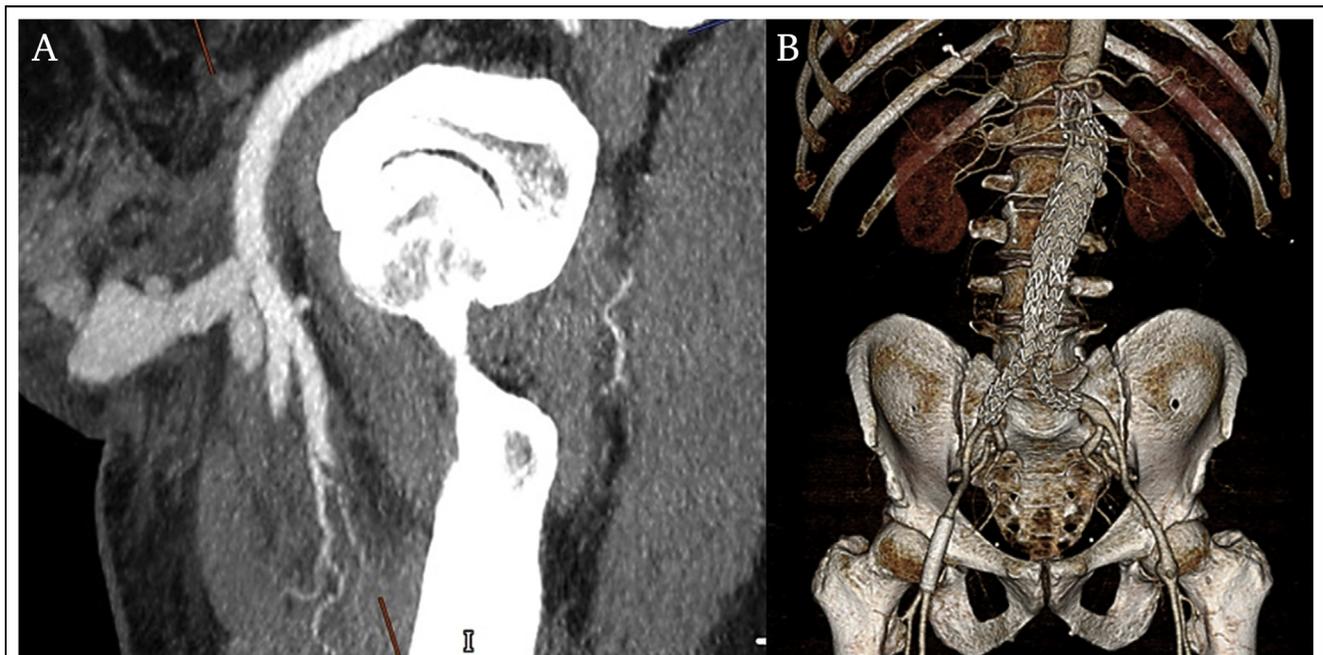

A 72 year old man developed common femoral artery haemorrhage on day 1 after emergency percutaneous endovascular repair of a 7.4 cm abdominal aortic aneurysm (A). He was of high anaesthetic risk due to concomitant biliary and chest sepsis. Deployment of a 10 × 50 mm Viabahn stent (B) (W.L. Gore & Associates, Flagstaff, AZ, USA) via percutaneous 10 F retrograde superficial femoral artery access under local anaesthetic achieved immediate haemostasis. Arterial puncture closure was via an 8 F Angio-Seal VIP (Terumo, Bagshot, UK). He was discharged on lifelong apixaban. Computed tomography scan at one month showed no bleeding, haematoma resolution, and good runoff from the stent (B).

\* Corresponding author. Bedfordshire-Milton Keynes Vascular Centre, Bedford Hospital NHS Trust, Bedford MK42 9DJ, UK.

E-mail address: [kersten.morgan-bates@nhs.net](mailto:kersten.morgan-bates@nhs.net) (Kersten Morgan Bates).

Twitter: @kmorganbates

1078-5884/Crown Copyright © 2019 Published by Elsevier B.V. on behalf of European Society for Vascular Surgery. All rights reserved.

<https://doi.org/10.1016/j.ejvs.2019.09.007>