



Contents lists available at [ScienceDirect](https://www.sciencedirect.com)

Australian Critical Care

journal homepage: www.elsevier.com/locate/aucc



Chest x-ray quiz

Question

Compiled by Marea Reading RN, Consultant Cardiothoracic Nursing Education, Sydney, NSW

Question

This is an anterior-to-posterior (AP) erect view of a 78 year-old man who complained of severe upper abdominal pain, nausea and vomiting. What abnormality is seen? And what is a likely cause?



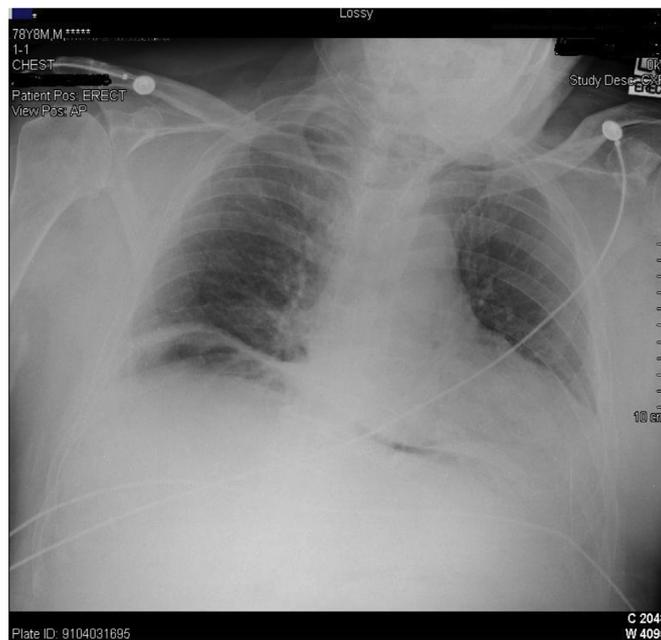

Answer and Discussion for the Chest X-ray Quiz is in page 560