

Neuroimaging

Nonparenchymal fluid is the source of increased mean diffusivity in preclinical Alzheimer's disease

Farshid Sepehrband^{a,*}, Ryan P. Cabeen^a, Giuseppe Barisano^{a,b}, Nasim Sheikh-Bahaei^{c,d},
Jeiran Choupan^{a,e}, Meng Law^{a,f}, Arthur W. Toga^a, for the Alzheimer's Disease Neuroimaging Initiative

^aLaboratory of Neuro Imaging, USC Stevens Neuroimaging and Informatics Institute, Keck School of Medicine, University of Southern California, Los Angeles, CA, USA

^bNeuroscience Graduate Program, University of Southern California, Los Angeles, CA, USA

^cDepartment of Radiology, Keck School of Medicine, University of Southern California, Los Angeles, CA, USA

^dDepartment of Neurology, Keck School of Medicine, University of Southern California, Los Angeles, CA, USA

^eDepartment of Psychology, University of Southern California, Los Angeles, CA, USA

^fRadiology and Nuclear Medicine, Alfred Health, Melbourne, Australia

Abstract

Introduction: Although increased mean diffusivity of the white matter has been repeatedly linked to Alzheimer's disease pathology, the underlying mechanism is not known.

Methods: Here, we used ADNI-3 multishell diffusion magnetic resonance imaging data to separate the diffusion signal of the parenchyma from less hindered fluid pools within the white matter such as perivascular space fluid and fluid-filled cavities.

Results: We found that the source of the pathological increase of the mean diffusivity is the increased nonparenchymal fluid, often found in lacunes and perivascular spaces. In this cohort, the cognitive decline was significantly associated with the fluid increase and not with the microstructural changes of the white matter parenchyma itself. The white matter fluid increase was dominantly observed in the sagittal stratum and anterior thalamic radiation.

Discussion: These findings are positive steps toward understanding the pathophysiology of white matter alteration and its role in the cognitive decline.

© 2019 The Authors. Published by Elsevier Inc. on behalf of the Alzheimer's Association. This is an open access article under the CC BY-NC-ND license (<http://creativecommons.org/licenses/by-nc-nd/4.0/>).

Keywords:

Preclinical AD; White matter alteration; White matter fluid; Nonparenchymal fluid

1. Introduction

White matter alteration is one of the hallmarks of Alzheimer's disease (AD) pathophysiology [1]. An emerging body of evidence suggests that white matter damage is among the earliest AD pathological changes, preceding cortical loss. Based on the two-hit vascular hypothesis [2], cerebrovascular alteration contributes to inefficient drainage

of amyloid and increases the accumulation of amyloid- β , resulting in white matter damage [3]. A recent study showed even in the absence of age-related cerebrovascular disease, white matter alteration presented well before the onset of symptoms [4]. It is also believed that tau independently [5] contributes to white matter changes within AD defined regions. These findings highlight the significance of a technique that could map white matter health.

Increased mean diffusivity (MD) of the diffusion tensor imaging (DTI) is considered the neuroimaging signature of white matter degeneration in AD [6–19]. Increased MD was also shown to be a sensitive biomarker of prodromal

*Corresponding author. Tel.: (+1) 323-442-7246; Fax: (+1) 323-442-0137.

E-mail address: farshid.sepehrband@loni.usc.edu

cerebrovascular health [20] or small vessel disease [21]. DTI, as an *in vivo*, noninvasive, and quantitative biomarker, is a valuable neuroimaging tool. However, the underlying mechanism for the increased MD is not completely understood, mainly because multiple tissue compartments with differing morphologies contribute to diffusion MRI signal, and DTI infers an average sum of all. Hence, DTI cannot determine the source of increased MD, which limits its utility in discovering the cause of the white matter alteration in AD and its efficacy as a monitoring biomarker for future treatments.

Multishell diffusion imaging, however, allows to decompose the diffusion signal into related tissue compartments [22–45] (see [46,47] for reviews), and therefore offers additional specificity to white matter composition. Here we utilized multishell diffusion images of ADNI-3 advanced neuroimaging data set to decipher the origin of the increased white matter MD associated with the cognitive decline.

2. Methods

2.1. Participants

Data used in the preparation of this article were obtained from the Alzheimer's Disease Neuroimaging Initiative (ADNI) database (<http://adni.loni.usc.edu>). Data from ADNI-3 cohort [48] were used, in which multishell diffusion MRI data are available. Data of 66 subjects with multishell diffusion MRI were downloaded from the ADNI database (<http://adni.loni.usc.edu>) [49]. To achieve a homogeneous patient group of preclinical AD, 3 subjects classified as AD were excluded. One cognitively normal (CN) subject was also excluded because of the young age (54-year-old). Subjects were divided into two groups of CN subjects ($N = 37$, 24 females) and patients with amnesic MCI ($N = 24$, 7 females). Average age of the CN ($M = 73.7$, $SD = 7.9$) and the amnesic MCI group ($M = 75.5$, $SD = 6.8$) was not statistically different ($t(59) = 0.93$, $P = .36$). The MCI group consists of patients with early cognitive decline based on Clinical Dementia Rating (CDR), Mini-Mental State Examination and Montreal Cognitive Assessment: (CDR(memory) = 0.36 ± 0.27 , CDR(global) = 0.34 ± 0.24 , Mini-Mental State Examination = 27.75 ± 2.63 , Montreal Cognitive Assessment = 24 ± 3).

2.2. Data acquisition

All ADNI-3 images used in this study were acquired using Siemens Prisma or Prisma Fit 3T scanner (Siemens Healthcare, Erlangen, Germany), on six different sites, using a standardized diffusion MRI sequence [50]. Diffusion MRI data were acquired using the following parameters: 2D echoplanar axial imaging, with sliced thickness of 2 mm, in-plane resolution of 2 mm^2 (matrix size of 1044×1044), flip angle of 90° , TE = 71 ms, TR = 3.4 s, 126 diffusion-encoding images with three b-values (6 directions for b-value = 500 s/mm^2 , 48 directions for b-value = 1000 s/mm^2 , 60 directions for b-value = 2000 s/mm^2), with 13 non-diffusion-weighted images.

2.3. Investigating the source of the MD change

A tensor-based model (DTI) was first used to compare MD measures between groups. Then a bitensor model was used to extract three parameters that could contribute to the observed MD change, namely diffusivity of the parenchyma, diffusivity of the nonparenchymal fluid (e.g., fluid in lacunes and perivascular spaces), and relative volume of the nonparenchymal fluid. Note that the value related to the amount of fluid within the voxel is not the absolute volume fraction of the fluid, rather is the signal fraction of the diffusion signal associated with the fluid (myelin and cell membrane that are made of lipids and proteins do not contribute to the magnitude of the MRI signal).

2.4. Data processing

Raw images were converted to *nifti* file format using *dcm2nii* [51]. Diffusion MRI were corrected for eddy current distortion and for involuntary movement, using FSL TOPUP and EDDY tools [52,53]. DTI and a bitensor model were fitted to diffusion data using Quantitative Imaging Toolkit [54], as described in the study by Sepehrband et al [55]. The signal fraction that was fitted into a fast diffusing compartment (nonparenchymal fluid) was extracted as white matter fluid signal (WFS). Data were analyzed using Quantitative Imaging Toolkit to examine diffusion tensor parameters in deep white matter, as defined by the Johns Hopkins University (JHU) white matter atlas [56]. The JHU regions were segmented in each scan using an automated atlas-based approach described in the study by Cabeen et al. [57], in which deformable tensor-based registration using DTI toolkit [58] was used to align the subject data to the Illinois Institute of Technology diffusion tensor template [59], and subsequently to transform the JHU atlas regions to the subject data and compute the average of each diffusion tensor parameter with each JHU region. The native space T1-weighted MRI images were used to measure estimated total intracranial volume (eTIV) and hippocampal (HC) volume using the FreeSurfer software [60], as described in the study by Sepehrband et al [61]. In addition, volume of regions with white matter hyperintensities were measured using Lesion Mapper toolkit [62] and were compared between groups, but no significant difference was observed ($P = .7$).

2.5. Statistical analysis

We used a generalized linear model to investigate the association between WFS and cognitive stage using an ordinary least square fitting routine, implemented with the statsmodels.OLS module in Python 3.5.3 (StatsModels version 0.8.0—other Python packages that were used are Pandas version 0.20.3 and NumPy version 1.13.1). Median values of each region were used to remove the effect of imperfect boundary selection in periventricular areas. Measures from bilateral regions were averaged. Multiple regressions were fitted to regional values, one region at a time. For every instance, sex,

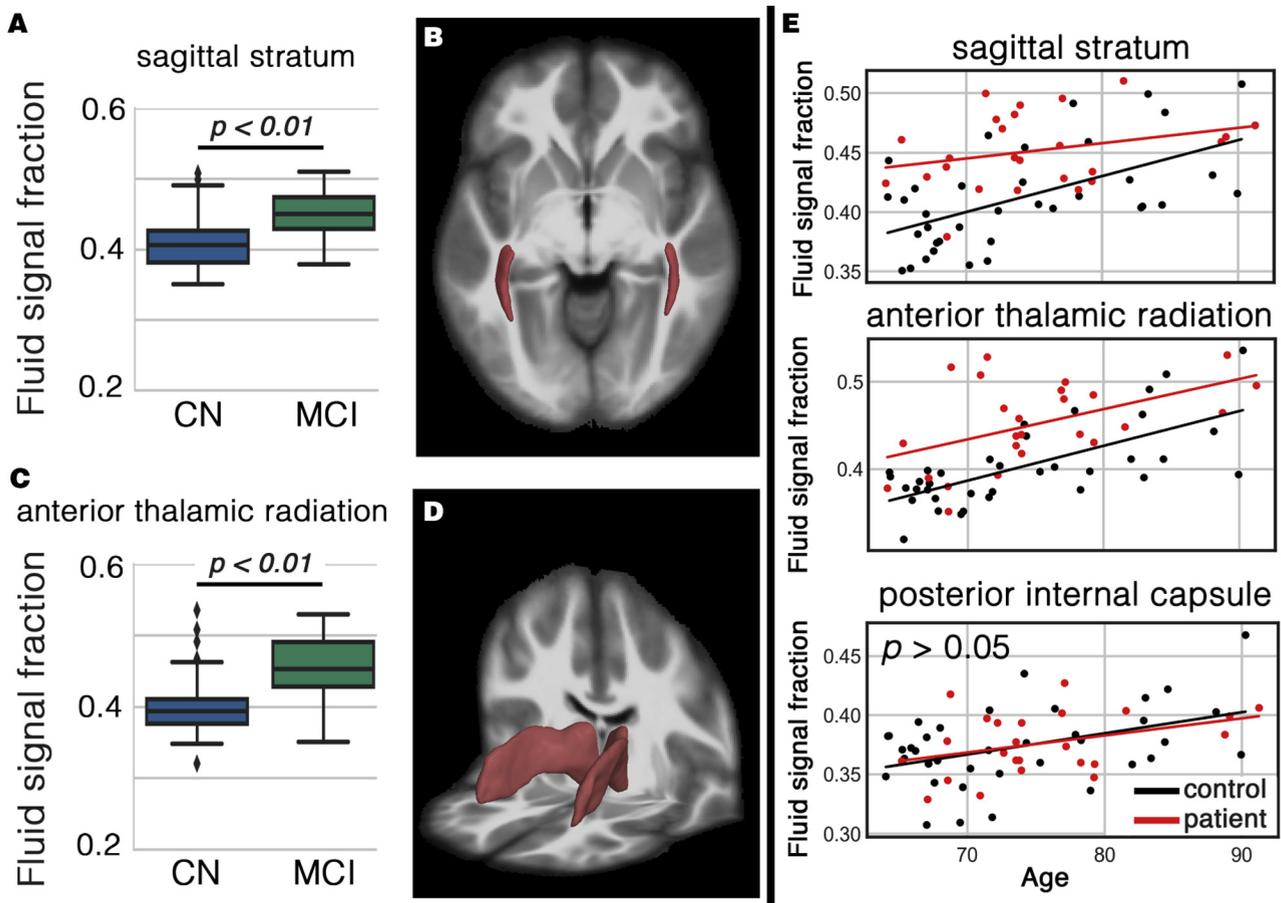

Fig. 2. White matter regions with significant higher white matter fluid signal (WFS) in cognitively impaired subjects. A shows the increased WFS in sagittal stratum. Sagittal stratum area is illustrated in B. Scatter plots C and D are related to the anterior thalamic area. Last column (E) shows the WFS of both groups as a function of age. Posterior internal capsule included as an example with no statistical difference to appreciate the extent of change in the affected white matter regions.

free water compartment is a sensitive marker of preclinical AD [68]. More recently, Dumont et al. showed that the free water compartment differentiates MCI from AD [69]. Our results corroborate these findings. However, unlike these studies, we did not use a fixed, free diffusing model for nonparenchymal fluid because of physiological and pathological factors that could affect the diffusivity of this compartment. Methodological details of dual-compartment modeling of diffusion MRI is presented in the study by Sepehrband et al [55].

In this study, we observed increase in diffusivity of the nonparenchymal fluid with age, but not between groups. Accumulation of toxic substances in extracellular, interstitial, cerebrospinal, and perivascular space fluids is expected to affect the composition of the fluid [63,67]. Such a compositional change could affect, most likely to a small degree, the diffusivity of the fluid in these regions. We speculate that a larger sample size and more advanced statistical approaches are required to capture such a subtle change.

Recently many studies claimed that the increased white matter fluid in AD might be secondary to vascular changes

[2,70], such as pericyte degeneration [71] and blood-brain barrier breakdown [72,73]; however, its temporal association with other AD markers is unknown. In sagittal stratum and anterior thalamic radiation, the WFS between-group differences were smaller in the older subjects, suggesting that the WFS may have reached or approached a plateau. In addition, the large WFS difference of the sagittal stratum in younger patients suggests that this region may be vulnerable to early-stage changes. Such accelerated and spatially differentiated white matter fluid increase demands further investigations.

Acknowledgments

This work was supported by NIH grants: 2P41EB015922-21, 1P01AG052350-01 and USC ADRC 5P50AG005142. The content is solely the responsibility of the authors and does not necessarily represent the official views of the NIH. ADNI: Data collection and sharing for this project was funded by the Alzheimer's Disease Neuroimaging Initiative (ADNI) (National Institutes of Health Grant U01 AG024904) and DOD ADNI (Department of Defense award number W81XWH-12-2-0012). ADNI is funded

by the National Institute on Aging, the National Institute of Biomedical Imaging and Bioengineering, and through generous contributions from the following: AbbVie, Alzheimer's Association; Alzheimer's Drug Discovery Foundation; Araclon Biotech; BioClinica, Inc.; Biogen; Bristol-Myers Squibb Company; CereSpir, Inc.; Cogstate; Eisai Inc.; Elan Pharmaceuticals, Inc.; Eli Lilly and Company; EuroImmun; F. Hoffmann-La Roche Ltd and its affiliated company Genentech, Inc.; Fujirebio; GE Healthcare; IXICO Ltd.; Janssen Alzheimer Immunotherapy Research & Development, LLC.; Johnson & Johnson Pharmaceutical Research & Development LLC.; Lumosity; Lundbeck; Merck & Co., Inc.; Meso Scale Diagnostics, LLC.; NeuroRx Research; Neurotrack Technologies; Novartis Pharmaceuticals Corporation; Pfizer Inc.; Piramal Imaging; Servier; Takeda Pharmaceutical Company; and Transition Therapeutics. The Canadian Institutes of Health Research is providing funds to support ADNI clinical sites in Canada. Private sector contributions are facilitated by the Foundation for the National Institutes of Health (www.fnih.org). The grantee organization is the Northern California Institute for Research and Education, and the study is coordinated by the Alzheimer's Therapeutic Research Institute at the University of Southern California. ADNI data are disseminated by the Laboratory for Neuro Imaging at the University of Southern California.

RESEARCH IN CONTEXT

1. Systematic review: The authors reviewed the literature using conventional approaches such as searching PubMed repository. While increased mean diffusivity of the white matter has been repeatedly linked to Alzheimer's disease pathology, the underlying mechanism is not known.
2. Interpretation: We found that the source of the pathological increase of the mean diffusivity is the increased nonparenchymal fluid, often found in lacunes and perivascular spaces. The white matter fluid increase was dominantly observed in the sagittal striatum and anterior thalamic radiation.
3. Future directions: Such mechanistic understanding of the pathological signal change could enable treatment monitoring through noninvasive neuroimaging techniques. Future focuses on the longitudinal alteration of the white matter fluid could lead to better understanding of the early-stage changes of the AD pathology.

References

- [1] Brun A, Englund E. A white matter disorder in dementia of the Alzheimer type: A pathoanatomical study. *Ann Neurol* 1986;19:253-62.
- [2] Zlokovic BV. Neurovascular pathways to neurodegeneration in Alzheimer's disease and other disorders. *Nat Rev Neurosci* 2011;12:723-38.
- [3] Iturria-Medina Y, Sotero RC, Toussaint PJ, Mateos-Pérez JM, Evans AC, Weiner MW, et al. Early role of vascular dysregulation on late-onset Alzheimer's disease based on multifactorial data-driven analysis. *Nat Commun* 2016;7:11934.
- [4] Araque Caballero MÁ, Suárez-Calvet M, Duering M, Franzmeier N, Benzinger T, Fagan AM, et al. White matter diffusion alterations precede symptom onset in autosomal dominant Alzheimer's disease. *Brain* 2018;141:3065-80.
- [5] Strain JF, Smith RX, Beaumont H, Roe CM, Gordon BA, Mishra S, et al. Loss of white matter integrity reflects tau accumulation in Alzheimer disease defined regions. *Neurology* 2018;91:e313-8.
- [6] Kantarci K, Schwarz CG, Reid RI, Przybelski SA, Lesnick TG, Zuk SM, et al. White matter integrity determined with diffusion tensor imaging in older adults without dementia: Influence of amyloid load and neurodegeneration. *JAMA Neurol* 2014;71:1547-54.
- [7] Kantarci K, Murray ME, Schwarz CG, Reid RI, Przybelski SA, Lesnick T, et al. White-matter integrity on DTI and the pathologic staging of Alzheimer's disease. *Neurobiol Aging* 2017;56:172-9.
- [8] Wolf D, Fischer FU, Scheurich A, Fellgiebel A. Non-linear association between cerebral amyloid deposition and white matter microstructure in cognitively healthy older adults. *J Alzheimers Dis* 2015;47:117-27.
- [9] Agosta F, Pievani M, Sala S, Geroldi C, Galluzzi S, Frisoni GB, et al. White matter damage in Alzheimer disease and its relationship to gray matter atrophy. *Radiology* 2011;258:853-63.
- [10] Mayo CD, Mazerolle EL, Ritchie L, Fisk JD, Gawryluk JR. Longitudinal changes in microstructural white matter metrics in Alzheimer's disease. *Neuroimage Clin* 2017;13:330-8.
- [11] Nir TM, Jahanshad N, Villalon-Reina JE, Toga AW, Jack CR, Weiner MW, et al. Effectiveness of regional DTI measures in distinguishing Alzheimer's disease, MCI, and normal aging. *Neuroimage Clin* 2013;3:180-95.
- [12] Acosta-Cabronero J, Nestor PJ. Diffusion tensor imaging in Alzheimer's disease: Insights into the limbic-diencephalic network and methodological considerations. *Front Aging Neurosci* 2014;6:1-21.
- [13] Cavado E, Lista S, Rojkova K, Chiesa PA, Houot M, Brueggen K, et al. Disrupted white matter structural networks in healthy older adult APOE ε4 carriers—An international multicenter DTI study. *Neuroscience* 2017;357:119-33.
- [14] Fellgiebel A, Wille P, Müller MJ, Winterer G, Scheurich A, Vucurevic G, et al. Ultrastructural hippocampal and white matter alterations in mild cognitive impairment: A diffusion tensor imaging study. *Dement Geriatr Cogn Disord* 2004;18:101-8.
- [15] Naggara O, Oppenheim C, Rieu D, Raoux N, Rodrigo S, Dalla Barba G, et al. Diffusion tensor imaging in early Alzheimer's disease. *Psychiatry Res* 2006;146:243-9.
- [16] Choi SJ, Lim KO, Monteiro I, Reisberg B. Diffusion tensor imaging of frontal white matter microstructure in early Alzheimer's disease: A preliminary study. *J Geriatr Psychiatry Neurol* 2005;18:12-9.
- [17] Zhang Y, Schuff N, Jahng G-H, Bayne W, Mori S, Schad L, et al. Diffusion tensor imaging of cingulum fibers in mild cognitive impairment and Alzheimer disease. *Neurology* 2007;68:13-9.
- [18] Zhang Y, Schuff N, Du A-T, Rosen HJ, Kramer JH, Gorno-Tempini ML, et al. White matter damage in frontotemporal dementia and Alzheimer's disease measured by diffusion MRI. *Brain* 2009;132:2579-92.
- [19] Amlien IK, Fjell AM. Diffusion tensor imaging of white matter degeneration in Alzheimer's disease and mild cognitive impairment. *Neuroscience* 2014;276:206-15.

- [20] Vemuri P, Lesnick TG, Przybelski SA, Graff-Radford J, Reid RI, Lowe VJ, et al. Development of a cerebrovascular MRI biomarker for cognitive aging. *Ann Neurol* 2018;84:705–16.
- [21] Baykara E, Gesierich B, Adam R, Tuladhar AM, Biesbroek JM, Koek HL, et al. A novel imaging marker for small vessel disease based on skeletonization of white matter tracts and diffusion histograms. *Ann Neurol* 2016;80:581–92.
- [22] Sepehrband F, O'Brien K, Barth M. A time-efficient acquisition protocol for multipurpose diffusion-weighted microstructural imaging at 7 Tesla. *Magn Reson Med* 2017;78:2170–84.
- [23] Burcaw LM, Fieremans E, Novikov DS. Mesoscopic structure of neuronal tracts from time-dependent diffusion. *Neuroimage* 2015;114:18–37.
- [24] Tournier JD, Yeh CH, Calamante F, Cho KH, Connelly A, Lin CP. Resolving crossing fibres using constrained spherical deconvolution: Validation using diffusion-weighted imaging phantom data. *Neuroimage* 2008;42:617–25.
- [25] Assaf Y, Blumenfeld-Katzir T, Yovel Y, Basser PJ. AxCaliber: A method for measuring axon diameter distribution from diffusion MRI. *Magn Reson Med* 2008;59:1347–54.
- [26] Wedeen VJ, Wang RP, Schmahmann JD, Benner T, Tseng WYI, Dai G, et al. Diffusion spectrum magnetic resonance imaging (DSI) tractography of crossing fibers. *Neuroimage* 2008;41:1267–77.
- [27] Assaf Y, Pasternak O. Diffusion tensor imaging (DTI)-based white matter mapping in brain research: A review. *J Mol Neurosci* 2008;34:51–61.
- [28] Jespersen SN, Kroenke CD, Østergaard L, Ackerman JH, Yablonskiy DA. Modeling dendrite density from magnetic resonance diffusion measurements. *Neuroimage* 2007;34:1473–86.
- [29] Descoteaux M, Angelino E, Fitzgibbons S, Deriche R. Regularized, fast, and robust analytical Q-ball imaging. *Magn Reson Med* 2007;58:497–510.
- [30] Alexander AL, Lee JE, Lazar M, Field AS. Diffusion tensor imaging of the brain. *Neurotherapeutics* 2007;4:316–29.
- [31] Hassan MK, ul-Haq M, Amin M, Tahirullah, Nawaz A, Ullah H. Association between baseline parameters and end of treatment response to combination of conventional interferon & ribavirin in patients with chronic hepatitis C. *J Postgrad Med Inst* 2014;28:149–53.
- [32] Sukstanskii AL, Yablonskiy DA, Ackerman JH. Effects of permeable boundaries on the diffusion-attenuated MR signal: Insights from a one-dimensional model. *J Magn Reson* 2004;170:56–66.
- [33] Pierpaoli C, Jones DK. Removing CSF contamination in brain DT-MRIs by using a two-compartment tensor model. *Int Soc Magn Reson Med Meet* 2004;c:1215.
- [34] Sepehrband F, Clark KA, Ullmann JFP, Kurniawan ND, Leanage G, Reutens DC, et al. Brain tissue compartment density estimated using diffusion-weighted MRI yields tissue parameters consistent with histology. *Hum Brain Mapp* 2015;36:3687–702.
- [35] Sundgren PC, Dong Q, Gómez-Hassan D, Mukherji SK, Maly P, Welsh R. Diffusion tensor imaging of the brain: Review of clinical applications. *Neuroradiology* 2004;46:339–50.
- [36] Horsfield MA, Jones DK. Applications of diffusion-weighted and diffusion tensor MRI to white matter diseases—A review. *NMR Biomed* 2002;15:570–7.
- [37] Alexander AL, Hasan KM, Lazar M, Tsuruda JS, Parker DL. Analysis of partial volume effects in diffusion-tensor MRI. *Magn Reson Med* 2001;45:770–80.
- [38] Le Bihan D, Mangin JF, Poupon C, Clark CA, Pappata S, Molko N, et al. Diffusion tensor imaging: Concepts and applications. *J Magn Reson Imaging* 2001;13:534–46.
- [39] Novikov DS, Fieremans E, Jensen JH, Helpert JA. Characterizing microstructure of living tissues with time-dependent diffusion. *Proc Natl Acad Sci* 2012;111:5088–93.
- [40] Panagiotaki E, Walker-Samuel S, Siow B, Johnson SP, Rajkumar V, Pedley RB, et al. Noninvasive quantification of solid tumor microstructure using VERDICT MRI. *Cancer Res* 2014;74:1902–12.
- [41] Zhu D, Li K, Faraco CC, Deng F, Zhang D, Guo L, et al. Optimization of functional brain ROIs via maximization of consistency of structural connectivity profiles. *Neuroimage* 2012;59:1382–93.
- [42] Wang Y, Wang Q, Haldar JP, Yeh FC, Xie M, Sun P, et al. Quantification of increased cellularity during inflammatory demyelination. *Brain* 2011;134:3587–98.
- [43] Fieremans E, Jensen JH, Helpert JA. White matter characterization with diffusional kurtosis imaging. *Neuroimage* 2011;58:177–88.
- [44] Alexander DC, Hubbard PL, Hall MG, Moore EA, Ptito M, Parker GJM, et al. Orientationally invariant indices of axon diameter and density from diffusion MRI. *Neuroimage* 2010;52:1374–89.
- [45] Jespersen SN, Bjarkam CR, Nyengaard JR, Chakravarty MM, Hansen B, Vosegaard T, et al. Neurite density from magnetic resonance diffusion measurements at ultrahigh field: Comparison with light microscopy and electron microscopy. *Neuroimage* 2010;49:205–16.
- [46] Novikov DS, Fieremans E, Jespersen SN, Kiselev VG. Quantifying brain microstructure with diffusion MRI: Theory and parameter estimation. *NMR Biomed* 2016;0:e3998.
- [47] Alexander DC, Dyrby TB, Nilsson M, Zhang H. Imaging brain microstructure with diffusion MRI: Practicality and applications. *NMR Biomed* 2019;32:e3841.
- [48] Weiner MW, Veitch DP, Aisen PS, Beckett LA, Cairns NJ, Green RC, et al. The Alzheimer's Disease Neuroimaging Initiative 3: Continued innovation for clinical trial improvement. *Alzheimers Dement* 2017;13:561–71.
- [49] Toga AW, Crawford KL. The informatics core of the Alzheimer's disease neuroimaging initiative. *Alzheimers Dement* 2010;6:247–56.
- [50] Wyman BT, Harvey DJ, Crawford K, Bernstein MA, Carmichael O, Cole PE, et al. Standardization of analysis sets for reporting results from ADNI MRI data. *Alzheimers Dement* 2013;9:332–7.
- [51] Li X, Morgan PS, Ashburner J, Smith J, Rorden C. The first step for neuroimaging data analysis: DICOM to NIFTI conversion. *J Neurosci Methods* 2016;264:47–56.
- [52] Andersson JLR, Skare S, Ashburner J. How to correct susceptibility distortions in spin-echo echo-planar images: Application to diffusion tensor imaging. *Neuroimage* 2003;20:870–88.
- [53] Andersson JLR, Xu J, Yacoub E, Auerbach E, Moeller S, Ugurbil K. A comprehensive Gaussian process framework for correcting distortions and movements in diffusion images. *Jt Annu Meet Ismrm-esmrm* 2012;20:2426.
- [54] Cabeen RP, Laidlaw DH, Toga AW. Quantitative imaging toolkit: Software for interactive 3D visualization, data exploration, and computational analysis of neuroimaging datasets. *Proceedings of the International Society for Magnetic Resonance in Medicine (ISMRM)* 2018:2854.
- [55] Sepehrband F, Cabeen RP, Choupan J, Barisano G, Law M, Toga AW; Alzheimer's Disease Neuroimaging Initiative, Perivascular space fluid contributes to diffusion tensor imaging changes in white matter. *BioRxiv* 2019:395012.
- [56] Mori S, Oishi K, Jiang H, Jiang L, Li X, Akhter K, et al. Stereotaxic white matter atlas based on diffusion tensor imaging in an ICBM template. *Neuroimage* 2008;40:570–82.
- [57] Cabeen RP, Bastin ME, Laidlaw DH. A Comparative evaluation of voxel-based spatial mapping in diffusion tensor imaging. *Neuroimage* 2017;146:100–12.
- [58] Zhang H, Yushkevich PA, Alexander DC, Gee JC. Deformable registration of diffusion tensor MR images with explicit orientation optimization. *Med Image Anal* 2006;10:764–85.
- [59] Zhang S, Peng H, Dawe RJ, Arfanakis K. Enhanced ICBM diffusion tensor template of the human brain. *Neuroimage* 2011;54:974–84.
- [60] Fischl B. Freesurfer. *Neuroimage* 2012;62:774–81.
- [61] Sepehrband F, Lynch KM, Cabeen RP, Gonzalez-Zacarias C, Zhao L, D'Arcy M, et al. Neuroanatomical morphometric characterization of sex differences in youth using statistical learning. *Neuroimage* 2018;172:217–27.

- [62] Wetter NC, Hubbard EA, Motl RW, Sutton BP. Fully automated open-source lesion mapping of T2-FLAIR images with FSL correlates with clinical disability in MS. *Brain Behav* 2016;6:1–9.
- [63] Park L, Uekawa K, Garcia-Bonilla L, Koizumi K, Murphy M, Pistik R, et al. Brain perivascular macrophages initiate the neurovascular dysfunction of Alzheimer abeta peptides. *Circ Res* 2017;121:258–69.
- [64] Bakker ENTP, Bacskaï BJ, Arbel-Ornath M, Aldea R, Bedussi B, Morris AWJ, et al. Lymphatic clearance of the brain: Perivascular, paravascular and significance for neurodegenerative diseases. *Cell Mol Neurobiol* 2016;36.
- [65] Gold G, Kövari E, Herrmann FR, Canuto A, Hof PR, Michel J-P, et al. Cognitive consequences of thalamic, basal ganglia, and deep white matter lacunes in brain aging and dementia. *Stroke* 2005;36:1184–8.
- [66] Wardlaw JM, Smith EE, Biessels GJ, Cordonnier C, Fazekas F, Frayne R, et al. Neuroimaging standards for research into small vessel disease and its contribution to ageing and neurodegeneration. *Lancet Neurol* 2013;12:822–38.
- [67] Rasmussen MK, Mestre H, Nedergaard M. The glymphatic pathway in neurological disorders. *Lancet Neurol* 2018;17:1016–24.
- [68] Hoy AR, Ly M, Carlsson CM, Okonkwo OC, Zetterberg H, Blennow K, et al. Microstructural white matter alterations in preclinical Alzheimer's disease detected using free water elimination diffusion tensor imaging. *PLoS One* 2017;12:1–21.
- [69] Dumont M, Roy M, Jodoin P-M, Morency FC, Houde J-C, Xie Z, et al. Free water in white matter differentiates MCI and AD from control subjects. *BioRxiv* 2019:537092.
- [70] Sweeney MD, Kisler K, Montagne A, Toga AW, Zlokovic BV. The role of brain vasculature in neurodegenerative disorders. *Nat Neurosci* 2018;21:1318–31.
- [71] Montagne A, Nikolakopoulou AM, Zhao Z, Sagare AP, Si G, Lazic D, et al. Pericyte degeneration causes white matter dysfunction in the mouse central nervous system. *Nat Med* 2018;24:326.
- [72] Nation DA, Sweeney MD, Montagne A, Sagare AP, D'Orazio LM, Pachicano M, et al. Blood–brain barrier breakdown is an early biomarker of human cognitive dysfunction. *Nat Med* 2019;25:270–6.
- [73] Sweeney MD, Sagare AP, Zlokovic BV. Blood–brain barrier breakdown in Alzheimer disease and other neurodegenerative disorders. *Nat Rev Neurol* 2018;14:133.