



Radiomics in multiple sclerosis and neuromyelitis optica spectrum disorder

Yaou Liu^{1,2,3,4} · Di Dong^{5,6} · Liwen Zhang^{5,6} · Yali Zang^{5,6} · Yunyun Duan^{1,2} · Xiaolu Qiu⁴ · Jing Huang⁴ · Huiqing Dong⁷ · Frederik Barkhof^{3,8} · Chaoen Hu^{5,6} · Mengjie Fang^{5,6} · Jie Tian^{5,6} · Kuncheng Li^{1,4}

Received: 21 August 2018 / Revised: 29 October 2018 / Accepted: 18 January 2019 / Published online: 15 February 2019
© European Society of Radiology 2019

Abstract

Objective To develop and validate an individual radiomics nomogram for differential diagnosis between multiple sclerosis (MS) and neuromyelitis optica spectrum disorder (NMOSD).

Methods We retrospectively collected 67 MS and 68 NMOSD with spinal cord lesions as a primary cohort and prospectively recruited 28 MS and 26 NMOSD patients as a validation cohort. Radiomic features were extracted from the spinal cord lesions. A prediction model for differentiating MS and NMOSD was built by combining the radiomic features with several clinical and routine MRI measurements. The performance of the model was assessed with respect to its calibration plot and clinical discrimination in the primary and validation cohorts.

Results Nine radiomics features extracted from an initial set of 485, predominantly reflecting lesion heterogeneity, combined with lesion length, patient sex, and EDSS, were selected to build the model for differentiating MS and NMOSD. The areas under the ROC curves (AUC) for differentiating the two diseases were 0.8808 and 0.7115, for the primary and validation cohort, respectively. This model demonstrated good calibration (C-index was 0.906 and 0.802 in primary and validation cohort).

Conclusions A validated nomogram that incorporates the radiomic signature of spinal cord lesions, as well as cord lesion length, sex, and EDSS score, can usefully differentiate MS and NMOSD.

Key Points

- Radiomic features of spinal cord lesions in MS and NMOSD were different.
- Radiomic signatures can capture pathological alterations and help differentiate MS and NMOSD.

Keywords Multiple sclerosis · Neuromyelitis optica spectrum disorder · Radiomics · Nomogram · Magnetic resonance imaging

Yaou Liu and Di Dong contributed equally to this work.

Electronic supplementary material The online version of this article (<https://doi.org/10.1007/s00330-019-06026-w>) contains supplementary material, which is available to authorized users.

✉ Yaou Liu
asiaeurope80@gmail.com

✉ Jie Tian
tian@ieee.org

⁴ Department of Radiology, Xuanwu Hospital, Capital Medical University, Beijing 100053, People's Republic of China

⁵ CAS Key Laboratory of Molecular Imaging, Institute of Automation, Chinese Academy of Sciences, Beijing, China

⁶ University of Chinese Academy of Sciences, Beijing, China

⁷ Department of Neurology, Xuanwu Hospital, Capital Medical University, Beijing 100053, People's Republic of China

⁸ Institutes of Neurology and Healthcare Engineering, UCL, London, UK

¹ Department of Radiology, Beijing Tiantan Hospital, Capital Medical University, Beijing 100050, People's Republic of China

² Tiantan Image Research Center, China National Clinical Research Center for Neurological Diseases, Beijing 100050, People's Republic of China

³ Department of Radiology and Nuclear Medicine, Neuroscience Campus Amsterdam, VU University Medical Center, 1007 MB Amsterdam, The Netherlands

Abbreviations

| | |
|-------|---|
| AUC | Areas under the ROC curves |
| EDSS | Expanded disability status scale |
| LASSO | Least absolute shrinkage and selection operator |
| LETM | Longitudinal extensive transverse myelitis |
| MS | Multiple sclerosis |
| NMOSD | Neuromyelitis optica spectrum disorder |
| ROC | Receiver operating characteristic |
| ROI | Region of interest |
| RRMS | Relapsing-remitting MS |

Introduction

Multiple sclerosis (MS) and neuromyelitis optica spectrum disorder (NMOSD) are the two major inflammatory demyelinating diseases of the central nervous system [1, 2]. Clinically distinguishing the two diseases is critical, because their prognoses and treatments differ [2], and some MS treatments can exacerbate NMOSD [3, 4]. Despite the existence of diagnostic criteria [5–7], the differential diagnosis of the two diseases can be difficult [8], especially at the clinical onset. It is crucial to identify new effective biomarkers for quantifying the pathological alterations and accurately differentiating the two diseases, ideally biomarkers obtainable from routine clinical MRI data.

The principal MRI findings in both MS and NMOSD are spinal cord lesions, which are assessed visually, and described qualitatively based on the clinical imaging settings [2, 9]. The lesion characteristics cannot, however, be evaluated quantitatively by visual inspection.

Quantitative comprehensive evaluation of the lesions, such as textural or wavelet features, needs advanced analysis techniques. The radiomics method, as an emerging and attractive field, is the process of converting medical images into high-dimensional, mineable data via high-throughput extraction of quantitative features, followed by subsequent data analysis for decision support [10, 11]. Radiomic features have great potential to provide valuable information for clarifying pathophysiology, assisting in differential diagnosis, and guiding personalized therapy in MS and NMOSD. A nomogram uses a set of discriminative features derived from a regression model and assigns each feature a weight that represents its value for clinical prediction [12].

This study aims to investigate the radiomic features of spinal cord lesions in MS and NMOSD and to develop and validate a nomogram that incorporates the radiomic signature and other clinical variables, for individualized differential diagnosis of the two diseases.

Materials and methods

Standard protocol approvals, registrations, and patient consents

The institutional review board of Xuanwu Hospital, Capital Medical University, approved the study, and written informed consent was obtained from each participant prior to participation.

Participants

A total of 189 patients with spinal cord lesions, including 95 patients with MS and 94 with NMOSD, were recruited from Department of Radiology, Xuanwu Hospital, Capital Medical University. For the primary cohort, we retrospectively enrolled 67 MS and 68 NMOSD patients, from January 2015 to June 2016. A validation cohort was collected prospectively, including 28 consecutive patients with MS and 26 with NMOSD, from July 2016 to December 2016. The inclusion criteria for this study were (1) a confirmed diagnosis of either NMOSD, according to the standard diagnosis criteria [6], or relapsing-remitting MS (RRMS), according to the 2010 McDonald criteria [13]; (2) spinal cord lesions visible on T2 images; (3) being in remission (relapse-free for at least 4 weeks) and without treatment by disease-modifying medications within 4 weeks before the MRI scans, to exclude the confounding effects of edema or medication on the MRI measurements; and (4) to exclude the possible diagnostic confounders of AQP4-negative NMO patients, all included patients with NMOSD were anti-AQP4 antibody positive. The exclusion criteria included (1) a history of spinal cord injury or clinically significant neurologic disease other than MS or NMOSD and (2) image artifacts or incomplete clinical information. The principal demographic and clinical characteristics of the patients are shown in Table 1.

MRI acquisition

All spinal cord MRI scans were performed using a 3.0 Tesla MR system (Siemens Magnetom Trio Tim system). Whole spinal cord (cervical, thoracic, and lumbar) imaging included 3-mm-thick sagittal sections and 4-mm-thick axial sections using turbo spin-echo T2-weighted sequences (TR/TE: 3000/130 ms, in-plane resolution 1.0 mm², field of view = 320 × 260 mm²). Hyperintense cord lesions were marked as regions of interest (ROIs) on sagittal T2-weighted images by an experienced neuroradiologist (Y.D) using MRIcro software (<http://www.mccauslandcenter.sc.edu/mricro/mricro/mricro.html>).

Table 1 Characteristics of patients in the primary and validation cohorts

| Characteristics | Primary cohort | | <i>p</i> | Validation cohort | | <i>p</i> |
|---------------------------------------|----------------|-------------|----------------------|-------------------|-------------|--------------------|
| | MS | NMOSD | | MS | NMOSD | |
| No. of patients | 67 | 68 | | 28 | 26 | |
| Age (mean ± std) | 35.1 ± 10.5 | 39.8 ± 14.0 | 0.033 ^a | 39.1 ± 10.9 | 39.0 ± 12.4 | 0.893 ^a |
| Sex | | | 0.009 ^b | | | 0.007 ^b |
| Male | 25 (37%) | 12 (18%) | | 7 (25%) | 2 (8%) | |
| Female | 42 (63%) | 56 (82%) | | 21 (75%) | 24 (92%) | |
| Total cord lesion length (mean ± std) | 2.5 ± 1.3 | 3.7 ± 1.8 | < 0.001 ^c | 3.3 ± 1.7 | 4.4 ± 1.8 | 0.058 ^c |
| Number of cord lesions (median) | 2 | 1 | 0.697 ^c | 2 | 2 | 0.620 ^c |
| Disease duration (month) (mean ± std) | 51.6 ± 58.3 | 43.5 ± 55.3 | 0.205 ^c | 46.7 ± 43.3 | 26.3 ± 42.7 | 0.080 ^c |
| Number of relapses (median) | 2.8 | 3.4 | 0.403 ^c | 3.5 | 3.2 | 0.799 ^c |
| EDSS (median) | 3.0 | 4.5 | 0.053 ^c | 3.5 | 4.5 | 0.066 ^c |
| Radiomic score (mean ± std) | 0.2 ± 0.7 | − 0.2 ± 0.6 | < 0.001 ^c | 0.1 ± 0.2 | − 0.2 ± 0.3 | 0.006 ^c |

Data are presented as mean ± standard or median, depending on normality (Lilliefors test)

EDSS, Expanded Disability Status Scale; MS, multiple sclerosis; NMOSD, neuromyelitis optica spectrum disorder

^a *p* values obtained using two-sample two-tailed *t* tests

^b *p* values obtained using Pearson's chi-square test

^c *p* values obtained using two-tailed Wilcoxon's rank sum tests

The radiomic score measures the strength of prediction for each patient

Radiomic methods

In our study, we applied the emerging technique of radiomics to discriminate MS from NMOSD (Fig. 1). The process included mainly the following steps:

- A. Feature extraction: We described the ROIs including the spinal cord lesions by extracting four sets of radiomic features [14]: (1) shape and size features, (2) gray scale intensity features, (3) textural features, and (4) wavelet features. Shape and size features represented the phenotype of physical characteristics for tumor information, such as shape, area, volume, compactness. Gray scale intensity features were based on the differences of signal intensity histogram and distribution within the ROIs. Textural features encoded the relationships between nearby voxels within ROIs. Wavelet features were derived from a transformation of the grayscale intensity and texture features. Further information about the specific radiomic features is shown in the supplementary materials (figure S1-3).
- B. Feature selection: To determine representative features for generalizing and optimizing the model, we used the least absolute shrinkage and selection operator (LASSO) method to select features for building a logistic regression model [15].

Radiomic nomogram construction and validation

We built a predictive model for differentiating MS from NMOSD using the radiomic features combined with several clinical variables, and a receiver operating characteristic (ROC) curve was plotted to quantify the performance of the model. An individual radiomic nomogram was developed using multivariable logistic regression based on discriminative predictors for the primary cohort. To compare the performance of the radiomic model and clinically routine methods, we also built two other models for differentiating NMOSD and MS: (1) longitudinal extensive transverse myelitis (LETM) and (2) only radiomic features.

To quantify the discrimination of the radiomic nomogram, we generated a calibration plot for it and also calculated Harrell's significant concordance index (C-index). Bootstrapping validation, with 1000 bootstrap resamples, was used to obtain the C-index.

Statistical analysis

We performed statistical analysis using Matlab 2015b (MathWorks) and R software, version 3.3.3 (<http://www.R-project.org>). We used SPM12 from Matlab 2015b to analyze the original MRI scans, for feature extraction and feature

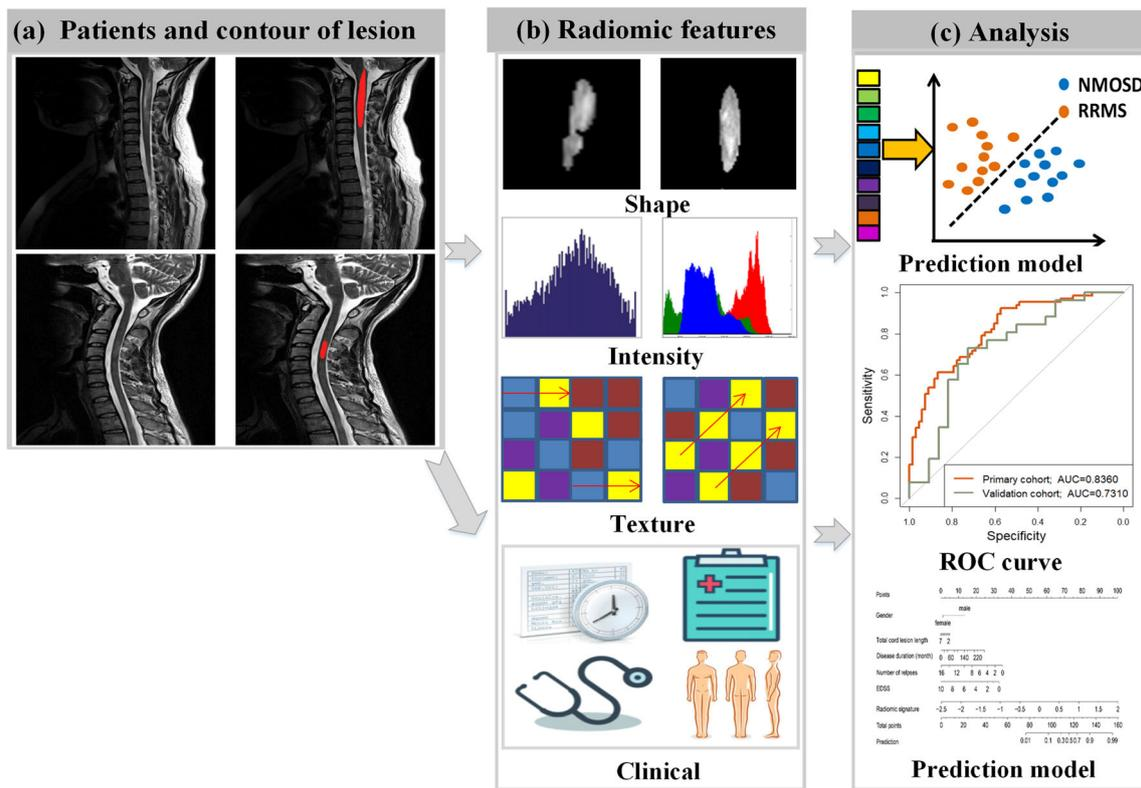

Fig. 1 Radiomic procedure. **a** Original magnetic resonance images of patients and contours of lesions delineated by an experienced radiologist. **b** Radiomic feature analysis for the features extracted from the segmented regions of interest (ROIs), such as shape, intensity, and

texture and wavelet features and in combination with clinical factors. **c** Predictive analysis using the least absolute shrinkage and selection operator (LASSO) regression model

selection. The R packages “glmnet,” “rms,” and “Hmisc” were used for LASSO binary logistic regression and nomogram construction. A radiomic nomogram was constructed based on the results of the multivariable analysis, using the package “rms.” We calculated the C-index, to measure the performance of the nomogram, using the package “Hmisc.” Discrete data encoding the sexes of the patients were analyzed using the chi-square test. Two-sided two-sample *t* tests or Wilcoxon’s rank sum tests were used to assess between-group differences for continuous demographic or clinical data, depending on whether they were normally distributed (Lilliefors test). A result was considered statistically significant if the *p* value was less than 0.05.

Results

Clinical data analysis

The demographic and clinical characteristics of the patients with MS and NMOSD are summarized in Table 1. The NMOSD patients showed a greater female predominance, and higher expanded disability status scale (EDSS) values, than the MS patients, in both the primary and validation cohorts. There were no

significant differences between the primary and validation cohorts in terms of clinical variables (*p* > 0.05).

Radiomic features

To differentiate MS and NMOSD, we extracted 485 radiomic features from the ROIs, plus 6 clinical and routine MRI measurements: sex, age, disease duration, number of relapses, EDSS score, spinal cord lesion length, and the number of cord lesions. The process is shown in figure S4. After feature selection, the initial 485 radiomic features were reduced to 9 features. Furthermore, 7 potential clinical and routine MRI characteristics were reduced to 3 variables, which were used to develop the LASSO logistic regression model. The features used were *W_{LLH}_GLCM_cluster_tendency*, *W_{LHL}_GLCM_difference_entropy*, *W_{HLL}_GLCM_cluster_shade*, *GLRLM_SRE*, *W_{LHL}_GLRLM_LRE*, *W_{LHL}_GLRLM_LRLGLE*, *W_{HLL}_GLRLM_LRHGLE*, *W_{HLL}_GLRLM_LRE*, *W_{HLL}_GLRLM_LRLGLE*, lesion length, sex, and EDSS score. The definitions of these features are shown in the supplementary materials (table S1, table S2).

We depicted receiver operating characteristic (ROC) curves to assess the performance of different models. Firstly, we

developed a clinical model by routine clinical method (LETM model) to discriminate the NMOSD and MS, and the areas under the ROC curves (AUC) were 0.623 and 0.560 for the primary and validation cohorts, respectively (Fig. 2a). The model with only radiomic features demonstrated the AUC were 0.836 and 0.731 in primary and validation cohorts (Fig. 2b). Particularly, when we constructed the model with the radiomic features in combination with clinical variables, the AUC were 0.8808 and 0.7115 in the primary and validation cohorts (Fig. 2c). We found that the accuracy of the model by radiomic features combined with clinical variables were 26% (in the primary cohort) and 15% (in validation cohort) higher than the routine clinical method (LETM model). We calculated a radiomic score to represent the value predicted by the LASSO regression model for each patient. The distribution of scores was shown in the supplementary materials (Figure S5–6). The mean values of the radiomic score for MS and NMOSD, respectively, were 0.174 and -0.206 in the primary cohort, and 0.118 and -0.177 in the validation cohort.

In consideration of the fact that MS and NMOSD occur more frequently in female patients, we also investigated the discriminative performance of the radiomic features in the female cohort. The AUCs were 0.898 and 0.6684 for the female primary and validation cohorts, respectively (figure S7).

Radiomic nomogram and validation

An individualized prediction model for discriminating MS and NMO was developed using the multivariable logistic regression analysis, and represented by a nomogram (Fig. 3). The C-index for the nomogram was 0.8902 (95% CI, 0.851 to 0.932). Calibration plots were used to correct the predictions of the radiomic nomogram for the primary cohort, to satisfy the Hosmer-Lemeshow test. We calculated the C-index and 1000 bootstrap resamples for the corrected version of the

nomogram. For the primary cohort, the corrected C-index was 0.870 via bootstrapping validation. For the validation cohort, the C-index of the calibrated version of the radiomic nomogram was 0.804 (95% CI, 0.690 to 0.917) and the corrected C-index was 0.782 via bootstrapping validation (Fig. 4).

Discussion

In this study, we identified differences between the radiomic features of spinal cord lesions in MS and NMOSD and developed and validated a nomogram combining radiomic features with clinical variables, to differentiate the two diseases.

Spinal cord lesions in MS and NMOSD are commonly observed clinically [9, 16, 17], but previous studies focused on visual assessment of properties of the lesions, such as the lesion length, lesion distribution, or lesion signal strength [18]. Complex patterns of the pathology in lesions, which are commonly encountered in medical images, are difficult to interpret and require advanced analysis techniques. Radiomics uses high-throughput advanced quantitative features to objectively and quantitatively describe the characteristics of lesions. These features, termed radiomic features, can be extracted from medical images using mathematical algorithms, with the goal of discovering lesion characteristics that may not be perceptible by the naked eye [10, 11, 14, 19]. Thus, radiomics has great potential to capture important information for differential diagnosis and personalized therapy. The main radiomic features differentiating the two diseases (MS vs NMOSD) are measures of the heterogeneity of the lesion signal, such as $W_{LLH_GLCM_cluster_tendency}$ and $W_{LHL_GLCM_difference_entropy}$. This radiomic signature can be used to differentiate MS from NMOSD based on significantly different radiomic scores. A previous MRI

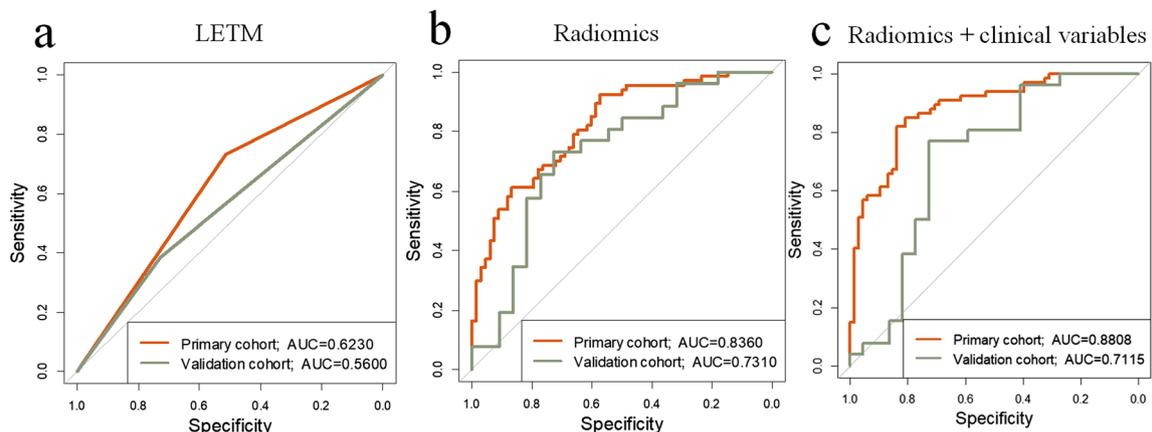

Fig. 2 Receiver operating characteristic (ROC) curve analysis. Each model was constructed in primary cohort with 135 patients, and validated with 54 patients in validation cohort to test the model. **a** ROC curve analysis for the model constructed by the presence or absence of

longitudinal extensive transverse myelitis (LETM). **b** ROC curves for the model constructed by radiomic feature. **c** ROC curve analysis for the model constructed by radiomic features and clinical variables

Fig. 3 Nomogram with radiomic and clinical variables. Using this tool, it is possible to generate a quantitative prediction for each patient by adding up the total number of points



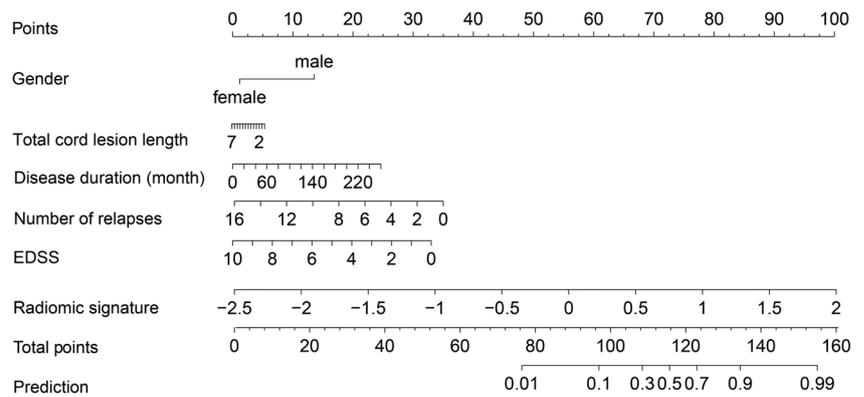

pathological study showed that greater MRI radiomic heterogeneity (i.e., stronger texture features) is associated with more severe pathological damage (more severe demyelination and greater axonal damage) [20]. Our radiomic results identified more severe pathological damage in NMOSD than in MS, which is consistent with pathological studies showing more severe demyelination and greater axonal loss in NMOSD than in MS, and with the observation that NMOSD lesions can show necrotic and cystic changes with extensive tissue destruction [21, 22]. These features can be captured and quantified by radiomics and may help to understand the pathophysiology of the disease. Furthermore, the radiomic model is superior (around 20% increase in accuracy) than the clinically routine method which based on whether LETM present, highlighting its clinical importance.

A nomogram permits calculation of the cumulative effect of multiple differentiating factors [23]. By weighting the influence of each factor, the nomogram provides an appreciation of the relative magnitude of influence of each factor on the differential diagnosis. The advantage of a nomogram over an adjusted regression model is that, while the latter returns estimates of the average effects across a population, a nomogram permits individualized predictions [12]. A nomogram based on clinical and MRI measurements has been used to predict the clinical conversion of the clinically isolated syndrome [24]; however, radiomic features were not included in the model. The radiomic features of cord lesions dominated the nomogram in terms of the relative contribution to total points and differential diagnosis between the two diseases.

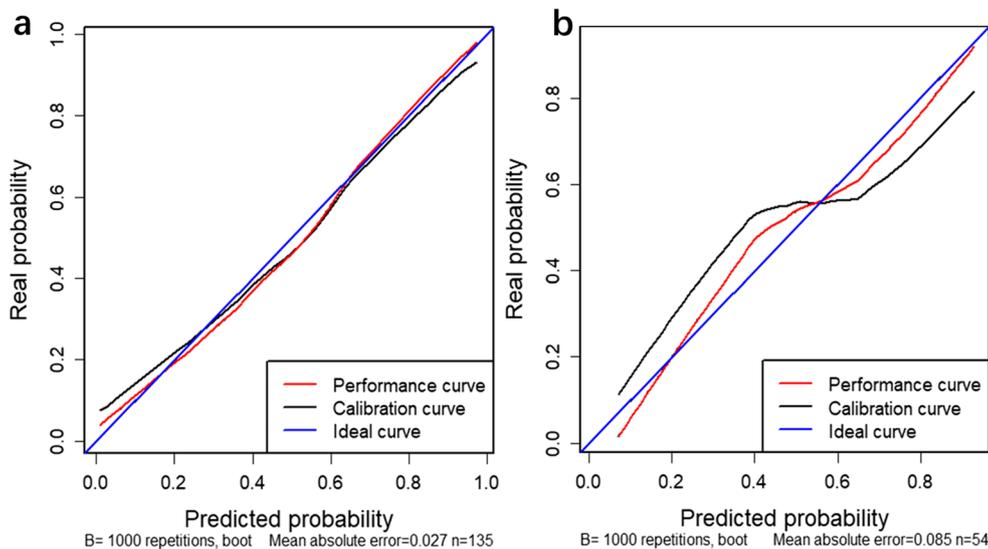

Fig. 4 Calibration of the radiomic nomogram. **a** Calibration plot of the radiomic nomogram for the primary cohort of 135 patients. The C-index was 0.8902 (95% CI, 0.851 to 0.932). The corrected C-index was 0.870 via bootstrapping validation. **b** Calibration plot of the radiomic nomogram for the validation cohort of 54 patients. The C-index was 0.804 (95% CI, 0.690 to 0.917). The corrected C-index was 0.782 via bootstrapping validation. We generated the calibration plot for the

primary cohort to test discrimination of model prediction ability for MS and NMOSD. The x-axis represents the nomogram predicted probability; the y-axis represents the actual probability. The blue diagonal dotted line represents an ideal prediction by an optimal model. The red diagonal dotted line represents the prediction by the nomogram. The black solid line represents the performance on multiple sets of bootstrap samples

Spinal cord lesion length, sex, and EDSS score were also useful as factors in the nomogram, to help differentiate MS from NMOSD. This finding is consistent with our clinical observations and previous publications that patients with NMOSD showed greater lesion length, greater female predominance, and higher EDSS scores than patients with MS [2, 17]. By combining these clinical and routine MRI features with radiomic signatures, the model can differentiate the two diseases accurately, highlighting the importance of comprehensive consideration of clinical and imaging features. The performance (AUC) of the model combining radiomic features and clinical variables is slightly lower than the radiomic features alone for the validation cohort, which may be due to the relatively small sample size. Further work to validate the value of clinical variables needs to be performed. A visualized and user-friendly nomogram needs to be developed at a clinical setting for differential diagnosis.

Representative radiomic features (9 features) were selected based on feature stability and prognostic performance in the cohort and validated in an independent validation cohort. Internal and external validations of the radiomics nomogram were performed in the current study, and good calibration was observed, implying the robustness of the method and its potential clinical applications. To exclude the influence of an effect of sex [25, 26], further validation was also performed in the female cohort (since female patients were more common in both MS and NMOSD). The radiomic nomogram showed equally good performance in distinguishing the two diseases as for the full patient cohort.

To avoid over-fitting or bias, we used the least absolute shrinkage and selection operator (LASSO) method to select features for building a logistic regression model. The LASSO method was an accepted tool and perfect mathematical theoretical basis for feature selection in medical image analysis [15, 27, 28]. Moreover, it can shrink the nonsignificant weights of features to zero with high efficiency.

Several limitations apply to this work. First, this was a preliminary cross-sectional study using only spinal cord MR images. We did not evaluate the radiomic features of brain lesions, optic nerve lesions, or normal-appearing tissues. A longitudinal study with multimodal images, including the brain, spinal cord, and optic nerve, is warranted to investigate radiomic characteristics in other tissues, and dynamic changes in radiomic features, in MS and NMOSD. Second, it is unclear which pathological mechanisms are responsible for the radiomic heterogeneity [29], and how tissue repair may modify these features. Finally, our study was a single-center study using MR images (T2WI) from one 3.0-T MRI scanner, and multiple factors (e.g. different RF coils, parallel imaging algorithms or SNR) might also influence the radiomics results. Further study using data from diverse scanners including both 3.0- and 1.5-T scanners using different sequences and parameters in a multicenter setting is required to validate our current findings and confirm their generalizability.

Conclusion

A validated nomogram that incorporates the radiomic signatures combined with spinal cord lesions, cord lesion length, patient sex, and EDSS could help differentiate MS and NMOSD based on routine MRI data.

Acknowledgements We thank our patients in this study and members of the neuroimmunology team and staffs of the department of radiology for various supports.

Funding This work was supported by the ECTRIMS-MAGNIMS Fellowship from ECTRIMS (Y.L.), the National Science Foundation of China (Nos. 81101038, 81227901, 81771924, 81501736, 61231004, 81401377, 81471221 and 81230028), the National Basic Research Program of China (2013CB966900), National Key R&D Program of China (2017YFA0205200, 2017YFC1308700, 2017YFC1308701), the Beijing Natural Science fund (No.7133244), the Beijing Nova Programme (xx2013045), Beijing Municipal Administration of Hospital Clinical Medicine Development of Special Funding Support (code:ZYLX201609), the Science and Technology Service Network Initiative of the Chinese Academy of Sciences (KFJ-SW-STS-160), and Key Projects in the National Science & Technology Pillar Program during the Twelfth Five-year Plan Period (2012BAI10B04).

Compliance with ethical standards

Guarantor The scientific guarantor of this publication is Yaou Liu.

Conflict of interest The authors of this manuscript declare no relationships with any companies, whose products or services may be related to the subject matter of the article.

Statistics and biometry No complex statistical methods were necessary for this paper.

Informed consent Written informed consent was obtained from all subjects (patients) in this study.

Ethical approval Institutional Review Board approval was obtained.

Methodology

- retrospective
- diagnostic or prognostic study
- performed at one institution

Publisher's note Springer Nature remains neutral with regard to jurisdictional claims in published maps and institutional affiliations.

References

1. Noseworthy JH, Lucchinetti C, Rodriguez M, Weinshenker BG (2000) Multiple sclerosis. *N Engl J Med* 343:938–952
2. Wingerchuk DM, Lennon VA, Lucchinetti CF, Pittock SJ, Weinshenker BG (2007) The spectrum of neuromyelitis optica. *Lancet Neurol* 6:805–815
3. Palace J, Leite MI, Nairne A, Vincent A (2010) Interferon Beta treatment in neuromyelitis optica: increase in relapses and aquaporin 4 antibody titers. *Arch Neurol* 67:1016–1017

4. Shimizu J, Hatanaka Y, Hasegawa M et al (2010) IFNbeta-1b may severely exacerbate Japanese optic-spinal MS in neuromyelitis optica spectrum. *Neurology* 75:1423–1427
5. Thompson AJ, Banwell BL, Barkhof F et al (2017) Diagnosis of multiple sclerosis: 2017 revisions of the McDonald criteria. *Lancet Neurol* 17:162–173
6. Wingerchuk DM, Banwell B, Bennett JL et al (2015) International consensus diagnostic criteria for neuromyelitis optica spectrum disorders. *Neurology* 85:177–189
7. Min JH, Kim BJ, Lee KH (2012) Development of extensive brain lesions following fingolimod (FTY720) treatment in a patient with neuromyelitis optica spectrum disorder. *Mult Scler* 18:113–115
8. Jarius S, Ruprecht K, Wildemann B et al (2012) Contrasting disease patterns in seropositive and seronegative neuromyelitis optica: a multicentre study of 175 patients. *J Neuroinflammation* 9:14
9. Gass A, Rocca MA, Agosta F et al (2015) MRI monitoring of pathological changes in the spinal cord in patients with multiple sclerosis. *Lancet Neurol* 14:443–454
10. Lambin P, Rios-Velazquez E, Leijenaar R et al (2012) Radiomics: extracting more information from medical images using advanced feature analysis. *Eur J Cancer* 48:441–446
11. Gillies RJ, Kinahan PE, Hricak H (2016) Radiomics: images are more than pictures, they are data. *Radiology* 278:563–577
12. Iasonos A, Schrag D, Raj GV, Panageas KS (2008) How to build and interpret a nomogram for cancer prognosis. *J Clin Oncol* 26:1364–1370
13. Polman CH, Reingold SC, Banwell B et al (2011) Diagnostic criteria for multiple sclerosis: 2010 revisions to the McDonald criteria. *Ann Neurol* 69:292–302
14. Aerts HJ, Velazquez ER, Leijenaar RT et al (2014) Decoding tumour phenotype by noninvasive imaging using a quantitative radiomics approach. *Nat Commun* 5:4006
15. Tibshirani R (1996) Regression shrinkage and selection via the lasso. *J R Stat Soc Series B Stat Methodol* 58:267–288
16. Lukas C, Knol DL, Sombekke MH et al (2015) Cervical spinal cord volume loss is related to clinical disability progression in multiple sclerosis. *J Neurol Neurosurg Psychiatry* 86:410–418
17. Liu Y, Wang J, Daams M et al (2015) Differential patterns of spinal cord and brain atrophy in NMO and MS. *Neurology* 84:1465–1472
18. Fan M, Fu Y, Su L et al (2017) Comparison of brain and spinal cord magnetic resonance imaging features in neuromyelitis optica spectrum disorders patients with or without aquaporin-4 antibody. *Mult Scler Relat Disord* 13:58–66
19. Kumar V, Gu Y, Basu S et al (2012) Radiomics: the process and the challenges. *Magn Reson Imaging* 30:1234–1248
20. Zhang Y, Moore GR, Laule C et al (2013) Pathological correlates of magnetic resonance imaging texture heterogeneity in multiple sclerosis. *Ann Neurol* 74:91–99
21. Kawachi I, Lassmann H (2017) Neurodegeneration in multiple sclerosis and neuromyelitis optica. *J Neurol Neurosurg Psychiatry* 88:137–145
22. Filippi M, Rocca MA, Barkhof F et al (2012) Association between pathological and MRI findings in multiple sclerosis. *Lancet Neurol* 11:349–360
23. Wang Y, Li J, Xia Y et al (2013) Prognostic nomogram for intrahepatic cholangiocarcinoma after partial hepatectomy. *J Clin Oncol* 31:1188–1195
24. Spelman T, Meyniel C, Rojas JI et al (2017) Quantifying risk of early relapse in patients with first demyelinating events: prediction in clinical practice. *Mult Scler* 23:1346–1357
25. Schoonheim MM, Vigeveno RM, Rueda Lopes FC et al (2014) Sex-specific extent and severity of white matter damage in multiple sclerosis: implications for cognitive decline. *Hum Brain Mapp* 35:2348–2358
26. Borisow N, Kleiter I, Gahlen A et al (2017) Influence of female sex and fertile age on neuromyelitis optica spectrum disorders. *Mult Scler* 23:1092–1103
27. Huang YQ, Liang CH, He L et al (2016) Development and validation of a radiomics nomogram for preoperative prediction of lymph node metastasis in colorectal cancer. *J Clin Oncol* 34(18):2157–2164
28. Zhang B, Tian J, Dong D et al (2017) Radiomics features of multiparametric MRI as novel prognostic factors in advanced nasopharyngeal carcinoma. *Clin Cancer Res* 23:4259–4269
29. Yip SS, Aerts HJ (2016) Applications and limitations of radiomics. *Phys Med Biol* 61:R150–R166