



***Strongyloides stercoralis* infection in a patient with rheumatoid arthritis and type 2 diabetes mellitus: a case-based review**

Alireza Ashiri¹ · Molouk Beiromvand¹ · Abdollah Khanzadeh²

Received: 23 April 2019 / Revised: 11 May 2019 / Accepted: 15 May 2019 / Published online: 23 May 2019
© International League of Associations for Rheumatology (ILAR) 2019

Abstract

Strongyloides stercoralis (*S. stercoralis*), a human intestinal nematode, can lead to hyper/disseminated (HD) infection in patients treated with corticosteroids. Here, we report a case of strongyloidiasis in a 58-year-old female with a history of rheumatoid arthritis (RA) and type 2 diabetes mellitus (T2DM). The patient presented with abdominal pain and gastrointestinal (GI) bleeding. Stool was negative for parasitic agents in the first direct smear examination, and the patient with the probable diagnosis of *Helicobacter pylori* (*H. pylori*) infection or Crohn's disease received antibiotics and corticosteroids. Parasitic agents were not detected in further direct stool examinations, and the patient with the diagnosis of pneumonia, chronic kidney disease (CKD), ulcerative colitis, sepsis, and candidiasis received fungal, antibiotic, and corticosteroids medications. Low sensitivity of direct smear and the lack of using two methods in diagnosing intestinal parasitic infections led to delayed detection. In the fourth direct stool examination, rhabditiform larva of *S. stercoralis* was reported. The treatment of corticosteroids was discontinued and albendazole was started. A literature review was conducted by searching Medline, Embase, Scopus, and Web of Science with the keywords *S. stercoralis*, strongyloidiasis, RA, and T2DM. Our case indicates that screening *S. stercoralis* infection in high-risk groups, especially those who are candidates for corticosteroids medications, must be implemented using at least two diagnostic techniques.

Keywords Iran · Rheumatoid arthritis · *Strongyloides stercoralis* · Type 2 diabetes mellitus

Introduction

Soil-transmitted helminth (STH) infections, as the most common neglected tropical diseases (NTD) worldwide, affect more than 2 billion people or 24% of the world's subtype inhabitants [1, 2]. *Strongyloides stercoralis* (*S. stercoralis*), as one of the STH, has infected approximately 370 million people all over the world. The most affected regions are tropical and subtropical regions with a prevalence rate ranging

from 10 to 60% [3]. Recent studies reveal the possible association between helminth infections, such as *S. stercoralis*, Lymphatic filariasis, and Schistosomiasis, and chronic inflammatory diseases, including rheumatoid arthritis (RA) and type 2 diabetes mellitus (T2DM) [4].

The early diagnosis of *S. stercoralis* infection plays an important role in saving the lives of strongyloidiasis cases, particularly patients treated with corticosteroids. Here, we report a case of strongyloidiasis in a patient who had suffered RA and T2DM. We also conducted a literature review on published strongyloidiasis cases treated with steroids.

✉ Molouk Beiromvand
Beiromvand-m@ajums.ac.ir

Alireza Ashiri
ashiri_alireza@yahoo.com

Abdollah Khanzadeh
drabdullakhanzadeh@gmail.com

¹ Department of Parasitology, School of Medicine, Ahvaz Jundishapur University of Medical Sciences, P.O. Box 61357-15794, Ahvaz, Iran

² Abadan School of Medical Sciences, Abadan, Iran

Search strategy

The current study presents a case report and the relevant literature regarding a potential correlation between strongyloidiasis and chronic inflammatory diseases, which are treated with steroids. We searched PubMed, Web of Science, and Scopus using the terms “*S. stercoralis*” AND “Rheumatoid Arthritis,” “strongyloidiasis” AND “Rheumatoid Arthritis,”

“*S. stercoralis*” AND “diabetes,” and “strongyloidiasis” AND “diabetes” from 1980 to 2019. We included case reports covering RA, DM, and clinical diseases treated with steroids published in English. The 22 identified case reports are shown in Table 1.

Case

A 58-year-old housewife, who lived in a rural area with history of RA and T2DM, presented clinical symptoms such as cough, abdominal pain getting worse after eating, blood in the stool, and melena. She also suffered from joint deformities at metacarpophalangeal joints, joints pain, and diabetic foot ulcers. Her outpatient medications included insulin and prednisolone. Her body temperature (BT) and respiratory rate (RR) were normal, and her blood pressure (BP) and heart rate (HR) were equal to 100/60 mmHg and 84 beats/min, respectively. She was admitted with the diagnosis of gastrointestinal (GI)

bleeding to the internal medicine ward for further care. Her complete blood count (CBC) test revealed $9.3 \times 1000/\mu\text{l}$ of white blood cells ((WBCs); (eosinophils, 4%)), 3 mil/ μl of red blood cells (RBCs), 5.9 mg/dl of hemoglobin (Hb), 22.5% of hematocrit (Hct), and $569 \times 1000/\mu\text{l}$ of platelets. Biochemistry analysis showed a blood sugar of 224 mg/dl, but urine analysis was normal. The stool examination of a loose and black fecal sample was negative for parasite and blood, and stool cultures were also negative. Her chest X-ray and abdominal ultrasound were normal, but due to eating food, the GI endoscopy was failed. While she was receiving hydroxychloroquine and methotrexate for RA, and metoclopramide for T2DM, due to the probable diagnosis of bacterial infections, such as *Helicobacter pylori* (*H. pylori*), pantoprazole, clindamycin, and ciprofloxacin were added to her treatment for 7 days, and the transfusion of red blood cells was performed for treating her anemia. The second stool examination of brown and loose feces was negative for parasite.

Table 1 Reported cases of strongyloidiasis in rheumatoid arthritis and diabetes mellitus and clinical diseases treated with steroids

First author	Year	No. of patients	Sex	Age (years)	Underlying disease	Treatment	Therapy prior to <i>S. stercoralis</i> diagnosis	Outcome	References
Coulter	1992	1	F	44	RA	Thiabendazole Mebendazole	Prednisolone	I	[27]
Mariotta	1996	1	M	64	IPF; CT	Mebendazole	Corticosteroids	D	[28]
Ting	2000	2	—	Above 65	COPD; CT	Mebendazole	Corticosteroids	1 (D), 1(I)	[19]
Kim	2003	1	M	69	RA	Albendazole	Corticosteroids, antacid	I	[29]
Koh	2004	1	F	69	RA	Ivermectin Albendazole	Prednisolone, methotrexate	D	[30]
Kim	2005	1	M	71	RA; DM	No treatment	Corticosteroids	D	[31]
Boatright	2005	1	M	56	RA	Ivermectin	Prednisone, etanercept	I	[32]
Krishnamurthy	2007	1	M	63	RA; DM	Ivermectin Thiabendazole	Prednisolone, methotrexate	I	[33]
Das	2007	1	M	50	RA	Ivermectin	Corticosteroids	I	[34]
Ben-Horin	2008	1	—	54	UC; CT	Ivermectin	Dexamethasone, mesalazine	I	[35]
Azira	2010	1	M	75	DM; CT	Albendazole	Azathioprine, prednisolone	D	[36]
Shafaghi	2010	1	F	65	DM; CT	Ivermectin	Prednisolone	I	[37]
Altintop	2010	1	F	68	RA; BA	Ivermectin	Prednisolone, methotrexate	I	[38]
Islam	2011	1	M	33	RA	Ivermectin Albendazole	Prednisolone methotrexate NSAIDs	I	[39]
Won	2015	1	F	72	DM, CT	Albendazole	Corticosteroids	I	[40]
Najjari	2016	1	M	54	DM; PV	Albendazole	Corticosteroids	D	[41]
Poveda	2017	1	F	64	RA; DM	Ivermectin	—	D	[42]
Dahal	2017	1	F	59	RA; DM	Ivermectin Albendazole	Methotrexate, abatacept Prednisone	D	[43]
Hadidi	2018	1	F	74	RA; BC	Ivermectin	Methotrexate	I	[44]
Cohen	2018	1	M	78	DM; CT	Ivermectin	Apixaban, corticosteroids	I	[45]
Khaliq	2018	1	M	75	RA; DM	Ivermectin	Infliximab Hydroxychloroquine sulfate Prednisone	D	[16]
Sharifdini	2018	1	F	60	DM; CT	Ivermectin	Methotrexate, prednisolone	I	[46]

M male, *F* female, *RA* rheumatoid arthritis, *I* Improvement, *IPF* idiopathic pulmonary fibrosis, *CT* corticosteroids therapy, *D* Death, *COPD* chronic obstructive pulmonary disease, *DM* diabetes mellitus, *UC* ulcerative colitis, *BA* bronchial asthma, *PV* pemphigus vulgaris, *BC* breast cancer, *NSAIDs* nonsteroidal anti-inflammatory drugs

Despite antibiotic therapy, improvement was not observed and she was discharged from the hospital with abdominal pain. The patient was requested to repeat the GI endoscopy several days later. After 10 days, the patient with an altered level of consciousness (ALOC) along with pulmonary and GI symptoms, such as diarrhea, vomit bile, dyspnea, and hemoptysis, was transferred to the hospital again. Because of her mouth ulcers, she was unable to eat anything or take any medicine. The patient had sacral pressure ulcers and had to wear diapers due to loss of bowel control. Her vital signs revealed tachypnea (RR of 32 breaths/min), tachycardia (HR of 170 beats/min), BT of 102.2 °F, and BP of 70/50 mmHg. Stool examination with a few WBCs and RBCs was reported negative for parasite the third time, and CBC test indicated a decrease in WBCs ($1.3 \times 1000/\mu\text{l}$) and platelets count ($172 \times 1000/\mu\text{l}$). A CT scan of her chest showed pneumonia in the right lung (Fig. 1), and the kidney ultrasonography indicated thickening of the parenchymal. The urine analysis showed hematuria (3+), proteinuria (3+), positive nitrite, high number of RBCs, and 20–25 WBCs per HPF (high-power field). In the urine culture, *Candida* was reported. The patient was diagnosed with the pneumonia, chronic kidney disease (CKD), ulcerative colitis, sepsis, and candidiasis and received medications such as sulfasalazine, hydrocortisone, metronidazole, fluconazole, nystatin, ranitidine, ceftazidime, and floxin. Stool examination was performed for the fourth time, but this time, rhabditiform larva was reported (Fig. 2). *Strongyloides stercoralis* filariform larva and adult forms were detected 48 and 72 h later using agar plate culture (Fig. 3). Following the report of *S. stercoralis* larva, a 10-day course of albendazole (400 mg/day) was started, and the corticosteroid medications was discontinued simultaneously. On the third day of the treatment with albendazole (July 4, 2018), the patient was discharged from the hospital in stable condition.

Discussion

Strongyloides stercoralis, as one of the human-infecting nematodes, has a complex life cycle which includes an autoinfective cycle; therefore, it may persist for many years in asymptomatic patients and, as a result, their treatment might be neglected [5]. In patients treated with corticosteroids, chronic infection can lead to HD strongyloidiasis [6]. Risk factors, such as infection with the human T-lymphotropic virus type I (HTLV-1), solid organ transplants, hematopoietic stem cell transplants (HSCT), multiple myeloma, and nephrotic syndrome, have been associated to hyperinfection syndrome or disseminated strongyloidiasis [7]. This condition can put the patient at risk of death because of infection with the gram-negative bacteremia and sepsis [8]. Different diagnostic techniques such as direct smear, Baermann, Harada Mori, and Agar plate culture are used for the detection of



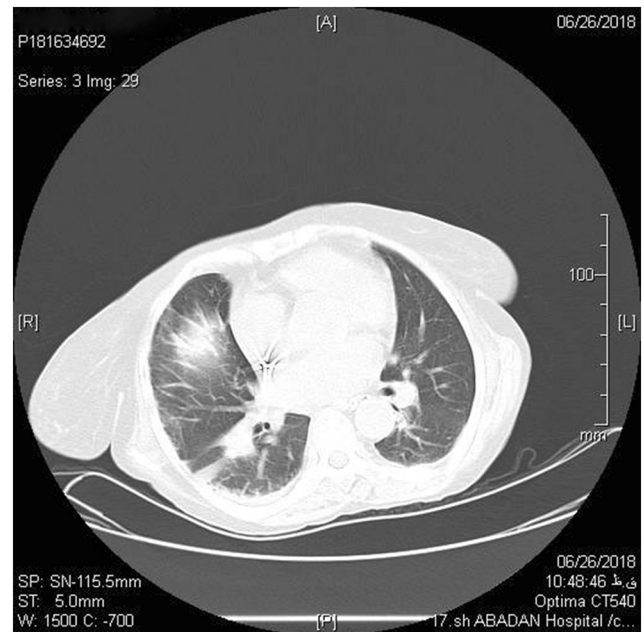

Fig. 1 Computed tomography (CT) scan of the chest showing pneumonia in the right lung

Strongyloides larva, but molecular techniques show higher sensitivity. Therefore, the necessity of using two diagnostic methods, especially in high-risk individuals who are treated with steroids, arises [9, 10].

In our patient, *S. stercoralis* was diagnosed in the fourth stool examination. It seems that one of the most important



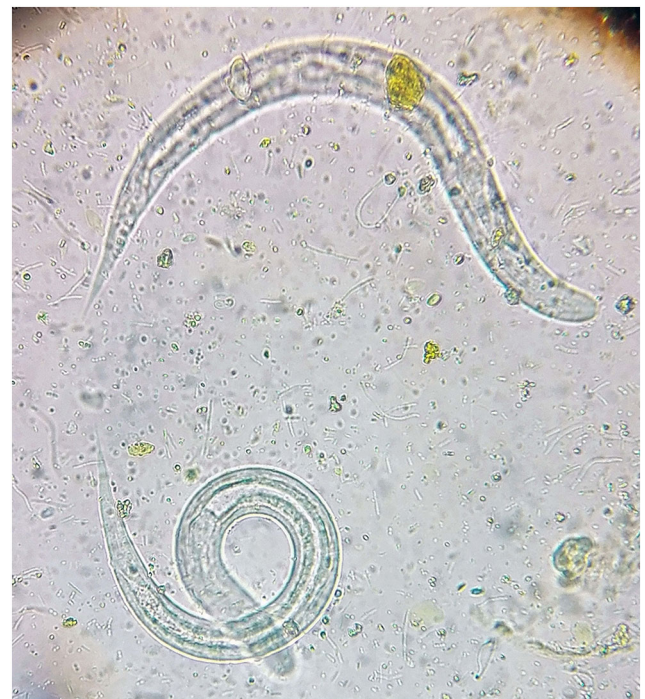

Fig. 2 Rhabditiform larva of *Strongyloides stercoralis* in unstained wet mount of stool (magnification $\times 400$)

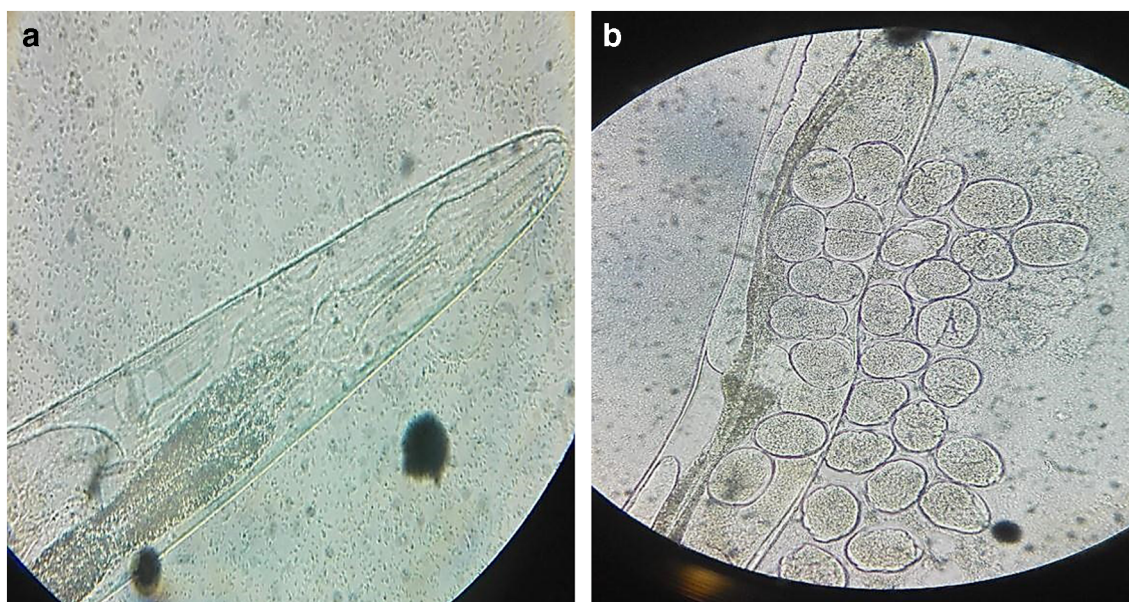

Fig. 3 Adult form of *Strongyloides stercoralis* in smears prepared from the agar plate culture. Short buccal cavity. **a** Rhabditiform esophagus of adult form. **b** Embryonated ova within uterus (magnification $\times 400$)

causes of delayed detection is using a diagnostic method with a low sensitivity. In up to 70% of strongyloidiasis cases, the detection of larva might be failed by a single stool examination. Moreover, since in corticosteroid-treated patients severe strongyloidiasis has no pathognomonic clinical symptoms, it is difficult to be diagnosed [11]. In the present case, due to lack of timely detection of larva, the patient was admitted to the internal medicine ward with the probable diagnosis of other diseases such as ulcerative colitis and candidiasis. Therefore, while she was suffering from the two immunosuppressive diseases including RA and T2DM, the treatment with the corticosteroids and antibiotics made her condition worse. In all 22 case report studies, summarized in Table 1, corticosteroids were a part of their treatment regimen. Unfortunately, there are no adequate data on the prevalence of strongyloidiasis in different systemic rheumatic diseases [12]; however, several studies have reported that corticosteroids in patients with systemic lupus erythematosus (SLE), gout, and ankylosing spondylitis, making these patients susceptible to disseminated strongyloidiasis [13–16]. In immunocompetent patients, the strong and specific association of corticosteroids with HD infection should not be ignored [7]. Due to the lack of cooperation to obtain the patient's sputum specimen, the presence of larva in the sputum was not investigated. However, the development of GI and the occurrence of pulmonary symptoms, including dyspnea and hemoptysis, are most probable results of HD infection [17]. In addition to corticosteroids therapy, most probably, the place of residence and more contact with soil, particularly walking with naked feet, had put her at risk of *S. stercoralis* infection. Furthermore, the moisture and friction caused by her sacral pressure ulcers and wearing diapers could provide a suitable condition to enhance the

entrance of larva through the patient's perianal skin (external autoinfection). Antibiotics therapy had also been a part of her treatment regimen; however, septic shock was another possible outcome of the infection and evidence for the disseminated strongyloidiasis (DS). It is estimated that approximately 70% of DS will lead to death [18]. Multiple organ involvement is the main cause of high mortality rate in DS [17]. Collected data in Table 1 shows that among 22 case report studies, 14 cases were treated by reducing the dose of steroids and starting the treatment with anti-parasitic drugs. Nevertheless, in nine cases, the treatment was not successful and the patients died. In one study, two strongyloidiasis cases were reported, of which one died and the other was improved [19]. Nonspecific clinical symptoms including abdominal pain, fever, diarrhea, melena, anemia, cough, and hemoptysis make it difficult to diagnose HD strongyloidiasis. Reactive arthritis also has been associated with strongyloidiasis, which usually involves the lower extremity large joints [20]. Several studies have described an association between parasitic diseases and rheumatic syndromes, such as poly arthritis, reactive arthritis, and oligoarthritis [21, 22]. Furthermore, low sensitivity of routine techniques such as direct smear leads to a delay in detection [17]. Although in most hyperinfection patients the treatment fails [23], delays in diagnosis can also reduce the chance of survival. According to the Centers for Disease Control and Prevention (CDC) guidelines, ivermectin is the first-line therapy in strongyloidiasis patients, particularly in hyperinfection cases [23]. Ivermectin, one of the best known antiparasitic drugs, is chemically derived from avermectin B1 and is widely used in human and veterinary medicine. It is active against a wide spectrum of parasitic nematodes but is not active against trematodes or tapeworms [24]. In our cases,

ivermectin was not available; thus, the patient was treated with albendazole. As shown in Table 1, the therapeutic pattern was not the same. Ivermectin was prescribed in 10 cases, albendazole in four cases, mebendazole in two cases, ivermectin + albendazole in three cases, ivermectin + thiabendazole in one case, thiabendazole + mebendazole in one case, and one case died before the treatment started. Generally, in 14 treated cases with ivermectin, 10 cases were improved and four cases died. In a study by Henriquez-Camacho et al., the effects of ivermectin versus albendazole and thiabendazole were assessed for treating chronic strongyloidiasis. The results revealed that ivermectin has better cure effects and is equally or better tolerated than albendazole. However, although compared to thiabendazole, ivermectin showed similar cure results, it was better tolerated [25]. Despite nephrotic syndrome has been described in chronic infections, due to history of RA and T2DM, it is difficult to correlate the presence of hematuria (3+), proteinuria (3+), and positive nitrite in the patient's specimen with nephrotic syndrome.

This study had an important limitation that should be considered in further studies. The patient had pulmonary symptoms, such as dyspnea and hemoptysis; however, tuberculosis was not investigated. Helminth infections and tuberculosis are co-endemic and share a major global burden. Recent studies have shown that intestinal helminths modulate or alter the host immune response against tuberculosis infection and disease [26]. Therefore, possibility of tuberculosis and helminths co-infections should be considered.

Conclusion

The early diagnosis plays a crucial role in saving the lives of strongyloidiasis cases, particularly immunocompromised patients. In the case of HD strongyloidiasis, nonspecific clinical symptoms may lead to a delay in the diagnosis and treatment of *S. stercoralis*. Therefore, screening *S. stercoralis* infection in high-risk groups, especially those who are candidates for corticosteroids medications, must be implemented using at least two diagnostic techniques.

Author contributions AA is an M. Sc. student of medical parasitology who made the diagnosis of strongyloidiasis. AKH is an internist who treated the patient. MB, who holds a Ph. D. in medical parasitology, analyzed the data and wrote the paper.

Compliance with ethical standards

Disclosures None.

Informed consent Information concerning the manuscript was provided to the patient. Then, the written informed consent was obtained from the patient for publication of this case report and any accompanying images.

References

- Echazú A, Juárez M, Vargas PA, Cajal SP, Cimino RO, Heredia V, Caropresi S, Paredes G, Arias LM, Abril M, Gold S, Lammie P, Krolewiecki AJ (2017) Albendazole and ivermectin for the control of soil-transmitted helminths in an area with high prevalence of *Strongyloides stercoralis* and hookworm in northwestern Argentina: a community-based pragmatic study. *PLoS Negl Trop Dis* 11:e0006003. <https://doi.org/10.1371/journal.pntd.0006003>
- World Health Organization (2018) Soil-transmitted helminth infections
- Jenkins TP, Formenti F, Castro C, Piubelli C, Perandin F, Buonfrate D, Otranto D, Griffin JL, Krause L, Bisoffi Z, Cantacessi C (2018) A comprehensive analysis of the faecal microbiome and metabolome of *Strongyloides stercoralis* infected volunteers from a non-endemic area. *Sci Rep* 8:15651. <https://doi.org/10.1038/s41598-018-33937-3>
- Hays R, Giacomini P, Olma L, Esterman A, McDermott R (2017) The relationship between treatment for *Strongyloides stercoralis* infection and type 2 diabetes mellitus in an Australian Aboriginal population: a three-year cohort study. *Diabetes Res Clin Pract* 134: 8–16. <https://doi.org/10.1016/j.diabres.2017.09.012>
- Robertson GJ, Koehler AV, Gasser RB, Watts M, Norton R, Bradbury RS (2017) Application of PCR-based tools to explore *Strongyloides* infection in people in parts of Northern Australia. *Trop Med Infect Dis* 2:62. <https://doi.org/10.3390/tropicalmed2040062>
- Khadka P, Khadka P, Thapaliya J, Karkee DB (2018) Fatal strongyloidiasis after corticosteroid therapy for presumed chronic obstructive pulmonary disease. *JMM Case Rep* 5:e005165-e.10.1099/jmmcr.0.005165
- Nutman TB (2017) Human infection with *Strongyloides stercoralis* and other related *Strongyloides* species. *Parasitology* 144:263–273. <https://doi.org/10.1017/S0031182016000834>
- Grossi P, Lombardi D, Petrolo A, Rovelli C, Di Rosa Z, Perriccioli G et al (2018) *Strongyloides stercoralis* hyperinfection in an HIV-infected patient successfully treated with subcutaneous ivermectin. *Trop Med Infect Dis* 3:46
- Amor A, Rodriguez E, Saugar JM, Arroyo A, López-Quintana B, Abera B, Yimer M, Yizengaw E, Zewdie D, Ayehubizu Z, Hailu T, Mulu W, Echazú A, Krolewiecki AJ, Aparicio P, Herrador Z, Anegagrie M, Benito A (2016) High prevalence of *Strongyloides stercoralis* in school-aged children in a rural highland of northwestern Ethiopia: the role of intensive diagnostic work-up. *Parasites Vectors* 9:617. <https://doi.org/10.1186/s13071-016-1912-8>
- Schär F, Trostorf U, Giardina F, Khieu V, Muth S, Marti H et al (2013) *Strongyloides stercoralis*: global distribution and risk factors. *PLoS Negl Trop Dis* 7:e2288-e.10.1371/journal.pntd.0002288
- Fardet L, Gènereau T, Cabane J, Kettaneh A (2006) Severe strongyloidiasis in corticosteroid-treated patients. *Clin Microbiol Infect* 12:945–947. <https://doi.org/10.1111/j.1469-0691.2006.01443.x>
- Santiago M, Leitão B (2009) Prevention of *Strongyloides* hyperinfection syndrome: a rheumatological point of view. *Eur J Intern Med* 20:744–748. <https://doi.org/10.1016/j.ejim.2009.09.001>
- de Souza JN, Ines Ede J, Santiago M, Teixeira MC, Soares NM (2016) *Strongyloides stercoralis* infection in patients with systemic lupus erythematosus: diagnosis and prevention of severe strongyloidiasis. *Int J Rheum Dis* 19:700–705. <https://doi.org/10.1111/1756-185x.12644>
- Yanik K, Karadag A, Odabasi H, Unal N, Altintop L, Hokelek M (2013) [*Strongyloides stercoralis* in a patient with ankylosing spondylitis: case report]. *Turkiye Parazit Derg* 37:143–146. <https://doi.org/10.5152/tpd.2013.31>
- Yung EE, Lee CMKL, Boys J, Grabo DJ, Buxbaum JL, Chandrasoma PT (2014) Strongyloidiasis hyperinfection in a

- patient with a history of systemic lupus erythematosus. *Am J Trop Med Hyg* 91:806–809. <https://doi.org/10.4269/ajtmh.14-0228>
16. Khaliq MF, Ihle RE, Perry J (2018) Immunosuppression with antitumour necrosis factor therapy leading to *Strongyloides* hyperinfection syndrome. *Case Rep Infect Dis* 2018:6341680. <https://doi.org/10.1155/2018/6341680>
 17. Mejia R, Nutman TB (2012) Screening, prevention, and treatment for hyperinfection syndrome and disseminated infections caused by *Strongyloides stercoralis*. *Curr Opin Infect Dis* 25:458–463. <https://doi.org/10.1097/QCO.0b013e3283551dbd>
 18. Montini F, Grenouillet F, Capellier G, Piton G (2015) Strongyloidiasis: an unusual cause of septic shock with pneumonia and enteropathy in western countries. *BMJ Case Rep* 2015: bcr2014209028. <https://doi.org/10.1136/bcr-2014-209028>
 19. Ting YM (2000) Pulmonary strongyloidiasis-case report of 2 cases. *Kaohsiung J Med Sci* 16:269–274
 20. Peng SL (2002) Rheumatic manifestations of parasitic diseases. *Semin Arthritis Rheum* 31:228–247
 21. Buskila D, Sukenik S, Klein M, Horowitz J (1992) Polyarthritis associated with hydatid disease (echinococcosis) of the liver. *Clin Rheumatol* 11:286–287
 22. Mohanty S, Samprathi M, Parija S (2017) Reactive arthritis associated with *Strongyloides stercoralis*: report of an uncommon relation. *Trop parasitol* 7:117–119. https://doi.org/10.4103/tp.TP_9_17
 23. Zeitler K, Jariwala R, Restrepo-Jaramillo R, Kapadia S, Casanas B, Alrabaa S, Sriaroon C (2018) Successful use of subcutaneous ivermectin for the treatment of *Strongyloides stercoralis* hyperinfection in the setting of small bowel obstruction and paralytic ileus in the immunocompromised population. *BMJ Case Rep* 2018. <https://doi.org/10.1136/bcr-2017-223138>
 24. Laing R, Gillan V, Devaney E (2017) Ivermectin- old drug, new tricks? *Trends Parasitol* 33:463–472. <https://doi.org/10.1016/j.pt.2017.02.004>
 25. Henriquez-Camacho C, Gotuzzo E, Echevarria J, White AC, Jr., Terashima A, Samalvides F, et al (2016) Ivermectin versus albendazole or thiabendazole for *Strongyloides stercoralis* infection. *Cochrane Database Syst Rev* CD007745-CD. <https://doi.org/10.1002/14651858.CD007745.pub3>
 26. Kathamuthu GR, Munisankar S, Sridhar R, Baskaran D, Babu S (2019) Helminth mediated modulation of the systemic and mycobacterial antigen – stimulated cytokine profiles in extra-pulmonary tuberculosis. *PLoS Negl Trop Dis* 13:e0007265. <https://doi.org/10.1371/journal.pntd.0007265>
 27. Coulter C, Walker DG, Gunsberg M, Brown IG, Bligh JF, Prociw P (1992) Successful treatment of disseminated strongyloidiasis. *Med J Aust* 157:331–332
 28. Mariotta S, Pallone G, Li Bianchi E, Gilardi G, Bisetti A (1996) *Strongyloides stercoralis* hyperinfection in a case of idiopathic pulmonary fibrosis. *Panminerva Med* 38:45–47
 29. Kim J, Joo H-S, Kim D-H, Lim H, Kang Y-H, Kim M-S (2003) A case of gastric strongyloidiasis in a Korean patient. *Korean J Parasitol* 41:63–67. <https://doi.org/10.3347/kjp.2003.41.1.63>
 30. Koh MS, Leng PH, Eng P, Hwang J (2004) An unusual cause of pulmonary haemorrhage in a patient with rheumatoid arthritis. *Ann Acad Med Singap* 33:365–367
 31. Kim J, Joo H-S, Ko H-M, Na M-S, Hwang S-H, Im J-C (2005) A case of fatal hyperinfective strongyloidiasis with discovery of autoinfective filariform larvae in sputum. *Korean J Parasitol* 43: 51–55. <https://doi.org/10.3347/kjp.2005.43.2.51>
 32. Boatright MD, Wang BW (2005) Clinical infection with *Strongyloides stercoralis* following etanercept use for rheumatoid arthritis. *Arthritis Rheum* 52:1336–1337. <https://doi.org/10.1002/art.20882>
 33. Krishnamurthy R, Dincer HE, Whittemore D (2007) *Strongyloides stercoralis* hyperinfection in a patient with rheumatoid arthritis after anti-TNF-alpha therapy. *J Clin Rheumatol* 13:150–152. <https://doi.org/10.1097/RHU.0b013e3180690933>
 34. Das P, Raghu P, Amit Kumar D, Garg P (2007) *Strongyloides* hyperinfection in rheumatoid arthritis. *Int J Surg Pathol* 15:391–392. <https://doi.org/10.1177/1066896907302241>
 35. Ben-Horin S, Barshack I, Chowers Y, Mouallem M (2008) Flare-up of ulcerative colitis after systemic corticosteroids: a strong case for *Strongyloides*. *World J Gastroenterol* 14:4413–4415. <https://doi.org/10.3748/wjg.14.4413>
 36. Azira NM, Zeehaida M (2010) *Strongyloides stercoralis* hyperinfection in a diabetic patient: case report. *Trop Biomed* 27: 115–119
 37. Shafaghi A, Akhavan K, Hajizade H, Mansour-Ghanaei F (2010) Disseminated strongyloidiasis following high-dose prednisolone administration. *Am J Case Rep* 11:74–77
 38. Altintop L, Cakar B, Hokelek M, Bektas A, Yildiz L, Karaoglanoglu M (2010) *Strongyloides stercoralis* hyperinfection in a patient with rheumatoid arthritis and bronchial asthma: a case report. *Ann Clin Microbiol Antimicrob* 9:27. <https://doi.org/10.1186/1476-0711-9-27>
 39. Islam QT, Siddiqui MR, Rahman MA, Ahmed SS (2011) Happy ending of life-threatening upper GI bleeding. *BMJ Case Rep* 2011: bcr0720114435. <https://doi.org/10.1136/bcr.07.2011.4435>
 40. Won EJ, Jeon J, Koh Y-I, Ryang DW (2015) Strongyloidiasis in a diabetic patient accompanied by gastrointestinal stromal tumor: cause of eosinophilia unresponsive to steroid therapy. *Korean J Parasitol* 53:223–226. <https://doi.org/10.3347/kjp.2015.53.2.223>
 41. Najjari M, Ebrahimipour M, Kaheh A, Karimazar M (2016) Disseminated strongyloidiasis in an immunodeficient patient (pemphigus vulgaris) due to corticosteroid therapy: a case report. *Iranian J Parasitol* 11:411–416
 42. Poveda J, El-Sharkawy F, Arosemena LR, Garcia-Buitrago MT, Rojas CP (2017) *Strongyloides* colitis as a harmful mimicker of inflammatory bowel disease. *Case Rep Pathol* 2017:2560719. <https://doi.org/10.1155/2017/2560719>
 43. Dahal S, Lederman J, Berman J, Viseroi M, Jesmajian S (2017) A case of bacteremia and meningitis associated with piperacillin-tazobactam nonsusceptible, ceftriaxone susceptible *Escherichia coli* during *Strongyloides* hyperinfection in an immunocompromised host. *Case Rep Infect Dis* 2017:8634717. <https://doi.org/10.1155/2017/8634717>
 44. Al Hadidi M, Shaaban H, Jumeian KH, Peralta P (2018) Loeffler's syndrome secondary to hyperinfection by *Strongyloides stercoralis* associated with methotrexate in a patient with rheumatoid arthritis. *J Glob Infect Dis* 10:29–30. https://doi.org/10.4103/jgid.jgid_69_17
 45. Cohen R, Finn T, Babushkin F, Shapiro M, Uda M, Grossman T (2018) *Streptococcus pyogenes* bacteremia and toxic shock syndrome related to *Strongyloides stercoralis* hyperinfection: a case report. *J Med Case Rep* 12:346. <https://doi.org/10.1186/s13256-018-1885-7>
 46. Sharifdini M, Hesari A, Mahdavi SA, Alipour A, Kia EB (2018) *Strongyloides stercoralis* hyperinfection in an unconscious diabetic patient with dermatomyositis. *Indian J Pathol Microbiol* 61:109–112. https://doi.org/10.4103/ijpm.ijpm_734_16

Publisher's note Springer Nature remains neutral with regard to jurisdictional claims in published maps and institutional affiliations.